

National Wildlife Health Center

Baylisascaris Larva Migrans



Circular 1412

U.S. Department of the Interior
U.S. Geological Survey

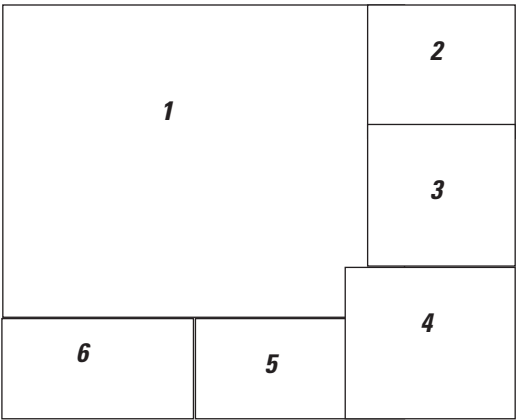

Cover artwork:

Background image: Chicago view with Chase Park in foreground, photo by YoChicago.com;

- 1. Common raccoon, Germany, photo by Carsten Volkwein;
- 2. Cardinal with neural larva migrans, photo by Kevin Kazacos and Sam Royer;
- 3. Young dog found to be infected with *B. procyonis*, photo by Sam Royer;
- 4. Allegheny woodrat in an Indiana cave, photo by Kevin Kazacos;
- 5. *B. procyonis* larva from brain squash of conure, photo by Kevin Kazacos and Sam Royer;
- 6. Raccoon latrine on rooftop, photo by William J. Murray.

***Baylisascaris* Larva Migrans**

By Kevin R. Kazacos

Edited by Rachel C. Abbott and Charles van Riper, III

USGS National Wildlife Health Center

Circular 1412

**U.S. Department of the Interior
U.S. Geological Survey**

U.S. Department of the Interior
SALLY JEWELL, Secretary

U.S. Geological Survey
Suzette M. Kimball, Director

U.S. Geological Survey, Reston, Virginia: 2016

For more information on the USGS—the Federal source for science about the Earth, its natural and living resources, natural hazards, and the environment—visit <http://www.usgs.gov> or call 1–888–ASK–USGS.

For an overview of USGS information products, including maps, imagery, and publications, visit <http://www.usgs.gov/pubprod/>.

Any use of trade, firm, or product names is for descriptive purposes only and does not imply endorsement by the U.S. Government.

Although this information product, for the most part, is in the public domain, it also may contain copyrighted materials as noted in the text. Permission to reproduce copyrighted items must be secured from the copyright owner.

Suggested citation:

Kazacos, K.R., 2016, *Baylisascaris* Larva Migrans: U.S. Geological Survey Circular 1412, 122 p., 3 appendixes, <http://dx.doi.org/10.3133/cir1412>.

Library of Congress Cataloging-in-Publication Data

Names: Kazacos, Kevin R., author.

Title: Baylisascaris larva migrans / by Kevin R. Kazacos.

Description: Reston, Virginia : United States Department of the Interior, U.S. Geological Survey, 2016. | Series: U.S. Geological Survey circular ; 1412

Identifiers: LCCN 2016009973 | ISBN 9781411340299

Subjects: LCSH: Raccoons as carriers of disease. | Baylisascaris procyonis. | Raccoon--Parasites.

Classification: LCC RA641.R15 K38 2016 | DDC 614.5/554--dc23

LC record available at <https://lccn.loc.gov/2016009973>

ISSN 1067-084X (print)
ISSN 2330-5703 (online)

Foreword

C. van Riper, III, R.C. Abbott, M. Friend, and C. Bunck

"Let both sides seek to invoke the wonders of science instead of its terrors. Together let us explore the stars, conquer the deserts, eradicate disease, tap the ocean depths, and encourage the arts and commerce."

John F. Kennedy, from his Presidential inaugural address on January 20, 1961

Disease emergence in wildlife since the late 1900s has been of unprecedented scope relative to geographic areas of occurrence, wildlife species affected, and the variety of pathogens involved (Friend, 2006; Daszak and others, 2000). This treatise on *Baylisascaris larva migrans* highlights the recent emergence of a zoonotic disease that over the past 35 years has evolved and progressed as both an animal and human disease. Like many new zoonotic diseases in humans in recent years, the emergence of baylisascariasis is a result of our densely populated, highly mobilized, and environmentally disrupted world. As towns and cities expand, and wildlife populations increase, the wild land-urban interface broadens and human associations with wildlife become increasingly frequent. With geographic distance and isolation no longer meaningful barriers, the opportunities for once isolated diseases to spread have never been greater. Dealing with emerging diseases requires the ability to recognize pathogens when they first appear and to act appropriately. Because outbreaks often are evident in the nonhuman components of the environment before humans are affected, understanding our environment and associated "sentinel" wildlife is a prerequisite to protecting human health.

Increasingly, society is recognizing that parasitic zoonoses are an important component of emerging global infectious diseases (Daszak and Cunningham, 2002), not only for wildlife but for human populations. Because over 50 percent of the pathogens involved with human disease have had their origins in wild animal populations (Daszak and others, 2000; World Health Organization, 2004), there is more recognition than ever before of the need to better integrate the disciplines of human and animal health to address the phenomenon of infectious disease emergence and resurgence. Recognizing the need to document the present status of zoonotic diseases, the U.S. Geological Survey (USGS) instituted a series of USGS Circulars on emerging zoonotic diseases. This summary of baylisascariasis is the eighth in the series.

Zoonotic diseases, such as baylisascariasis, are receiving increasing attention as components of disease emergence and resurgence (Kazacos, 2001). Baylisascariasis is caused by the roundworm *Baylisascaris procyonis* and is one of the more recent zoonotic disease developments. This disease remains one of the least known and poorly understood zoonotic diseases, yet over the past several decades it has become widespread. It originated in wildlife species and is now well established as a human malady. Baylisascariasis is transmitted to humans via consumption of contaminated feces, and the role of wildlife (primarily raccoons) in this transmission process is becoming more clearly known and is outlined in this report. Currently, over 50 percent of the raccoons in the United States are infected, and a smaller percentage in Europe is infected. Because

raccoons have been relocated from the United States to Europe and Asia, this zoonotic disease also causes problems in wildlife species across the globe as well as being a major cause of concern for human health. Future generations of humans will continue to be jeopardized by *Baylisascaris* infections in addition to many of the other zoonotic diseases that have emerged during the past century. Through monitoring *Baylisascaris* infection levels in wildlife populations, we will be better able to predict future human infection levels of this important zoonotic disease.

"In examining disease, we gain wisdom about anatomy and physiology and biology. In examining the person with disease, we gain wisdom about life."

Oliver Sacks

References Cited

- Daszak, P., and Cunningham, A.A., 2002, Emerging infectious diseases: A key role for conservation medicine, *in* Aguirre, A.A., Ostfeld, R.S., House, C.A., Tabor, G.M., and Pearl, M.C., eds., Conservation medicine: Ecological health in practice: New York, Oxford University Press, p. 40–61.
- Daszak, P., Cunningham, A.A., and Hyatt, A.D., 2000, Emerging infectious diseases of wildlife—Threats to biodiversity and human health: Science, v. 287, p. 443–449.
- Friend, M., 2006, Disease emergence and reemergence: The wildlife-human connection: U.S. Geological Survey Circular 1285, 388 p.
- Kazacos, K.R., 2001, *Baylisascaris* and related species, *in* Samuel, W.M., Pybus, M.J., and Kocan, A.A., eds., Parasitic diseases of wild mammals (2nd ed.): Ames, Iowa State University Press, p. 301–341.
- World Health Organization, 2004, Expert consensus, *in* Contruvo, J.A., Dufour, A., Rees, G., Bartram, J., Carr, R., Cliver, D.O., Craun, G.F., Fayer, R., and Gannon, V.P.J., eds., Waterborne zoonoses: Identification, causes and control: London, IWA Publishing, p. 3–16.

Contents

Foreword	iii
Acknowledgments	x
Overview.....	1
Background.....	1
Causative Agent.....	11
Geographic Distribution.....	14
Patterns and Trends	26
Species Susceptibility.....	31
Human Infections.....	31
Animal Infections	42
Raccoons.....	42
Paratenic Hosts.....	42
Infecting Dose and Onset of Disease	57
Clinical Signs	58
Granuloma Formation.....	61
Obtaining a Diagnosis	62
Disease Ecology.....	66
Points to Ponder.....	72
Disease Prevention and Control.....	73
Reducing Environmental Contamination.....	73
Depopulation and Removal	73
Anthelmintic Baiting	76
Preventing Contact with Contaminated Areas or Articles.....	76
Education.....	77
Treatment	77
Intestinal Worms	77
Migrating Larvae.....	78
Preventive Treatment.....	78
References Cited.....	84
Glossary.....	102
Appendix 1. Common and scientific names of animals cited	110
Appendix 2. Cases of <i>Baylisascaris</i> neural larva migrans in pets	117
Appendix 3. Cases of <i>Baylisascaris</i> neural larva migrans in animal facilities.....	118

Topic Highlight Boxes

A History of *Baylisascaris* Neural Larva Migrans5

A History of *Baylisascaris* Ocular Larva Migrans9

Life Cycle of *Baylisascaris procyonis*12

Other Hosts of Adult *Baylisascaris procyonis*29

Clinical Disease in Humans37

Diagnosis of *Baylisascaris* Neural Larva Migrans.....63

Latrines and Eggs—This is the Dangerous Part67

Plight of the Allegheny Woodrat74

Decontamination Procedures for *Baylisascaris* Eggs79

Coping with *Baylisascaris* Neural Larva Migrans—
From Individual People, to Wildlife Populations, to Organizations81

Figures

1. Photograph showing adult *Baylisascaris procyonis* roundworms from an
Indiana raccoon.....11

2. Photographs showing common raccoon.....14

3. Map showing distribution of the common raccoon in North and Central America15

4. Map showing distribution of the common raccoon in Europe.....15

5. Map showing distribution and general prevalence of *Baylisascaris procyonis* in
raccoons in the United States and Canada.....23

6. Map showing numbers and locations of animal cases and outbreaks of
Baylisascaris larva migrans in the United States and Canada.....24

7. Map showing locations of human cases of *Baylisascaris* larva migrans in the
United States and Canada.....25

8. Diagram showing the life cycle of *Baylisascaris procyonis*43

9. Photographs showing mammals affected with *Baylisascaris procyonis* neural
larva migrans58

10. Photographs showing the sequence of clinical neural larva migrans in a wild gray
squirrel.....59

11. Photograph showing abnormal circling behavior of a mouse or vole in the snow
along the Bighorn River near Worland, Wyoming, likely caused by *Baylisascaris*
neural larva migrans59

12. Photographs showing birds affected with *Baylisascaris procyonis* neural larva
migrans.....60

13. Photograph showing larval granulomas on the intestinal tract of a hamster with
B. columnaris neural larva migrans.....61

14. Diagram showing areas near homes where humans and animals are at risk of
contacting raccoon feces containing *B. procyonis* eggs.....66

Tables

1. Mammals naturally and (or) experimentally affected by <i>Baylisascaris</i> neural larva migrans as of 2015	2
2. Birds naturally and (or) experimentally affected by <i>Baylisascaris</i> neural larva migrans as of 2015	3
3. Taxonomy of <i>Baylisascaris</i> spp.	11
4. <i>Baylisascaris</i> species and their primary hosts.....	11
5. Location, prevalence, and numbers of intestinal <i>Baylisascaris procyonis</i> in raccoons	16
6. Location, type of infection, number of animals infected, and numbers of intestinal <i>Baylisascaris procyonis</i> , <i>B. potosis</i> , or <i>Baylisascaris</i> spp. in nonraccoon definitive hosts.....	28
7. Primates seropositive for <i>Baylisascaris</i> larva migrans.....	32
8. Cases of <i>Baylisascaris</i> neural larva migrans in humans	34
9. Cases of <i>Baylisascaris</i> ocular larva migrans-diffuse unilateral subacute neuroretinitis in humans.....	40
10. Rodents with naturally occurring <i>Baylisascaris</i> neural larva migrans	44
11. Rabbits with naturally occurring <i>Baylisascaris</i> neural larva migrans	47
12. Carnivores with naturally occurring <i>Baylisascaris</i> neural larva migrans	48
13. Primates with naturally occurring <i>Baylisascaris</i> neural larva migrans	49
14. Miscellaneous mammals with naturally occurring <i>Baylisascaris</i> neural larva migrans.....	50
15. Gamebirds with naturally occurring <i>Baylisascaris</i> neural larva migrans.	50
16. Perching birds with naturally occurring <i>Baylisascaris</i> neural larva migrans.....	51
17. Wading birds, shorebirds, diving birds, and waterfowl with naturally occurring <i>Baylisascaris</i> neural larva migrans	51
18. Parrots with naturally occurring <i>Baylisascaris</i> neural larva migrans	52
19. Flightless birds with naturally occurring <i>Baylisascaris</i> neural larva migrans	53
20. Miscellaneous birds with naturally occurring <i>Baylisascaris</i> neural larva migrans	54
21. Animals experimentally susceptible to <i>Baylisascaris</i> neural larva migrans.....	55
22. Clinical signs of <i>Baylisascaris</i> neural larva migrans in small mammals.....	58
23. Clinical signs of <i>Baylisascaris</i> neural larva migrans in birds.....	60
24. Examples of locations of <i>Baylisascaris</i> larval granulomas in mammals	62

Conversion Factors

International System of Units to Inch/Pound

Multiply	By	To obtain
Length		
inch (in.)	2.54	centimeter (cm)
inch (in.)	25.4	millimeter (mm)
mile (mi)	1.609	kilometer (km)

International System of Units to Inch/Pound

Multiply	By	To obtain
Length		
centimeter (cm)	0.3937	inch (in.)
millimeter (mm)	0.03937	inch (in.)
Area		
hectare (ha)	2.471	acre
hectare (ha)	0.003861	square mile (mi ²)
Mass		
gram (g)	0.03527	ounce, avoirdupois (oz)

Temperature in degrees Celsius (°C) may be converted to degrees Fahrenheit (°F) as follows:
 $^{\circ}\text{F} = (1.8 \times ^{\circ}\text{C}) + 32$

Temperature in degrees Fahrenheit (°F) may be converted to degrees Celsius (°C) as follows:
 $^{\circ}\text{C} = (^{\circ}\text{F} - 32) / 1.8$

A micrometer (μm) is a unit of measurement of the sizes of cells and bacteria. One micrometer is equal in length to one-thousandth of a millimeter.

Words shown in **bold** are defined in the glossary.

Abbreviations

CDC	Centers for Disease Control and Prevention
CNS	Central nervous system
CSF	Cerebrospinal fluid
DUSN	Diffuse unilateral subacute neuroretinitis
ELISA	Enzyme-linked immunosorbent assay
LM	Larva migrans
MRI	Magnetic resonance imaging
NLM	Neural larva migrans
NWHC	National Wildlife Health Center
OLM	Ocular larva migrans
PI	Postinfection
VLM	Visceral larva migrans
USGS	U.S. Geological Survey

Acknowledgments

This publication is based on many years of research, investigation, research collaboration, and assistance from many individuals spanning a wide variety of professions and disciplines. These include numerous veterinarians, physicians, pathologists, diagnosticians, wildlife and exotics biologists, public health officials, parasitology researchers, students, staff, animal owners, human patients and their families, and others I have worked with. I thank them all for their generosity, cooperation, diligence, and assistance in providing and sharing information, giving access to case and reference material, collecting and providing samples, processing specimens, and allowing us to learn more about this exceptionally interesting parasite. Without everyone's help, the extent of our progress would not have been possible, and it is sincerely appreciated. As with many things in life, my long association with *Baylisascaris* resulted from serendipity, based on a very interesting case that crossed my desk. Who would think that more than 35 years later I would still be working on it and that with the help of my numerous colleagues, we would gain such a great understanding of the importance of this devastating parasite? My sincere thanks to all.

Special thanks to Rachel C. Abbott for her editorial suggestions and assistance in the development and organization of this publication.



The author with a common raccoon.
(Photo by Sam Royer)

Baylisascaris Larva Migrans

By Kevin R. Kazacos¹

“.....the experiments reported here suggest that *B. procyonis* should be considered dangerous to man until proved otherwise.” (Kazacos, Wirtz, and others, 1981)

“The evidence presented overwhelmingly supports the conclusion that this patient died of *Baylisascaris* eosinophilic meningoencephalitis.” (Huff and others, 1984)

Synonyms

Baylisascariasis, baylisascariosis, **raccoon** roundworm infection, raccoon **ascarid** infection, raccoon roundworm **encephalitis**, Waschbärenspulwurm Infektionen (German)

Overview

Baylisascaris procyonis, the common raccoon roundworm or ascarid, an intestinal **parasite**, is the most commonly recognized cause of **clinical larva migrans (LM)** in animals, a condition in which an immature **parasitic** worm or **larva** migrates in a **host** animal's tissues, causing obvious disease, but the larva does not develop to the adult **stage**. Infection with *B. procyonis* is best known as a cause of fatal or severe **neurologic disease** that results when the **larvae** invade the brain, the spinal cord, or both; this condition is known as **neural larva migrans (NLM)** and, historically, **cerebrospinal nematodiasis**. NLM has been seen in over 150 **species** of **mammals** and **birds** in North America and elsewhere (tables 1 and 2).

Baylisascariasis is a **zoonotic** disease, that is, one that is transmissible from animals to humans. In humans, *Baylisascaris procyonis* can cause damaging **visceral (VLM)**, **ocular (OLM)**, and neural larva migrans (Sorvillo and others, 2002; Murray and Kazacos, 2004; Gavin and others, 2005; Wise and others, 2005; Shafir and others, 2006; Saffra and others, 2010; Kazacos and others, 2013; Singaravelu and others, 2016). Due to the ubiquity of infected raccoons around humans, there is considerable human exposure and risk of infection with this parasite (Roussere and others, 2003; Page, Anchor, and others, 2009). In North America, *Baylisascaris* has gained notoriety

as a cause of **eosinophilic meningoencephalitis** mainly in children, and human cases are being increasingly recognized (Murray, 2004; Murray and Kazacos, 2004; Gavin and others, 2005; Perlman and others, 2010; Kazacos and others, 2013). The remarkable disease-producing capability of *B. procyonis* in animals and humans is one of the most significant aspects of the biology of ascarids (large roundworms) to come to light in recent years (Kazacos, 2001). Infection with *B. procyonis* has important health implications for a wide variety of free-ranging and captive wildlife, zoo animals, domestic animals, as well as human beings, on both an individual and **population** level (Page, 2013). Other closely related ascarids, for example, *B. columnaris* of **skunks** and *B. melis* of badgers, are also potential causes of clinical larva migrans in animals and humans.

Background

Baylisascaris procyonis was first reported during the 1930s in raccoons in the New York Zoological Park (McClure, 1933) and on a fur farm in Minnesota (Olsen and Fenstermacher, 1938). At the time, the parasite was considered to be *Ascaris columnaris*, which had been previously described in skunks. It was later described as a distinct species (*Ascaris procyonis*) based on worms collected from raccoons in Poland (Stefański and Żarnowski, 1951). Subsequently, the parasite was renamed and included in the newly erected **genus** *Baylisascaris* (Sprent, 1968).

Within the last 60 or so years, and especially the last 35, baylisascariasis has evolved and progressed as both an animal and human disease. In the late 1940s and early 1950s, Drs. Jack Tiner and John F.A. Sprent did considerable research on **larval** migration, larval distribution in **mice**, growth of the larvae, and **central nervous system (CNS)** disease capability, and compared the raccoon and skunk parasites to other **carnivore** ascarids that had similar **somatic** migration within the body tissues of **paratenic** (or **transport**) **hosts** (Tiner, 1949, 1951, 1952a,b, 1953a,b; Sprent, 1951, 1952a,b, 1953a,b, 1955). Their excellent early work set the stage for the clinical importance of *Baylisascaris*. A few naturally occurring cases and outbreaks of clinical NLM were described in the 1960s and 1970s but, especially in early reports, the parasites involved were not conclusively identified. Concerning

¹. Professor Emeritus, Purdue University College of Veterinary Medicine

2 *Baylisascaris* Larva Migrans

Table 1. Mammals naturally and (or) experimentally affected by *Baylisascaris* neural larva migrans as of 2015.

[N, naturally susceptible; E, experimentally infected]

Rodents (39 species: 32 naturally susceptible, 16 experimentally infected)		
House mouse, wild (N, E)	House mouse, laboratory mouse (E)	White-footed mouse (N, E)
Deer mouse (N)	Brush mouse (N)	California pocket mouse (N)
Western harvest mouse (E)	Meadow jumping mouse (N, E)	Meadow vole (E)
Prairie vole (E)	Norway or laboratory rat (E)	Allegheny woodrat (N; E)
Dusky-footed woodrat (N)	Hispid cotton rat (E)	Mongolian gerbil (E)
Muskrat (N)	Golden hamster (N, E)	Eastern chipmunk (N, E)
Eastern gray squirrel (N, E)	Eastern fox squirrel (N)	Red-tailed squirrel (N)
American red squirrel (N)	Prevost's squirrel (N)	Douglas squirrel (N)
Thirteen-lined ground squirrel (N)	California ground squirrel (N)	Black-tailed prairie dog (N)
Woodchuck (N, E)	Western pocket gopher (N)	Botta's pocket gopher (N)
Guinea pig (domesticated) (N, E)	Patagonian mara (N)	Capybara (N)
Long-tailed chinchilla (N)	North American porcupine (and western Canadian subspecies; N)	Brazilian porcupine (N)
North American beaver (N)	Mountain beaver (N)	Nutria (N)
Hares, rabbits, and pikas (3 species: all naturally susceptible, 2 experimentally infected)		
Eastern cottontail (N, E)	Desert cottontail (N)	European rabbit (domesticated; N, E)
Carnivores (7 species: 5 naturally susceptible, 3 experimentally infected)		
Domestic dog (N, E)	Red (silver) fox (N)	American badger (N)
Southern sea otter (N)	Long-tailed weasel (N)	Least weasel (E)
Domestic ferret (E)		
Primates (24 species: 22 naturally susceptible, 3 experimentally infected)		
Black-and-white ruffed lemur (N)	Red ruffed lemur (N)	Ring-tailed lemur (N)
White-headed lemur (N)	Coquerel's giant mouse lemur (N)	Mohol bushbaby (N)
White-headed marmoset (N)	Black-mantled tamarin (N)	Red-handed (Midas) tamarin (N)
Emperor tamarin (N)	Golden-headed lion tamarin (N)	Cottontop tamarin (N)
Squirrel monkey (E)	De Brazza's monkey (N)	Spider monkey (N)
White-eared titi monkey (N)	Mantled guereza (N)	Japanese macaque (N)
Rhesus macaque (N)	Crab-eating macaque (N, E)	Olive baboon (E)
White-handed gibbon (N)	Bornean orangutan (and hybrid; N)	Human (N)
Marsupials (5 species: all naturally susceptible)		
Red kangaroo (N)	Yellow-footed rock wallaby (N)	Woylie (N)
Long-nosed potoroo (N)	Bennett's wallaby (N)	
Bats (2 species: both naturally susceptible)		
Indian flying fox (N)	Rodrigues flying fox (N)	
Ungulates (2 species: both naturally susceptible)		
Domestic sheep (N)	Domestic cow (N)	

Table 2. Birds naturally and (or) experimentally affected by *Baylisascaris neural larva migrans* as of 2015.

[N, naturally susceptible; E, experimentally infected]

Domestic and wild gamebirds (11 species: all naturally susceptible, 1 experimentally infected)		
Domestic chicken (N, E)	Chukar (N)	Ruffed grouse (N)
Common pheasant (N)	Wild turkey (N)	Indian peafowl (N)
Northern bobwhite (N)	California quail (N)	Australian brush turkey (N)
Rock partridge (N)	Helmeted guineafowl (N)	
Perching birds (14 species: all naturally susceptible)		
House sparrow (N)	House finch (N)	Canary (N)
Bushtit (N)	Spotted towhee (N)	Loggerhead shrike (N)
California thrasher (N)	Northern cardinal (N)	Northern mockingbird (N)
American robin (N)	European starling (N)	Blue jay (N)
Western scrub jay (N)	American crow (N)	
Parrots (29 species: all naturally susceptible, 1 experimentally infected)		
Budgerigar (N)	Blue-and-yellow macaw (N)	Scarlet macaw (N)
Red-and-green macaw (N)	Military macaw (N)	Eastern rosella (N)
Blue-fronted Amazon (N)	Yellow-headed Amazon (N)	Yellow-naped Amazon (N)
Cuban Amazon (N)	Red-crowned Amazon (N)	Thick-billed parrot (N)
Burrowing parrot (N)	African grey parrot (N)	Blue-crowned parakeet (N)
Orange-fronted parakeet (N)	Sun parakeet (N)	Rosy-faced lovebird (N)
Rainbow lorikeet (N)	Swainson's lorikeet (N)	Yellow-backed lorikeet (N)
Ornate lorikeet (N)	Marigold (Edward's) lorikeet (N)	Cockatiel (N, E)
Galah cockatoo (N)	Red-tailed black cockatoo (N)	Salmon-crested cockatoo (N)
White (umbrella) cockatoo (N)	Hybrid of blue-and-yellow and scarlet macaw (N)	
Pigeons and doves (3 species: all naturally susceptible)		
Rock pigeon (N)	Mourning dove (N)	Diamond dove (N)
Woodpeckers (1 species: naturally susceptible)		
Northern flicker (N)		
Roadrunners (1 species: naturally susceptible)		
Greater roadrunner (N)		
Mousebirds (2 species: both naturally susceptible)		
Speckled mousebird (N)	Blue-naped mousebird (N)	
Hornbills and Hoopoe (1 species: naturally susceptible)		
Northern red-billed hornbill (N)		
Owls (1 species: naturally susceptible)		
Barn owl (N)		
Wading birds and waterfowl (6 species: 5 naturally susceptible, 1 experimentally infected)		
Black-crowned night heron (N)	Sanderling (N)	Inca tern (N)
Mallard X (N)	Domestic duck (E)	Crested screamer (N)
Flightless birds (3 species: all naturally susceptible)		
Emu (N)	Ostrich (N)	Greater rhea (N)

paratenic hosts of *Baylisascaris*, such as small mammals and birds, these used to be called **intermediate hosts** (Kazacos, 1983a, 1986, 2001); however, larval development, specifically a larval molt to a subsequent stage, has never been found in them (D.D. Bowman, written commun., 2015), indicating that no required or essential development takes place, so they instead should be called paratenic hosts.

Additional research at the Purdue University College of Veterinary Medicine in the 1980s indicated that *B. procyonis* was highly **pathogenic** and dangerous, as it killed nearly every animal species and individual that was infected, including **primates** (Kazacos, 1981; Kazacos, Wirtz, and others, 1981; Kazacos, Vestre, and Kazacos, 1984; Wirtz, 1981, 1982; Kazacos and Wirtz, 1983). Surprisingly, fewer natural cases than expected were recognized, given the parasite's ability to cause disease (**pathogenicity**) and its widespread occurrence in raccoons. However, the diagnosis was most likely missed because of a diagnostic focus on rabies. Every year in the United States and Canada, thousands of **rodents** and **rabbits** suffering from nervous system disease were (and still are) submitted to diagnostic laboratories or health departments, but they were primarily tested as rabies suspects, not for *Baylisascaris* (Fitzpatrick and others, 2014). As one would expect, almost all (99 percent) of these animals were negative for rabies, which begged the question as to what they were actually suffering from. Unfortunately, the brain and other tissues were then unavailable for further testing. When similar animals were examined for *Baylisascaris* larvae and other causes, NLM was found to be a common and widespread cause of their neurologic disease (Richter and Kradel, 1964; Swerczek and Helmboldt, 1970; Fleming and Caslick, 1978; Kazacos, Appel, and Thacker, 1981; Roth and others, 1982). These diagnoses and documentation of many other cases (for example, Richardson and others, 1980; Reed and others, 1981; Koch and Rapp, 1981; Kazacos, 1982; Kazacos and others, 1982; Kazacos, Winterfield, and Thacker, 1982; Kazacos, Reed, and others, 1983; Kazacos, Reed, and Thacker, 1986; Kazacos, Fitzgerald, and Reed, 1991; Larson and Greve, 1983; Myers and others, 1983; Dixon and others, 1988; Thomas, 1988; Medway and others, 1989; Sanford, 1991; Kwiecien and others, 1993) prompted a reconsideration of diagnostic protocols for such animals in laboratories across North America,

with *Baylisascaris* NLM given much stronger consideration. In addition, considerable research was initiated on the **prevalence** and natural ecology of *Baylisascaris*, including how it is maintained and transmitted in nature.

The significant zoonotic potential of *B. procyonis* was recognized early on, and studies of the infection in two species of nonhuman primates were conducted (Kazacos, Wirtz, and others, 1981; Kazacos, Vestre, and Kazacos, 1984; Kazacos and others, 1985). The infecting doses were relatively low and easily transmittable to young children, which further put the zoonotic risk of *B. procyonis* into perspective. During this time, cases of human OLM and NLM were identified, and the NLM cases conclusively linked to *B. procyonis* from raccoons (Raymond and others, 1978; Gass and Braunstein, 1983; Huff and others, 1984; Fox and others, 1985). As would be expected for a previously unknown human disease, other earlier cases in humans that matched a probable diagnosis of baylisascariasis were identified in the literature, and these are now considered to be additional human cases of *Baylisascaris* NLM and OLM, including one from Europe (Parsons, 1952; Schrott, 1961; Anderson and others, 1975).

Since the 1970s, the parasite has been increasingly identified as a cause of animal and human disease. Over 2,400 cases of raccoon roundworm encephalitis in animals and 25 cases in humans have been published or reported (Kazacos, 2001; Kazacos, Gavin, and others, 2002; Schultz, 2002; Murray and Kazacos, 2004; Cheney, 2005; Chris, 2005; Gavin and others, 2005; Shafir and others, 2006; Pai and others, 2007; Reilly, 2008; Chun and others, 2009; Hajek and others, 2009; Kelly and others, 2009, 2012; Moore, 2009; Mehta and others, 2010; Perlman and others, 2010; Ciarlini and others, 2011; Hung and others, 2012; Haider and others, 2012; Kazacos and others, 2013) (table 8), and additional cases of animal and human NLM as well as numerous cases of **covert** or **subclinical** infection as determined through **serology** have also been identified (Cunningham and others, 1994; Brinkman and others, 2003; K.R. Kazacos, unpub. data, 1995–2010). In addition, the parasite has progressed from a questioned cause of human eye disease to a well-known cause of human OLM and the primary cause of the large **nematode** variant of the ocular syndrome, **diffuse unilateral subacute neuroretinitis (DUSN)**.

A History of *Baylisascaris* Neural Larva Migrans

The stage was set for *Baylisascaris* to enter the scene as an agent of animal and human disease when two pioneering parasitologists, Dr. Jack D. Tiner and Dr. John F. A. Sprent, began examining the biology of larval migration due to these parasites in the late 1940s and early 1950s (see references). It was their research that showed *B. procyonis* and *B. columnaris* larvae aggressively migrate through somatic tissues and tend to cause severe clinical central nervous system disease (neural larva migrans, NLM) in paratenic hosts. Dr. Tiner worked primarily with *B. procyonis* of raccoons and Dr. Sprent with *B. columnaris* of skunks, which previously were considered the same or similar species from the two respective hosts. They also worked with other species, such as *B. melis* of badgers, *B. transfuga* of bears, *B. devosi* of weasels, and *B. tasmaniensis* of Tasmanian devils. Their work was meticulous, intriguing, and sometimes downright scary. Indeed, a graduate student roommate of Dr. Tiner was quite concerned about what Jack was working on, since his mice would circle, fall over, and die of nervous system disease. And then there were the wild house mice in the lab building that also came down with it, apparently having gotten into some of the egg-laden peanut butter used to infect the experimental mice. The other students tended to give Jack and his animals a wide berth.

Tiner's and Sprent's work showed differences in the pathogenicities of the raccoon and skunk ascarids and a greater disparity between these two species and the bear, weasel, dog, and cat ascarids as causes of clinical NLM. They found that *Baylisascaris* of raccoons and skunks are aggressive migrators whose larvae enter the tissues of mice and other rodents soon after oral infection with infective eggs. As part of this migration, small numbers (approximately 5–7 percent) of larvae enter the brain, but because of their rapid growth and aggressiveness, they produce considerable damage to the brain, resulting in clinical disease (Tiner, 1953b; Sprent, 1955). The raccoon ascarid was about 20 times more pathogenic than the skunk ascarid, whose larvae were walled off more readily by the host and thus were better tolerated; however, the skunk roundworm could still produce similar brain disease in some mice. Tiner (1953a,b) also found that the badger roundworm (*B. melis*) was a particularly pathogenic species in causing NLM, and Sprent (1952a, 1953a,b, 1955) showed that the ascarids of bears, weasels, and dogs were not nearly as pathogenic as the others. Based on the experimental work of Tiner and Sprent, another famous parasitologist, Dr. Paul Beaver, first alluded to the zoonotic potential of *Baylisascaris* and included these parasites in his discussion of larva migrans and paratenesis (Beaver, 1969). In addition to studying migration and neural

pathogenicity, Tiner first noted the relevance of *B. procyonis* as a cause of natural disease in animal populations and studied the parasite in squirrels in Illinois woodlots. Tiner estimated that *B. procyonis* was responsible for as much as 5 percent of natural rodent mortality in woodlots where raccoons were common (Tiner, 1954). Despite the excellent early research of these two scientists, many still viewed these parasites as interesting curiosities, and the widespread importance of *Baylisascaris* as disease agents would remain hidden until later.

Three cases or outbreaks of naturally occurring clinical NLM due to *Baylisascaris* were described in the 1960s and a dozen more in the 1970s, in woodchucks, squirrels, long-tailed chinchillas, beavers, nutria, rabbits, and several avian species (Richter and Kradel, 1964; Kelly and Innes, 1966; Fritz and others, 1968; Swerczek and Helmbolt, 1970; Schueler, 1973; Church and others, 1975; Dade and others, 1975, 1977; Nettles and others, 1975; Helfer and Dickinson, 1976; Jacobson and others, 1976; Fleming and Caslick, 1978; Sass and Gorgacz, 1978; Winterfield and Thacker, 1978; Fleming and others, 1979). Again, they were viewed for the most part as pathogenic curiosities, and in early cases, the identification of the parasite and the source of the infection were both lacking. Sprent (1968) had described the new genus *Baylisascaris* and listed the known species, but it took some time for this to become widely known. Later papers indicated more strongly the broader importance of the parasites in causing larger clinical outbreaks (Dade and others, 1975, 1977; Nettles and others, 1975; Jacobson and others, 1976).

In 1979, the owner of a poultry operation in central Indiana was steadily losing birds to rapidly progressive central nervous system (CNS) disease: 115 birds in the first week, 66 in the second, 109 in the third, etc. (A). Birds were submitted to the Indiana Animal Disease Diagnostic Laboratory, but the cause was undetermined.



A. Chickens suffering from *Baylisascaris* neural larva migrans. (Photo by Sam Royer)

A History of *Baylisascaris* Neural Larva Migrans

Viral encephalitis was a possibility because the birds had not been vaccinated against Newcastle disease. However, **histological** examination of brain tissue revealed lesions that looked like something had migrated through the brain. Upon examining sequential thin sections of the brains of several birds, multicellular parasites were found in the brain tissue and were identified as large ascarid larvae (*B*).

Living larvae were **isolated** from the brains of other birds by using a **Baermann funnel** (*C*). The parasites were identified as larvae of *Baylisascaris*, most likely *B. procyonis*.

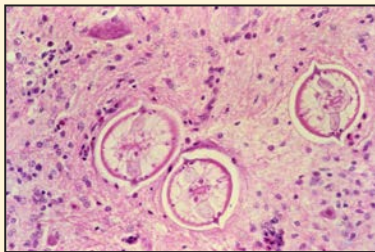

B. Histology of cross-sections of *Baylisascaris* larvae in chicken brain. (Photo by Kevin Kazacos and Sam Royer)

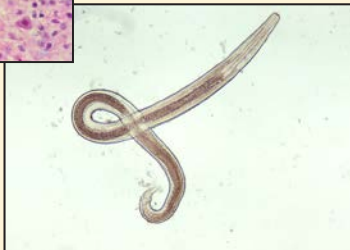

C. Baylisascaris larva recovered from brain of chicken. (Photo by Kevin Kazacos and Sam Royer)

The owner continued to lose birds, although fatalities were decreasing by the sixth week. The birds were housed in a total confinement building, with little human and no animal traffic into the poultry house. The owner was presented with a list of carnivores (dogs, cats, raccoons, skunks, weasels, foxes, coyotes, and bears), and asked if there might be any contact with any of them. He immediately picked out raccoons, and said he had a terrible problem with them denning and defecating in his straw loft (*D, E*). This was the same straw he had unwittingly used as litter in his poultry house, revealing how the birds were becoming infected. *B. procyonis* eggs were identified in the raccoon feces from the straw loft, and the owner was advised to 1) not use any more of the contaminated straw, 2) remove the birds and carefully clean out all of the material from the poultry house and straw loft and burn it, and 3) prevent any further raccoon incursions and contamination. He did this right away; losses essentially ceased by the end of the seventh week, and subsequent groups of birds did not become infected. In total, the owner lost 622 birds over the 7-week period, and until recently this remained the largest outbreak of *Baylisascaris* encephalitis ever recorded (Richardson and others, 1980).

One and a half years later, similar lesions and parasites were seen in bobwhites with neurologic disease (*F*). The bobwhites were from a group of 85 that had access to a 12-by-24 foot dirt pen in which three baby raccoons had been housed previously for three months (*G*). In short order, all of the birds died from CNS disease (Reed and others, 1981). Subsequent investigation indicated that even though the raccoons were lightly infected with *Baylisascaris*, they were shedding 1,300–5,400 eggs per gram of feces and had contaminated the pen with an estimated 155,593,800 eggs (Kazacos, 1982), ensuring the death of all of the birds from NLM. Indeed, Tiner and Sprent had shown that a single larva in the brain of a small rodent was fatal.

Within two years of the original outbreak, several additional cases were identified: a woodchuck submitted as a rabies suspect, a brushturkey from the Indianapolis Zoo, an emu (with *B. columnaris*), and domestic rabbits suffering high mortality (again, contaminated straw was the source) (Kazacos, Appel, and Thacker, 1981; Kazacos, Kazacos, and others, 1982; Kazacos, Winterfield, and Thacker, 1982; Kazacos and others, 1983). Mice, hamsters, rats, gray squirrels, chickens, ducks, ferrets, a chipmunk, woodchucks, least weasel, squirrel monkeys, and crab-eating macaques were experimentally infected with *B. procyonis* eggs (*H, I*), and nearly all died with severe CNS disease (Kazacos, 1981, 1983a; Wirtz, 1982; Kazacos and Wirtz, 1983; Kazacos, Wirtz, and others, 1981; Kazacos, Vestre, Kazacos, and Raymond, 1984; Kazacos, Vestre, and Kazacos, 1984; Kazacos and others, 1985; Kazacos and Kazacos, 1984, Kazacos, E.A., and Kazacos, K.R., 1988).



D. Raccoon trapped from barn. (Photo by Kevin Kazacos)



E. Raccoon feces recovered from straw loft of barn. (Photo by Kevin Kazacos and Sam Royer)

A History of *Baylisascaris* Neural Larva Migrants



F. Bobwhite with *Baylisascaris* neural larva migrants. (Photo by Kevin Kazacos)



H. Mice with *Baylisascaris* neural larva migrants, ten days after experimental infection with *B. procyonis* eggs. (Photo by Kevin Kazacos and Sam Royer)



G. Pet raccoon linked to outbreak of *Baylisascaris* neural larva migrants in bobwhites. (Photo by Kevin Kazacos)

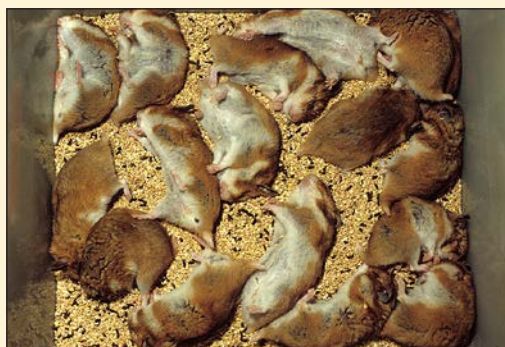

I. Hamsters with *Baylisascaris* neural larva migrants, ten days after experimental infection with *B. procyonis* eggs. (Photo by Kevin Kazacos and Sam Royer)

Research using squirrel monkeys and crab-eating macaques provided important insights into the pathogenicity of the parasite in primates and thus potentially in humans (Kazacos, Wirtz, and others, 1981; Kazacos, Vestre, and Kazacos, 1984; Kazacos and others, 1985). All of these primates died from CNS disease, and the parasites had migrated extensively throughout muscle and connective tissue, the brain, and the eyes, proving the probable danger of *B. procyonis* to humans. In addition to data on NLM, the macaques provided great insight into clinical *Baylisascaris* ocular larva migrants (OLM).

In early 1983, a child in Pennsylvania died of eosinophilic meningoencephalitis and larvae in his tissues were identified as *Baylisascaris*, for the first time ever in a human (Huff and others, 1984) (J). Cases of human OLM and diffuse unilateral subacute neuroretinitis (DUSN) were also attributed to *Baylisascaris* (Raymond and others, 1978; Gass and Braunstein, 1983; Kazacos, Vestre, Kazacos, and Raymond, 1984; Kazacos, Vestre, and Kazacos, 1984; Kazacos and others, 1985). Based on rapidly accumulating evidence,

B. procyonis was described as a cause of both animal and human disease (Kazacos, 1983a), and shortly thereafter the parasite was identified as the cause of death of a second child, in Illinois (K, L) (Fox and others, 1985). All state and territorial public health agencies and laboratory directors in the country were strongly warned in a letter about *B. procyonis* and its probable zoonotic importance in human beings (Kazacos, 1984). In a short time, *B. procyonis* had been identified conclusively for the first time in humans, identified in additional cases of NLM, implicated as a cause of human OLM and DUSN, and received much deserved national attention as a newly recognized human pathogen. Based mainly on *Baylisascaris*, but also including other parasites, neural larva migrants was introduced as a new type of larva migrants in 1994–95 (Cunningham and others, 1994; Kazacos, 1995; Kazacos and Boyce, 1989, 1995) and has been well accepted. *Baylisascaris* is now recognized internationally as a cause of animal and human disease and

A History of *Baylisascaris* Neural Larva Migrans

is routinely considered in cases of eosinophilic meningoencephalitis and OLM–DUSN in humans in North America, Europe, and Asia. Twenty-five cases of *Baylisascaris* NLM in humans have been published or reported (table 8), over a dozen additional cases are also known, and over a hundred **seropositive** individuals have been identified (table 7) (K.R. Kazacos, unpub. data, 1995–2010; Brinkman and others, 2003; Dangoudoubiyam and Kazacos, 2009; Dangoudoubiyam and others, 2011; Rascoe and others, 2013). Excellent serologic tests have been developed for this infection and are in current use in at least two national laboratories (United States and Canada). Now when infection with *Baylisascaris* is suspected, serologic confirmation of infection is usually sought without delay and aggressive treatment is initiated promptly. This has and will continue to make an important difference in the lives of those affected by this parasite.

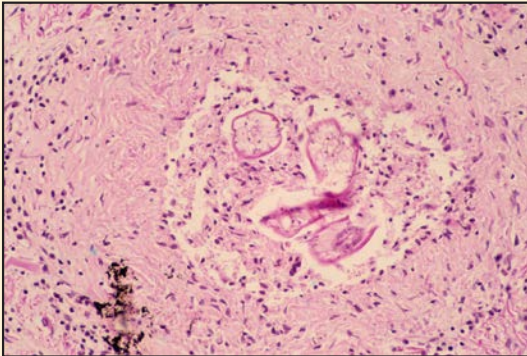

J. Histology of *Baylisascaris* larva in the brain of child with neural larva migrans in Pennsylvania. (Photo by Kevin Kazacos; specimen courtesy of Dale S. Huff)

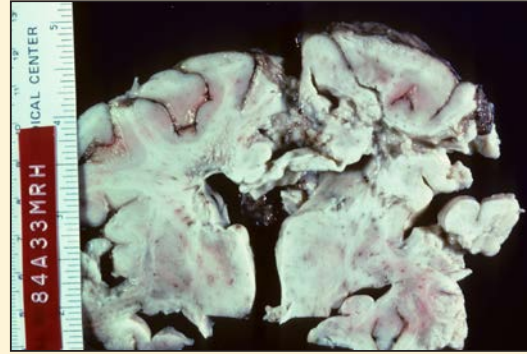

K. Areas of dead tissue in the brain of child with neural larva migrans in Illinois. (Photo by Nevenka S. Gould)

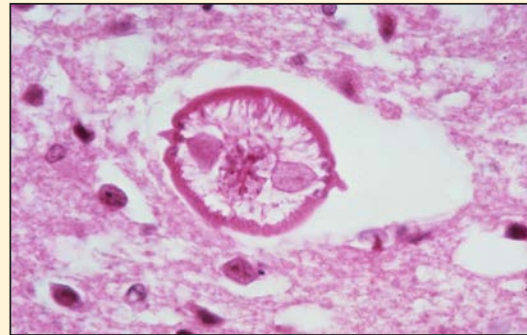

L. Histology of cross section of *Baylisascaris* larva in the brain of child with neural larva migrans in Illinois. (Photo by Nevenka S. Gould)

A History of *Baylisascaris* Ocular Larva Migrants

As a cause of human ocular larva migrans (OLM), *Baylisascaris* was quick to arrive on the scene but slower to be accepted. *Toxocara* spp. of dogs and cats were well-known causes of human OLM, having first been documented in human eyes in 1950 by pathologist Helenor Wilder (Wilder, 1950) and later identified as *Toxocara* (Nichols, 1956). *Toxocara* larvae do not grow as they migrate, remaining small (approximately 400 micrometers [μm] long by 16–18 μm in diameter), whereas *Baylisascaris* larvae grow quickly, reaching a size of 1,500–2,000 μm long by 60–80 μm in diameter in about 2 weeks (Goldberg and others, 1993). In studies of *B. procyonis* in nonhuman primates, mainly examining NLM, ophthalmoscopic examinations also were done (A), and it was found that larvae entered the eyes of every animal, producing lesions of OLM (Kazacos, Wirtz, and others, 1981; Kazacos, Vestre, Kazacos, and Raymond, 1984; Kazacos, Vestre, and Kazacos, 1984) (B, C). Previously, nematodes in the exact size range of *Baylisascaris* (1,500–2,000 μm) were found in the eyes of a 13-year-old girl in Kentucky (D) and a 23-year-old man in Michigan (Raymond and others, 1978). The girl had obtained a pet raccoon 6 weeks prior to developing visual **symptoms**, suggesting these were previously unrecognized cases of *Baylisascaris* OLM.

In 1983, evidence was presented that a previously described ocular syndrome, called diffuse unilateral subacute neuroretinitis (DUSN) (Gass and others, 1978), was caused by at least two unidentified nematodes of different sizes (Gass and Braunstein, 1983). In 12 patients primarily from the southeastern United States, the parasite measured 400–1,000 μm , and in 6 patients from the Upper Midwest, including the 2 patients mentioned above (Raymond and others, 1978), the parasite measured 1,500–2,000 μm . *B. procyonis* was suggested as the probable cause of the large nematode variant of DUSN, based on the compatible size of the larvae, similar disease development by *B. procyonis* in animals, including nonhuman primates, the geographic location of cases, and the fact that one of the patients had acquired a pet raccoon 6 weeks prior to developing ocular disease (Kazacos, Vestre, Kazacos, and Raymond, 1984; Kazacos, Vestre, and Kazacos, 1984; Kazacos, Raymond, and others, 1985).

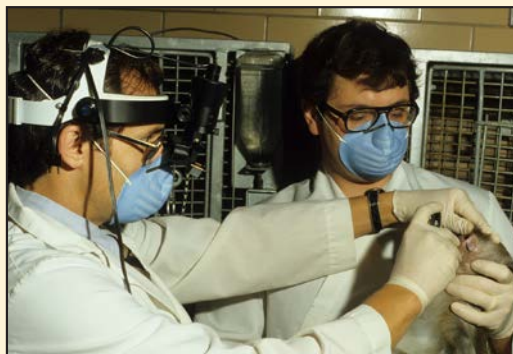

A. Kevin Kazacos (right) and Dr. W.A. Vestre performing an ophthalmoscopic exam on a macaque with NLM and OLM–DUSN. (Photo by Sam Royer)

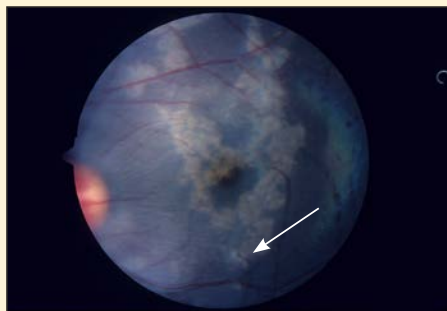

B. The interior of a macaque's eye showing larva (arrow) and migration tracks (white areas). (Photo by William A. Vestre)

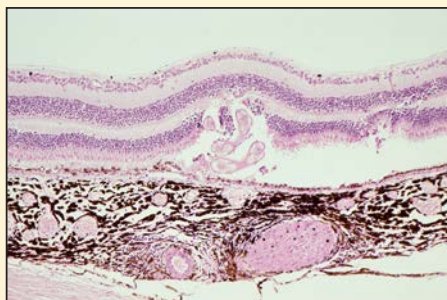

C. Histology of larva migrating in retina of macaque with OLM. (Photo by Kevin Kazacos)

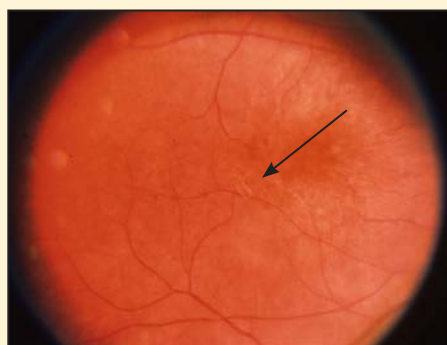

D. *Baylisascaris* larva (arrow) in the eye of a Kentucky girl. (Photo by Lawrence A. Raymond)

A History of *Baylisascaris* Ocular Larva Migrants

During the 1980s, however, this conclusion was controversial to some members of the ophthalmology community. Opponents argued that “several patients with DUSN lived in highly urban centers in the Northeast and Midwest, making exposure to raccoons highly unlikely” (Lewis, 1985). In addition, “no reported patient with DUSN has had neurologic complaints or has presented with meningoencephalitis, as occurs in both natural and experimental infestations with *B. procyonis* in all nonhost species,” and “a number of patients with DUSN have had a creeping skin eruption during their illness compatible with *Ankylostoma* [sic]..... cutaneous larva migrans is not a feature of *B. procyonis* infestation” (Lewis, 1985). None of these arguments made practical or scientific sense for discounting the involvement of *Baylisascaris* in DUSN, because:

1. raccoons are surprisingly common in major urban centers where they have been linked to both human NLM and OLM–DUSN (Perlman and others, 2010; Saffra and others, 2010; Liu and others, 2015; and table 5);
2. *B. procyonis* can cause a full range of clinical problems, from asymptomatic or covert infection at lower dosages to central nervous system (CNS) disease at higher dosages (Kazacos, 2000; Gavin and others, 2005; Kazacos and others, 2013);
3. *Baylisascaris* OLM would be similar to *Toxocara* OLM: primarily, a stand-alone disease resulting from low-level infection, with no “requirement” for concomitant NLM or CNS disease (Kazacos, Vestre, and Kazacos, 1984; Saffra and others, 2010); and
4. larva migrans affecting the skin was described for the small nematode variant of DUSN, not the large (Lewis, 1985; Gass, 1997).

Other ophthalmologists strongly supported *B. procyonis* as a cause of DUSN and shared additional OLM and DUSN cases they had seen that were probably due to *Baylisascaris* based on exposure history and the larvae that were seen. One involved a 42-year-old man in central Wisconsin who was an avid outdoorsman and had contact with a likely contaminated area (Williams and others, 1988), and another involved a 27-year-old man in Pennsylvania from an area where raccoons were common (Sivalingam and others, 1991). There was excellent morphometric, serologic, and

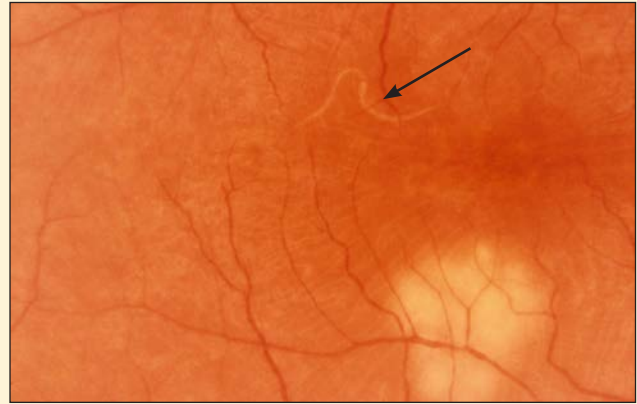

E. Baylisascaris larva (arrow) in the eye of California man, also showing first attempt at laser treatment to kill larva. (Photo by Barrett Katz)

epidemiologic support for *Baylisascaris* as the cause of OLM–DUSN in a 29-year-old man in northern California (Goldberg and others, 1993) (*E*). A 48-year-old German woman who obtained a pet raccoon also developed OLM–DUSN (Kuchle and others, 1993).

These patients all had large intraocular larvae whose size and other characteristics matched *Baylisascaris*. Among the expanding group of patients, several cases of *Baylisascaris* NLM and OLM were reported from urban centers, including seropositive cases of *Baylisascaris* NLM and OLM in an infant in Brooklyn and a teenager in New York City, one of the largest urban centers (Perlman and others, 2010; Saffra and others, 2010), *Baylisascaris* OLM–DUSN in a boy in Chicago and a man in Los Angeles (Mets and others, 2003; D.M. Hirota and others, unpub. data, 2009), NLM cases from Chicago, Los Angeles and Toronto (Gavin and others, 2002; Kazacos and others, 2002; Hajek and others, 2009) and another DUSN case in the Bronx in New York City in which the patient was positive for *Baylisascaris* antibodies in her ocular fluid (Liu and others, 2015). To date, there are 28 reported cases of OLM–DUSN in which the size of the larva, serologic testing, and (or) history implicate *Baylisascaris* as the likely cause (table 9), and many others may exist since not all cases are referred or reported. Additional experimental studies have supported the role of this parasite in OLM–DUSN (Akao and others, 2003). *Baylisascaris* is now well accepted as a cause of human OLM and the primary cause of the large nematode variant of DUSN.

Causative Agent

Baylisascaris procyonis and its relatives are large roundworms (nematodes, ascarids) (table 3) that live in the small intestine of their respective **definitive hosts** (Kazacos, 2001) (fig. 1). Species of *Baylisascaris* occur primarily in carnivores; one species (*B. laevis*) occurs in rodents (Sprent, 1968; Wu and others, 1987; Tokiwa and others, 2014) (table 4). Similar to other ascarids of terrestrial carnivores, most *Baylisascaris* species are transmitted to definitive hosts when they ingest larvae present in small mammal paratenic hosts. Direct infection by ingestion of infective eggs is also important for some species, particularly in young definitive hosts (Tiner, 1952a, 1953a; Sprent, 1953b; Sprent and others, 1973; Kazacos, 1983b, 2001; Kazacos and Boyce, 1989).

The different species of *Baylisascaris* vary in how they affect the central nervous system of paratenic hosts, and this is related to differences in how they migrate through the host's tissues and invade the brain, the growth and aggressiveness of larvae in the CNS, and the ability of the host to wall off or encapsulate the larvae. *Baylisascaris procyonis* and *B. melis* are the most pathogenic, with aggressive somatic migration and brain invasion, followed by *B. columnaris* and the others (Boyce and others, 1988b; Kazacos and Boyce, 1989; Kazacos, 2001).

Experimentally, *B. procyonis* is biologically different and more pathogenic than *B. columnaris*, requiring host ingestion of fewer infective eggs and fewer larvae in the brain to cause similar or worse clinical disease. One *B. procyonis* larva in the brain of a mouse is usually fatal, whereas five to six or more *B. columnaris* larvae in the brain are not necessarily fatal,



Figure 1. Adult *Baylisascaris procyonis* roundworms from an Indiana raccoon. (Photo by Kevin Kazacos and Sam Royer)

even when CNS signs are present (Sprent, 1952a, 1955; Tiner, 1953a,b; Clark and others, 1969; Sheppard, 1995, 1996; Sheppard and Kazacos, 1997). **Clinical signs** appear much earlier and progress much more quickly in mice infected with *B. procyonis* than with *B. columnaris*. In addition, *B. columnaris* larvae in the brain have a greater tendency to settle down and become encapsulated than do larvae of *B. procyonis* and may not produce clinical signs (Tiner, 1953a,b; Sprent, 1955; Clark and others, 1969). However, it is also known that, at sufficient dosages, *B. columnaris* has the ability to produce clinically significant NLM in susceptible species, including rodents, rabbits, **ratites**, and nonhuman primates. People should therefore exercise the same precautions with *B. columnaris* as those for *B. procyonis* and *B. melis*.

Table 3. Taxonomy of *Baylisascaris* spp.

Classification	Designation
Kingdom	Animalia
Phylum	Nematoda
Class	Secernentea
Order	Ascaridida
Family	Ascarididae
Genus	<i>Baylisascaris</i>
Species	<i>procyonis</i> <i>potosis</i> <i>columnaris</i> <i>melis</i> <i>devosi</i> <i>transfuga</i> <i>schroederi</i> <i>ailuri</i> <i>tasmaniensis</i> <i>laevis</i>

Table 4. *Baylisascaris* species and their primary hosts.

[Compiled from Kazacos (2001); Sprent (1968, 1970); Tokiwa and others (2014); Wu and others (1987)]

Species	Primary definitive host(s)
<i>B. procyonis</i>	Raccoons.
<i>B. potosis</i>	Kinkajous.
<i>B. columnaris</i>	Skunks.
<i>B. melis</i>	Badgers.
<i>B. devosi</i>	Martens, fishers.
<i>B. transfuga</i>	Bears.
<i>B. schroederi</i>	Giant pandas.
<i>B. ailuri</i>	Red pandas.
<i>B. tasmaniensis</i>	Tasmanian devils, quolls.
<i>B. laevis</i>	Marmots, ground squirrels.

Life Cycle of *Baylisascaris procyonis*

1. *B. procyonis* adults are large, tan-colored worms. Mature females are up to 20–22 centimeters (cm) long, males up to 9–11 cm long (Sprent, 1968; Gey, 1998; Kazacos, 2001). Both live in the small intestine of raccoons. Adult female worms are very prolific and produce an estimated 115,000–179,000 eggs per worm per day; thus, infected raccoons shed millions of eggs per day in their feces (Kazacos, 1982, 1983a, 2001; Snyder and Fitzgerald, 1987; Reed and others, 2012).

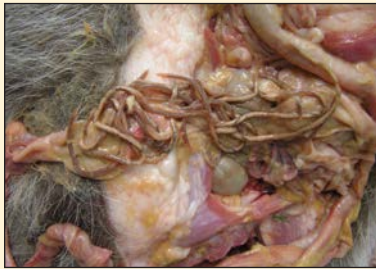

Adult *Baylisascaris procyonis* in raccoon.
(Photo by Kevin Kazacos)



Baylisascaris adults recovered from raccoons at necropsy. (Photo by Kevin Kazacos)

2. The eggs of *B. procyonis* are roughly oval, brown, contain a large single-celled embryo, and have a thick shell with a finely granular or particulate surface. They range in size from 63–88 by 50–70 micrometers (μm), and most average 68–76 by 55–61 μm (Kazacos and Turek, 1983; Kazacos and Boyce, 1989; Sakla and others, 1989; Miyashita, 1993; Averbeck and others, 1995; Van Anandel and others, 1995; Conboy, 1996; Gey, 1998).

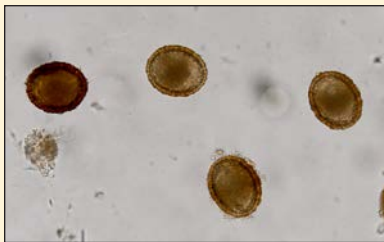

Undeveloped *Baylisascaris procyonis* eggs from fresh raccoon feces. (Photo by Kevin Kazacos)

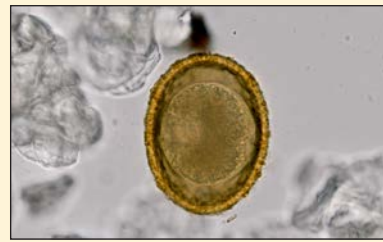

Higher magnification of undeveloped *B. procyonis* egg from fresh raccoon feces. (Photo by Kevin Kazacos)

3. Given adequate temperature and moisture, *B. procyonis* eggs can reach infectivity (third-stage larva) in 11–14 days (Sakla and others, 1989), although under natural conditions of fluctuating temperatures, this usually takes several weeks. Once infective, they can remain viable in the environment for years (Kazacos and Boyce, 1989).

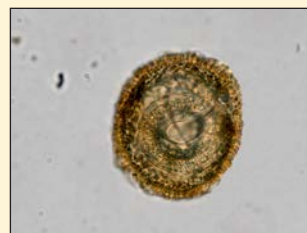

Infective *B. procyonis* egg from older raccoon feces. Note larva coiled inside. (Photo by Kevin Kazacos)

4. Following ingestion by paratenic hosts, infective eggs hatch in the small intestine, and larvae quickly penetrate the intestinal wall and migrate through the liver to the lungs. *B. procyonis* larvae cause hemorrhages in the lungs of laboratory mice and other animals as early as 1 day postinfection (PI), peaking on days 2–3 PI, followed shortly by lung inflammation (Wyand-Ouellette and others, 1983; Kazacos, 1986, 2001).

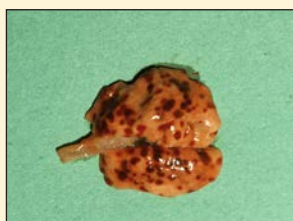

Early migratory hemorrhages in the lungs of a rat and ferret. (Photos by Kevin Kazacos and Sam Royer)

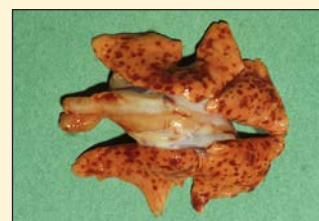

Life Cycle of *Baylisascaris procyonis*

5. In the lungs, the larvae gain access to the systemic arterial circulation, which distributes them throughout the body but especially to the forequarters and head, where some end up in the brain (Sprent 1952a, 1955; Tiner 1953b; Sheppard and Kazacos 1997). Some larvae also migrate from the intestine or lungs directly into surrounding tissues.

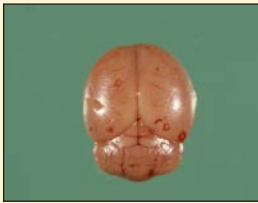

Early migratory hemorrhages in the brain of a mouse. (Photo by Kevin Kazacos and Sam Royer)



B. procyonis larva in brain squash of a parrot. (Photo by Kevin Kazacos and Sam Royer)

6. *B. procyonis* larvae grow quickly, from about 300 μm long when they hatch from the eggs to 1.3–1.9 millimeters (mm) long at 15 days PI (Tiner 1953a; Bowman 1987; Donnelly and others, 1989; Goldberg and others, 1993). Most *B. procyonis* larvae recovered from clinical cases of neural larva migrans (NLM) are 1.5–1.9 mm long and 60–80 μm in greatest diameter (Kazacos, 1997, 2001).

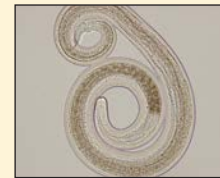

Baylisascaris procyonis larva recovered by digestion from the brain of a chinchilla. (Photo by Kevin Kazacos)

7. Larvae in **visceral** and somatic tissues become encapsulated in **granulomas** (inflammatory nodules composed of connective tissue, white blood cells, and other cells) where they become quiescent and survive for months to years, essentially waiting to be ingested by a raccoon (Kazacos, 1983a, 1997).

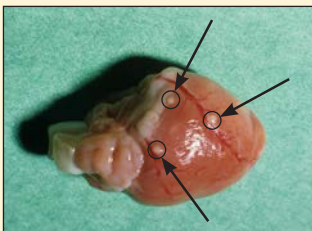

Larval granulomas on heart of a rabbit with NLM. (Photo by Kevin Kazacos and Sam Royer.)

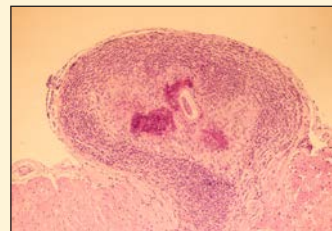

Histology of *Baylisascaris procyonis* larva in granuloma in heart of a rabbit with NLM. (Photo by Kevin Kazacos and Sam Royer.)

8. Young raccoons become infected at an early age by ingesting infective eggs from their mother's contaminated teats or fur, the contaminated den, or while visiting or investigating raccoon latrines or other contaminated areas near their den (Kazacos, 1983a,b, 2001).
9. Older raccoons become infected mainly by ingesting third-stage larvae in paratenic hosts, usually rodents (Tiner, 1953a,b; Kazacos, 1983a,b, 2001; Kazacos and Boyce, 1989; Reed and others, 2012), although some egg-induced infections may also occur.



White-footed mouse, a common paratenic host of *B. procyonis*. (Photo by Claudia Sheppard and Sam Royer)



Baby raccoons with Kevin Kazacos. (Photo by Sam Royer)

10. In young raccoons, larvae hatching from eggs enter the mucous membranes (mucosa) of the small intestine and develop there for several weeks before reentering the intestinal lumen to mature; these worms reach patency (egg shedding) in 50–76 (mean, 63) days. In older raccoons, larvae from paratenic hosts develop to adult worms in the lumen (interior cavity) of the intestine, reaching patency in 32–38 (mean, 35) days (Kazacos, 1983b; Kazacos and Boyce, 1989).

Baylisascaris transfuga, *B. devosi*, and *B. tasmaniensis* are also potential causes of larva migrans in humans; however, due to differences in migration, larval growth, and encapsulation of their larvae, they are much less pathogenic than the other species. Their larvae mainly enter visceral organs and muscle and have much less CNS invasion (Sprent, 1953b; Matoff and Komandarev, 1965; Sprent and others, 1973; Kazacos and Boyce, 1989; Kazacos, 2001; Papini and others, 1994; Papini, Demi, and others, 1996), although at high dosages in mice, both NLM and OLM were produced following infection with *B. transfuga* (Papini and Casarosa, 1994; Papini, Renzoni, and others, 1996; Sato and others, 2004). Recently, *B. potosis* was found to be much less pathogenic than *B. procyonis* in experimentally infected squirrel monkeys. At exceptionally high dosages, some larvae became encapsulated at the brain surface, but there was no deep CNS invasion or migration and no clinical disease was produced (Tokiwa and others, 2015). Larvae mainly migrated in the **viscera** and became encapsulated in the wall of the lower intestine. Less is known about the other species; *B. schroederi* is unusual in that it appears to cause clinical LM in its definitive host, the giant panda (Zhang and others, 2007; Wang and others, 2008).

The vast majority (greater than or equal to 96 percent) of recognized clinical cases of NLM and OLM due to *Baylisascaris* have been linked to *B. procyonis* from raccoons (Kazacos, 2001), indicating the much greater importance of this species in the causation and **epidemiology** of these diseases. However, all of the above *Baylisascaris* species, and perhaps some others, should be considered potentially dangerous for producing larva migrans disease, particularly at higher infection levels.



Geographic Distribution

The geographic distribution of *B. procyonis* is linked to that of the most common host of the adult worm, namely the raccoon. Common or North American raccoons (fig. 2) are native to North and Central America (Lotze and Anderson, 1979), and their range and population densities have been increasing since the 1940s (Gehrt, 2003) (fig. 3). They have also been introduced elsewhere, such that wild populations now exist in parts of Europe (fig. 4) and Asia. They are common as **exotic pets** or in zoological parks elsewhere, including in Europe, Japan, and recently described in China (Xie and others, 2014). This expansion of raccoons has been accompanied by the spread of *B. procyonis* to other areas of the world, so that *B. procyonis* is now **enzootic** in raccoons in North America, Europe, and parts of Asia, leading directly to cases and outbreaks of neural and ocular larva migrans in animals and humans in these areas.

In North America, *B. procyonis* is more common in the Midwestern and Northeastern United States and contiguous Canada and on the West Coast, where infection prevalence among raccoons reaches 68–100 percent (Kazacos and Boyce, 1989; Kazacos, 2001) (table 5). The prevalence of *B. procyonis* appears to be stable in enzootic areas, although some differences and fluctuations are possible based on changes in the number of animals and their populations (Page, Gehrt, and others, 2009), as well as ecoregion and soil characteristics (Kresta and others, 2010). In Wisconsin, 75 percent of *B. procyonis* infections are in the southern half of the state and 18 percent are in the northern quarter, related to the higher abundance of raccoons in the southern part of the state versus the northern part (Amundson and Marcquenski, 1986). Similar associations of *B. procyonis* with raccoon abundance were seen in Texas (Kresta and others, 2010). In general, the prevalence of *B. procyonis* decreases from the northern to southern United States, so that the parasite is less common in raccoons in more southern states (Kazacos, 2001) (table 5; fig. 5), although pockets of higher prevalence exist there (Kerr and others, 1997).



Figure 2. Common raccoons (A, photo by B.S. Thurner Hof; B, photo by Carsten Volkwein).

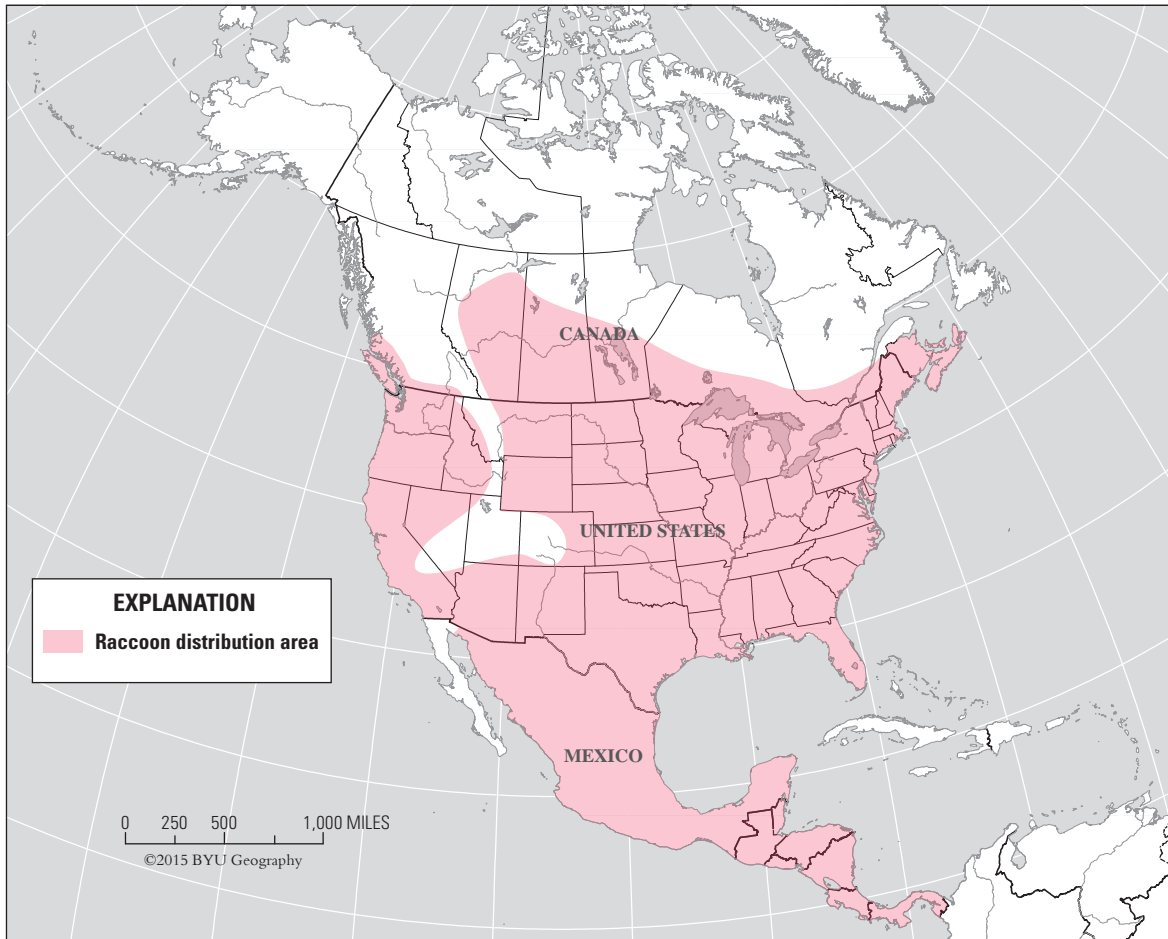

Figure 3. Distribution of the common raccoon in North and Central America. (Modified from Goldman, 1950, and Boggess, 1994, and including Pipas and others, 2014.)

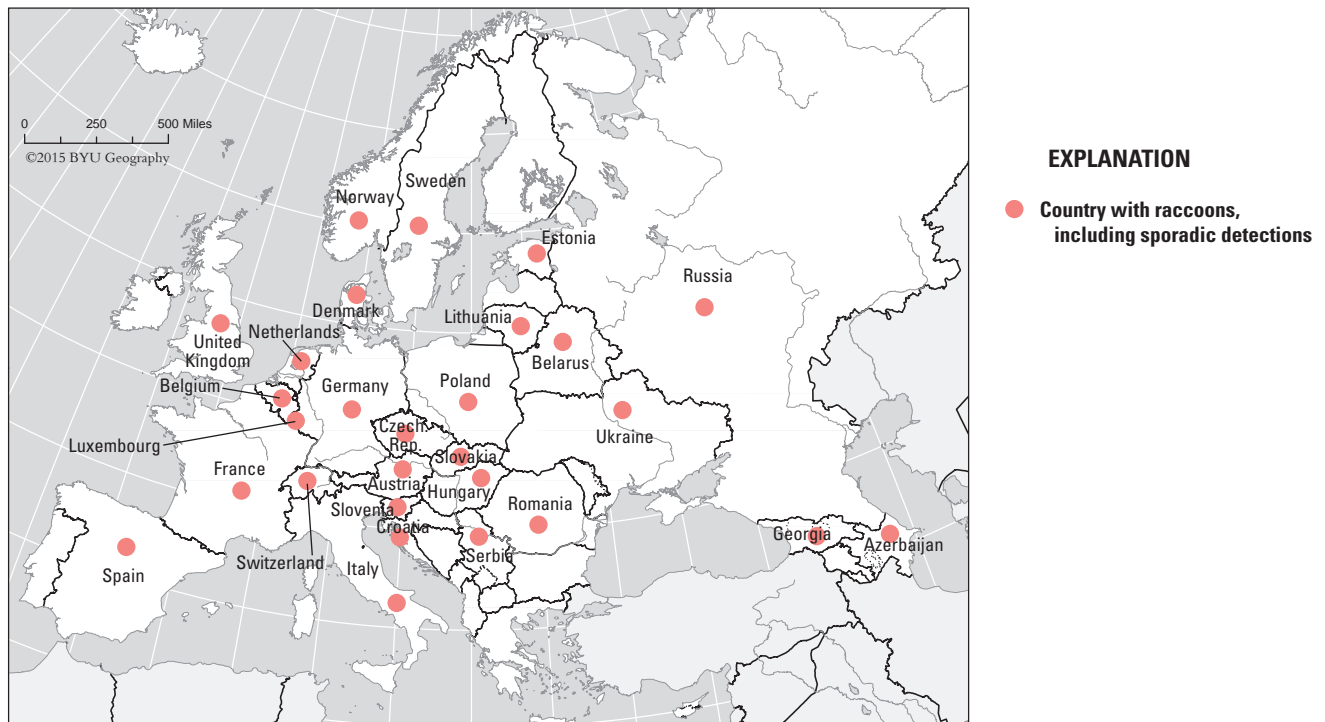

Figure 4. Distribution of the common raccoon in Europe. (Modified from Beltrán-Beck and others, 2012)

Table 5. Location, prevalence, and numbers of intestinal *Baylisascaris procyonis* in raccoons.

[Each line in the table represents a separate study or examination; <, less than; ~, approximately; NR, not reported; Positive, percent unknown]

Location	Number of animals examined	Percent (or number if <10) of animals infected	Mean number and range of parasites found in host animal(s) (range in parentheses)	Reference
North America				
Midwestern United States				
Midwestern U.S. (Illinois, Indiana, Kansas, Michigan, Minnesota, Missouri, Wisconsin)	1,050	36	6 (1–199)	Page and others (2015).
Illinois	6	4 of 6	27 (2–71)	Leigh (1940).
Central Illinois	1	1 of 1	~120	Tiner (1952a).
Central Illinois and Wisconsin	NR	NR	NR	Tiner (1953a).
Southern Illinois	36	64	NR	Barnstable and Dyer (1974).
Northeast Illinois (Chicago)	26	42	21 (1–101)	Pigage and others (1983).
Northeast Illinois (Chicago)	307	39	13	Page and others (2009b).
Northeast Illinois (Chicago)	¹ 433	18	NR	Page and others (2009b).
Illinois	310	82	52 (1–328)	Snyder and Fitzgerald (1985).
Illinois	100	86	52 (1–241)	Snyder and Fitzgerald (1987).
Southern Illinois	60	5	NR	Birch and others (1994).
West-central Illinois	¹ 392	38	NR	Mitchell and others (1998).
Indiana	25	28	NR	Robinson and others (1957).
Central Indiana	4	3 of 4	NR	Reed and others (1981).
Indiana	¹ 95	20	NR	Jacobson and others (1982).
Indiana	² 218	29	NR	Jacobson and others (1982).
Indiana	1,425	72	NR	Kazacos and Boyce (1989).
1982 sample	391	74	43 (1–283)	K.R. Kazacos, unpub. data (1982).
Northwest Indiana	² 219	15	NR	Cooney (1989).
Iowa	1	1 of 1	Quite abundant	Morgan and Waller (1940).
Iowa	10	20	NR	Waller (1940).
Iowa	² 24 and ² 22	13 and 73	NR	Greve (1985).
Iowa	¹ 25	48	NR	Hill and others (1991).
Kansas	NR	NR	NR	Lindquist (1978).
Northeast Kansas	128	44	(1–263)	Robel and others (1989).
Fort Riley	36	33	14 (1–124)	Robel and others (1989).
Rural Manhattan	92	75	21 (1–263)	Robel and others (1989).
Eastern Kansas	8	5 of 8	NR	Ball and others (1998).
Michigan	256	0	NR	Stuewer (1943).

Table 5. Location, prevalence, and numbers of intestinal *Baylisascaris procyonis* in raccoons.—Continued

[Each line in the table represents a separate study or examination; <, less than; ~, approximately; NR, not reported; Positive, percent unknown]

Location	Number of animals examined	Percent (or number if <10) of animals infected	Mean number and range of parasites found in host animal(s) (range in parentheses)	Reference
Midwestern United States—Continued				
Michigan, Wisconsin, and Ohio	25	32	(1–18)	R.L. Rausch, unpub. data (1944–48).
Southeast Michigan	33	58	27 (1–110)	Schultz (1962).
Michigan	1	1 of 1	NR	Thomas (1988).
Minnesota	1	1 of 1	Numerous	Olsen and Fenstermacher (1938).
Minnesota	1	0	NR	Larson and Scharf (1975).
Minnesota	163	61	NR	S. Schmidt and others, unpub. data (1998).
Twin Cities Metro Area	109	66	NR	S. Schmidt and others, unpub. data (1998).
Nebraska	4	3 of 4	NR	Armstrong and others (1989).
Southern Ohio	1	1 of 1	NR	Rausch (1946).
Central Ohio	28	25	NR	Dubey (1982).
Southwest Ohio	226	54	14 (NR–210)	Ingle and others (2014).
South Dakota	250	12	NR (NR–46)	Boddicker and Progulske (1968).
West Virginia (far north)	10	20	3 (NR–5)	Schaffer and others (1981).
West Virginia (central)	3	0	NR	Owen and others (2004).
West Virginia (central)	122	0	NR	Owen and others (2004).
Wisconsin	213	51	NR (1–241)	Amundson and Marquenski (1986).
Southern half	114	75	48	Amundson and Marquenski (1986).
Northern half	99	23	28	Amundson and Marquenski (1986).
Southern Wisconsin	57	65	NR	Samson and others (2012).
Northeast and Middle Atlantic United States				
Connecticut	1	1 of 1	(1,321)	Carlson and Nielsen (1984).
Maryland	19	5	Many	Habermann and others (1958).
Maryland	1304	30	NR	K.R. Kazacos and N. Garner, unpub. data (1990).
New Jersey	121	24	NR	LoGiudice (1995).
New Jersey	2137	34	NR	LoGiudice (1995).
New Jersey	54	67	15 (1–58)	LoGiudice (2001).
New Jersey	2208	22	NR	LoGiudice (2003).
New York City	1	1 of 1	(10)	McClure (1933).
New York City	NR	Positive	NR	Herman (1939).

Table 5. Location, prevalence, and numbers of intestinal *Baylisascaris procyonis* in raccoons.—Continued

[Each line in the table represents a separate study or examination; <, less than; ~, approximately; NR, not reported; Positive, percent unknown]

Location	Number of animals examined	Percent (or number if <10) of animals infected	Mean number and range of parasites found in host animal(s) (range in parentheses)	Reference
Northeast and Middle Atlantic United States—Continued				
Eastern New York	2	2 of 2	389 (141–636)	Stone (1983).
Western New York	429	68	48 (1–480)	Ermer and Fodge (1986).
Southern New York (Ithaca)	¹ 277	20 (4–42)	NR	Kidder and others (1989).
Southeast New York (Long Island)	² 49	39	NR	Feigley (1992).
Western Pennsylvania	52	58	14 (1–170)	Noce and others (2007).
Southeast Pennsylvania	1	1 of 1	5	Dubey and others (1992).
Pennsylvania				
2010	¹ 89	38	NR	Cottrell and others (2014).
2011	¹ 383	33	NR	Cottrell and others (2014).
Washington, D.C.	23	35	NR	Tecec (1987).
Washington, D.C.	² 21	52	NR	Tecec (1987).
Southeastern United States				
Alabama	371	0	NR	Johnson (1970).
Arkansas	30	0	NR	Richardson and others (1992).
Florida	19	0	NR	Harkema and Miller (1964).
Florida	158	0	NR	Forrester (1992).
Central Florida	51	0	NR	Schaffer and others (1981).
Southeast Florida (Miami)	90	0	NR	K.R. Kazacos and others, unpub. data (1997).
Southeast Florida (Key Largo)	¹ 64	0	NR	McCleery and others (2005).
Southeast Florida (Broward County)	1	1 of 1	Several	Blizzard, Yabsley, and others (2010).
Northwest Florida (Leon and Wakulla County)	3	3 of 3	1	Blizzard, Yabsley, and others (2010).
Northwest Florida (Bay, Escambia, Leon County)	52	12	NR	D. Wolf, written commun. (2013).
West-central Florida (Hillsborough, Pasco, Pinellas County)	183	18	NR	D. Wolf, written commun. (2013).
East-central Florida (Orange County)	25	16	NR	D. Wolf, written commun. (2013).
Central Georgia	6	Positive	NR	Babero and Shepperson (1958).
Eastern Georgia (Ossabaw Island)	100	0	NR	Jordan and Hayes (1959).
Georgia	22	0	NR	Harkema and Miller (1964).

Table 5. Location, prevalence, and numbers of intestinal *Baylisascaris procyonis* in raccoons.—Continued

[Each line in the table represents a separate study or examination; <, less than; ~, approximately; NR, not reported; Positive, percent unknown]

Location	Number of animals examined	Percent (or number if <10) of animals infected	Mean number and range of parasites found in host animal(s) (range in parentheses)	Reference
Southeastern United States—Continued				
Georgia	312	4	NR	Blizzard, Davis, and others (2010).
Northern Georgia (Clarke County)	116	10	7 (1–22)	Blizzard, Davis, and others (2010).
Northern Georgia	110	1	NR	V.R. Nettles, unpub. data (1976–77).
Northeast Georgia (Atlanta)	50	22	6 (1–24)	Eberhard and others (2003).
Northern Georgia and western North Carolina	23	0	NR	Schaffer and others (1981).
Southeast Georgia	10	0	NR	Schaffer and others (1981).
Eastern Georgia (St. Catherine Island)	32	0	NR	Price and Harman (1983).
Western Kentucky	70	30	NR (NR–61)	Cole and Shoop (1987).
North Carolina				
Coastal	61	0	NR	Harkema and Miller (1964).
Inland	148	0	NR	Harkema and Miller (1964).
Southeast North Carolina	10	0	NR	Schaffer and others (1981).
Western North Carolina	74	12	20 (1–122)	Hernandez and others (2013).
South Carolina (Cape Island)	16	0	NR	Harkema and Miller (1962).
South Carolina				
Cape Island	17	0	NR	Harkema and Miller (1964).
Coastal	16	0	NR	Harkema and Miller (1964).
Inland	31	0	NR	Harkema and Miller (1964).
Tennessee	253	8	(1–221)	Bafundo and others (1980).
Northeast Tennessee/Virginia	20	0	NR	Schaffer and others (1981).
Eastern Tennessee	118	13	7 (1–15)	Souza and others (2009).
Northwest Tennessee and southwest Kentucky	145	3	NR (NR–83)	Smith and others (1985).
Virginia	6	0	NR	Harkema and Miller (1964).
Western Virginia	7	5 of 7	(17–93)	Jacobson and others (1976).
Eastern Virginia (coastal)	10	0	NR	Schaffer and others (1981).
Eastern Virginia	38	0	NR	Jones and McGinnes, (1983).
Western Virginia (mountains)	34	56	16 (NR–129)	Jones and McGinnes (1983).
Northern Virginia	44	2	NR	Hancock and others (2002).

Table 5. Location, prevalence, and numbers of intestinal *Baylisascaris procyonis* in raccoons.—Continued

[Each line in the table represents a separate study or examination; <, less than; ~, approximately; NR, not reported; Positive, percent unknown]

Location	Number of animals examined	Percent (or number if <10) of animals infected	Mean number and range of parasites found in host animal(s) (range in parentheses)	Reference
West and Southwest United States				
California	NR	Positive	NR	Voge (1956).
Southern California	NR	Positive	NR	Overstreet (1970).
Southern California (Santa Barbara)	26	92	NR	Moore and others (2004).
Northern California	12	67	NR	Goldberg and others (1993).
Northern California	26	58	NR	Park and others (1998).
Northern California	56	70 (52 and 118)	(1–tremendous numbers)	W.J. Murray and others, unpub. data (1999).
Northern California (coastal)	15	100	NR	W.J. Murray and others, unpub. data (1998).
Northern California (coastal)	215	44–53	NR	Rouserre and others (2003).
Northern California (Marin, Sonoma, Alameda County)	10	60	3 (1–10)	Kimball and others (2003).
Northern California (Marin, Sonoma, Alameda County)	39	67	NR	Kimball and others (2003).
Eastern Colorado	53 (46 and 17)	59 (57 and 171)	12 (1–49)	Chavez and others (2012).
Colorado	1	1 of 1	NR	Markanzky (2015).
Western Nevada (Reno)	4	3 of 4	NR	Murray and others (2005).
Western Nevada (Reno)	38	37	NR	Murray and others (2005).
Oklahoma	1	1 of 1	(Large numbers)	Campbell and others (1997).
Oregon	1	0	NR	Senger and Neiland (1955).
Northwest Oregon (Portland)	69	58	NR	Yeitz and others (2009).
Eastern Texas	13	0	NR	Chandler (1942).
Central Texas	37	0	NR	Schaffer and others (1981).
Eastern Texas	62	23	NR	S.C. Waring and D.D. Dingley, written commun. (1989) in Kazacos and Boyce (1989).
Southern Texas (coastal, Corpus Christi)	33	70	6 (1–28)	Kerr and others (1997).
Southern Texas	19	16	3 (1–4)	Long and others (2006).
Southern Texas (Kingsville)	55	5	7 (6–9)	Reed and others (2012).
Texas	590	5	7	Kresta and others (2009, 2010).
Utah	152	35	NR	B. Zscheile and others, unpub. data (2011).
Utah	35	NR	12 (1–57)	B. Zscheile and others, unpub. data (2011).
Southwest Washington	29	3	1	McNeil and Krogdsale (1953).
Washington	62	79	NR	W.J. Foreyt, written commun. (1998).

Table 5. Location, prevalence, and numbers of intestinal *Baylisascaris procyonis* in raccoons.—Continued

[Each line in the table represents a separate study or examination; <, less than; ~, approximately; NR, not reported; Positive, percent unknown]

Location	Number of animals examined	Percent (or number if <10) of animals infected	Mean number and range of parasites found in host animal(s) (range in parentheses)	Reference
West and Southwest United States—Continued				
Western Washington	¹ 5	1 of 5	NR	Markanzky (2015).
Wyoming	363	45	11 (1–88)	Pipas and others (2014).
Canada				
Southwest British Columbia	82	61	27 (1–226)	Ching and others (2000).
Southeast Manitoba (Winnipeg)	114	50	NR	Sexsmith and others (2009).
New Brunswick	117	21	(1–97)	S. Scott and others, unpub. data (2010); M. Duffy, written commun. (2010).
Nova Scotia	219	8	NR	Anderson and Mills (1991).
Nova Scotia	236	7	(1–46)	Smith (1992).
Nova Scotia	491	7	NR	J. Mills, unpub. data (1993).
Ontario	NR	Positive	NR	Sprent (1968).
Ontario (Toronto)	23	43	Numerous	Cranfield and others (1984).
Southern Ontario (Guelph)	41	51	(1–40)	Berry (1985).
Ontario	128	38	3 (1–116)	Jardine and others (2014).
Prince Edward Island	50	2	NR	G.A. Conboy, unpub. data (1998).
Prince Edward Island	242	7	NR	Conboy and others (2010).
Quebec	21	57	(34–86)	Mackay and others (1995).
Southern Saskatchewan	31	0	NR	Hoberg and McGee (1982).
Europe				
Czech and Slovak Republics	1	1 of 1	2	Tenora and others (1991).
Czech and Slovak Republics	1	1 of 1	28	Tenora and Stanek (1990).
Denmark	¹ 19	11–21	NR	Brinch (2006).
Germany				
Brandenburg	41	0	NR	Lux and Priemer (1995).
Hessen	185	71	(1–232)	Gey (1998).
Bad Karlshafen	¹ 15	80	NR	Hoffmann and others (2002).
Saxony	56	39	NR	Winter and others (2005).
Netherlands	NR	NR	Present	H. van Bolhuis, written commun. (2009).
Norway	4	4 of 4	53 (11–115)	Davidson and others (2013).
Poland	1	1 of 1	50	Stefański and Żarnowski (1951).
Poland	² 27	4	NR	Bartoszewicz and others (2008).
Warta Mouth National Park	¹ 91	3	NR	Popiotek and others (2011).
Spain	3	0	NR	Jimenez Martinez and others (2015).

Table 5. Location, prevalence, and numbers of intestinal *Baylisascaris procyonis* in raccoons.—Continued

[Each line in the table represents a separate study or examination; <, less than; ~, approximately; NR, not reported; Positive, percent unknown]

Location	Number of animals examined	Percent (or number if <10) of animals infected	Mean number and range of parasites found in host animal(s) (range in parentheses)	Reference
Asia				
Japan	¹ 291	27	NR	Miyashita (1993).
21 zoos	¹ 178	40	NR	Miyashita (1993).
6 animal dealers	¹ 37	8	NR	Miyashita (1993).
Pets	¹ 39	8	NR	Miyashita (1993).
Wild	¹ 37	0	NR	Miyashita (1993).
Wild	140	0	NR	Kawanaka and others (2001).
48 zoos	¹ 48 zoos	13	NR	Kawanaka and others (2002).
Wildlife park	12	33	56 (2–149)	Sato and others (2003).
Wildlife park	¹ 12	25	NR	Sato and others (2003).
Wild	531	0	NR	Sato and Suzuki (2006).
Wild	1,688	0	NR	Matoba and others (2006).
China				
18 zoos	¹ 277	13	NR	Xie and others (2014).

¹ Examination of raccoon feces for eggs.² Examination of raccoon feces from latrines for eggs.

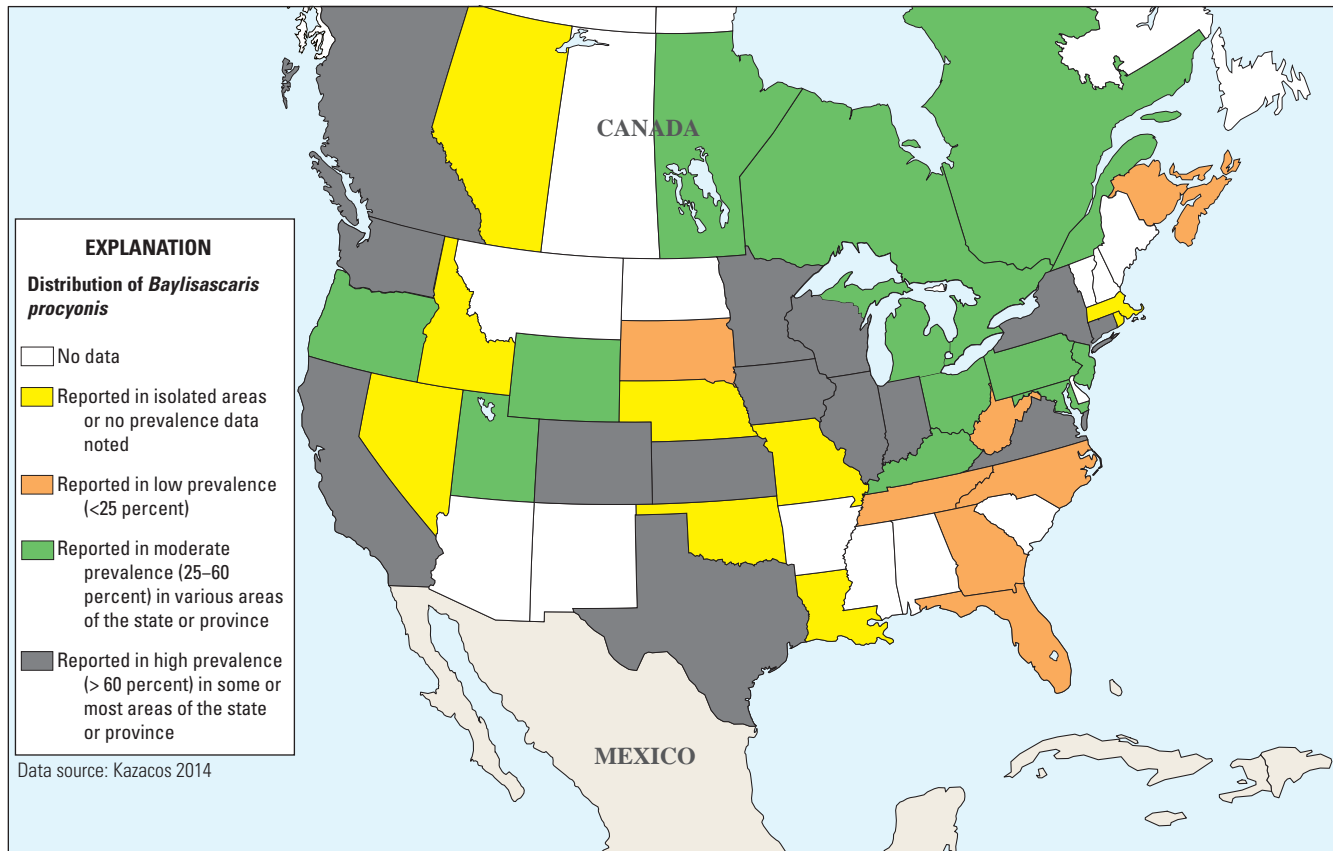

Clarke County (Blizzard, Davis, and others, 2010) were found to be infected. *B. procyonis* had been previously unknown in Florida (Forrester, 1992; Kazacos, 2001; McCleery and others, 2005; K.R. Kazacos and others, unpub. data, 1997), but it was recently found in raccoons in four counties in the Panhandle region as well as in southeast, west-central and east-central Florida (Yabsley, 2010; Blizzard, Yabsley, and others, 2010; D. Wolf, written commun., 2013) (table 5). Whether it was introduced into these areas by the translocation of infected raccoons or dogs or spread naturally is unknown. Limited data are available on the prevalence of *B. procyonis* in the Rocky Mountain or Southwestern states, although it was recently found in raccoons in Nevada (Murray and others, 2005), Colorado (Chavez and others, 2012), Utah (B. Zscheile and others, unpub. data, 2011), and Wyoming (Pipas and others, 2014).

Introduction to new areas has clearly been shown with *B. procyonis* in raccoons in Europe and Asia, and with *B. potosis* in *kinkajous*. Both animal species have been translocated and introduced either for their fur (in the case of raccoons) or as part of zoo collections and the exotic pet trade. For example, kinkajous were imported from the Cooperative Republic of Guyana in South America by a breeding facility in Miami-Dade County, Florida (Kazacos and others, 2011). Infected kinkajous originating from that breeding facility were first identified in a pet store in Tennessee. Infected pet kinkajous from Guyana were also identified recently in Japan (Taira and others, 2013). It remains unknown if this parasite has entered

the local paratenic host population near the breeding facility in Florida or if it can also infect and be spread by raccoons or other hosts.

The distribution of clinical cases of *Baylisascaris larva migrants* (NLM and OLM–DUSN) follows the distribution and prevalence of *B. procyonis* in infected raccoons in North America and elsewhere. This is likely related to the pathogenicity of *B. procyonis*, that is, its ability to produce disease in other species, as well as to the widespread distribution of raccoons and their ability to live in close association with humans and domestic animals. In North America, both animal and human cases of *Baylisascaris* LM are more numerous in the Midwestern and Northeastern regions of the United States and contiguous Canada and along the West Coast than in other areas, although some cases have occurred elsewhere (figs. 6 and 7). Fewer cases have been reported from outside North America, and these were primarily in areas where infected raccoons had been introduced previously and (or) are now well established. This trend may be expected to increase as both raccoons and the parasite proliferate in new areas and awareness of *B. procyonis* as a disease agent also rises. One must also consider other *Baylisascaris* species as possible causes of larva migrants following exposure to other definitive hosts, but at this time all cases but a few (greater than or equal to 96 percent) have been linked to *B. procyonis* from raccoons (Kazacos, 2001).

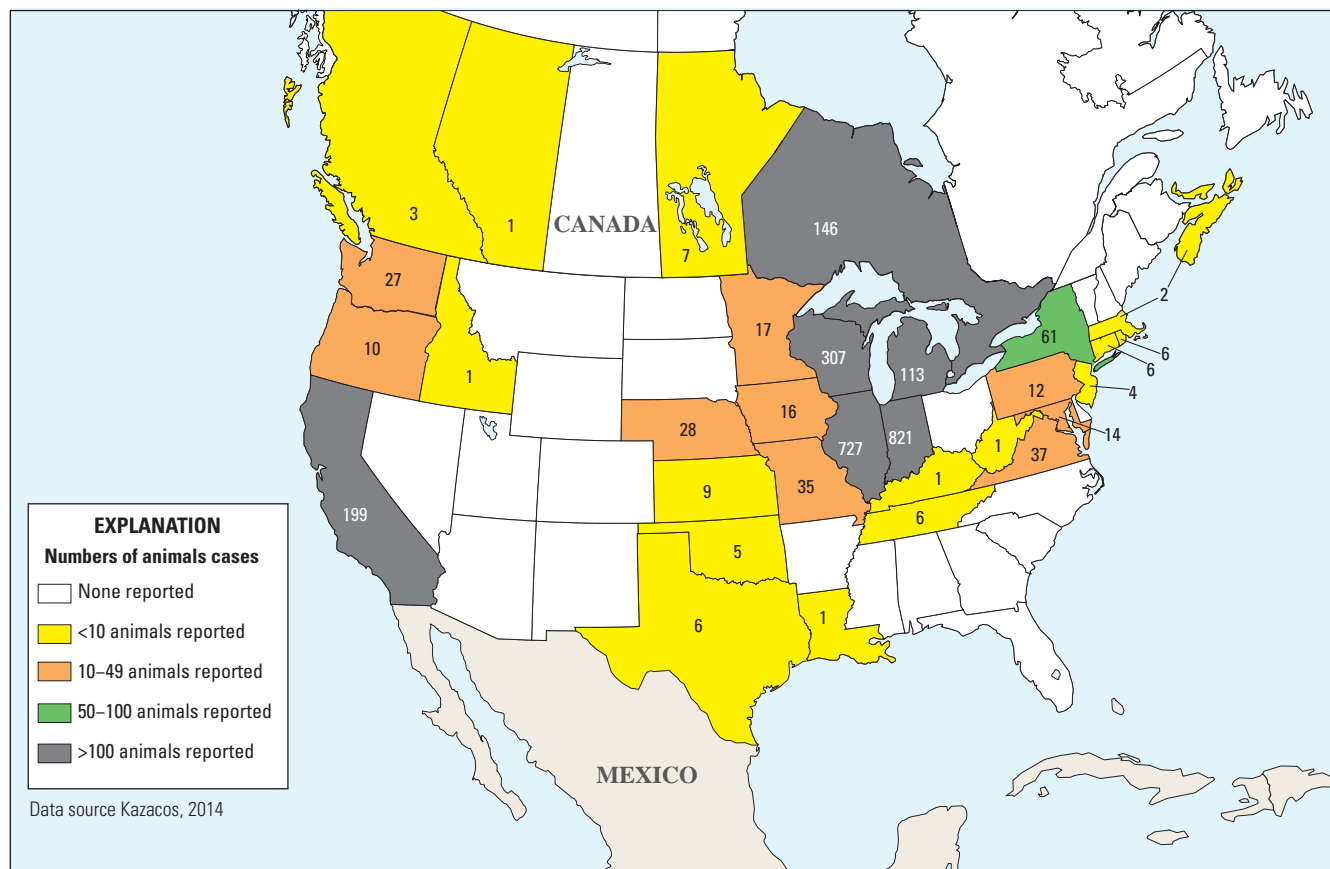

Figure 6. Numbers and locations of animal cases and outbreaks of *Baylisascaris larva migrants* in the United States and Canada.

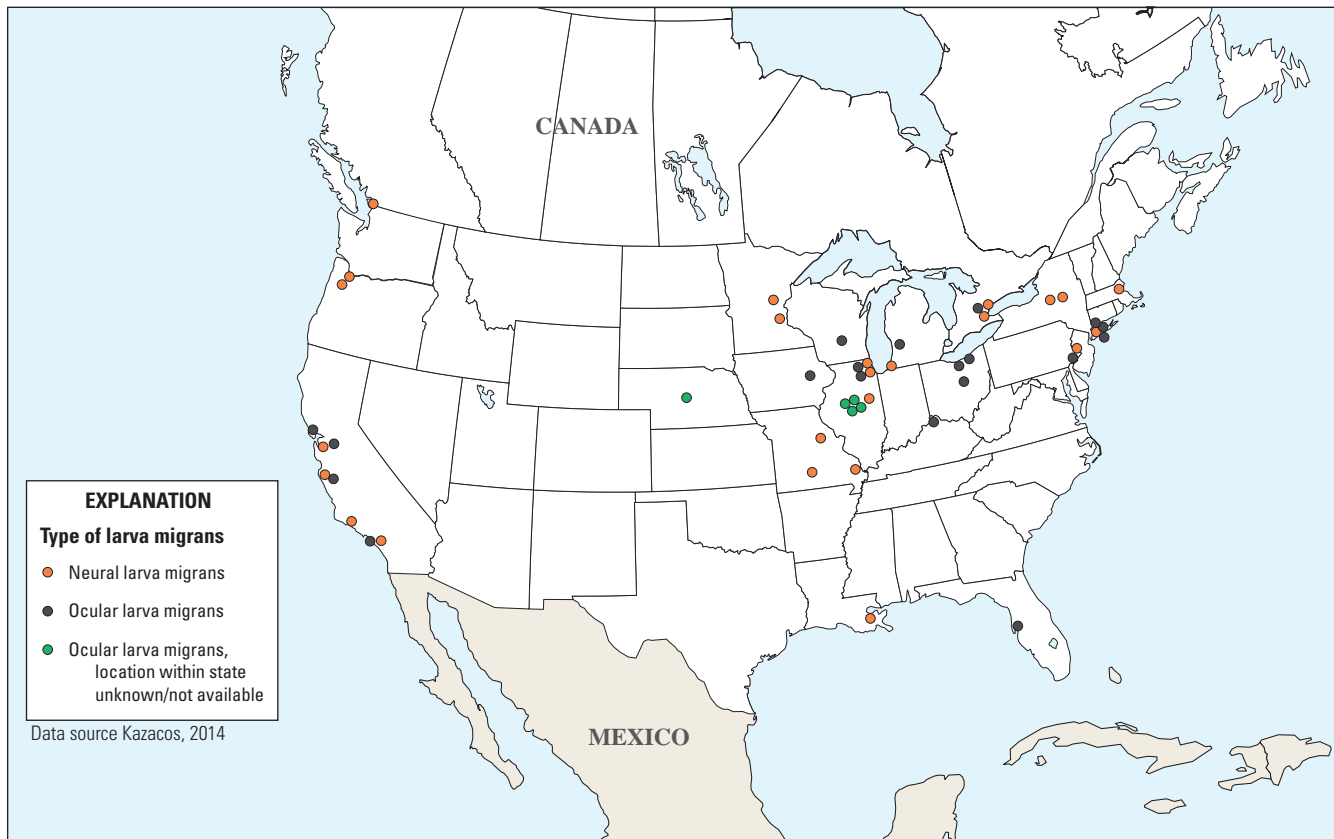

Figure 7. Locations of human cases of *Baylisascaris* larva migrans in the United States and Canada.

Raccoons have become well established in major areas of Europe (fig. 4) and Asia, following their intentional release to the wild or escape from fur farms or zoos. Raccoons were introduced for hunting and fur into Germany in 1927 and 1934 (Müller-Using, 1959; Lutz, 1984, 1996; Stubbe, 1990) and into the former Soviet Union beginning in 1936; the Soviets released 1,243 raccoons into widely scattered areas from 1936 to 1958 (Aliev and Sanderson, 1966). These programs were very successful; in 1964, the raccoon population in the former Soviet Union was estimated at 40,000–45,000, and an additional 4,000–5,000 were in Germany. In the 1960s, populations of raccoons were present for a limited time in nine territories of the former Soviet Union, including western regions, areas in central Asia, and far eastern territories northwest of Japan (Aliev and Sanderson, 1966), although presently they exist only in the Caucasus region. Raccoons have proliferated in Germany, Poland, and several other areas and spread elsewhere, especially since the mid-1970s, and have now been recorded in the wild throughout most of Europe. Established or limited populations have now been documented in Spain, France, Belgium and the Netherlands eastward to Belarus, Ukraine, and Russia (Winter, 2006; Bartoszewicz, 2011; Beltrán-Beck and others, 2012; Garcia and others, 2012). Sporadic detections have also occurred in a number of other countries, including England, Norway, Sweden, Denmark, and Italy (Beltrán-Beck and others, 2012). Raccoons are also present in southern Russia, Georgia, and Azerbaijan, much of Japan

(Ochiai and others, 2002; Ikeda and others, 2004; Matoba and others, 2006) and in zoological parks in China (Xie and others, 2014). No data exist showing their establishment in the wild in China, although this would be expected at some point.

Following the introduction of wild raccoons and their subsequent proliferation, it was estimated that by the 1990s more than 100,000 wild raccoons were living in Germany (C. Bauer, pers. commun., 1991), with a prevalence of *B. procyonis* infection of 71 percent (Gey, 1998). Other surveys have also found the parasite at high prevalence in Germany, ranging from 39 percent (Winter and others, 2005) to 80 percent (Hoffmann and others, 2002). *B. procyonis* has also been identified in raccoons in Poland (Stefański and Żarnowski, 1951; Bartoszewicz and others, 2008; Popiotek and others, 2011), the Czech Republic (Tenora and Stanek, 1990), and recently in Denmark (Brinch, 2006), the Netherlands (H. van Bolhuis, written commun., 2009), and Norway (Davidson and others, 2013); it will likely be found elsewhere as more raccoons are examined. Typical of what happens, four raccoons confiscated from a farm in southern Norway had been illegally imported (along with raccoon dogs and coatis, also alien species) from an undisclosed location, and all of the raccoons were moderately infected with *B. procyonis*. Two additional raccoons escaped, with one later captured and killed and the other still at large (Davidson and others, 2013). The increase and spread of raccoons in Europe has been accompanied by *B. procyonis*-induced larva migrans in

various species, including humans (Schrott, 1961; Kelly and Innes, 1966; Koch and Rapp, 1981; Kuchle and others, 1993; Jimenez Martinez and others, 2015). The occurrences of such cases may increase, and the parasite deserves closer scrutiny and investigation as a cause of animal and human disease in Europe and Asia.

Japan encountered major problems with *B. procyonis*, stemming from the importation of over 20,000 raccoons from North America as exotic pets for 15 years starting in 1977, following a new popular television cartoon series, “Rascal Raccoon” (Miyashita, 1993; Beltrán-Beck and others, 2012); many of these animals escaped and now inhabit wild areas of the country (Ochiai and others, 2002; Ikeda and others, 2004). In Japan, *B. procyonis* was found in raccoons kept by wild animal dealers, wildlife parks, zoos, and pet owners (Miyashita, 1993; Sato and others, 2003) (table 5). A survey of raccoons in 48 zoos in Japan found that 6 zoos housed raccoons infected with *B. procyonis* (Kawanaka and others, 2002). Related to this, several outbreaks of NLM have been documented in animals in Japan, including in a rabbitry and a primate facility (Sato and others, 2003, 2005), but to date no human cases have been reported. The Japanese acted quickly in the early 2000s to try to eliminate the parasite by testing and euthanasia or treatment of infected raccoons, and the hope is that *B. procyonis* has not become established in the wild in Japan. In studies, 140 wild raccoons were examined from Kanagawa and Aichi Prefectures (Kawanaka and others, 2001), 531 raccoons from 12 municipalities in Wakayama Prefecture (Sato and Suzuki, 2006), and 1,688 free-ranging raccoons from the three main islands (Matoba and others, 2006); none were found to be infected with *B. procyonis*.

China is facing similar problems with *B. procyonis*. Over 320 captive raccoons were present in 18 zoological gardens throughout China, and, based on **fecal examinations**, 35 of 277 (13 percent) were positive for *B. procyonis*. A questionnaire survey found that most people interacting with these raccoons, including animal keepers and veterinarians, were not aware of *B. procyonis* or larva migrants. To date, no animal or human cases of larva migrants due to *B. procyonis* have been reported from China nor have raccoons been found in the wild (Xie and others, 2014; Y. Xie, written commun., 2014), although both will likely occur. Similar to what was seen in China, a questionnaire survey in the United States found that many people keeping or interacting with raccoons or nonraccoon **procyonids** had no prior knowledge of raccoon roundworm, did not know it could be transmitted to other species including humans, and did not know that captive animals could serve as hosts (Parkanzky, 2015).

The finding of *Baylisascaris* (originally identified as *B. procyonis*) in a kinkajou from Colombia (Overstreet, 1970) extended the geographical range of what is now known as *B. potosis* (Tokiwa and others, 2014) into South America, where kinkajous are widely distributed. *Baylisascaris* was also found in pet kinkajous in Indiana and Tennessee, in a breeding facility in southeast Florida, and in Japan, where the animals had originated from Guyana, South America (Kazacos,

Kilbane, and others, 2011; Taira and others, 2013). In a survey in the United States, both kinkajous and coatis were found to be shedding *Baylisascaris* eggs (Parkanzky, 2015), and there is anecdotal evidence of a patent infection in a coati in the Netherlands (H. van Bolhuis, pers. comm. to K. Kazacos, 2012). The species of *Baylisascaris* occurring in coatis is not known, and it is also unknown if *B. procyonis* will infect other nonraccoon procyonids such as coatis and kinkajous when they are in areas enzootic for that parasite. It is possible but also unknown if *B. procyonis* or another species occurs in raccoons in Central and South America or the Caribbean, or in other nonraccoon procyonids in the Americas. Surveys of helminths in crab-eating raccoons and coatis in Brazil and in Cozumel raccoons did not find any animals infected with *Baylisascaris* spp. (McFadden and others, 2005; Vieira and others, 2008). Two cases of human OLM–DUSN with large larvae were recently reported from Brazil (Cialdini and others, 1999; Amaro, 2000), and transmission from infected raccoons, kinkajous, coatis, or other indigenous animals is a likely possibility in these cases. The finding of *Baylisascaris* spp. in kinkajous and coatis in the United States and Japan has raised the question of possible zoonotic exposure of humans through contact with these animals in the wild or via the exotic pet trade (Kazacos and others, 2011; Taira and others, 2013). However, based on the lack of aggressive somatic migration including into the brain and failure to produce clinical disease in heavily infected monkeys (Tokiwa and others, 2015), *B. potosis* should be considered of lesser zoonotic importance, especially for NLM and (or) OLM–DUSN, than *B. procyonis* and some other species. Additional surveys using molecular methods (Tokiwa and others, 2014) are needed to better understand the identities and distribution of *Baylisascaris* species occurring in various procyonids in the Americas and elsewhere.

Patterns and Trends

Baylisascariasis has progressed from a parasitic curiosity to a well-known animal and human disease in a relatively short span of 40–50 years. Awareness of the parasite, especially as a **zoonosis**, has increased dramatically in the past 25 years, as more animal and human cases have been described and publicized. Both recognition and treatment of the first few human cases met with difficulty for three important reasons:

1. medical schools in North America had or have eliminated much of the parasitology training from their curricula, based on the premise that parasites were (and for many, still are) primarily “foreign” disease problems that have been eliminated from North America (Nelson, 1983);
2. the average physician received or receives little if any training in zoonotic diseases (Kahn, 2006; Kahn and others, 2007); and

3. the parasite simply was not known to the medical community, even to medical pathologists, so it was not considered a possible cause of human disease (Huff and others, 1984; Kazacos, Vestre and Kazacos, 1984; Sanders, 2015).

In the first few human cases, it took considerable time to rule out a long list of other possible infectious and parasitic causes and to eventually consider *Baylisascaris*, if at all, as being involved. Thus, there were unfortunate delays in diagnosis and treatment, even though potentially useful drugs were available and being used for **toxocaral** larva migrans. In one case, *Baylisascaris* was not even considered as a possible cause of progressive neurologic disease in an infant until several years later, when characteristic ocular **lesions** of DUSN were noted during a routine eye exam and prompted the diagnosis of *Baylisascaris* by the use of serologic tests, which analyze the blood **serum** for **antibodies** (Gavin and others, 2002; Mets and others, 2003). Unfortunately, due to the amount of damage to the child's brain, treatment at that time was without benefit and the patient remained profoundly impaired until his death from complications years later. Several early patients were subjected to open brain biopsies in an attempt to reach a diagnosis, and larval sections were fortuitously identified in brain tissue (Cunningham and others, 1994; Rowley and others, 2000; Kazacos, Gavin, and others, 2002). With the present availability of serologic tests for *Baylisascaris*, it is no longer necessary for these invasive procedures to be used.

The overall situation for *Baylisascaris* LM diagnosis has improved dramatically in the past several decades, based primarily on relentless efforts to educate physicians, veterinarians, and public health personnel about the parasite. *Baylisascaris* is now included in various medical textbooks and other **infectious disease** resources, including Web sites from the Centers for Disease Control and Prevention (CDC, www.cdc.gov), the Center for Food Security and Public Health (www.cfsph.iastate.edu), and the Companion Animal Parasite Council (www.capcvet.org). The CDC launched updated Web coverage of *Baylisascaris* in spring 2011 and, along with the National Reference Centre for Parasitology in Montreal, Canada, took over serologic testing for the parasite, based on a recently developed **recombinant antigen** (Dangoudoubiyam and others, 2010; Rascoe and others, 2013). The current situation is still one of inadequate awareness of *Baylisascaris* by front-line physicians such as **pediatricians** and **general practitioners**, but good awareness on the part of infectious disease specialists, who are often called in to consult on difficult cases; **ophthalmologists**, who are well aware of OLM and DUSN; and veterinarians, who deal with animal cases and have considerable training in zoonotic diseases. Today, if a child in North America is diagnosed with eosinophilic meningoencephalitis and an infectious disease expert is consulted, *Baylisascaris* will be very high on the differential list, and not only will serum and (or) CSF samples be sent for testing within days, but often the patient will be started on immediate

aggressive **anthelmintic** and steroid treatment (K.R. Kazacos, pers. observation, 2008–15; Hajek and others, 2009; Haider and others, 2012; Peters and others, 2012; Sanders, 2015). Diagnosis and treatment of human cases will continue to improve as additional cases are documented and the medical profession gains greater awareness of the infection.

The risk of human and animal infection with *Baylisascaris* will continue to increase as populations of raccoons expand in close proximity to humans and become established in new areas through dispersal and translocation. Because they are extremely adaptable, raccoons do well in **peridomestic** urban and suburban environments, which record some of the highest population densities of these animals (Hoffman and Gottschang, 1977; Kidder, 1990; Rosatte and others, 1991; Feigley, 1992; Gehrt, 2003; Prange and others, 2003; Rousere and others, 2003; Page, 2013). In these environments, raccoons have few natural enemies and benefit from excellent food availability, shelter, and den sites, allowing them to flourish in close association with humans. They have truly become an urban and suburban wildlife species, and most cities and towns in the animal's range support large numbers of raccoons. Urban raccoon populations carrying *B. procyonis* have been documented recently in Chicago, Atlanta, the Twin Cities metroplex in Minnesota; Portland, Oregon; Orange County, California; and Toronto (Kazacos, 2001; Evans, 2001; Eberhard and others, 2003; Page, Gehrt, and others, 2009; Yeitz and others, 2009). Unfortunately, along with these animals come their **feces**, to which both humans and animals are routinely exposed in urban and suburban environments. This, combined with the high prevalence of *B. procyonis* in raccoon populations, makes the likelihood of human exposure and infection with this parasite high (Kazacos, 2001; Page, Anchor, and others, 2009).

Many cases of *Baylisascaris* encephalitis in humans and animals are seen in suburban and even urban areas of major cities, where it is not unusual to find **raccoon latrines** around peoples' homes, in their yards, in children's play areas, parks, and other sites with significant human contact (Kazacos, 2001; Roussere and others, 2003; Page, Anchor, and others, 2009; Page, 2013). Indeed, three cases of *B. procyonis* larva migrans, one involving an infant with severe NLM and two being teenagers with OLM–DUSN, were documented recently from Brooklyn and the Bronx, in the urban heart of New York City, where raccoons are commonly seen (Perlman and others, 2010; Saffra and others, 2010; Liu and others, 2015). The recent finding that *B. procyonis* will also mature in some other animal species, including domestic dogs, further increases possible human exposure from lesser known animal sources (Greve and Obrien, 1989; Kazacos, 2006; Kazacos, Kilbane, and others, 2011) (table 6). Because of the seriousness of this infection and the limitations of diagnosis and treatment, prevention of infection with *Baylisascaris* is of obvious importance. In addition, greater efforts may be useful to prevent the spread of the parasite to new areas, both within and outside North America.

Table 6. Location, type of infection, number of animals infected, and numbers of intestinal *Baylisascaris procyonis*, *B. potosis*, or *Baylisascaris* spp. in nonraccoon definitive hosts.

[NR, not reported]

Location	Type of infection	Number of animals infected	Mean number and range of parasites found in host animal(s) (range in parentheses)	Reference
Kinkajou ¹				
Colombia	Natural	NR	13	Overstreet (1970).
Indiana	Natural	2	(20 to more than 25)	Kazacos and others (2011).
Tennessee	² Natural	1	NR	Kazacos and others (2011).
Miami-Dade County, Florida	³ Natural	NR	NR	Kazacos and others (2011).
California	² Natural	2	NR	Parkanzky (2015).
Tokyo	Natural	1	NR	Taira and others (2013).
Northern (bushy-tailed) olingo				
NR	NR	1	1	Overstreet (1970).
White-nosed coati				
Arizona	² Natural	2	NR	Parkanzky (2015).
Netherlands	² Natural	NR	NR	H. van Bolhuis, written commun. (2012).
Domestic dog				
Iowa	Natural	2	(2–3)	Greve and O'Brien (1989).
Missouri	Natural	2	13 (NR)	Averbeck and others (1995).
Indiana	Natural	13	⁴ 7 (2–13)	K.R. Kazacos, unpub. data (1999).
Michigan	Natural	⁵ 7 and 5	⁶ 2 (1–3)	D.D. Bowman, unpub. data (1998).
	Natural	More than 17 (includes above)	NR	Bowman and others (2005).
	Natural	5	15 (1–40)	Bowman and others (2005).
	Experimental	⁷ 2	2 (1–2)	Bowman and others (2005).
	Experimental	⁷ 8	5 (1–14)	Reinemeyer and others (2008).
Prince Edward Island, Canada	Natural	5	NR (NR–17)	Conboy and others (2010).
	Natural	² 2 of 555	NR	Conboy and others (2010).
Japan	Experimental	⁸ 1 of 3	6	Miyashita (1993).
	Experimental	⁷ 3 of 4	(4–5)	Miyashita (1993).
Virginia opossum				
Georgia	Experimental	⁸ 0 of 1	NR	V.R. Nettles, unpub. data (1976–77), written commun. (1985), in Kazacos and Boyce (1989).
	Experimental	⁷ 1 of 1	13	

¹ Parasite redescribed as new species, *B. potosis* (Tokiwa and others, 2014).² Based on identification of eggs in fecal samples.³ Based on identification of eggs in soil samples under cages.⁴ Based on 10 dogs.⁵ Probable infections; based on single fecal exam.⁶ Based on four dogs.⁷ Fed third-stage larvae.⁸ Fed infective eggs.

Other Hosts of Adult *Baylisascaris procyonis*

Other Procyonids

As a group, members of the **taxonomic** family Procyonidae (procyonids) are relatively small, **omnivorous** mammals, including raccoons, coatis, **ringtails**, **cacomistles**, kinkajous, and olingos (A). Like the raccoon, most other procyonids have distinct masklike facial markings and banded tails. The primary definitive host of *B. procyonis* is the common raccoon. It is possible that other raccoon species, such as the crab-eating raccoon and Cozumel raccoon, or related procyonids could become infected with *B. procyonis*, although this is not well known. The extent of cross infectivity of *B. procyonis* for other procyonids and the exact species involved in some cases of infection remain to be determined by molecular and other methods.

Patent intestinal infections with *Baylisascaris* sp. have been documented multiple times in kinkajous, one captured in Colombia, South America (Overstreet, 1970) and others kept as pets or in breeding facilities, zoos, or animal rescue/wildlife sanctuary facilities in the United States (Yabsley, 2010; Kazacos, Kilbane, and others, 2011; Parkanzky, 2015) and Japan (Taira and others, 2013). These infections were thought to involve *B. procyonis*, but the parasite in kinkajous was recently described as a new species, *B. potosis* (Tokiwa and others, 2014). Kinkajous are routinely imported from South America and (or) bred for sale as exotic pets in the United States and elsewhere. *B. procyonis* infection was also documented in a Northern olingo, but researchers were unsure if it resulted from natural or experimental infection (Overstreet, 1970) and the actual identity of the parasite is open to question. Eggs of *B. procyonis* or a related species were also found in the feces of coatis in the United States (Parkanzky, 2015) and the Netherlands (H. van Bolhuis, written commun., 2012). Coatis, ringtails and the other procyonids live in the wild in the Americas and may be imported, raised, and sold as exotic pets, similar to kinkajous. More attention could beneficially focus on all of these animals as additional potential sources of *Baylisascaris* infection for animals and humans in North and South America or wherever else they may be imported, raised, or sold. If the animals are kept as pets, owners and family members will have considerable direct contact with them as well as their potentially contaminated cages or enclosures, similar to keeping pet raccoons. The animal sources in cases of human OLM–DUSN caused by a large nematode and recently reported from South America (Cialdini and others, 1999; Amaro, 2000) are presently



A. Procyonid hosts of *Baylisascaris* spp.
 1. Crab-eating raccoon (Photo by Steven G. Johnson), 2. Cozumel raccoon (Photo by Camazine), 3. White-nosed coati (Photo by Jongleur 100), 4. Ringtail (Photo by Robertbody at en.wikipedia), 5. Cacomistle (Photo by Autosafari), 6. Kinkajou (Photo by Robrrb at en.wikipedia), 7. Northern or bushy-tailed olingo (Photo by Jeremy Gatten)

Other Hosts of Adult *Baylisascaris procyonis*

unknown and may involve contact with one or more of these animal species infected with *B. procyonis* or related *Baylisascaris* species.

Domestic Dog

Adult *B. procyonis* parasites have also been found in the domestic dog, which is a troubling association given the dog's importance as a working, service, and **companion animal**. Patent infections with *B. procyonis* were first seen in dogs in Iowa in 1988 (Greve and O'Brien, 1989), and since then dozens of cases have been identified in domestic dogs from the Midwest and other parts of the United States and Canada where raccoons are common (Kazacos, 2001, 2006). In several of these cases, *B. procyonis* occurred as a mixed infection with *Toxocara canis* and other **helminths** (*B. C.*).

It is not known how these particular dogs became infected with *B. procyonis*; however, in experimental studies, one of three dogs fed infective eggs and three of four dogs fed third-stage larvae from mice developed intestinal *B. procyonis* infections (Miyashita, 1993). Patent infections were also produced in dogs fed eggs or larvae as part of trials of deworming drugs in the United States (Bowman and others, 2005; Reinemeyer and others, 2008). It appears from experimental studies that tissue larvae are more efficient than eggs for inducing patent intestinal infection in dogs. In addition, based on the very young age of several infected dogs, there is circumstantial evidence of prenatal (transplacental) infection in dogs, similar to the situation with *Toxocara canis* (Kazacos, 2006). There is already a precedent for prenatal infection with *B. procyonis* larvae—larva migrans was documented in newborn lambs in Idaho (Anderson, 1999), thus indicating the role of hormonal activation of larval migration with *Baylisascaris* that is well known with *Toxocara* in dogs.



B. A young dog found to be infected with both *B. procyonis* and *Toxocara canis*. Animals with intestinal infection usually do not show clinical signs. (Photo by Sam Royer)

The biological relationship of *B. procyonis* and dogs is particularly interesting when one considers that, in addition to supporting patent intestinal infections, several dogs have died from severe neural larva migrans (NLM) due to this parasite (Snyder, 1983; Thomas, 1988; Rudmann and others, 1996; H.R. Galano and others, unpub. data, 2005). Whether dogs with patent infections also have larvae in their somatic tissues, or vice versa, is not known, because NLM and patent infections have not been documented in the same dog. Differences in how the parasite behaves in dogs may be related to how dogs become infected, as well as their age, immune status, and prior infection history at the time of infection, including prior infection with *T. canis*, the dog roundworm.

Dogs infected with *B. procyonis* pose a definite zoonotic threat because they can contaminate the domestic environment with eggs and would not be suspected as a source of *B. procyonis*. Because dogs are indiscriminate defecators, contamination from them would be more widespread than from raccoons, which favor focal latrine sites (Kazacos, 2001, 2006). Because pet dogs often travel with their owners, infected dogs could also spread the parasite to new geographical areas. If pet dogs can support *B. procyonis*, then another open question is whether the parasite can become patent in other canine species, including coyotes and wolves. These **canids** would be at an increased risk of contracting the parasite, based on their predatory habits and regular ingestion of infected paratenic hosts. At present, data addressing this question are limited. Among numerous (n=311) coyotes examined from the Midwest, none were found to be infected with *B. procyonis* (K.R. Kazacos, unpub. data, 2005); the primary ascarid found in them was *Toxascaris leonina*, and it is unknown if prior infection with that parasite would somehow prevent infection with *B. procyonis*.

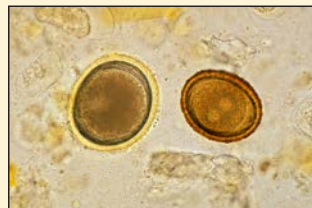

C. Eggs of *Toxocara canis* (left) and *B. procyonis* (right) from the dog with a dual infection. (Photo by Kevin Kazacos)

Other Hosts of Adult *Baylisascaris procyonis*

Opossum

Another animal that needs greater examination is the Virginia opossum (*D.*). An attempt was made to infect two opossums using either infective eggs or tissue larvae of *B. procyonis* (V.R. Nettles, unpub. data, 1976–77, written commun., 1985, cited in Boyce and Kazacos, 1989). Although the egg inoculation failed, an intestinal infection was established in the opossum fed tissue larvae. There have been anecdotal reports of *Baylisascaris* eggs present in the feces of opossums at wildlife rehabilitation centers; however, these cases were not followed up with deworming to isolate and identify any parasites present. Consequently, it is unknown if these reports represent eggs merely passing through the intestinal tract resulting from opossums feeding on feces at raccoon latrines (Page and others, 1999, 2001a; Smyser, Page, and others, 2013) or true intestinal infection

with *B. procyonis*. It has become apparent that development of *B. procyonis* in nonraccoon hosts is a definite possibility and must be examined in greater detail.



D. virginiana opossum. (Photo by U.S. Fish and Wildlife Service)

The export and translocation of raccoons has already spread *B. procyonis* to Europe and Asia, where it has become an established problem, and prevalence rates in some areas are at or approaching those in parts of North America (C. Bauer, pers. commun., 1991; Miyashita, 1993; Gey, 1998) (table 5). Similarly, importation of infected kinkajous with *B. potosis* from South America, as well as the spread of infected raccoons, has introduced both parasites into Florida, which had previously been free of *Baylisascaris* (Kazacos, 2001; Blizzard, Yabsley, and others, 2010; Yabsley, 2010; Kazacos, Kilbane, and others, 2011; D. Wolf, written commun., 2013). Humans and animals in those areas may suffer consequences from this exposure, especially from *B. procyonis*, with cases of NLM and OLM similar to those seen in other parts of North America; this has already occurred in parts of Europe and in Japan (Schrott, 1961; Koch and Rapp, 1981; Kuchle and others, 1993; Sato and others, 2003, 2005; Jimenez Martinez and others, 2015).

These are all excellent examples of how better education, regulations, and oversight may be useful concerning the movement and prophylactic treatment of wildlife and exotic animals to prevent the spread of parasites and infectious diseases to new regions of the globe. Frequently, the emphasis is on domestic animals and **communicable diseases**, and not on wildlife, exotic animals, or parasites (Kahn, 2006; Centers for Disease Control and Prevention, 2015; U.S. Department of Agriculture-Animal and Plant Health Inspection Service, 2015).

Species Susceptibility

Few other parasites are as indiscriminate, or noteworthy, as *B. procyonis* in causing neurologic disease in wild, zoo, and domestic animals as well as humans (Kazacos, 2001). The parasite has been implicated in causing NLM in over 150 species of birds and mammals, including humans, in North America and elsewhere (tables 1 and 2). *B. procyonis* is also a well-known cause of ocular disease (OLM, DUSN) in humans and experimental animals. Clinical larva migrans may also occur with some other *Baylisascaris* species, particularly *B. columnaris* of skunks and *B. melis* of badgers (table 4).

Human Infections

Baylisascaris infection in humans causes a spectrum of disease depending on the dose of infective eggs and the location and extent of tissue damage and **inflammation** caused by migrating larvae. *Baylisascaris* infection has been found by use of serologic tests many times in apparently healthy humans (Cunningham and others, 1994; Conraths and others, 1996; Brinkman and others, 2003; C.A. Hall and others, unpub. data, oral commun., 2014) and in nonhuman primates in zoos (Zimmerman and others, 2010) (table 7), indicating that low-level, subclinical, or covert infection is common. This would be expected from a ubiquitous organism with a resistant

transmission stage and with varying exposure levels affecting great numbers of people. Subclinical and covert infections would be characterized by low levels of serum antibodies, with or without mild **eosinophilia**, and without signs of VLM, OLM, or NLM; such cases could be missed by clinicians (Kazacos, 1991, 1997, 2000, 2001; Cunningham and others, 1994; Conraths and others, 1996). These cases would, however, account for the fact that a background level of *Baylisascaris* seropositivity would occur in any exposed population, similar to the situation for human infections with dog and cat roundworms (Won and others, 2008; Lee and others, 2010; Fan and others, 2015).

Baylisascaris infection is most commonly associated with encephalitis due to neural larva migrants (Kazacos, 1997, 2000, 2001). Twenty-five cases of *Baylisascaris* encephalitis in humans have been published or reported (table 8), and many additional cases also are known (K.R. Kazacos, unpub. data, 1995–2010). *Baylisascaris* encephalitis is seen most often in children less than 2 years old (table 8), who are at the greatest risk of infection because of poorer hygiene and greater oral sampling of their environment; however, this does not preclude the disease in older children or adults if they contract a heavy infection. Young children may ingest very large numbers of eggs from raccoon feces or soil at raccoon latrines and have sufficient numbers of larvae entering the brain to produce severe damage and clinical signs. Because raccoon feces may

contain tens to hundreds of thousands of eggs per gram, a child can ingest surprisingly little material and acquire a heavy infection and severe clinical disease from encephalitis. In an early fatal case in Illinois, 3 larvae per gram of brain were found in an 18-month-old boy during autopsy, resulting in an estimated brain burden of 3,207 larvae and an infecting dose of 46,000–64,000 eggs (Fox and others, 1985). Such a dose of eggs could certainly occur in 1 gram of raccoon feces, and a child could easily ingest this amount or more of feces from a contaminated area. This child was believed to have become infected by sucking or chewing on pieces of contaminated firewood bark that contained infective eggs from raccoon feces that were present on the original fallen log that was cut up as firewood and brought into the home. Most affected children have been male, although several recent cases have involved infant girls. Other risk factors for infection include **developmental delay**, mental retardation, **dementia**, and drug abuse, all of which result in altered awareness and behavior and have led to heavy infections in adults (Cunningham and others, 1994; Kazacos, Gavin, and others, 2002; Chun and others, 2009; Ciarlini and others, 2011; Hung and others, 2012). Such individuals often exhibit the same behaviors seen in young children at risk of infection, including increased oral sampling of their environment and an urge to eat nonfood substances (**pica**) and dirt (**geophagia**).

Table 7. Primates seropositive for *Baylisascaris* larva migrants.¹

[>, greater than]

Host	Location	Number of animals affected	Reference ²
Black-and-white ruffed lemur	Missouri	1	Zimmerman and others (2010).
Red-handed (Midas) tamarin	Indiana	³ 1	M.C. Spriggs, unpub. data (2009).
Mantled guereza (Abyssinian black-and-white Colobus monkey)	Tennessee	9	Zimmerman and others (2010).
De Brazza's monkey	Indiana	2	Zimmerman and others (2010).
Diana monkey	Oklahoma	6	Zimmerman and others (2010).
Francois' langur	Tennessee	1	Zimmerman and others (2010).
Rhesus macaque	Wisconsin	8	K.R. Kazacos, unpub. data (2006).
Lion-tailed macaque	Tennessee	9	Zimmerman and others (2010).
Hamadryas baboon	Tennessee	2	Zimmerman and others (2010).
Olive baboon	Georgia	³ 1	M.L. Eberhard and others, unpub. data (2002).
White-handed gibbon	Tennessee	1	Zimmerman and others (2010).
Northern white-cheeked gibbon	Tennessee	4	Zimmerman and others (2010).
Siamang	Oklahoma	2	Zimmerman and others (2010).
	Tennessee	2	Zimmerman and others (2010).
Western lowland gorilla	Tennessee	3	Zimmerman and others (2010).
Sumatran orangutan	Tennessee	2	Zimmerman and others (2010).
Bornean orangutan	Tennessee	³ 1	D. Zimmerman, unpub. data (2005).
Bornean orangutan hybrid	Wisconsin	³ 1	Hanley and others (2006).

Table 7. Primates seropositive for *Baylisascaris larva migrans*.¹—Continued

[>, greater than]

Host	Location	Number of animals affected	Reference ²
Human	California	⁴ 1	Goldberg and others (1993).
		³ 1	Kazacos and others (2002).
		³ 1	Rowley and others (2000).
		³ 1	Park and others (2000).
		³ 1	Schultz (2002); Murray and Kazacos (2004).
		4	K.R. Kazacos and others, unpub. data (2002).
		³ 1	C. Langelier and others, unpub. data (2015).
	Illinois	³ 2	Gavin and others (2002); Kazacos and others (2002); Mets and others (2003).
		³ 1	Fox and others (1985).
	Louisiana	³ 1	Pai and others (2007)
	Massachusetts	³ 1	Kelly and others (2012); Peters and others (2012).
	Michigan	³ 1	J.M. Proos and others, unpub. data (1993).
	Minnesota	³ 2	Moertel and others (2001).
	Missouri	³ 1	Anderson and others (1975).
		2	Anderson and others (1975).
	New York	³ 1	Mehta and others (2010).
		³ 1	C.J. Crosley and others, unpub. data (2005); Crosley and Kazacos (2005).
		³ 1	Perlman and others (2010).
		³ 1	Cunningham and others (1994).
		2	Cunningham and others (1994).
		⁴ 1	Saffra and others (2010).
		⁴ 1	Liu and others (2015).
	Oregon	³ 1	Chun and others (2009).
		³ 1	M. Lahr and R.D. Jensen, written commun. (1986), in Cunningham and others (1994).
	Pennsylvania	³ 1	Huff and others (1984).
	Georgia	7	C.A. Hall and others, unpub. data, oral commun. (2014).
	Various states	>100	K.R. Kazacos and others, unpub. data (1995–2010).
	Germany	4	Conraths and others (1996).
	Ontario	³ 1	Hajek and others (2009).
		³ 1	Reilly (2008); Haider and others (2012).

¹ Serology was done at Purdue University by enzyme-linked immunosorbent assay (ELISA) using *B. procyonis* larval excretory-secretory antigens (Dangoudoubiyam and others, 2011), except for Anderson and others (1975 [indirect hemagglutination and bentonite flocculation for *Ascaris*]), Huff and others (1984 [indirect immunofluorescence]), Fox and others (1985 [indirect immunofluorescence and ELISA using embryonated egg antigens]), Goldberg and others (1993 [Western blotting]), Conraths and others (1996 [Western blotting]), and C. Langelier and others, unpub. data (2015 [Western blotting]).

² Cases have been confirmed by the author and information and data are on file with the author.

³ Clinically affected with *Baylisascaris* NLM.

⁴ Clinically affected with *Baylisascaris* OLM.

Table 8. Cases of *Baylisascaris neural larva migrants* in humans.

[Partial list; there may be other cases of which the author is not aware. NR, not reported]

Year of onset or presentation	Patient age	Patient sex	Location	Risk factors and notes	Outcome	Reference
1973	18 months	Female	Missouri	Frequent geophagia; lived on a farm	Weakness, spasticity	Anderson and others (1975).
1980	10 months	Male	Pennsylvania	Frequent pica; raccoons dened in chimneys	Fatal	Huff and others (1984); Brown and Huff (1983).
1984	18 months	Male	Illinois	Pica of contaminated firewood bark; Down syndrome	Fatal	Fox and others (1985).
Circa 1985	21 years	Male	Oregon	Geophagia, pica, developmental disability ¹	Persistent central nervous system deficits, seizures, paralysis of one side of the body	Cunningham and others (1994).
1990	13 months	Male	New York	Pica, geophagia near raccoon latrine on a farm; raccoons common ¹	Severe central nervous system impairment, wheelchair bound, cortical blindness, muscular weakness or paralysis of one side of the body, brain atrophy	Cunningham and others (1994).
1993	9 months	Male	Michigan	Soil contact, probable pica; raccoons common in area ¹	Severe central nervous system deficits, cortical blindness, hearing loss, seizures, brain atrophy	J.M. Proos and others, unpub. data (1993); Murray and Kazacos (2004).
1993	13 months	Male	California	None noted, but geophagia likely; raccoons common in area and backyard	Severe central nervous system impairment, wheelchair bound, seizures, blindness, weakness or paralysis of one side of the body, incontinence, brain atrophy	Rowley and others (2000).
1996	6 years (onset 2.5 years)	Male	Illinois	Frequent pica and geophagia; contact with raccoon feces; developmental delay	Severe central nervous system impairment, wheelchair bound, seizures, incontinence, without speech	Gavin and others (2002).
1996	13 months	Male	Minnesota	None noted; exposure to pet and feral raccoons ¹	Fatal	Moertel and others (2001).
1997	19 months	Male	Minnesota	Developmental delay, Klinefelter syndrome	Fatal	Moertel and others (2001).
1998	11 months	Male	California	Pica and geophagia; many raccoons and raccoon latrines on property	Severe central nervous system impairment, seizures, profound visual impairment	Park and others (2000).
2000	2.5 years	Male	Illinois	Pica and geophagia, including from a raccoon latrine	Severe central nervous system impairment, cortical blindness, coma , marked muscle tension	Gavin and others (2002); Kazacos and others (2002).

Table 8. Cases of *Baylisascaris* neural larva migrans in humans—Continued.

[Partial list; there may be other cases of which the author is not aware. NR, not reported]

Year of onset or presentation	Patient age	Patient sex	Location	Risk factors and notes	Outcome	Reference
2000	17 years	Male	California	Marked geophagia, including, from a contaminated sandbox; severe developmental disability	Fatal	Kazacos and others (2002).
2002	11 months	Male	California	Geophagia, pica from a raccoon feces-contaminated area in childcare facility ¹	Severe central nervous system deficits, seizures, cortical blindness; gradual improvement, but with persistent deficits	Schultz (2002); Murray and Kazacos (2004); K.R. Kazacos, unpub. data (2002–4).
2004	4 years	Male	Louisiana	None noted; raccoons present in neighborhood ¹	Mild central nervous system deficits, incoordination, then full recovery	Pai and others (2007).
2004	15 months	Female	New York	Exposure to soil in front yard; raccoons common, latrine on roof ¹	Severe central nervous system impairment, seizures, profound cognitive deficits, brain atrophy	C.J. Crosley and others, unpub. data (2005); Crosley and Kazacos (2005).
2005	7 years	Male	Ontario	Contact with positive raccoon latrines and an open sandbox in a yard; geophagia; puts hands in his mouth; autism; attention deficit-hyperactivity disorder	Improvement with treatment; seizures, cortical visual impairment, no speech, brain atrophy	Cheney (2005); Chris (2005); Hajek and others (2009).
2007	17 years	Male	Oregon	Multiple substance abuse; neuropsychiatric problems	Gradual improvement with significant cognitive deficits in memory, processing, communication, attention, insight	Chun and others (2009).
2007	18 months	Female	Missouri	Geophagia, contact with contaminated soil in a county park where raccoons common ¹	Severe central nervous system impairment, seizures, mild or partial paralysis, cortical blindness, brain atrophy	Mehta and others (2010).
2008	12 months	Male	New York	None noted; raccoons known in neighborhood	Severe central nervous system impairment, cortical blindness, lack of cognitive function, spastic paralysis of corresponding parts on both sides of the body, brain atrophy	Perlman and others (2010).
2008	14 months	Male	Massachusetts	Frequent pica and geophagia; oral contact with family members' shoes; raccoons common in area	Improvement following treatment; residual partial paralysis of the lower limbs, language delay, brain atrophy	Kelly and others (2009, 2012); Peters and others (2012).

Table 8. Cases of *Baylisascaris* neural larva migrants in humans.—Continued

[Partial list; there may be other cases of which the author is not aware. NR, not reported]

Year of onset or presentation	Patient age	Patient sex	Location	Risk factors and notes	Outcome	Reference
2008	14 months	Male	Ontario	Puts hands in his mouth; raccoons in the immediate vicinity	Severe central nervous system deficits, cortical blindness, unable to stand	Reilly (2008); Haider and others (2012).
2009	54 years	Male	Missouri	Mental retardation; eating food scraps from public garbage cans ¹	Fatal	Moore (2009); Ciarlini and others (2011).
NR	73 years	Female	British Columbia	Alzheimer's dementia that likely predisposed the patient to infection	Incidental finding at autopsy	Hung and others (2012).
2015	63 years	Male	California	Worked under a house where raccoons and their feces were frequently observed. Ate lunch without washing hands.	Severe progressive central nervous system impairment; confusion, cognitive deficits, incoordination; gradual improvement following treatment	C. Langelier and others, written commun. (2015).

¹ K.R. Kazacos, unpub. data (1985–2009); data on file with the author.

Human infection with *Baylisascaris* includes asymptomatic infection, covert infection, visceral infection or disease (visceral larva migrans, VLM), central nervous system (CNS) infection or disease (neural larva migrans, NLM), and (or) ocular infection or disease (ocular larva migrans, OLM) (Kazacos, 1991, 1997, 2000, 2001; Sorvillo and others, 2002; Murray and Kazacos, 2004; Gavin and others, 2005; Wise and others, 2005; Shafir and others, 2006; Kazacos and others, 2013; Singaravelu and others, 2016). The different types vary primarily in the dose of infecting eggs and the location and extent of tissue damage and inflammation caused by migrating larvae. The two most important clinical problems related to *Baylisascaris* infection are CNS disease resulting from brain invasion and encephalitis (NLM) and ocular disease caused by invasion of the eye (OLM and diffuse unilateral subacute neuroretinitis, DUSN). The more eggs ingested by a person, the greater the chances of developing one or both of these conditions, due to the increased likelihood of larvae entering the brain or eye. If enough eggs are ingested to result in CNS disease, the patient may also show evidence of visceral disease (VLM) caused by early larval migration through the liver and lungs, and (or) eye disease (OLM) caused by concomitant larval invasion of the eye.

Asymptomatic Infection

Most cases of *Baylisascaris* infection are the result of incidental or low-level infection with eggs and are asymptomatic, that is, they will not result in recognizable clinical signs. This is because, in addition to the low levels involved, the vast majority (an estimated 93–95 percent) of migrating larvae enter the muscles, connective tissue, or visceral organs, where they are walled off in granulomas (Kazacos, 1986, 1991, 1997, 2001). Once this happens, they settle down, become quiescent, and will not usually migrate further or cause additional harm. A few larvae may also enter the CNS and become encapsulated there, ceasing their migration; this is known in animals (Tiner 1953a; Kazacos, 1997, 2001; Sheppard and Kazacos, 1997) and was recently demonstrated in humans (Hung and others, 2012). Humans may have incidental CNS invasion without recognizable clinical signs more often than is presently known. Such individuals may or may not (but often do) develop detectable levels of antibodies that indicate that they are infected, but they do not have any or enough larvae in sensitive or

critical locations such as the brain or eyes to result in serious clinical problems. In essence, these people represent a background level of low infection in the population that, along with covert infection, may only be identified through **antibody** testing (Cunningham and others, 1994; Brinkman and others, 2003; Zimmerman and others, 2010; Rascoe and others, 2013).

Covert Infection

Larger numbers of ingested eggs and larvae migrating in various tissues may result in nonspecific clinical signs, so-called covert or hidden infection. Best described for *Toxocara* infection (Taylor and others, 1987), covert infection is also known to occur with *Baylisascaris*. With covert infection, more tissue is damaged and inflamed, causing some clinical problems that are generally too nonspecific to allow a physician to make a correct diagnosis. With *Toxocara*, and probably *Baylisascaris*, patients' complaints include abdominal pain, cough, headache, sleep disturbances, and the like, all of which can occur with or are mimicked by other infections or conditions. Depending on the level of infection, patients may or may not have an eosinophilia, but their blood tests usually will show they are seropositive for antibodies (Taylor and others, 1987). Even though they are known to occur based on epidemiologic studies, the vast majority of these cases will be missed and (or) misdiagnosed by clinicians.

Baylisascaris Visceral Larva Migrans

Once someone ingests *Baylisascaris* eggs, larvae hatch in the intestine and begin their migration through the intestinal wall and into internal organs. Damage to the liver and lungs can cause migration-induced **pathological** changes and clinical signs including an enlarged liver, fever, cough, and difficulty breathing (Kazacos, 1997, 2000; Kazacos and others, 1981, 2013; Wyand-Oullette and others, 1983; Singaravelu and others, 2016). Patients will often develop high numbers of eosinophils in their blood in response to larval **antigens** (Fox and others, 1985; Kazacos, 1997). In one case, *B. procyonis* VLM apparently caused the sudden death of a 10-year-old boy in Massachusetts from a nodular eosinophilic mass inside the heart (Boschetti and Kasznica, 1995). Within the mass were the remains of a large (60–70 micrometer diameter) degenerating ascarid larva.

Clinical Disease in Humans

Clinical Disease in Humans

Baylisascaris Neural Larva Migrants and Encephalitis

Clinical neurologic disease due to NLM represents the high end of the spectrum of *Baylisascaris* infection, in which a person has ingested many eggs and sufficient larvae are entering the brain and spinal cord to result in clinically significant and potentially life-threatening disease. The severity and progression of CNS disease in *Baylisascaris* encephalitis depends on the number of eggs ingested, the number of larvae entering the brain, the location and extent of migration damage and inflammation in the brain, and, to some extent, the size of the brain (Kazacos, 1996b, 1997, 2000, 2001; Kazacos and others, 2013; Singaravelu and others, 2016). Thus, clinical disease varies from mild or insidious, slowly progressive CNS disease with subtle clinical signs, to severe, rapidly progressive disease with marked clinical signs (Kazacos, 2001; Murray and Kazacos, 2004). Even though a single larva in the brain of a mouse or small bird can be fatal, the brain of a human is quite

large by comparison and can absorb a certain level of larvae and damage before clinical signs become apparent (Hung and others, 2012). Clinical signs of *Baylisascaris* encephalitis can develop as early as 2–4 weeks postinfection and progress rapidly in children, who are both smaller in size and likely to have ingested a larger number of infective eggs than adults (Kazacos, 2000).

Clinical signs in affected humans resemble those seen in nonhuman primates suffering from *Baylisascaris* NLM (Kazacos, Wirtz, and others, 1981). There are subtle initial changes in behavior or habits, and with increasing neural damage and inflammation, clinical signs may worsen quickly (Kazacos, 2000, 2001; Murray and Kazacos, 2004; Kazacos and others, 2013). As seen in animals, including nonhuman primates, milder disease from lower level infection can manifest as any combination of subtle neurologic problems and deficits. Clinical signs in heavily infected children are more severe, reflecting extensive damage to the nervous system by migrating larvae. Such patients may undergo rapidly progressive brain damage that may result in coma and death (Kazacos, 2000).



A. Young child with central nervous system disease and blindness, infected with *B. procyonis* at a university daycare facility in southern California.

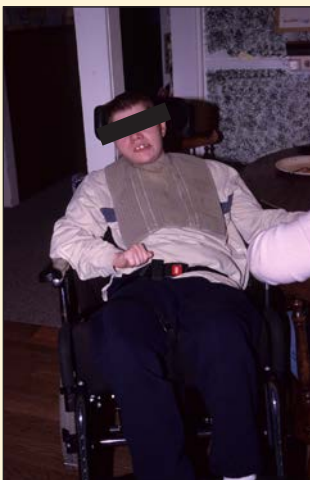

B. Young man, severely disabled and confined to a wheelchair as a result of being infected with *B. procyonis* as an infant on a dairy farm in upstate New York.

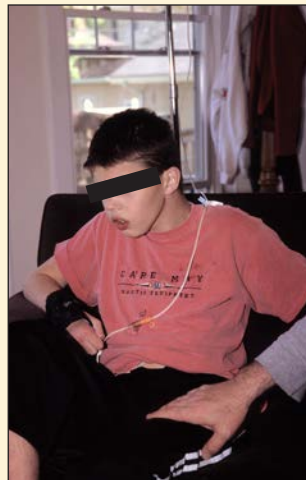

C. Young man, severely disabled with both NLM and OLM–DUSN after being infected with *B. procyonis* as a child in his yard in the Chicago suburbs.

Human cases of *Baylisascaris* neural larva migrants. (Photos by Kevin Kazacos)

Children who survive may have profound neurologic impairment, with muscular weakness or paralysis, blindness, seizures, incontinence, and severe developmental delays. They may be incapacitated, wheelchair-bound, or in a chronic vegetative state (Kazacos, 2000). Even if they can be stabilized initially with aggressive treatment, patients may progressively worsen over time as the brain undergoes postinflammatory wasting with shrinkage and selective loss of white matter (Cunningham and others, 1994; Rowley and others, 2000). Signs of VLM may also be present in patients with clinical NLM, but VLM signs are greatly overshadowed by the signs affecting the nervous system. Patients with clinical NLM may also develop lesions of OLM due to concomitant larval invasion of the eye.

***Baylisascaris* Ocular Larva Migrans and Diffuse Unilateral Subacute Neuroretinitis**

Some patients with *Baylisascaris* encephalitis also develop eye disease, because of increased larval numbers, dissemination, and eye invasion (Rowley and others, 2000; Park and others, 2000; Gavin and others, 2002; Mets and others, 2003; Hajek and others, 2009). However, most cases of *Baylisascaris*-induced eye disease are stand-alone cases and do not have any other recognizable clinical signs (Goldberg and others, 1993; Saffra and others, 2010; Liu and others, 2015). This is because a single larva entering the eye can cause serious clinical problems, and this occurs by chance, based on accidental ingestion of infective eggs. On a population level, the more people who are exposed to even low-level infection, which is common, the greater the chance of ocular invasion and clinical eye disease developing in some individuals. This explains why more cases of OLM and DUSN than cases of clinical NLM are seen in humans.

Patients with ocular invasion typically experience sudden blurred or loss of vision in one eye, and ophthalmologic examination reveals lesions of DUSN, including inflammatory and degenerative changes affecting the retina, retinal vessels, and optic nerve head (Gass and Braunstein, 1983; Goldberg and others, 1993; Saffra and others, 2010). These changes may be accompanied by migration tracks and infiltrates in the retina and (or) choroid, and sometimes

granuloma formation (Goldberg and others, 1993; Liu and others, 2015). If larvae are seen in the eye and are away from sensitive structures, they are usually killed using laser photocoagulation (Goldberg and others, 1993; Casella and others, 1998; Saffra and others, 2010). Larvae seen in the eye can be photographed and measured, and their length and other morphologic characteristics can be used to identify them as probable *Baylisascaris*, separating them from other possible parasites (Goldberg and others, 1993).

Anthelmintic treatment of DUSN has also been advocated (Gass and others, 1992), but has had mixed results; in several cases anthelmintic treatment was apparently successful (Cortez and others, 2005; Tarantola and others, 2011), while in others it was not effective (Casella and others, 1998).

Clinical Disease in Humans

Clinical signs of neural larva migrans in children.

[From Kazacos (2000)]

Lower level infection	Heavy infection
Dullness and somnolence	Sudden onset of lethargy.
Tremors or unsteadiness	Dullness and irritability.
Confusion	Neck rigidity and (or) twisting.
Learning disability	Loss of fine motor skills.
Developmental regression	Decreased head control.
	Inability to sit, stand, or walk without assistance.
	Impaired vision or blindness.
	Eye deviation and (or) rapid involuntary eye movements.
	Speech deterioration.
	Problems with eating.
	Increase or loss of muscle tone.
	Extension of the extremities.
	Arching of the body.
	Stupor.
	Coma.
	Death.

Baylisascaris is also well known as a cause of clinical OLM, and at least 28 cases have been recognized in North America and Europe, including 24 published reports (table 9). OLM and DUSN due to *B. procyonis* are usually seen in older children and adults and are clinically similar to toxocaral OLM

and DUSN, except that the larvae are much larger and ocular damage from larval migration may be more severe. Human cases have been linked to keeping pet raccoons (Raymond and others, 1978; Kuchle and others, 1993) or having contact with wild raccoons and contaminated environments.

Table 9. Cases of *Baylisascaris* ocular larva migrants-diffuse unilateral subacute neuroretinitis in humans.

[Partial list, there are likely other cases of which the author is not aware; NR, not reported; CLM, cutaneous larva migrants; NLM, neural larva migrants; DUSN, diffuse unilateral subacute neuroretinitis]

Year of onset or presentation	Patient age	Patient sex	Location	Worm seen?	Length of worm in micrometers	Notes	Reference
1949	25 years	Male	Florida	Yes	1,500	—	Parsons (1952).
1960	22 years	Female	Austria	Yes	1,700	Infected raccoons present in area ¹	Schrott (1961).
1974	23 years	Male	Michigan	Yes	1,600	Infected raccoons common in area	Raymond and others (1978).
1976	13 years	Female	Kentucky	Yes	2,000	Pet raccoon	Raymond and others (1978).
NR	13 years	Male	Nebraska	Yes	1,500–2,000	Infected raccoons common in area ¹	Gass and Braunstein (1983).
NR	65 years	Female	Illinois	Yes	1,500–2,000	Infected raccoons common in area ¹	Gass and Braunstein (1983).
NR	25 years	Male	Illinois	Yes	1,500–2,000	Infected raccoons common in area ¹	Gass and Braunstein (1983).
NR	NR	Female	Illinois	Yes	1,500–2,000	Infected raccoons common in area ¹	Gass and Braunstein (1983).
1985	42 years	Male	Wisconsin	Yes	1,260	Outdoorsman; contact with raccoon den	Williams and others (1988).
NR	27 years	Male	Pennsylvania	Yes	1,600	Infected raccoons common in area	Sivalingam and others (1991).
1991	48 years	Female	Germany	Yes	1,500	Pet raccoon	Kuchle and others (1993).
Circa 1992	29 years	Male	California	Yes	1,727	Infected raccoons common in area ¹	Goldberg and others (1993).
1995	15 years	Male	Brazil	Yes	1,500–2,000	Nonraccoon procyonids and skunks in area	Cialdini and others (1999).
1996	6 years	Male	Illinois	No	NR	NLM with ocular lesions of DUSN, positive serology	Gavin and others (2002); Mets and others (2003).
1997	16 years	Female	Brazil	Yes	1,600–2,000	Dog contact; CLM	Amaro (2000).
NR	13 months	Male	California	NR	NR	NLM with ocular lesions suggestive of DUSN; positive brain biopsy and serology	Rowley and others (2000).
1998	11 months	Male	California	No	NR	NLM with ocular lesions of DUSN; positive serology	Park and others (2000).

Table 9. Cases of *Baylisascaris* ocular larva migrans-diffuse unilateral subacute neuroretinitis in humans.—Continued

[Partial list, there are likely other cases of which the author is not aware; NR, not reported; CLM, cutaneous larva migrans; NLM, neural larva migrans; DUSN, diffuse unilateral subacute neuroretinitis]

Year of onset or presentation	Patient age	Patient sex	Location	Worm seen?	Length of worm in micrometers	Notes	Reference
1999	16 years	Male	Ohio	Yes	1,500	Infected raccoons common in area; larva recovered ¹	L.J. Chorich III and others, unpub. data (2000).
2000	2.5 years	Male	Illinois	No	NR	NLM with ocular lesions; positive serology	Gavin and others (2002); Mets and others (2003).
NR	7 years	Male	Ontario	No	NR	NLM with ocular lesions of DUSN; positive serology	Hajek and others (2009).
2001	40 years	Male	Ohio	Yes	1,500	Infected raccoons common in area; positive serology ¹	S.M. Gordon and others, unpub. data (2001).
NR	50 years	Male	Illinois	Yes	1,563	Infected raccoons common in area ¹	G.A. Fishman and others, unpub. data (2001).
Circa 2006	37 years	Male	Ohio	Yes	NR	Positive serology; infected raccoons common in area	Brasil and others (2006).
NR	15 years	Female	New York	Yes	1,850	Infected raccoons in area; raccoons seen in immediate vicinity	Saffra and others (2010).
2009	45 years	Male	Iowa	Yes	1,270	Turkey hunter; contact with soil positive for infective <i>B. procyonis</i> eggs ¹	Tarantola and others (2011).
2009	47 years	Male	California	Yes	1,347	Infected raccoons common in area ¹	D.M. Hirota and others, unpub. data (2009).
2009	12 years	Female	New York	No	NR	Infected raccoons occur in area; positive ocular serology ¹	Liu and others (2015).
2010	41 years	Female	Connecticut	Yes	1,400–1,425	Infected raccoons common in area ¹	Goldberg and Bhatnagar (2012).

¹ K.R. Kazacos, unpub. data (1985–2010); data on file with the author.

Animal Infections

Raccoons

The common raccoon is a member of the Family Procyonidae, which also includes the crab-eating raccoon of Central and South America, the critically endangered Cozumel or pygmy raccoon on Cozumel Island in Mexico, coatis, the ring-tail and cacomistle, the kinkajou, and olingos, all occurring in different parts of the Americas. With regard to raccoons, *Baylisascaris procyonis* has thus far only been found in the common raccoon, and unless otherwise specified, “raccoon” will refer to that species. Prevalence of *B. procyonis* in raccoons varies as a function of the examination technique used (**necropsy**, fecal examination of individuals or latrines), season, predominant land use where the animals live, animals’ ages, and other factors (Kazacos, 2001; Page and others, 2005). Raccoons infected with *B. procyonis* usually appear normal and do not show any clinical signs, although very heavy infections in young raccoons have occasionally caused intestinal blockage and death (Stone, 1983; Carlson and Nielsen, 1984). Migration of *B. procyonis* beyond the intestines, including somatic migration, does not appear to occur in raccoons.

Due to age-related differences in susceptibility and transmission, *B. procyonis* typically has a higher prevalence in juvenile raccoons (91–94 percent) than in adults (37–55 percent), although this does not hold true in all surveys. In areas of high prevalence, the average number of parasites in an animal (the intensity) typically ranges from 43 to 52 worms, with juvenile raccoons usually having a higher mean intensity (48–62, range 1–480) than adult raccoons (12–22, range 1–257); males usually have a higher prevalence of infection than females, although this may also vary by study (Snyder and Fitzgerald, 1985; Ermer and Fodge, 1986; Kazacos, 2001; Cottrell and others, 2014; Jardine and others, 2014). In some areas, such as the southern United States, prevalences and mean intensities of infection may be considerably lower (Blizzard, Davis, and others, 2010; Blizzard, Yabsley, and others, 2010; Kresta and others, 2010; Reed and others, 2012) (table 5). The age distribution of *B. procyonis* in raccoons correlates with what is known about the parasite’s life cycle (fig. 8): namely, that young raccoons in their first season are very susceptible to egg infection and appear to recruit the parasite into the raccoon population and have higher worm burdens, egg shedding, and prevalence of infection.

In some areas, primarily northern temperate regions, the prevalence of *B. procyonis* varies with season (Page and others, 2005), and the parasite population undergoes a yearly cycle with an apparent self-cure in raccoons during the winter months (Kazacos, 2001). Studies involving 1,050 raccoons from the Midwestern United States corroborated this, with strong evidence of a decrease in the worm population from January through June and an increase from June to December (Page and others, 2016). Seasonal recruitment of the parasite and its increase in prevalence in juvenile raccoons likely

contributes to the overall increase in prevalence in raccoons seen in an area over the summer and fall months (Kazacos, 2001; Jardine and others, 2014), although this may also be affected by other factors (Page, 2013). As raccoons become older, age resistance and (or) intestinal immunity combined with spontaneous elimination of the parasites may contribute to the lower prevalence of *B. procyonis* in adults. However, adults continue to become infected when they ingest paratenic hosts carrying larvae through predation or scavenging (Kazacos, 1983b; Kazacos and Boyce, 1989; Kazacos, 2001; Reed and others, 2012), and in some cases by ingesting infective eggs (the age dichotomy in transmission method is likely not 100 percent).

Paratenic Hosts

When it comes to larval infection, *Baylisascaris procyonis* is a remarkably nonspecific parasite. Larvae can infect a surprisingly wide variety of paratenic (transport) hosts. In fact, this parasite has one of the widest host infection and disease-producing capabilities of any worm parasite known, affecting numerous free-ranging and captive wildlife, zoo animals, domestic animals, and humans with NLM (Kazacos, 2001; Kazacos and others, 2013; Singaravelu and others, 2016).

Both wild and domestic animals act as paratenic hosts of *B. procyonis* and develop NLM (tables 1, 2, 10–21); however, susceptibility to *Baylisascaris larva migrans* varies among animal groups and species (Wirtz, 1982; Sheppard, 1995, 1996; Sheppard and Kazacos, 1997; Kazacos, 2001). Animal groups particularly susceptible to *Baylisascaris* NLM include rodents, rabbits, primates, and birds, based on the number of cases and species affected. Some animal groups and species appear to be less or only marginally susceptible, and parasite migration is limited to the intestinal wall or viscera; other groups and species appear to be resistant (Kazacos and Boyce, 1989; Kazacos, 2001). Despite this, one should be cautious concerning species susceptibility, because a determination of low susceptibility may simply reflect a lack of recognition of cases, and new species records are regularly added to the list of animals affected with NLM. However, no cases of *B. procyonis* NLM have been documented in opossums, which are commonly exposed when they forage at raccoon latrines (Page, 1998; Page and others, 1999), nor in cats, which groom considerably and eat rodents possibly contaminated with eggs and (or) containing third-stage larvae. No infections were seen in cats fed infective eggs or tissue larvae (Miyashita, 1993; K.R. Kazacos, unpub. data, 1981). Until recently, no cases had been seen in **raptors**, which are exposed when they prey on other animals or consume carcasses, or in adult hoofstock, which are exposed when they consume contaminated hay. Because limited or no migration was seen in sheep, goats, and swine experimentally infected with *B. procyonis* (Dubey, 1982; Snyder, 1983; Kazacos and Kazacos, 1984), it was believed that **ungulates** were only marginally susceptible to infection and would not develop NLM. However, lambs in Idaho were born

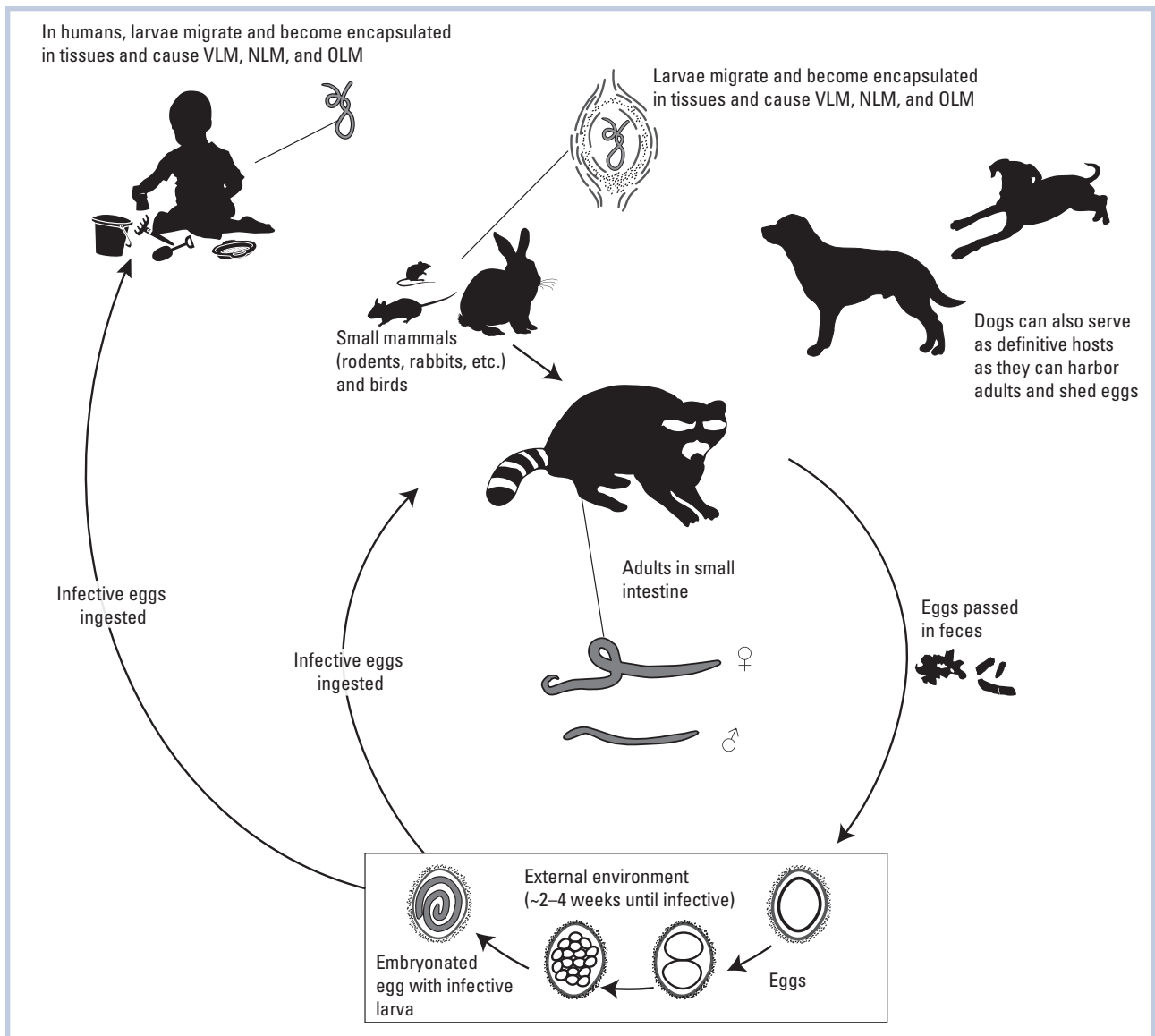

Figure 8. The life cycle of *Baylisascaris procyonis*.

with *Baylisascaris* encephalitis (Anderson, 1999), indicating not only that larvae can migrate through the body tissues of sheep, but that they can move through the placenta (**trans-placental** transfer) of pregnant ewes to infect unborn lambs, similar to *Toxocara canis* in dogs. How often this occurs in different mammals is unknown, but transplacental infection followed by subsequent parasite maturation in puppies is believed to occur in dogs (Kazacos, 2001, 2006). Recently, a feedlot steer was diagnosed with *Baylisascaris* encephalitis in Alberta, Canada (E. Janzen, pers. commun., 2009), further showing that ruminants can be infected in some instances

and should now be considered paratenic hosts. Interestingly, **shrews** were found to be resistant to experimental infection with *B. procyonis* eggs and larvae, at dosages much higher than those lethal to mice (Sheppard, 1996); the reasons for this resistance are unknown, but may include unique or potent gastrointestinal enzymes and (or) failure of eggs to hatch or larvae to survive (Kazacos, 2001). Unless complete necropsies are done, including a thorough examination of the brain in all cases of CNS disease, then apparent species limitations to *Baylisascaris* larva migrans should be regarded with caution.

Table 10. Rodents with naturally occurring *Baylisascaris* neural larva migrans.¹

[NR, not reported; >, greater than]

Host	Location	Probable parasite species	Number of animals affected	Reference
House mouse	Illinois	<i>B. procyonis</i>	Several	Tiner (1949; 1953a).
White-footed mouse	Illinois	<i>B. procyonis</i>	² 1	Tiner (1953a,b; 1954).
	Indiana	<i>B. procyonis</i>	² 1 and 1	Sheppard and Kazacos (1997); K.R. Kazacos, unpub. data (1984).
	Indiana	<i>B. procyonis</i>	10 of 46	Page (1998).
Deer mouse	California	<i>B. procyonis</i>	4 of 81	Evans (2002).
Brush mouse	California	<i>B. procyonis</i>	1	R.H. Evans, unpub. data (2001).
Meadow jumping mouse	Ontario	<i>B. procyonis</i>	1	D.J. Russell, unpub. data (2004).
Allegheny woodrat	Indiana	<i>B. procyonis</i>	1	K.R. Kazacos and S.A. Johnson, unpub. data (1996).
	Indiana	<i>B. procyonis</i>	1	Smyser, Johnson, and others (2013).
	New York	<i>B. procyonis</i>	10 of 10 and ³ 1	McGowan (1993).
	New Jersey	<i>B. procyonis</i>	1 and ³ 2	LoGiudice (2003).
	Pennsylvania	<i>B. procyonis</i>	1	J. Wright and others, unpub. data (1998).
Dusky-footed woodrat	California	<i>B. procyonis</i>	6 of 45	Evans (2002).
Muskrat	New York	<i>B. procyonis</i>	4	W.B. Stone, written commun. (1998).
	Ontario	<i>B. procyonis</i>	1	B.J. McEwen, unpub. data (1988).
Golden hamster	Washington	<i>B. procyonis</i>	1	M.M. Garner, written commun. (2010).
California pocket mouse	California	<i>B. procyonis</i>	1	R.H. Evans, unpub. data (2001).
Eastern chipmunk	Indiana	<i>B. procyonis</i>	1	K.R. Kazacos and S.A. Johnson, unpub. data (1998).
Eastern gray squirrel	Indiana	<i>B. procyonis</i>	6	K.R. Kazacos, unpub. data (1997; 2004; 2006).
	Illinois	<i>B. procyonis</i>	³ 2	K.R. Kazacos, unpub. data (1996)
	Washington	<i>B. procyonis</i>	11 of 16	Tseng (1997).
	California	<i>B. procyonis</i>	2 of 16	Evans (2002).
	Ontario	<i>B. procyonis</i>	³ 1	S.J. Best, unpub. data (1991).
	Ontario	<i>B. procyonis</i>	1	I.K. Barker, unpub. data (2003).
Eastern fox squirrel	Indiana	<i>B. procyonis</i>	2	K.R. Kazacos, unpub. data (1983).
	California	<i>B. procyonis</i>	5	Stringfield and Sedgwick (1997); C.E. Stringfield and others, unpub. data (1995–97).
	California	<i>B. procyonis</i>	4	M.M. Garner, written commun. (2010).
Red-tailed squirrel	Maryland	<i>B. procyonis</i>	1	Schueler (1973).
American red squirrel	Indiana	<i>B. procyonis</i>	1	K.R. Kazacos, unpub. data (1998).
	Ontario	<i>B. procyonis</i>	³ 1	I.K. Barker, unpub. data (2002).
Prevost's squirrel	California	<i>B. procyonis</i>	1 and ³ 2	M.M. Garner, written. commun. (2010).
Douglas squirrel	British Columbia	<i>B. procyonis</i>	1	Coates and others (1995).
Thirteen-lined ground squirrel	Illinois	<i>B. procyonis</i> or <i>B. columnaris</i> ⁴	28	Fritz and others (1968).
	Illinois	<i>B. procyonis</i>	1	Pigage and others (1983).
	Illinois	<i>B. procyonis</i>	1	J.I. Everitt and S.E. McDonald, unpub. data (1984).

Table 10. Rodents with naturally occurring *Baylisascaris* neural larva migrans.¹—Continued

[NR, not reported; >, greater than]

Host	Location	Probable parasite species	Number of animals affected	Reference
California ground squirrel	California	<i>B. procyonis</i>	20 of 119	Evans (2002).
	California	<i>B. procyonis</i>	1	C.E. Stringfield and others, unpub. data (1995).
Black-tailed prairie dog	Iowa	<i>B. procyonis</i>	NR	Greve (1985).
	New York and Wisconsin	<i>B. procyonis</i>	3 of 52	Dixon and others (1988).
	Ohio	<i>B. procyonis</i>	Several	M.T. Barrie, written commun. (2008).
	Illinois	<i>B. procyonis</i>	1	K.R. Kazacos and P.L. Wolff, unpub. data (1988).
	Ontario	<i>B. procyonis</i>	³ 1	D.A. Smith, unpub. data (2012).
Woodchuck	Pennsylvania	<i>B. procyonis</i> or <i>B. columnaris</i> ⁴	4 of 4	Richter and Kradel (1964).
	Connecticut	<i>B. procyonis</i> or <i>B. columnaris</i> ⁴	NR	Swerczek and Helmboldt (1970).
	Virginia	<i>B. procyonis</i>	3 of 3	Jacobson and others (1976).
	New York	<i>B. procyonis</i> or <i>B. columnaris</i> ⁴	6	Fleming and Caslick (1978).
	New York	<i>B. procyonis</i> or <i>B. columnaris</i> ⁴	5 of 5	Fleming and others (1979).
	Indiana	<i>B. procyonis</i>	1 and 3	Kazacos and others (1981); K.R. Kazacos, unpub. data (1985–1986).
	New York	<i>B. procyonis</i> or <i>B. columnaris</i> ⁴	12 of 12	Roth and others (1982).
	Iowa	<i>B. procyonis</i> or <i>B. columnaris</i> ⁴	NR	Greve (1985).
	Kentucky	<i>B. procyonis</i> or <i>B. columnaris</i> ⁴	1	Lyons and others (2001).
	West Virginia	<i>B. procyonis</i>	1	Owen and others (2004).
	Ontario	<i>B. procyonis</i>	1 and ³ 5	I.K. Barker, unpub. data (1989–2006).
	Ontario	<i>B. procyonis</i>	1 and ³ 2	B.J. McEwen, unpub. data (1988; 1990; 1992).
	Ontario	<i>B. procyonis</i>	1 and ³ 2	D.A. Smith, unpub. data (1992; 2004)
Western pocket gopher	California	<i>B. procyonis</i>	1	K.R. Kazacos and F.H. Dunker, unpub. data (1996).
Botta's pocket gopher	California	<i>B. procyonis</i>	2 of 2	Evans (2002).
	California	<i>B. procyonis</i>	2	K.R. Kazacos and F.H. Dunker, unpub. data (1997).
Domestic guinea pig	Missouri	<i>B. procyonis</i>	30 of 50	Van Anel and others (1995).
	Nova Scotia	<i>B. procyonis</i>	2	Craig and others (1995).
Patagonian mara	Illinois	<i>B. procyonis</i>	4	K.R. Kazacos and others, unpub. data (1989).
Capybara	Illinois	<i>B. procyonis</i>	1	K.R. Kazacos and others, unpub. data (1987).
Long-tailed chinchilla	Pennsylvania	<i>B. procyonis</i> or <i>B. columnaris</i> ⁴	6	Richter and Kradel (1964).
	Ontario	<i>B. procyonis</i>	100	Sanford (1989).
	Minnesota	<i>B. procyonis</i>	17 of 1,400	A.Wuensmann and K.R. Kazacos, unpub. data (2007).

Table 10. Rodents with naturally occurring *Baylisascaris* neural larva migrans.¹—Continued

[NR, not reported; >, greater than]

Host	Location	Probable parasite species	Number of animals affected	Reference
North American porcupine	New Jersey	<i>B. procyonis</i>	3	Medway and others (1989).
	Indiana	<i>B. procyonis</i>	2	Fitzgerald and others (1991).
	New York	<i>B. procyonis</i>	2	W.B. Stone, written commun. (1998).
	Massachusetts	<i>B. procyonis</i>	³ 2	F.S. Tseng, unpub. data (2007).
	Washington	<i>B. procyonis</i>	1	J.R. Huckabee, unpub. data (2001).
Western Canadian porcupine	Manitoba	<i>B. procyonis</i>	1	Thompson and others (2008).
Brazilian porcupine	Florida	<i>B. procyonis</i>	1	R.L. Ball, written commun. (2000).
Nutria	Michigan	<i>B. procyonis</i> or <i>B. columnaris</i> ⁴	20 of 35	Dade and others (1977).
	Germany	<i>B. procyonis</i>	65	Koch and Rapp (1981).
Mountain beaver	Washington	<i>B. procyonis</i>	3	J.R. Huckabee, unpub. data (2010).
North American beaver	Ireland	<i>B. procyonis</i>	>3	Kelly and Innes (1966).
	New York	<i>B. procyonis</i>	2	W.B. Stone, written commun. (1998).
	Ontario	<i>B. procyonis</i>	³ 1	B.J. McEwen, unpub. data (1990).
	Ontario	<i>B. procyonis</i>	³ 1	D.J. Russell, unpub. data (2004).

¹ Cases have been confirmed by the author or cooperating board-certified pathologists, and information and data are on file with the author.² Positive for *Baylisascaris* neural larva migrans, but without clinical central nervous system disease.³ Probable case based on characteristic lesions, clinical signs, and (or) history of exposure; larvae not found or animals survived.⁴ In some cases, involvement of *B. columnaris* could not be ruled out. However, most of these cases are most likely *B. procyonis*.

Table 11. Rabbits with naturally occurring *Baylisascaris* neural larva migrans.¹

[NR, not reported]

Host	Location	Probable parasite species	Number of animals affected	Reference
Eastern cottontail	Illinois	<i>B. procyonis</i> or <i>B. columnaris</i> ³	1	Ferris and others (1960).
	Virginia	<i>B. procyonis</i>	16 of 60	Nettles and others (1975).
	Connecticut	<i>B. procyonis</i> or <i>B. columnaris</i> ³	1	Church and others (1975).
	Virginia	<i>B. procyonis</i>	18 of 72	Jacobson and others (1976).
	Iowa	<i>B. procyonis</i> or <i>B. columnaris</i> ³	NR	Greve (1985).
	Indiana	<i>B. procyonis</i>	² 1	K.R. Kazacos, unpub. data (1978).
	Indiana/Illinois	<i>B. procyonis</i>	3	K.R. Kazacos, unpub. data (1984).
	Illinois	<i>B. procyonis</i> or <i>B. columnaris</i> ³	1	R.H. Evans, unpub. data (1983).
	Illinois	<i>B. procyonis</i>	1	A.L. Shima and K.R. Kazacos, unpub. data (1985).
	Ontario	<i>B. procyonis</i>	1	I.K. Barker, unpub. data (1990).
Desert cottontail	California	<i>B. procyonis</i>	6 of 39	Evans (2002).
	California	<i>B. procyonis</i>	² 2	C.E. Stringfield and others, unpub. data (1995).
European rabbit (domesticated)	Connecticut	<i>B. procyonis</i>	Several	Church and others (1975).
	Michigan	<i>B. procyonis</i> or <i>B. columnaris</i> ³	80	Dade and others (1975).
	Indiana	<i>B. procyonis</i>	20–25	Kazacos and others (1983).
	Iowa	<i>B. procyonis</i>	NR	Greve (1985).
	Indiana	<i>B. procyonis</i>	3	Boyce and others (1988a).
	Indiana	<i>B. procyonis</i>	15	Kazacos and Kazacos (1988).
	Ontario	<i>B. procyonis</i>	NR	Sanford (1989).
	Washington	<i>B. procyonis</i>	4	Deeb and DiGiacomo (1994).
	Japan	<i>B. procyonis</i>	36	Furuoka and others (2003).
	Indiana	<i>B. procyonis</i>	Several	H.L. Shivaprasad, unpub. data (1979).
	Indiana	<i>B. procyonis</i>	2	D.W. Knapp and K.R. Kazacos, unpub. data (1985).
	Illinois	<i>B. procyonis</i>	2	K.R. Kazacos, unpub. data (1996).
	Illinois	<i>B. procyonis</i>	6	L.J. Hardy and K.R. Kazacos, unpub. data (1998).
	Illinois	<i>B. procyonis</i>	4	P.J. Didier, unpub. data (1982).
	Illinois	<i>B. procyonis</i>	2	R.H. Evans, unpub. data (1983).
	Indiana	<i>B. procyonis</i>	6	K.R. Kazacos, unpub. data (1984).
	Indiana	<i>B. procyonis</i>	² 2	K.R. Kazacos, unpub. data (1986).
	Indiana	<i>B. procyonis</i>	3	N.A.Q. Mehdi, unpub. data (1982).
	Indiana	<i>B. procyonis</i>	20	D.D. Harrington, unpub. data (1982).
	Indiana	<i>B. procyonis</i>	1	H.L. Thacker, unpub. data (1984).
	Indiana	<i>B. procyonis</i>	1	J.A. Engelhardt, unpub. data (1987).
	New York	<i>B. procyonis</i>	3	L. Roth, written commun. (1983).
	New York	<i>B. procyonis</i>	2	W.B. Stone and K.R. Kazacos, unpub. data (1987).
	Washington	<i>B. procyonis</i>	2	M.M. Garner, written commun. (2010).

¹ Cases have been confirmed by the author or cooperating board-certified pathologists, and information and data are on file with the author.² Probable case based on characteristic lesions, clinical signs, and (or) history of exposure; larvae not found or animals survived.³ In some cases, involvement of *B. columnaris* could not be ruled out; however, most of these cases are most likely *B. procyonis*.

Table 12. Carnivores with naturally occurring *Baylisascaris* neural larva migrants.¹[Probable parasite species *B. procyonis*]

Host	Location	Number of animals affected	Reference
Red (silver) fox	Iowa	4 of 4	Larson and Greve (1983); Greve (1985).
Domestic dog	Michigan	1	Thomas (1988).
	Indiana	1	Rudmann and others (1996).
	California	1	Windsor and others (2009).
	California	1	H.R. Galano and others, unpub. data (2005).
American badger	California	1	Evans (2002).
Southern sea otter	California	1	N.J. Thomas and others, unpub. data (1998).
Long-tailed weasel	California	1 of 7	Evans (2002).

¹ Cases have been confirmed by the author or cooperating board-certified pathologists, and information and data are on file with the author.

Table 13. Primates with naturally occurring *Baylisascaris neural larva migrans*.¹

Host	Location	Probable parasite species	Number of animals affected	Reference
Black-and-white ruffed lemur	Oklahoma	<i>B. procyonis</i>	2	Campbell and others (1997).
	Rhode Island	<i>B. procyonis</i>	6	J.C. Martin, unpub. data (1998–99).
	Tennessee	<i>B. procyonis</i>	3	S.J. Barrett, unpub. data (1996).
	California	<i>B. procyonis</i>	1	M.M. Garner, written commun. (2010).
	Missouri	<i>B. procyonis</i>	²⁷ of 11	A. Alexander and others, unpub. data (2013).
Red ruffed lemur	Rhode Island	<i>B. procyonis</i>	3	J.C. Martin, unpub. data (1998–99).
Ring-tailed lemur	Ontario	<i>B. procyonis</i>	³¹	T. Van Dreumel, unpub. data (2014).
White-headed lemur	Spain	<i>B. procyonis</i>	2	Jimenez Martinez and others (2015).
Coquerel's giant mouse lemur	California	<i>B. procyonis</i>	1	K.R. Kazacos and F.H. Dunker, unpub. data (1995).
Mohol bushbaby	Wisconsin	<i>B. procyonis</i>	²³	V.L. Clyde and R.S. Wallace, written commun. (2011).
White-headed marmoset	Texas	<i>B. columnaris</i>	3	Huntress and Spraker (1985); T.R. Spraker, written commun. (1986).
	Illinois and Texas	<i>B. columnaris</i>	1	K.R. Kazacos and P.L. Wolff, unpub. data (1986).
Black-mantled tamarin	Texas	<i>B. columnaris</i>	1	Huntress and Spraker (1985); T.R. Spraker, written commun. (1986).
Red-handed (Midas) tamarin	Texas	<i>B. columnaris</i>	1	Huntress and Spraker (1985); T.R. Spraker, written commun. (1986).
	Indiana	<i>B. procyonis</i>	1	M.C. Spriggs, unpub. data (2009).
Cottontop tamarin	Louisiana	<i>B. procyonis</i>	²¹	M.M. Garner, written commun. (2010).
Emperor tamarin	California	<i>B. procyonis</i>	1	M.M. Garner, written commun. (2010).
Golden-headed lion tamarin	Maryland	<i>B. procyonis</i>	2	Pessier and others (1997).
	California	<i>B. procyonis</i>	3	Stringfield and Sedgwick (1997); Pessier and others (1997).
Mantled guereza (Abyssinian black-and-white Colobus monkey)	Indiana	<i>B. procyonis</i>	1	J.A. Beck, written commun. (2014).
White-eared titi monkey	Maryland	<i>B. procyonis</i>	1 and ²¹	Beck and others (2010).
White-handed gibbon	Kansas	<i>B. procyonis</i>	1	Ball and others (1998).
Spider monkey	Maryland	<i>B. procyonis</i>	1	Garlick and others (1996).
De Brazza's monkey	Indiana	<i>B. procyonis</i>	2	C.L. Eng and K.R. Kazacos, unpub. data (1997).
Japanese macaque	Japan	<i>B. procyonis</i>	9	Sato and others (2005).
Rhesus macaque	Maryland	<i>B. procyonis</i>	7 of 13	Gozalo and others (2008).
Crab-eating macaque	Connecticut	<i>B. procyonis</i>	1	Shoieb and Radi (2014).
Bornean orangutan	Tennessee	<i>B. procyonis</i>	1	D. Zimmerman and others, unpub. data (2005).
Bornean orangutan hybrid	Wisconsin	<i>B. procyonis</i>	1	Hanley and others (2006).
Human ³	Pennsylvania	<i>B. procyonis</i>	1	Huff and others (1984).
	Illinois	<i>B. procyonis</i>	1	Fox and others (1985).
	California	<i>B. procyonis</i>	1	Rowley and others (2000).
		<i>B. procyonis</i>	1	Kazacos and others (2002).
	Missouri	<i>B. procyonis</i>	1	Moore (2009); Ciarlini and others (2011).
	British Columbia	<i>B. procyonis</i>	1	Hung and others (2012).

¹ Cases have been confirmed by the author or cooperating board-certified pathologists, with information and data on file with the author.² Probable case based on characteristic lesions, clinical signs, and (or) history of exposure; larvae not found or animals survived.³ Does not include serologically diagnosed cases.

Table 14. Miscellaneous mammals with naturally occurring *Baylisascaris* neural larva migrants.¹[Probable parasite species *B. procyonis*]

Host	Location	Number of animals affected	Reference
Marsupials			
Red kangaroo	Michigan	11 of 20	Agnew and others (1994).
Yellow-footed rock wallaby	California	² 2	Stringfield and Sedgwick (1997).
Woylie	California	² 1	J.E. Wynne, written commun. (1998).
Long-nosed potoroo	New York	² 1	K.A. Volle, unpub. data (2010).
Bennett's wallaby	Indiana	1	J.A. Beck and others, unpub. data (2014).
Bats			
Indian flying fox	California	² 1	Stringfield and Sedgwick (1997).
	Ontario	² 1	S.J. Best, unpub. data (1990).
Rodrigues flying fox	Washington	2	K.E. Helmick, unpub. data (2007).
Ungulates			
Domestic sheep	Idaho	1 of 3	Anderson (1999).
Domestic cow	Alberta	1	E. Janzen and others, unpub. data (2010).

¹ Cases have been confirmed by the author or cooperating board-certified pathologists, and information and data are on file with the author.² Probable case based on characteristic lesions, clinical signs, and (or) history of exposure; larvae were not found or animals survived.**Table 15.** Gamebirds with naturally occurring *Baylisascaris* neural larva migrants.¹

[NR, not reported]

Host	Location	Probable parasite species	Number of animals affected	Reference
Domestic chicken	Indiana	<i>B. procyonis</i>	622	Richardson and others (1980).
	Ontario	<i>B. procyonis</i>	² 2	D.A. Smith, written commun. (2015).
Chukar	Maryland	<i>B. procyonis</i>	1 of 30	Sass and Gorgacz (1978).
	Illinois	<i>B. procyonis</i>	² 1	P.J. Didier, unpub. data (1984).
	Ontario	<i>B. procyonis</i>	8	D.A. Smith, written commun. (2015).
Rock partridge	Ontario	<i>B. procyonis</i>	² 1	I.K. Barker, unpub. data (2007).
Ruffed grouse	New York	<i>B. procyonis</i>	3	W.B. Stone, written commun. (1998).
Common pheasant	Wisconsin	<i>B. procyonis</i>	200–400	Kazacos and others (1986).
Wild turkey	New York	<i>B. procyonis</i>	2	W.B. Stone, written commun. (1998).
Indian peafowl	Nebraska	<i>B. procyonis</i>	² 1	Armstrong and others (1989).
	Ontario	<i>B. procyonis</i>	1 and ² 1	D.A. Smith, unpub. data (1998; 2008).
Helmeted guineafowl	Ontario	<i>B. procyonis</i>	² 1	D.A. Smith, written commun. (2015).
Northern bobwhite	Indiana	<i>B. procyonis</i>	85 of 85	Reed and others (1981).
	Iowa	<i>B. procyonis</i>	NR	Greve (1985).
	Kansas	<i>B. procyonis</i> or <i>B. columnaris</i> ³	1	Williams and others (1997).
	Illinois	<i>B. procyonis</i>	640 of 712	K.R. Kazacos and others, unpub. data (2002).
California quail	California	<i>B. procyonis</i>	7 of 29	Evans (2002).
Australian brushturkey	Indiana and Missouri	<i>B. procyonis</i>	1	Kazacos and others (1982).

¹ Cases have been confirmed by the author or cooperating board-certified pathologists, and information and data are on file with the author.² Probable case based on characteristic lesions, clinical signs, and (or) history of exposure; larvae were not found or animals survived.³ In some cases, involvement of *B. columnaris* could not be ruled out; however, most of these cases are most likely *B. procyonis*.

Table 16. Perching birds with naturally occurring *Baylisascaris* neural larva migrans.¹[Probable parasite species *B. procyonis*]

Host	Location	Number of animals affected	Reference
House sparrow	California	3 of 111	Evans (2002).
Bushtit	California	3 of 3	Evans (2002).
Canary	California	3	B.C. Barr, written commun. (1998).
	California	12 of 22	Loretti and others (2008).
House finch	California	8 of 56	Evans (2002).
Northern cardinal	Indiana	1	K.R. Kazacos, unpub. data (2001).
Spotted towhee	California	1	Evans (2002).
Loggerhead shrike	California	1 of 13	Evans (2002).
California thrasher	California	3 of 8	Evans (2002).
Northern mockingbird	California	8 of 74	Evans (2002).
American robin	Illinois	1	Evans and Tangredi (1985).
European starling	California	3 of 68	Evans (2002).
Blue jay	Illinois	2	Evans and Tangredi (1985).
Western scrub jay	California	7 of 8	Evans (2002).
American crow	New York	1	B.P. Tangredi and K.R. Kazacos, unpub. data (1998).
	California	1 of 122	Evans (2002).

¹ Cases have been confirmed by the author or cooperating board-certified pathologists, and information and data are on file with the author.**Table 17.** Wading birds, shorebirds, diving birds, and **waterfowl** with naturally occurring *Baylisascaris* neural larva migrans.¹[Probable parasite species *B. procyonis*]

Host	Location	Number of animals affected	Reference
Black-crowned night heron	California	2 of 38	Evans (2002).
Sanderling	California	1 of 4	Evans (2002).
Inca tern	California	² 1	M.M. Garner, written commun. (2010).
Mallard X	California	2 of 3	Evans (2002).
Crested screamer	Manitoba	2	Thompson and others, (2008).
	Tennessee	2	D. Zimmerman and others, unpub. data (2003).

¹ Cases have been confirmed by the author or cooperating board-certified pathologists, and information and data are on file with the author.² Probable case based on characteristic lesions, clinical signs, and (or) history of exposure; larvae were not found or animals survived.

Table 18. Parrots with naturally occurring *Baylisascaris* neural larva migrans.¹[Probable parasite species *B. procyonis*]

Host	Location	Number of animals affected	Reference
Budgerigar	California	11	B.C. Barr, written commun. (1998).
	Ontario	² 3	Russell (2006).
Eastern rosella	Ontario	² 1	D.A. Smith, written commun. (2015).
Rosella, unknown species	Ontario	² 4	D.A. Smith, written commun. (2015).
Blue-and-yellow macaw	Nebraska	3 of 4	Armstrong and others (1987; 1989).
Scarlet macaw	Nebraska	3 of 4	Armstrong and others (1987; 1989).
	Iowa	2	M.A. Nieves and others, unpub. data (1989).
Red-and-green macaw	California	1	M.M. Garner, written commun. (2010).
Hybrid blue-and-yellow macaw X scarlet macaw	Nebraska	2 of 2	Armstrong and others (1987; 1989).
Military macaw	California	1	M.M. Garner, written commun. (2010).
African grey parrot	Ontario	1	D.A. Smith, written commun. (2015).
Burrowing parrot	Manitoba	4 of 5	Thompson and others (2008).
Blue-fronted Amazon	California	1	B.C. Barr, written commun. (1998).
Yellow-headed Amazon	Indiana	2	A.M. Lennox and others, unpub. data (1996); Lennox and others (2015).
	Ontario	3 and ² 1	Russell (2006); D.A. Smith, written commun. (2015).
Yellow-naped Amazon	Ontario	1	Russell (2006); D.A. Smith, written commun. (2015).
Cuban Amazon	Ontario	1	Russell (2006); D.A. Smith, written commun. (2015).
Red-crowned Amazon	California	1	Done and Tamura (2014).
Blue-crowned parakeet	Indiana	5	A.M. Lennox and others, unpub. data (1996); Lennox and others (2015).
Orange-fronted parakeet	Indiana	1	A.M. Lennox and others, unpub. data (1996); Lennox and others (2015).
Sun parakeet	Indiana	2	A.M. Lennox and others, unpub. data (1996); Lennox and others (2015).
Rosy-faced lovebird	Ontario	² 12 of 12	Russell and others (2005); Russell (2006).
	Ontario	5 of 10	D.A. Smith, written commun. (2015).
Lovebird	California	² 1	B.C. Barr, written commun. (1998).
Thick-billed parrot	California	² 1	Stringfield and Sedgwick (1997).
	California	1	C.L. Eng, unpub. data (2012).
Rainbow lorikeet	Ontario	15	Russell and others (2005); Russell (2006); D.A. Smith, written commun. (2015).
Swainson's lorikeet	Iowa	² 2	M.M. Garner, written commun. (2010).
	Ontario	4	Russell and others (2005); Russell (2006).
Marigold (Edward's) lorikeet	Ontario	² 1	Russell (2006).
Yellow-backed lorikeet	Ontario	² 1	I.K. Barker, unpub. data (2005).
Ornate lorikeet	Ontario	² 1	D.A. Smith, written commun. (2015).
Lorikeet, unidentified species	Missouri	² 36	A. Alexander and others, unpub. data (2013).
Cockatiel	Iowa	3 of 3	Myers and others (1983); Greve (1985).
	California	² 2	B.C. Barr, written commun. (1998).
	California	34 of 35	Diab and others (2012).
	Ontario	² 1	D.A. Smith, written commun. (2015).
Galah	California	3	Stringfield and Sedgwick (1997).
Red-tailed black cockatoo	California	² 1	Stringfield and Sedgwick (1997).
Salmon-crested cockatoo	Kansas	1	Wolf and others (2007).
White (umbrella) cockatoo	Ontario	² 1	D.A. Smith, written commun. (2015).

¹ Cases have been confirmed by the author or cooperating board-certified pathologists, and information and data are on file with the author.² Probable case based on characteristic lesions, clinical signs, and (or) history of exposure; larvae were not found or animals survived.

Table 19. Flightless birds with naturally occurring *Baylisascaris* neural larva migrans.¹

[>, greater than]

Host	Location	Probable parasite species	Number of animals affected	Reference
Emu	Indiana	<i>B. columnaris</i>	2	Winterfield and Thacker (1978); Kazacos, Winterfield and others (1982).
	Indiana	<i>B. procyonis</i>	² 2	Kazacos and others (1991).
	Indiana	<i>B. procyonis</i>	² 2	K.R. Kazacos, unpub. data (1996).
	Ontario	<i>B. procyonis</i>	9 chicks ² 2 adults	Smith and others (1993); Kwiecien and others (1993).
	Ontario	<i>B. procyonis</i>	² 1	I.K. Barker, unpub. data (1995).
	Missouri	<i>B. procyonis</i>	2 of 2	K.R. Kazacos, unpub. data (1994).
	Kansas	<i>B. procyonis</i>	2 of 4	Suedmeyer and others (1996).
	Oklahoma	<i>B. procyonis</i>	² 3	Campbell and others (1997).
	California	<i>B. procyonis</i>	5 of 9	Loretti and others (2008).
	Michigan	<i>B. procyonis</i>	1	D.W. Agnew and K.R. Kazacos, unpub. data (1996).
	Kansas, Missouri, Nebraska, Indiana, New York, ² California	<i>B. procyonis</i>	>18	K.R. Kazacos, unpub. data (1985–96).
	California	<i>B. procyonis</i>	² 1	F.H. Dunker and K.R. Kazacos, unpub. data (1997).
	California	<i>B. procyonis</i>	1	B.C. Barr, written commun. (1998).
	California	<i>B. procyonis</i>	6	L.W. Woods, written commun. (2015).
	Indiana	<i>B. procyonis</i>	² 1	M.C. Spriggs, unpub. data (2009).
Ostrich	Indiana	<i>B. procyonis</i>	1	Kazacos and others (1991).
	Ontario	<i>B. procyonis</i>	2 and ² 2	D.A. Smith, written commun. (2015).
Greater rhea	Indiana	<i>B. procyonis</i>	² 2	K.R. Kazacos, unpub. data (1996).
	Pennsylvania	<i>B. procyonis</i>	1	M.M. Garner, written commun. (2010).
	Ontario	<i>B. procyonis</i>	2	D.A. Smith, written commun. (2015).

¹ Cases have been confirmed by the author or cooperating board-certified pathologists, and information and data are on file with the author.² Probable case based on characteristic lesions, clinical signs, and (or) history of exposure; larvae were not found or animals survived.

Table 20. Miscellaneous birds with naturally occurring *Baylisascaris* neural larva migrants.¹[Probable parasite species *B. procyonis*; >, greater than]

Host	Location	Number of animals affected	Reference
Rock pigeon	Oregon	10 of 60	Helper and Dickinson (1976).
	Illinois	1	Evans and Tangredi (1985).
	British Columbia	2	Coates and others (1995).
	Nebraska	>15 of 200	E.N. Pendleton and V.W. Rinne, unpub. data (1992).
	Ontario	6	D.A. Smith, written commun. (2015).
Mourning dove	New York	2	Evans and Tangredi (1985).
	Illinois	>25	C.U. Meteyer and others, unpub. data (1992).
	Missouri	1	R.H. Evans, written commun. (1983).
	California	30 of 81	Evans (2002).
Diamond dove	California	² 1	B.C. Barr, written commun. (1998).
Northern flicker	Washington	3	J.R. Huckabee, unpub. data (2010).
Greater roadrunner	California	3 of 21	Evans (2002).
Northern red-billed hornbill	Ontario	² 1	D.A. Smith, written commun. (2015).
Speckled mousebird	Ontario	5	D.A. Smith, unpub. data (2006); I.K. Barker, unpub. data (2006).
Blue-naped mousebird	Ontario	² 1	I.K. Barker, unpub. data (2006).
Barn owl	California	1	Evans (2002).

¹ Cases have been confirmed by the author or cooperating board-certified pathologists, and information and data are on file with the author.² Probable case based on characteristic lesions, clinical signs, and (or) history of exposure; larvae were not found or animals survived.

Table 21. Animals experimentally susceptible to *Baylisascaris neural larva migrans*.¹

[NR, not reported]

Animal	Location	Parasite	Number of animals affected per total number of animals	Reference
Rodents				
House mouse	Illinois	<i>B. procyonis</i>	3 of 3	Tiner (1952a).
Laboratory mouse	Illinois	<i>B. procyonis</i>	12 of 12; 15 of 21; 8 of 9	Tiner (1949; 1952a; 1953a).
	Illinois	<i>B. columnaris</i>	3 of 9; 7 of 11	Tiner (1952a; 1953a).
	Australia	<i>B. columnaris</i>	4 of 9; 12 of 32; ² 2 of 9; ¹ 1 of 5	Sprent (1953a; 1955).
	Bulgaria	<i>B. transfuga</i>	² 16 of 20	Matoff and Komandarev (1965).
	Minnesota	<i>B. columnaris</i>	54 of 70	Clark and others (1969).
	Indiana	<i>B. columnaris</i>	9 of 31	K.R. Kazacos, unpub. data (1984).
	Indiana	<i>B. columnaris</i>	7 of 22	K.R. Kazacos, unpub. data (1985).
	Indiana	<i>B. procyonis</i>	12 of 12	K.R. Kazacos, unpub. data (1980).
	Indiana	<i>B. procyonis</i>	16 of 16	K.R. Kazacos, unpub. data (1985).
	Indiana	<i>B. columnaris</i>	0 of 12	Boyce and others (1988b).
	Kansas	<i>B. procyonis</i>	6 of 6	Lindquist (1978).
	Kansas	<i>B. procyonis</i>	NR	Al-Lebban and Lindquist (1979).
	Indiana	<i>B. procyonis</i>	25 of 25	Kazacos (1981).
	Ohio	<i>B. procyonis</i>	66 of 66	Dubey (1982).
	Indiana	<i>B. procyonis</i>	10 of 10	Wirtz (1982).
	Indiana	<i>B. procyonis</i>	215 of 215	K.R. Kazacos, unpub. data (1984).
	Indiana	<i>B. melis</i>	12 of 12	K.R. Kazacos, unpub. data (1986).
	Indiana	<i>B. procyonis</i>	12 of 12	Boyce and others (1988b).
	Indiana	<i>B. procyonis</i>	5 of 5	K.R. Kazacos, unpub. data (1989).
	Japan	<i>B. procyonis</i>	70 of 75	Miyashita (1993).
	Italy	<i>B. transfuga</i>	5 of 80	Papini and Casarosa (1994).
	Indiana	<i>B. procyonis</i>	24 of 25	Garrison (1996).
	Indiana	<i>B. procyonis</i>	28 of 30	Sheppard and Kazacos (1997).
	Japan	<i>B. procyonis</i>	36 of 43	Sato and others (2004).
	Japan	<i>B. transfuga</i>	4 of 15	Sato and others (2004).
Laboratory rat	New Jersey	<i>B. procyonis</i>	² 2 of 3	Tiner (1954).
	Indiana	<i>B. procyonis</i>	4 of 36	K.R. Kazacos, unpub. data (1982).
	Indiana	<i>B. procyonis</i>	12 of 19	Wirtz (1982).
	Indiana	<i>B. columnaris</i>	0 of 48	K.R. Kazacos, unpub. data (1984).
Mongolian gerbil	Japan	<i>B. procyonis</i>	13 of 15	Akao and others (2003).
	Japan	<i>B. procyonis</i>	39 of 41	Sato and others (2004).
	Japan	<i>B. transfuga</i>	13 of 13	Sato and others (2004).
White-footed mouse	Illinois	<i>B. procyonis</i>	NR; 7 of 10	Tiner (1949; 1953a).
	Illinois	<i>B. columnaris</i>	0 of 6; 1 of 4	Tiner (1953a).
	Indiana	<i>B. procyonis</i>	17 of 30	Sheppard and Kazacos (1997).
Western harvest mouse	Indiana	<i>B. procyonis</i>	3 of 3	Sheppard (1996).

Table 21. Animals experimentally susceptible to *Baylisascaris* neural larva migrans.¹—Continued

[NR, not reported]

Animal	Location	Parasite	Number of animals affected per total number of animals	Reference
Rodents—Continued				
Meadow vole	Indiana	<i>B. procyonis</i>	29 of 30	Sheppard (1996).
	Ontario	<i>B. columnaris</i>	² 8	Berry (1985).
Prairie vole	Indiana	<i>B. procyonis</i>	3 of 4	Sheppard (1996).
Golden hamster	Illinois	<i>B. procyonis</i>	NR	Tiner (1949).
	Indiana	<i>B. columnaris</i>	5 of 8	K.R. Kazacos, unpub. data (1984).
	Indiana	<i>B. columnaris</i>	0 of 14	K.R. Kazacos, unpub. data (1985).
	Indiana	<i>B. procyonis</i>	32 of 32	Kazacos (1981).
	Indiana	<i>B. procyonis</i>	23 of 23	Wirtz (1982).
	Indiana	<i>B. procyonis</i>	54 of 54	K.R. Kazacos, unpub. data (1984).
Allegheny woodrat	Indiana	<i>B. procyonis</i>	26 of 26	K.R. Kazacos, unpub. data (1997).
Hispid cotton rat	Illinois	<i>B. procyonis</i>	6 of 6; 7 of 8; 3 of 3	Tiner (1949, 1952a; 1953a)
	Illinois	<i>B. columnaris</i>	0 of 4	Tiner (1952a).
Meadow jumping mouse	Indiana	<i>B. procyonis</i>	1 of 1	Sheppard (1996).
Eastern chipmunk	Indiana	<i>B. procyonis</i>	1	K.R. Kazacos, unpub. data (1981).
Eastern gray squirrel	Illinois	<i>B. procyonis</i>	4 of 6	Tiner (1949; 1952a; 1953a).
	Indiana	<i>B. procyonis</i>	10 of 10	Wirtz (1982).
	Indiana	<i>B. procyonis</i>	20 of 20	K.R. Kazacos, E.A. Kazacos, and Vestre (1984)
	Indiana	<i>B. columnaris</i>	0 of 1	K.R. Kazacos, unpub. data (1984).
Woodchuck	Connecticut	<i>B. columnaris</i>	1 of 5; ² 4 of 5	Swerczek and Helmboldt (1970).
	Indiana	<i>B. procyonis</i>	5 of 5	K.R. Kazacos, unpub. data (1981–83).
Domestic guinea pig	Illinois	<i>B. procyonis</i>	NR	Tiner (1949; 1953b).
	Pennsylvania	<i>B. procyonis</i>	NR	Donnelly and others (1989).
Rabbits and hares				
Eastern cottontail	Illinois	<i>B. procyonis</i>	NR	Tiner (1954).
	Virginia	<i>B. procyonis</i>	1 of 1	Jacobson and others (1976).
Domestic rabbit	Illinois	<i>B. procyonis</i>	NR	Tiner (1954).
	Connecticut	<i>B. columnaris</i>	3 of 4	Church and others (1975).
	Indiana	<i>B. procyonis</i>	18 of 18	K.R. Kazacos, unpub. data (1980).
	Indiana	<i>B. procyonis</i>	1 of 1	Boyce and others (1989).
Shrews				
Northern short-tailed shrew	Indiana	<i>B. procyonis</i>	0 of 9	Sheppard (1996).
Carnivores				
Domestic dog	Illinois	<i>B. procyonis</i>	3 of 5	Snyder (1983).
	Indiana	<i>B. procyonis</i>	0 of 8	K.R. Kazacos, unpub. data (1981).
	Japan	<i>B. procyonis</i>	0 of 3	Miyashita (1993).
Domestic cat	Indiana	<i>B. procyonis</i>	0 of 13	K.R. Kazacos, unpub. data (1981).
	Japan	<i>B. procyonis</i>	0 of 1	Miyashita (1993).

Table 21. Animals experimentally susceptible to *Baylisascaris neural larva migrans*.¹—Continued

[NR, not reported]

Animal	Location	Parasite	Number of animals affected per total number of animals	Reference
Carnivores—Continued				
Domestic ferret	Indiana	<i>B. procyonis</i>	4 of 4	Kazacos (1981); E.A. Kazacos and K.R. Kazacos (1988).
Least weasel	Indiana	<i>B. procyonis</i>	1	K.R. Kazacos, unpub. data (1982).
Primates				
Squirrel monkey	Indiana	<i>B. procyonis</i>	4 of 4	Kazacos, Wirtz and others (1981)
	Japan	<i>B. potosis</i>	0 of 2	Tokiwa and others (2015).
Crab-eating macaque	Indiana	<i>B. procyonis</i>	4 of 4	Kazacos, Vestre and Kazacos (1984).
Olive baboon	Georgia	<i>B. procyonis</i>	1	M.L. Eberhard and others, unpub. data (2002).
Ungulates				
Domestic pig	Indiana	<i>B. procyonis</i>	0 of 6	K.R. Kazacos and E.A. Kazacos (1984).
Birds				
Domestic chicken	Indiana	<i>B. procyonis</i>	17 of 50	Kazacos and Wirtz (1983).
	Italy	<i>B. transfuga</i>	² 32 of 35	Papini and others (1993).
Cockatiel	Ontario	<i>B. procyonis</i>	24 of 27	Russell (2006).
Domestic duck	Indiana	<i>B. procyonis</i>	8 of 21	Wirtz (1982).

¹ Information and data are on file with the author.² Positive for *Baylisascaris neural larva migrans*, but without clinical central nervous system disease.

Infecting Dose and Onset of Disease

B. procyonis is not a parasite that must migrate within or through the nervous system of host animals (that is, it is not **neurotropic**), and it is estimated that only 5–7 percent of ingested larvae enter the brains of paratenic hosts. Similar to humans, animals with low-level infection will remain **asymptomatic** if no larvae enter the brain (Kazacos, 2001); however, a single *B. procyonis* larva in the brain of a small mammal or bird is usually fatal (Tiner, 1953a,b; Sheppard and Kazacos, 1997; K.R. Kazacos, unpub. data, 1980–85). In natural cases of clinical NLM, one to five or more larvae are often recovered from the brain during postmortem examination of an animal, and in some cases hundreds to several thousand larvae were present in the brain, due to heavy infection with eggs (Tiner, 1953a; Fox and others, 1985; Armstrong and others, 1989; Van Andel and others, 1995; Lennox and others, 2015). Those larvae migrating in the brain produce traumatic damage and inflammation, resulting in progressive neurologic disease, the onset and severity of which are related to the number of larvae. Animals that are infected with high numbers of larvae may become dull and lethargic and stop eating. Labored breathing and increased respiratory rates develop 2–5 days following infection (postinfection), due to **hemorrhage** and inflammation in the lungs caused by larval migration through the lungs (Church and others, 1975; Kazacos, Wirtz, and

others, 1981; Wyand-Ouellette and others, 1983; Donnelly and others, 1989; Kazacos, 1997). Although larvae enter the somatic tissues, eyes, and brain of laboratory rodents as early as 3 days postinfection (Tiner, 1953b; Kazacos and others, 1985; Kazacos, 1986), clinical CNS disease is not usually apparent before 9–10 days postinfection, due to the lag time in development of CNS damage and inflammation (Kazacos, 1997; Sheppard and Kazacos, 1997). Infection among animal species also varies, based on apparent differences in larval migration patterns and host responses; for example, the onset of clinical signs was 20–21 days postinfection, on average, in white-footed mice compared with 9–14 days postinfection in white laboratory mice, and fewer larvae were recovered from the anterior carcass, head, and brain and more from the abdominal and thoracic viscera of white-footed mice (Sheppard, 1995; Sheppard and Kazacos, 1997). Nonetheless, single larvae entering the brains of white-footed mice produced fatal NLM. In larger animals, signs may not become apparent until at least 2–4 weeks postinfection, which is related to the animals' larger brain sizes and the greater infective dose needed to cause clinical disease. If the larvae leave the brain proper and (or) become encapsulated, clinical signs may abate or stabilize and the animal can survive and function, albeit with variable CNS deficits depending on the location and severity of migration damage.

Clinical Signs

Clinical signs in rodents and other small mammals are directly related to systemic migration and CNS damage (table 22; fig. 9; fig. 10; fig. 11). A 12-week-old beagle puppy was lethargic, had progressive rear-limb weakness, and was unable to swallow, circled, fell onto its side, and was apparently blind. Its condition worsened rapidly; it developed a severe head tilt, lay on its side, became **stuporous**, and paddled its legs aimlessly (Rudmann and others, 1996). Similar signs were seen in experimentally infected squirrel monkeys (Kazacos, 2001; Kazacos, Wirtz, and others, 1981), and matched those seen in naturally infected nonhuman primates and children with *Baylisascaris* (Huff and others, 1984; Fox and others, 1985; Huntress and Spraker, 1985; Kazacos, 1996b, 2000, 2001; Campbell and others, 1997; Ball and others, 1998). Mildly affected nonhuman primates showed only subtle forelimb tremors or stumbling (C.L. Eng and K.R. Kazacos, unpub. data, 1997) or had slight head tilts and incoordination (**ataxia**) (Pessier and others, 1997), indicating low-level and (or) more covert infection, a possibility that should be considered more often in the diagnosis of humans with this infection.

Table 22. Clinical signs of *Baylisascaris* neural larva migrans in small mammals.

[Compiled from Church and others (1975); Kazacos (2001); Kazacos and Boyce (1989); Sheppard and Kazacos (1997); Wirtz (1982); and various case reports]

Initial clinical signs
Decreased activity.
Depression or nervousness.
Rough hair coat.
Tremors in the front paws.
Slight head and (or) body tilts.
Circling or jumping when disturbed.
Worsening clinical signs; various combinations of:
Severe head and (or) body tilts.
Slow arching of the head and neck with “stargazing.”
Extension and rigidity of the forelimbs.
Motor weakness.
Incoordination (ataxia).
Continuous circling.
Leaning and (or) falling over.
Arching of the body.
Lying on the side (lateral recumbency).
Paddling movements while lying down.
Rolling.
Blindness.
Rapid eye movements.
Coma.
Death.



Woodchuck lying on its side and paddling its forelimbs. (Photo by Kevin Kazacos and Sam Royer)



Gray squirrel with severe head tilt and extension of its forelimbs. (Photo by Kevin Kazacos and Sam Royer)



Chipmunk with head tilt. (Photo by Kevin Kazacos and Sam Royer)

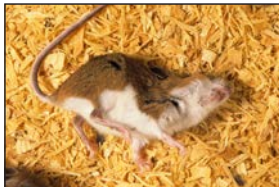

White-footed mouse recumbent on its side with head tilt and rigidity of its forelimbs. (Photo by Claudia Sheppard)

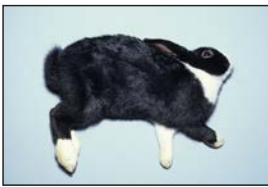

Domestic rabbit with arching of the head and neck. (Photo by Kevin Kazacos and Sam Royer)



Domestic rabbit with arching of the head and neck and extension of its forelimb. (Photo by Kevin Kazacos and Sam Royer)



Ferret with arching of the body and head and extension of its forelimbs. (Photo by Kevin Kazacos and Sam Royer)



Squirrel monkey lying prostrate and semicomatose. (Photo by Kevin Kazacos and Sam Royer)

Figure 9. Mammals affected with *Baylisascaris procyonis* neural larva migrans.



Figure 10. The sequence of clinical neural larva migrans in a wild gray squirrel. *A, B, C*, The slow arching of the head and neck with “stargazing” progressing to leaning of the body. *D*, The squirrel with a wide stance, trying to steady itself while eating a sunflower seed. *E, F*, The squirrel has fallen over, lying on its side while continuing to eat the seed. (Photos by Kevin Kazacos)



Figure 11. Abnormal circling behavior of a mouse or vole (dead in photo) in the snow along the Bighorn River near Worland, Wyoming, likely caused by *Baylisascaris* neural larva migrans. (Photo by David G. Frahm)

Clinical signs in birds are similar to those seen in mammals (table 23; fig. 12). Clinically affected ostriches and emus show varying degrees of incoordination, with loss of equilibrium and balance, muscle weakness, wobbling, and progressive ataxia. An infected ostrich typically staggers, walks in circles, assumes a wide, splay-legged stance with its head extended downward for balance, and walks rapidly backward, stumbling and falling; eventually it is unable to stand or walk and becomes increasingly **emaciated** (Kazacos, Fitzgerald, and Reed, 1991; Kwiecien and others, 1993; Suedmeyer and others, 1996). It is quite impressive that this degree of clinical disease in a large bird such as an ostrich can be caused by one or two *Baylisascaris* larvae in the brain; however, despite its large body size, an ostrich’s brain is relatively small and suffers considerable damage.

Table 23. Clinical signs of *Baylisascaris* neural larva migrans in birds.

[Compiled from Coates and others (1995); Kazacos (2001); Kazacos and Wirtz (1983); Kazacos and others (1991); Kwiecien and others (1993); A. M. Lennox and others, unpub. data (1996); Richardson and others (1980); Reed and others (1981); Russell (2006); Russell and others (2005); Wirtz (1982)]

Various combinations of:
Ruffled feathers.
Disorientation.
Head tremors or bobbing.
Twisted neck.
Inability to stand.
Muscle weakness and (or) tremors.
Rigidity of the legs.
Blindness.
Vocalizations.
Poor grip reflexes.
Incoordination.
Loss of balance.
Walking in circles.
Falling.
Rolling.
Inability to fly or loss of flight control.
Paralysis of one or both wings or legs.
Lying on the side with eyes closed.
Death.



Cardinal with twisted neck.
(Photo by Kevin Kazacos and Sam Royer)



Bobwhite with twisted neck, ruffled feathers, and rigidity of the feet. (Photo by Kevin Kazacos and Andy Dziubinskyj)

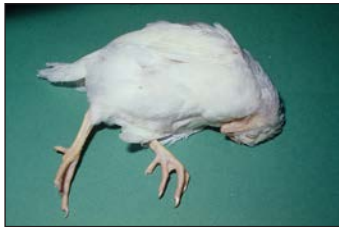

Domestic chicken with twisted neck and rigidity of the legs. (Photo by Kevin Kazacos and Sam Royer)



Domestic duck with twisted neck and inability to stand. (Photo by Kevin Kazacos and Sam Royer)



Blue and gold macaw unable to stand or hold its head up. (Photo by Kevin Kazacos and Sam Royer)

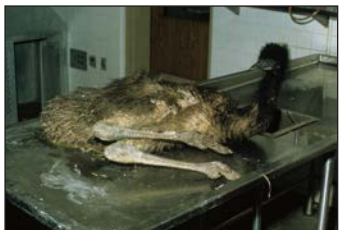

Emu (with *B. columnaris*) unable to stand or use its legs. (Photo by Sam Royer)

Figure 12. Birds affected with *Baylisascaris procyonis* neural larva migrans.

Granuloma Formation

Following migration in mammals, larvae become encapsulated in various tissues in well-circumscribed granulomas (fig. 13). Larval granulomas are white, easily visible (1–3 millimeters in diameter) and are found in many organs and tissues, including the skeletal muscles, liver, lungs, heart, diaphragm, pancreas, spleen, kidneys, abdominal lymph nodes, intestinal wall and connective tissue, brain, and eyes (Sprent, 1952a; Kazacos, Wirtz, and others, 1981; Kazacos, 1986, 1997, 2001; Sato and others, 2004). The development and (or) distribution of *B. procyonis* larval granulomas varies somewhat with animal species, but they are generally found in these locations in all types of infected mammals during necropsy examinations for this infection (Sheppard and Kazacos, 1997; Kazacos, 2001; Sato and others, 2004) (table 24).

On the other hand, gross lesions typically are not found during necropsies of birds, and tissue alterations are usually confined to the brain, especially within the cerebellum (Kazacos and Boyce, 1989; Kazacos, 2001). No larval granulomas were found grossly in experimentally infected chickens and ducks, and only a single granuloma was seen in an outer muscle of the eye during microscopic examination of tissue (Wirtz, 1982). Solitary larval granulomas were also found in the lungs of a naturally infected brushturkey and bobwhite (Kazacos, Kazacos, and others, 1982; Williams and others,

1997). The comparative lack of gross lesions and scarcity of larval granulomas in birds with *Baylisascaris* NLM has been reported in numerous natural cases and outbreaks (Richardson and others, 1980; Reed and others, 1981; Myers and others, 1983; Evans and Tangredi, 1985; Armstrong and others, 1989; Kazacos and others, 1991; Kwiecien and others, 1993; Russell and others, 2005; Russell, 2006; Lennox and others, 2015). In most clinical cases of NLM in birds, including large flightless birds, few or no larvae are found in somatic or visceral tissues, even though one to three larvae are found in the brain. Thus, most cases in birds appear to involve low-level infections and a higher probability of larval migration to the brain. However, much higher infection levels have occasionally been documented in the somatic tissues and viscera of birds. In an outbreak involving a mixed collection of parrots and **conures**, 17–150 (mean, 87) *B. procyonis* larvae were recovered from the brains and 47–285 (mean, 173) larvae from the viscera and carcasses of 6 birds dying from rapid onset, severe CNS disease (Lennox and others, 2015); no gross lesions or larval granulomas were seen during necropsy. This difference in the reaction of birds, compared to mammals, may be related to differences in immune system recognition of larvae or their products and (or) mobilization of different types of inflammatory cells, including those involved in granuloma formation; it is well known that inflammation involving multiple types of cells in the brains of birds can be quite intense.

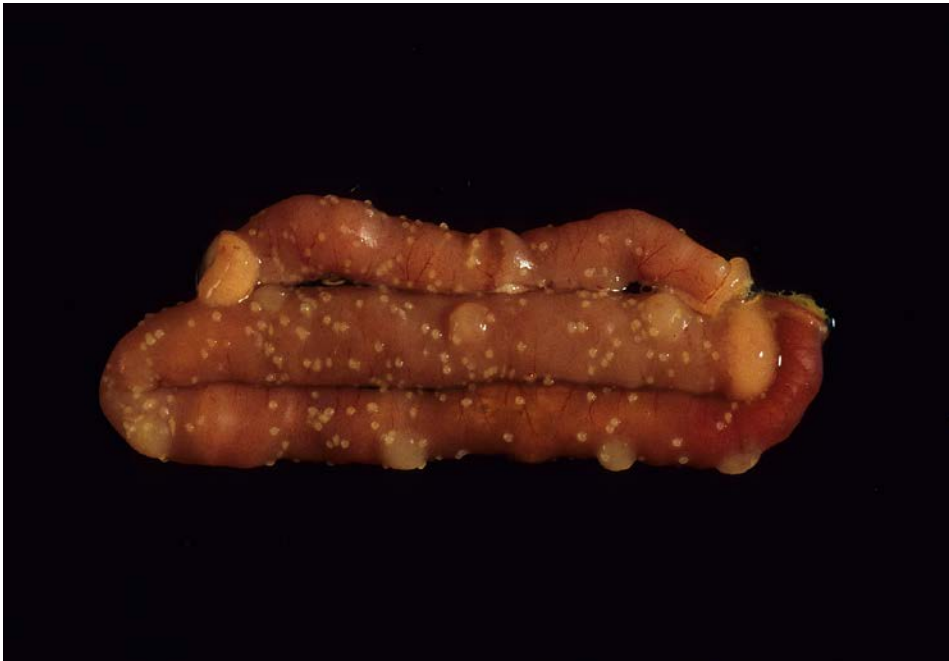

Figure 13. Larval granulomas on the intestinal tract of a hamster with *B. columnaris* neural larva migrans. (Photo by Kevin Kazacos and Sam Royer)

Table 24. Examples of locations of *Baylisascaris* larval granulomas in mammals.

Animal	Body sites	References
Mice and other small rodents	Heart surfaces and muscle, lungs, diaphragm, and skeletal muscles especially front end of the carcass, along the intestinal tract, other locations	Tiner (1953a,b); Kazacos (2001); Sheppard and Kazacos (1997); Wirtz (1982).
Gray squirrel	Wall of the veins that return blood to the heart, the heart, lungs, diaphragm, intercostal muscles and other skeletal muscles, along the intestinal tract, other locations	Tiner (1953a); Kazacos (2001) and unpub. data (1984); Wirtz (1982).
Rabbit	Heart, lungs, diaphragm, liver, mesentery (the membrane that envelops the intestines), along the intestinal tract, skeletal muscles, other locations	Church and others (1975); Kazacos (2001); Kazacos and others (1983); Nettles and others (1975); K.R. Kazacos, unpub. data (1985).
Monkey, lemur, marmoset	Heart and great vessels, lungs, diaphragm, liver, stomach wall, mesentery, along intestinal tract, intercostal muscles, other skeletal muscles, other locations	Kazacos (2001); Kazacos, Wirtz and others (1981); K.R. Kazacos, unpub. data (1998); K.R. Kazacos and P.L. Wolff, unpub. data (1986).
Woodchuck, kangaroo	Heart, lungs, liver, skeletal muscles; along the intestinal tract, especially the pouch at the beginning of the large intestine (cecum) and the colon	Richter and Kradel (1964); Jacobson and others (1976); Fleming and Caslick (1978); Agnew and others (1994); Swerczek and Helmboldt (1970).

Obtaining a Diagnosis

Diagnosis of *Baylisascaris* larva migrans in animals or humans is based on a combination of clinical, laboratory, and pathologic findings. Of these, only identification of larvae in or from the tissues is a confirmed diagnosis, although positive serology would indicate infection (Kazacos, 2001).

Unlike the situation in animals, relatively few clinical cases of *Baylisascaris* NLM in humans have been documented in North America and elsewhere, making physicians less likely to consider this dangerous **pathogen** in the diagnoses of their patients. Most documented human cases involved heavy infections and severe clinical signs, and it is likely that cases of lower level infection with more subtle or nonspecific signs are routinely missed. The disease consequences of *B. procyonis* infection are so important that it simply must be considered in cases of neurologic disease in children as well as cases of eye disease in all age groups, especially those involving eosinophilic meningoencephalitis and DUSN, respectively.

Diagnosis of adult *Baylisascaris* infection in raccoons, skunks, dogs, kinkajous, or other species is based on identification of their eggs in the feces by using **fecal flotation** methods, identification of worms passed by the animal, or necropsy and examination of the small intestinal contents for the worms (Kazacos, 2001, 2006; Page and others, 2005). Young animals and occasionally others may be infected but not pass eggs in their feces, based on the presence of developing worms that are still immature and not yet shedding eggs; this is a so-called prepatent infection (Kazacos and Boyce, 1989). These animals still pose a threat to others, because as the worms mature, they will proceed to egg shedding in a few days to weeks, leading to contamination of the environment. Raccoons and probably other definitive hosts may also have intermittent and uneven egg shedding, related to the intensity of infection and (or) the age of worms present (Reed and others, 2012).

Diagnosis of *Baylisascaris* Neural Larva Migrans

Diagnosis of *Baylisascaris* neural larva migrans (NLM) in animals or humans is based on a combination of clinical signs, a history of exposure to the parasite, and results of serology, imaging, and other diagnostic tests, as well as postmortem gross and histopathologic lesions. However, only identification of larvae in or from the tissues provides a confirmed diagnosis (Huff and others, 1984; Kazacos, Vestre, Kazacos, and Raymond, 1984; Kazacos, Vestre, and Kazacos, 1984; Kazacos, Raymond, and others, 1985; Fox and others, 1985; Kazacos, 1991, 1997, 2000, 2001; Goldberg and others, 1993; Murray and Kazacos, 2004; Gavin and others, 2005).

Cerebrospinal Fluid Analysis

Diagnosis of *Baylisascaris* NLM in ill humans or animals depends on an assessment of clinical signs, compatible exposure history, serology, and evidence of white blood cells called **eosinophils** in the **cerebrospinal fluid (CSF)**, so-called eosinophilic pleocytosis, which often will accompany increased numbers of eosinophils in the blood (Kazacos, 2000, 2001; Murray and Kazacos, 2004; Gavin and others, 2005; Windsor and others, 2009; Kazacos and others, 2013). Eosinophil numbers appear to be higher in the CSF during acute disease, and their levels are related to the amount of damage and eosinophilic inflammation caused by the migrating larvae. In humans with severe NLM, so many eosinophils are in the central nervous system (CNS) that toxic eosinophil-derived proteins are released into brain tissue (Hamann and others, 1989). These proteins have been isolated directly from the CSF of affected children (Moertel and others, 2001), and they appear to be important contributors to the neurologic **pathology** and clinical signs associated with the infection. Similar proteins are likely released into the CNS of animals with NLM (Kazacos, 2001) and into the eye in cases of ocular larva migrans (OLM–DUSN) (Kazacos, 1996a).

Imaging Methods

Medical imaging techniques, including **computed tomography (CT)** and **magnetic resonance imaging (MRI)**, are useful for assessing the amount of brain damage and postinfection atrophy associated with *Baylisascaris* and for locating lesions in particular areas of the brain or spinal cord in humans (Huff and others, 1984; Fox and others, 1985; Cunningham and others, 1994; Rowley and

others, 2000; Kelly and others, 2009, 2012; Peters and others, 2012) and animals (Ball and others, 1998; Hanley and others, 2006). *Baylisascaris* NLM in children is usually associated with localized or widespread brain lesions deep in the white matter that are shown by MRI (A). MRI showed a large lesion in the frontal cortex of a gibbon (Ball and others, 1998) and involvement of deep central white matter in an orangutan with NLM (Hanley and others, 2006).

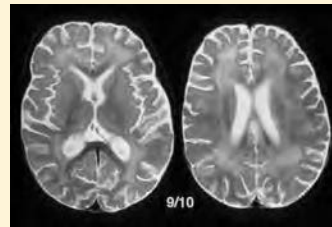

A. Magnetic resonance images of the brain of a child affected by *Baylisascaris* NLM, showing widespread deep white matter abnormalities. (Image by Howard A. Rowley)

Serology

Serologic methods including **indirect immunofluorescence**, **Western blotting**, and **enzyme-linked immunosorbent assay (ELISA)**, using culture-derived or **recombinant DNA**-generated larval **excretory-secretory (ES) antigens**, are very useful for diagnosing *Baylisascaris* NLM in humans (Boyce and others, 1988a,b; 1989; Conraths and others, 1996; Moertel and others, 2001; Kazacos, 2001; Dangoudoubiyam and Kazacos, 2009; Dangoudoubiyam and others, 2010, 2011; Rascoe and others, 2013). The ES antigen ELISA has been used as a screening test, and even though it is known to cross-react with *Toxocara* spp. and some other parasites, the geographical distribution and epidemiology of most other causes of **eosinophilic meningitis** (except for *Toxocara* spp.) do not overlap with *Baylisascaris* NLM (Rowley and others, 2000). Further identification and (or) confirmation is done using the recombinant ES antigen ELISA and (or) Western blotting, which can separate *Baylisascaris* from *Toxocara* infection based on greater **specificity** and the recognition of specific ES proteins, respectively (Dangoudoubiyam and Kazacos, 2009; Dangoudoubiyam and others, 2010, 2011). The screening ELISA showed that 8 percent of 389 nonclinical 1-to-4-year-old Chicago children were seropositive for *Baylisascaris* infection (Brinkman and others, 2003), as were 29 percent of 259 nonhuman primates at 6 major zoos (Zimmerman and others, 2010).

The current “gold standard” for serologic diagnosis in humans involves Western blotting using the recombinant ES antigen (Dangoudoubiyam and others, 2010; Rascoe and others, 2013), which is highly sensitive and specific. Testing is available at the Centers for Disease Control and

Diagnosis of *Baylisascaris* Neural Larva Migrants

Prevention in Atlanta, Georgia, and the National Reference Centre for Parasitology in Montreal, Canada. By use of this assay, 7 of 43 nonclinical raccoon trappers from Georgia were seropositive for *B. procyonis* infection (C.A. Hall and others, unpub. data, oral commun., 2014). Better data on human seroprevalence will be obtained when the recombinant ES antigen Western blot is used to test blood samples from a wide segment of the population. Such methods could also be developed and applied to diagnosing NLM in various animal species.

Necropsy and Tissue Collection

Noncarnivorous animals suffering from neurologic disease should be captured if possible and submitted alive to a veterinary diagnostic laboratory with a request to examine them for *Baylisascaris* in addition to other causes. Dead animals should be submitted promptly, unless a field necropsy is done.

For *Baylisascaris* NLM, because most larvae are encapsulated in granulomas in various parts of the body other than the brain, tissues should be searched for these and representative samples collected and preserved. *Baylisascaris* larvae can be dissected from these granulomas and identified microscopically, thereby aiding in the diagnosis of NLM (B, C).

Histopathology

Many diagnostic laboratories rely heavily on **histopathology** for disease diagnosis, but this has important limitations in the diagnosis of *Baylisascaris* larva migrants. Even in clinically affected animals, only a few (one to five) larvae may be present in the brain (Armstrong and others, 1989). In such cases, finding a larva in histopathologic

sections is a matter of chance, which will increase when either more larvae are present or more slides are examined (Kazacos, 1997, 2001). Often, however, histopathologic lesions compatible with *Baylisascaris* migration are seen, and a tentative or probable diagnosis is made in the absence of identified larvae.

Larval Isolation

Brain tissue can be processed in various ways to find larvae, including by squash techniques, Baermann funnel preparations, or digestion (Kazacos, 2001). Other tissues (heart, lung, etc.) can also be processed for larvae by digestion. These methods are particularly useful if multiple affected animals are available for examination. In the brain squash method, small pieces (approximately 1 gram) of tissue are placed between two glass plates and pressed out until they are very thin (Kazacos, 2001) (D, E). The preparation is then examined under a dissecting microscope and searched for the presence of whole living larvae in the tissue (F, G), which are then recovered (H). Although it is time consuming for a large brain, this method works extremely well for small brains and will find single larvae if present. Brain tissue can also be finely minced and placed on cheesecloth in a Baermann funnel in warm saline or water, and larvae can be collected after a few hours or overnight (Richardson and others, 1980; Reed and others, 1981; Fox and others, 1984; Kazacos, 2001). A drawback of this technique is that not all larvae may make it out of the tissue and down through the funnel, so in light infections they may be missed, but the method is particularly useful if multiple affected animals are examined. Finally, artificial digestion of blended or finely minced tissues by using a pepsin:hydrochloric acid mixture, followed by filtering and settling, is a very efficient method of larval recovery, especially for muscle tissue or viscera (Kazacos, 2001).

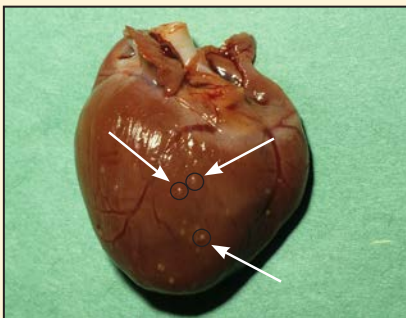

B. *Baylisascaris* larval granulomas (arrows) on the heart of a woodchuck with NLM. (Photo by Kevin Kazacos and Sam Royer)

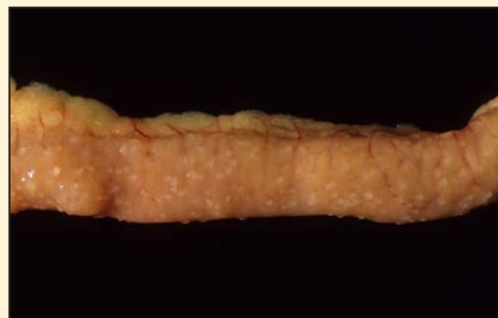

C. Larval granulomas on the intestinal tract of a marmoset with *B. columnaris* NLM. (Photo by Kevin Kazacos)

Diagnosis of *Baylisascaris* Neural Larva Migrans

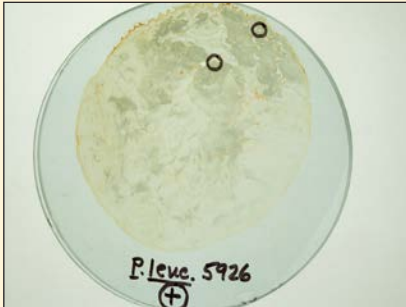

D. Brain squash of a white-footed mouse with two *Baylisascaris* larvae in the brain (circles). (Photo by Kevin Kazacos and Sam Royer)

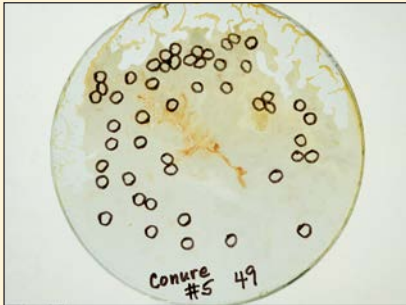

E. Brain squash of a conure with severe NLM, showing 49 larvae (circles) in about one-third of its brain. (Photo by Kevin Kazacos and Sam Royer)



F. Positive brain squash from a conure showing multiple larvae (arrows). (Photo by Kevin Kazacos and Sam Royer)

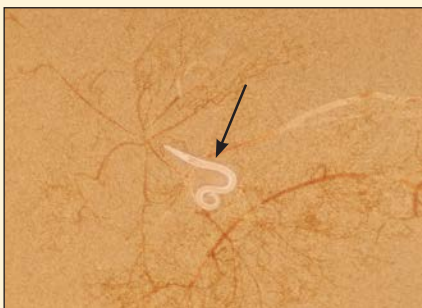

G. Higher magnification of conure brain squash showing *B. procyonis* larva (arrow). (Photo by Kevin Kazacos and Sam Royer)

Molecular Analysis

Recently, the complete sequence of DNA contained in the mitochondria, energy producing structures within cells, of *B. procyonis* was determined using **polymerase chain reaction (PCR)** methodologies (Xie and others, 2011). Diagnostic PCR tests were also developed for *Baylisascaris*, and they can identify the parasite's eggs in environmental samples or animal feces, as well as larvae recovered from paratenic host tissues or even in a single histopathologic section (Dangoudoubiyam and others, 2009; Gatcombe and others, 2010; Jimenez Martinez and others, 2015). Standard PCR methods can distinguish *B. procyonis* from other parasites, including *B. transfuga*, but the tests do not distinguish *B. procyonis* from *B. columnaris*, which indicates how closely related these two species are (Kazacos, 2001; Dangoudoubiyam and others, 2009; Gatcombe and others, 2010). These two species can, however, be separated by DNA sequencing (Nadler and others, 2010; Franssen and others, 2013), but these methods are not used routinely in assessing cases or outbreaks. Therefore, epidemiologic evidence of exposure to raccoons, skunks, or other animals and their feces remains very important for determining which *Baylisascaris* species is involved in a case or outbreak (Kazacos, 2001). Molecular methods are also being used in **phylogenetic** studies of the parasite (Nadler and Hudspeth, 2000; Nadler and others, 2010) and for genetic characterization and species identification of specimens recovered from raccoons (Blizzard, Davis and others, 2010; Blizzard, Yabsley and others, 2010) and other hosts (Tokiwa and others, 2014). As molecular methods become more widely available, they will increasingly be used to identify particular *Baylisascaris* species involved in clinical cases and outbreaks (Sato and others, 2004; Dangoudoubiyam and others, 2009).

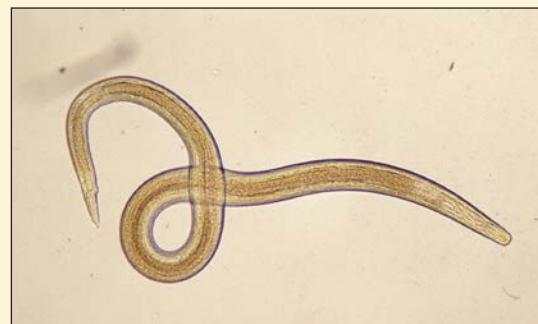

H. *B. procyonis* larva recovered from brain squash of conure with NLM. (Photo by Kevin Kazacos and Sam Royer)

Disease Ecology

The disease ecology of *Baylisascaris larva migrans* is straightforward, in that humans and animals become infected through accidentally ingesting infective eggs from the environment (Kazacos, 2001) (figs. 8 and 14). Thus, the ecology of the disease is directly related to the interaction of humans and animals with raccoons or other definitive hosts contaminating the environment, and in particular with their feces containing infective eggs. The longevity and resistance of infective eggs in the environment is the key feature in the transmission of baylisascariasis, because it ensures eventual contact and accidental ingestion of the eggs by animals or humans and the production of larva migrans.

In nature, the ability of *B. procyonis* to produce CNS disease in paratenic hosts has great survival value for the parasite, because altered behavior, debilitation, or death of paratenic hosts results in increased transmission of *B. procyonis* back to raccoons when they prey on infected smaller animals or scavenge infected carcasses (Tiner, 1953a,b; Kazacos and Boyce, 1989; Sheppard and Kazacos, 1997; Kazacos, 2001). Raccoons are opportunistic carnivores, and it is likely that

the increased pathogenicity of *B. procyonis* in paratenic hosts has been beneficial for the survival of *B. procyonis* over time, because of its importance in facilitating transmission and completion of the life cycle (Kazacos, 2001).

Because most *B. procyonis* eggs are found associated with raccoon latrines, contact and interaction of humans and animals with these sites is of considerable importance for transmission of the parasite (Page, 1998, 2013; Page and others, 1998, 1999, 2001a,b,c; Page, Anchor, and others, 2009; Kazacos, 2001; Smyser and others, 2010). In fact, raccoon latrines are central to the epidemiology and disease ecology of *B. procyonis* larva migrans, because they are the most dangerous areas for transmission of the parasite to humans and animals (Kazacos, 2001). Contact with other areas or articles contaminated with raccoon feces also poses a risk (fig. 14), as does contact with fecal material from dogs, skunks infected with *B. columnaris*, or other animals infected with *Baylisascaris* spp.. It is known that multiple raccoons will use a particular latrine and that individual raccoons will visit multiple latrines in their area (Hirsch and others, 2014). This ensures contamination of latrines with *B. procyonis* eggs and increases the risk of infection of paratenic hosts from latrine sites.

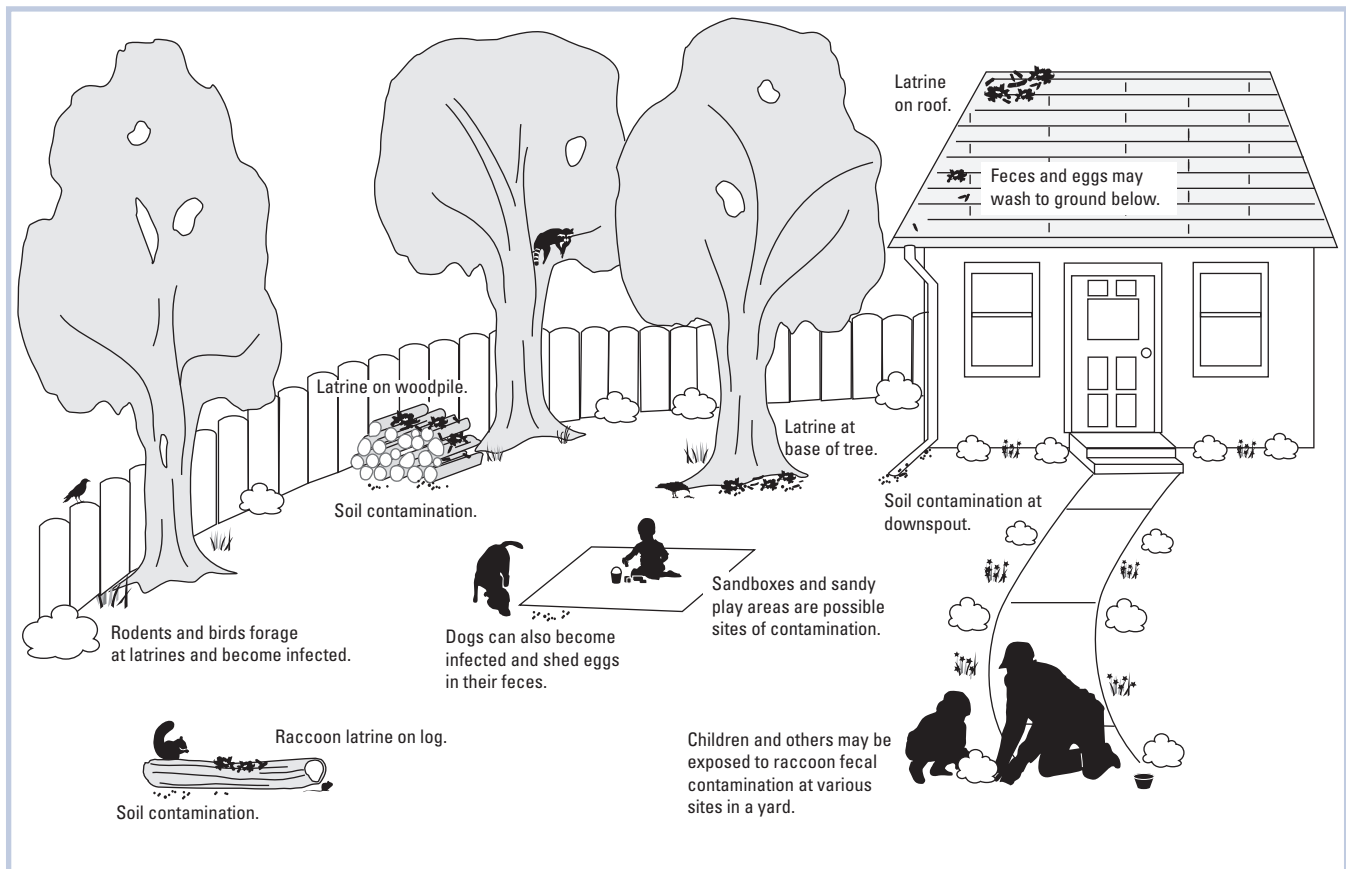

Figure 14. Areas near homes where humans and animals are at risk of contacting raccoon feces containing *B. procyonis* eggs.

Latrines and Eggs—This is the Dangerous Part

Both animals and humans become infected with *B. procyonis* larvae by accidentally ingesting infective eggs from areas or articles contaminated with raccoon feces. These areas are often raccoon latrines, the preferred sites of raccoon defecation where large amounts of their feces and large numbers of *B. procyonis* eggs accumulate (Cooney, 1989; Page, 1998, 2013; Page and others, 1999; Page, Anchor, and others, 2009; Kazacos, 2001). Raccoon latrines can be identified by the accumulation of characteristic feces, which are dark and tubular, have a pungent odor, and often contain abundant seed material (Page and others, 1998). They also contain abundant *B. procyonis* eggs, which present a real danger to animals and humans who may come into contact with them. Latrines in an area are used by multiple raccoons at different times, and individual raccoons will use multiple latrines (Hirsch and others, 2014). Sampling latrines in an area for *B. procyonis* eggs provides important information concerning the potential risk of human and animal exposure to infection with this parasite (Kazacos, 2001; Page and others, 2005; Page, Anchor, and others, 2009).

In woodlots where raccoons are common, it is not unusual to find raccoon latrines and scattered feces on large logs and rocks, on stumps, on debris piles, at the base of trees, in the raised crotches and on large limbs of trees, and other horizontal structures (Yeager and Rennels, 1943; Stains, 1956; Cooney, 1989; Kazacos and Boyce, 1989; Page, 1998; Page and others, 1998) (A). Latrines can be found in various locations throughout the forest, particularly along streambeds and the banks of creeks and rivers (B). In one study of raccoons in a suburban park intercut by ravines, most latrines were found in the upper reaches of the park just inside the forest edge, near homes. These locations were presumably related to greater food resources and den sites nearby, compared to the densely wooded and steeper sloped areas of the park (Cooney, 1989). Other latrines were found along the streambed running through the park and near shelters and picnic areas.

Food sources related to humans are very important for supporting urban and suburban raccoon populations (Prange and others, 2003, 2004), and if raccoons are encouraged through feeding to frequent peoples' yards and homes or have access to stored grain or animal feed, they often will establish latrines nearby (C) (Kazacos, 2001; Roussere and others, 2003; Page, Anchor, and others, 2009). Latrines may be found in barn lofts, outbuildings, attics, garages, on woodpiles, decks, roofs, and other locations in the domestic environment (D) (Kazacos, 2001;



A. Raccoon latrines on a fallen log over a stream, on a split tree, at the base of a tree in a city park. (Photos by Kevin Kazacos and John Jacobson)

Kazacos and others, 1983; Kazacos and Boyce, 1989; Roussere and others, 2003; Page, Anchor, and others, 2009). Raccoon latrines vary in size from small to quite large and extensive. Some of the largest latrines are in barn lofts, attics, and other choice locations of raccoon denning and defecation, where they may measure several yards across and 8–10 inches or more deep with feces (Cunningham and others, 1994; Kazacos, 2001). Interestingly, one study found a lower number of urban raccoons infected with *B. procyonis* as well as lower worm burdens in urban raccoons than rural raccoons, presumably due to urban raccoons' greater dependence on human-related food rather than predation of paratenic hosts (Page and others, 2008). However, latrines containing abundant eggs were still common in urban and suburban landscapes, including peoples' backyards (Roussere and others, 2003; Page, Anchor, and others, 2009).

Latrines can be surprisingly common in suburban communities where raccoons are common. In three communities in northern California, 244 raccoon latrines were found on 164 residential properties with a latrine density of 3.5–8.8 per acre; nearly half (44–53 percent) of the latrines examined contained *B. procyonis* eggs, many of which were infective (Roussere and others, 2003). In the Chicago suburbs, 61 of 119 backyards examined (51 percent) had 1–6 latrines, and 23 percent of the latrines contained *B. procyonis* eggs (Page, Anchor, and others, 2009). Both studies indicate the potential risk of contact with raccoon latrines and *B. procyonis* eggs in domestic environments where raccoons are common.

In areas of high prevalence, infected raccoons shed on average 20,000–26,000 *B. procyonis* eggs per gram of

Latrines and Eggs—This is the Dangerous Part



B. Large latrine in flood-debris laden tree, Deschutes River, Oregon. Closeup of same latrine showing extent of contamination with raccoon feces. (Photos by Kevin Kazacos)

feces, and juvenile raccoons shed more eggs than adults (Kazacos, 1982, 1983a; Snyder and Fitzgerald, 1987). In an area of much lower prevalence, infected raccoons were shedding on average 17,527 eggs per gram of feces (Reed and others, 2012), which is still quite substantial. Many animals shed more than 100,000 eggs per gram of feces, and the highest reported egg shedding by a raccoon is 256,700 eggs per gram of feces (Kazacos, 1983a). Thus, raccoon latrines and other contaminated areas can contain extraordinary numbers of infective eggs (*E*). At these concentrations, an animal or person would not have to ingest much material to take in a dangerous number of eggs that could cause severe clinical disease. Very young children who put soil and other materials into their mouths would be at the greatest risk of infection (Kazacos, 2000). Once the eggs reach infectivity, which takes a minimum of 11–14 days (Sakla and others, 1989) but usually 2 or more weeks under natural conditions, they will remain viable for years, given adequate moisture from rainfall or other sources. On the other hand, eggs present in latrines in attics, barn lofts, and other hot, dry locations die from desiccation, but even under these conditions they will remain viable for 7 months (Shafir and others, 2011). The eggs can also survive freezing, and they were viable after 8 weeks at –20 degrees Celsius (°C) (Garrison and Kazacos, 1994) and 6 months at –15 °C (Shafir and others, 2011).

Because large numbers of *B. procyonis* eggs are present at raccoon latrines, these areas become important long-term sources of infection. As first alluded to by Tiner (1952a), there is good evidence that paratenic hosts, particularly grain-eating rodents, become infected with *B. procyonis* by foraging for undigested seeds and other materials present in raccoon feces at latrines (Wirtz, 1982; Kazacos and Boyce, 1989; Sheppard and Kazacos, 1997;

Page, 1998; Page and others, 1999). Visitation to raccoon latrines by 17 species of mammals and 19 species of birds has been documented, and white-footed mice, eastern chipmunks, eastern fox squirrels, Virginia opossums, white-breasted

Mammals and birds that visited raccoon latrines.

[**Bold** type indicates an active forager of seeds in raccoon feces. From Page (1998); Page and others (1999; 2001a)]

Mammals	Birds
White-footed mouse	Mourning dove.
Meadow jumping mouse	White-breasted nuthatch.
Eastern chipmunk	Brown thrasher.
Eastern fox squirrel	Blue jay.
Eastern gray squirrel	Hermit thrush.
American red squirrel	Swainson’s thrush.
Southern flying squirrel	Wood thrush.
Woodchuck	Ovenbird.
Eastern cottontail	Northern junco.
Virginia opossum	Yellow-rumped warbler.
Raccoon	Northern flicker.
Striped skunk	American robin.
Long-tailed weasel	Tufted titmouse.
Red fox	Downy woodpecker.
Domestic cat	House wren.
Domestic dog	Black-capped chickadee.
White-tailed deer	Cardinal.
	Carolina wren.
	Eastern screech owl.

Latrines and Eggs—This is the Dangerous Part

nuthatches, and hermit thrushes were documented actively foraging for undigested seeds (Page, 1998; Page and others, 1999, 2001a). Visitation by white-footed mice was significantly greater when corn, their most highly preferred seed type, was present in raccoon feces. **Caching** of raccoon feces by white-footed mice (Page, 1998) and Allegheny woodrats (McGowan, 1993; LoGiudice, 2001; Page and others, 2012; K.R. Kazacos and others, unpub. data, 1995) has also been documented, and such behavior has been linked to extirpation of Allegheny woodrats from parts of their northeastern range where raccoon populations have increased (McGowan, 1993; LoGiudice, 2003) (See “Plight of the Allegheny Woodrat”). Animals could also become infected while investigating a latrine site, or indirectly through grooming, after having become contaminated at a latrine (Sheppard and Kazacos, 1997; Page and others, 1999).

Humans, primarily young children, have become infected and developed fatal or severe CNS disease after ingesting material from or near raccoon latrines. This has taken place in the domestic environment in and around homes, on farms, in county parks or other areas along rivers, in childcare facilities, and group homes for developmentally disabled individuals (Huff and others, 1984; Fox and others, 1985; Cunningham and others, 1994; Park and others, 2000;

Rowley and others, 2000; Moertel and others, 2001; Kazacos, Gavin, and others, 2002; Gavin and others, 2002; Chun and others, 2009; Hajek and others, 2009). Several cases in children have involved contact with raccoon latrines in sandboxes or sandy play areas at their homes, at the base of trees in yards, or other locations with easy access by young children. Pica and geophagia by young children increase the likelihood of infection from such areas and have been incriminated in a number of these cases. It is important to realize that not only do curious young children find the material associated with raccoon latrines to be fascinating, but children younger than a certain age do not have an aversion to ingesting that material, resulting in potentially life-threatening infection with *B. procyonis* (Kazacos, 2001, 2002; Gavin and others, 2002; Murray and Kazacos, 2004; Sanders, 2015).



C. Raccoon latrines around homes: at the base of a pine tree in a backyard in northern California; closeup of same latrine showing multiple ages of raccoon feces in latrine and feces with seeds; raccoon feces on a deck just outside the backdoor of a home in Indiana. (Photos by Kevin Kazacos)



D. Raccoon latrines on roofs and in or near barns: on a shed roof near a garage; on a tile roof of married student housing at a university in southern California; on straw bales in a barn in Indiana; on a 2-by-10-inch board under a corn crib associated with NLM in a child in upstate New York. (Photos by Kevin Kazacos and William J. Murray)

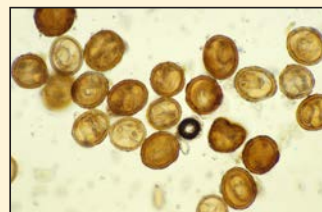

E. Infective *B. procyonis* eggs recovered from a raccoon latrine in Indiana. (Photo by Kevin Kazacos and Sam Royer)

In addition to ingestion of infective eggs, humans or animals may also become infected with *Baylisascaris* larvae through ingestion of larvae in paratenic hosts. Paratenic transfer of larvae by ingestion of host tissues is well known for *Toxocara* and some other carnivore ascarids (Akao and Ohta, 2007; Hoffmeister and others, 2007; Yoshikawa and others, 2008), but it has not been examined for *Baylisascaris*. Nonetheless, it is a possible means of infection with larvae of these parasites, albeit it would be less important overall than ingestion of infective eggs. Therefore, any paratenic hosts destined for human consumption, especially wild mammals and birds, should be cooked thoroughly to kill any *Baylisascaris* larvae and other infectious agents that might be present. Another way animals, and probably humans, may become infected with *Baylisascaris* LM is through transplacental transfer of larvae undergoing somatic migration in pregnant females, as occurred in newborn lambs in Idaho (Anderson, 1999). Similar to the situation for *Toxocara* infection in dogs (Kazacos, 1991), *Baylisascaris* larvae apparently are stimulated and (or) activated by the hormones of pregnancy.

People and animals are at risk of infection with *B. procyonis* in essentially all geographic areas where raccoons are found (Kazacos, 2001). Except for a few localized or regional areas where raccoons may not be infected with the parasite, *B. procyonis* is generally found to some extent in raccoons wherever they occur (table 5). In many urban and suburban areas, raccoon populations are large because of abundant food sources intentionally or unintentionally provided by humans, numerous den sites, and a lack of natural **predators** (Hoffman and Gottschang, 1977; Kidder, 1990; Rosatte and others, 1991; Riley and others, 1998; Smith and Engeman, 2002; Gehrt, 2003; Prange and others, 2003, 2004; Page, 2013). Raccoons in such areas have higher reproductive rates and, with abundant available food, maintain strong, viable populations; unfortunately, this leads directly to increased environmental contamination with raccoon feces and *B. procyonis* eggs in these areas. In urban and suburban areas, raccoons are commonly considered a nuisance (de Almeida, 1987; Bluett and others, 2003) and frequently cause property damage and forage on refuse in garbage cans and dumpsters in neighborhoods and parks (Prange and others, 2004). Raccoons also scavenge food left out for dogs and cats (Roussere and others, 2003). It is not uncommon to see raccoon latrines established throughout such environments, posing a risk of *Baylisascaris* LM to people and animals living there (Roussere and others, 2003; Page and others, 2009a; Page, 2013).

Wild raccoons are also a well-recognized nuisance in and around zoos and other animal facilities, where they are responsible for considerable property damage and widespread fecal contamination. Raccoons are excellent climbers and will readily establish latrines in elevated locations, posing unique problems for zoos using large wire "roundhouse" enclosures and for people who may not notice rooftop contamination. Raccoon latrines in open exhibits or on the tops of roundhouse or other enclosures, as well as contaminated logs and tree limbs placed into exhibits, have resulted in numerous infections with

B. procyonis (Armstrong and others, 1987, 1989; Kazacos and Boyce, 1989; Stringfield and Sedgwick, 1997; Kazacos, 2001; C.L. Eng and K.R. Kazacos, unpub. data, 1997) (tables 10–20). Latrines on rooftops are common (Roussere and others, 2003), can be quite extensive, and pose a threat because rain runoff will carry fecal material and eggs through rain gutters or directly to ground areas below, where they may be contacted by people or animals. This scenario led to the exposure of over 80 children in a childcare facility in southern California, where an infant boy contracted severe NLM due to *B. procyonis*; several other children were seropositive, indicating infection (Schultz, 2002; Murray and Kazacos, 2004; K.R. Kazacos and others, unpub. data, 2002). Similarly, DeBrazza's monkeys contracted NLM in Indiana from raccoon feces and eggs raining down into their living area from a latrine on the top of their wire roundhouse enclosure (C.L. Eng and K.R. Kazacos, unpub. data, 1997).

Ample opportunities exist for contact and infection of domestic animals with *B. procyonis*. Fatal CNS disease due to *B. procyonis* has been seen in a wide variety of domestic animals, including pet dogs, rabbits, North American porcupines, canaries, parrots, and farm-raised rabbits, chinchillas, foxes, **poultry, quail, pheasants**, and large flightless birds (Kazacos, 2001) (tables 10–20). Infection with *B. procyonis* has been linked many times to the use of straw, hay, and feed contaminated by wild raccoons denning and (or) defecating in such materials (Richardson and others, 1980; Kazacos, Kazacos, and others, 1982; Kazacos, Reed, and others, 1983; Kazacos, Reed, and Thacker, 1986; Armstrong and others, 1987, 1989; Sanford, 1991; Van Andel and others, 1995; Campbell and others, 1997; Pessier and others, 1997; Lennox and others, 2015). In agricultural areas, it is common to find raccoon latrines in barns and other outbuildings or on old farm machinery, especially if stored grain or other animal feed is present nearby. Other cases have been linked to direct contamination of animal facilities and enclosures by raccoons and to the use of contaminated cages and enclosures that previously kept or housed raccoons (Schueler, 1973; Church and others, 1975; Koch and Rapp, 1981; Reed and others, 1981; Larson and Greve, 1983; Myers and others, 1983; Dixon and others, 1988; Medway and others, 1989; Fitzgerald and others, 1991; Coates and others, 1995; Garlick and others, 1996; M.A. Nieves and others, unpub. data, 1989). Other infections have occurred in wildlife rehabilitation and animal dealer facilities following the use of contaminated cages or enclosures, hay, or feed (Pigage and others, 1983; Dixon and others, 1988; K.R. Kazacos, unpub. data, 1983, 1984). A large outbreak occurred in guinea pigs in a "closed" American Association of Laboratory Animal Care-accredited research animal facility, due to the unwitting introduction of contaminated bedding that had been stored in an outbuilding accessed by raccoons (Van Andel and others, 1995). In the United States, Rhesus macaques at a research animal breeding facility became infected, presumably due to direct contamination of large enclosures by wild raccoons (Gozalo and others, 2008), and in Japan, cases in Japanese macaques were linked to contamination from raccoons

also kept in a safari-style zoo (Sato and others, 2005). Zoo contamination and infection is common, as evidenced by 29 percent of nonhuman primates at six major zoos in the United States testing positive for antibodies against *Baylisascaris* during blood serum tests (Zimmerman and others, 2010). An extensive outbreak involving *B. columnaris* infection in three species of marmosets and tamarins at a zoo was linked to two infected skunks kept in the same exhibit, presumably to make it more “natural” (Huntress and Spraker, 1985; K.R. Kazacos and P.L. Wolff, unpub. data, 1986). Marmosets and tamarins spend much of their time on the ground foraging, which apparently led to infection with *Baylisascaris* (Pessier and others, 1997).

Animals may die rapidly or over longer periods of time due to *Baylisascaris* NLM. In the largest outbreak of NLM ever recorded, 640 bobwhite quail died following exposure to pens and straw contaminated by wild raccoons (K.R. Kazacos and others, unpub. data, 2002). This rivaled an earlier outbreak in which 622 chickens in a poultry facility died over a 7-week period, following the use of straw litter contaminated by raccoon feces (Richardson and others, 1980). In another incident, 85 bobwhite quail were placed in a 12-by-24 foot dirt pen that had housed 3 young pet raccoons and was heavily contaminated with *Baylisascaris* eggs; all of the quail died (Reed and others, 1981; Kazacos, 1982). In a fourth dramatic outbreak, all 10 pet birds in a mixed collection of parrots and conures succumbed quickly to massive *B. procyonis* infection acquired from contaminated feed. Feral raccoons had contaminated a seed mixture stored in a large container in the owner’s garage, and this material was unwittingly fed to the birds, resulting in severe disease (Lennox and others, 2015). Other outbreaks have been insidious, with sporadic or constant low-level losses of animals from NLM. This type of outbreak took place on a pheasant ranch in Wisconsin, where 1–2 percent of young birds were affected over a 2-year period (Kazacos, Reed, and Thacker, 1986). The young birds were raised in groups in a barn, whereas older pheasants kept in outside wire pens were not affected. Problems began when the bedding for the young birds was changed to straw, which was obtained from a neighbor’s barn and subsequently found to be contaminated with raccoon feces and *B. procyonis* eggs. Subtle disease and losses have been seen in numerous other instances in animals with isolated or low-level exposures and indicate the commonality of low-level, covert infection in both animals and humans.

To date, 25 cases of *Baylisascaris* NLM have been reported in humans (table 8) (Kazacos, 2001; Kazacos, Gavin, and others, 2002; Schultz, 2002; Murray and Kazacos, 2004; Cheney, 2005; Chris, 2005; Gavin and others, 2005; Pai and others, 2007; Reilly, 2008; Chun and others, 2009; Hajek and others, 2009; Moore, 2009; Kelly and others, 2009, 2012; Mehta and others, 2010; Perlman and others, 2010; Ciarlini and others, 2011; Hung and others, 2012; Haider and others, 2012), and at least a dozen additional cases are known (C.J. Crosley and others, unpub. data, 2005; Crosley and Kazacos, 2005; K.R. Kazacos, unpub. data, 1995–2010). Six of these

cases resulted in death from overwhelming infection. Most cases have involved infants.

The first two recognized cases of *B. procyonis* NLM in humans were fatalities in infants who became infected within their homes, not in the outside environment. The first case was a 10-month-old boy in southeastern Pennsylvania who rapidly deteriorated into a **comatose** state, dying 14 months later. He was believed to have ingested raccoon feces from open fireplaces within the home, contaminated by raccoons denning in the chimneys (Huff and others, 1984). The other case was an 18-month-old boy with Down syndrome in northeastern Illinois who developed severe disease that progressed quickly to death; infection resulted from chewing on pieces of bark from contaminated firewood brought into the home. The bark came from logs originating as downed timber in a local woodlot that had many established raccoon latrines (Fox and others, 1985; Sanders, 2015). Another early case was a 13-month-old boy in upstate New York who became infected on a dairy farm while playing in the soil near a large raccoon latrine under a corn crib (Cunningham and others, 1994). In a case in northern California, many infective *B. procyonis* eggs were recovered from the sand in a child’s swing set play area and from 21 raccoon latrines found on the property and an adjacent vacant lot (Park and others, 2000). In the Chicago suburbs, two infant boys became infected in their own or neighbor’s yards (Gavin and others, 2002). Both children regularly put fingers and objects, including backyard dirt, into their mouths. One boy became infected while playing “fort” in a cluster of small trees that contained an active raccoon latrine, from which he ate material. An 11-month-old child in southern California became infected in a university childcare facility, where feces and eggs from large raccoon latrines on the roof of the building washed off into the infant play area below; this child also mouthed objects and ate dirt (K.R. Kazacos, unpub. data, 2002; Schultz, 2002; Murray and Kazacos, 2004; Sanders, 2015). A more recent case in an infant girl in Missouri (Mehta and others, 2010) involved probable ingestion of contaminated soil and (or) raccoon feces in a picnic area in a small rural county park along a river, where there was abundant raccoon activity and contamination (K.R. Kazacos, unpub. data, 2007). Due to their tendency for oral sampling of their environment, including pica and geophagia, infants are at markedly increased risk of severe infection (Kazacos, 2000, 2001; Murray and Kazacos, 2004; Gavin and others, 2005; Kazacos and others, 2013; Singaravelu and others, 2016).

Severe CNS disease developed in a 63-year-old man in northern California after he worked under his house in a raccoon feces-contaminated area and ate lunch there without handwashing (C. Langelier and others, written commun., 2015). At least six cases have occurred in developmentally disabled, autistic, mentally retarded, or demented adolescents or adults, and a seventh in a teenage drug abuser, all of whom exhibited altered behavior (pica, geophagia) that put them at a greater risk of infection (Fox and others, 1985; Cunningham and others, 1994; Moertel and others, 2001; Kazacos, Gavin,

and others, 2002; Chris, 2005; Chun and others, 2009; Hajek and others, 2009; Ciarlina and others, 2011; Hung and others, 2012). In one such case in southern California, a 17-year-old in a group home for developmentally disabled adolescents became comatose and died following ingestion of large amounts of sand from a contaminated sandbox at the facility; a brain biopsy was positive for larvae (Kazacos, Gavin, and others, 2002). In Oregon, a teenager somehow became infected during or following drug abuse while camping along a river in a remote area (Chun and others, 2009).

Although most cases of NLM and OLM–DUSN are related to contact with contaminated areas in the outside environment, infected animals kept as pets or in zoos and other collections may also be a source of infection. Cases of clinical OLM–DUSN were seen in a teenager in Kentucky and an adult in Germany several weeks after they acquired pet raccoons (Raymond and others, 1978; Kuchle and others, 1993). Contact with areas or articles contaminated by infected pet skunks, other procyonids, bears, or pet dogs could also result in infection (Kazacos, 2001, 2006; Kazacos, Kilbane, and others, 2011). Skunks are raised for the exotic pet trade on large breeding farms in Iowa and elsewhere, and young descended skunks are sold in late spring in pet stores in states where it is legal. Small breeders also contribute to the pet trade in these animals, which may be sold infected with *B. columnaris* (K.R. Kazacos, unpub. data, 1997–99). Kinkajous and coatis are imported from South America and (or) raised in breeding facilities in Florida and elsewhere and then sold throughout the United States and in other countries in pet stores or by private owners or small breeders; these animals may be infected with *B. potosis* or other species (Kazacos, Kilbane, and others, 2011; Taira and others, 2013; Tokiwa and others, 2014; Parkanzsky, 2015). Raccoons are also bred and raised by animal dealers who sell the young as exotic pets and export them to other countries for pets or placement in zoos; thousands of raccoons have been introduced into Japan in this way (Miyashita, 1993) and hundreds into China (Xie and others, 2014). Other hosts of *Baylisascaris* species, including other procyonids such as ringtails and olingos, or bears, bred and sold as pets or for collections are also of concern. All of these animals pose a potential threat for introducing *Baylisascaris* into households, animal facilities, and local environments and exposing people and animals to possible infection.

Points to Ponder

Baylisascariasis is an excellent example of a disease where human and domestic animal infection results from close association with a common wildlife species, the raccoon, which many people consider to be both engaging and relatively harmless. It is a disease to be reckoned with in humans and animals alike, as individuals, groups, as well as populations. Cases may involve only one or a few affected individuals or, in heavier exposures, entire groups may be affected with mortality at or near 100 percent (Richardson and others,

1980; Reed and others, 1981; Kazacos, Reed, and others, 1983; A.M. Lennox and others, unpub. data, 1996; Lennox and others, 2015). The remarkable pathogenicity of *B. procyonis* and its ability to infect a wide variety of hosts are such that once it becomes established in an area, the consequences of its presence become known through clinical cases of neurologic and ocular disease affecting a wide range of animals as well as people (Kazacos, 2001; Page, 2013). Depending on the prevalence of infection in raccoons and the animal species affected, *B. procyonis* could have devastating effects on particular species or populations, even at relatively low environmental levels. Thus, it is very important for wildlife biologists and public health and medical personnel to be aware of the parasite and what it can do clinically and to urge caution and restraint pertaining to the translocation of raccoons to new areas for whatever purpose. Because current high raccoon densities in different areas maintain *B. procyonis* at high levels, indiscriminate translocation of raccoons by hunting clubs, pet owners, and others could introduce the parasite into new areas, where it could become established and pose a threat to indigenous birds and mammals, including humans (Kazacos and Boyce, 1989; Kazacos, 2001; Page, 2013).

Animals other than raccoons, including other procyonids and domestic dogs that are being bred and sold in North America and elsewhere as pets, could also be involved in introducing and (or) spreading *B. procyonis* and related parasites to new areas. In addition to kinkajous and coatis infected with *Baylisascaris* spp., several dozen dogs have also been found to have patent infections with *B. procyonis* in areas where it occurs in raccoons and, due to the commonality of pet travel, infected dogs could spread *B. procyonis* to new areas (Kazacos, 2001, 2006). These situations point to the need for increased veterinary vigilance, routine deworming of animals, and better regulations for animal health certifications and prophylactic deworming of potential definitive hosts before importation, exportation, or interstate transport. Infected paratenic hosts carrying larvae could also introduce and spread *B. procyonis* if they are translocated from enzootic areas and released, provided that competent definitive hosts are present in the new location.

Early field studies estimated that *B. procyonis* was responsible for as much as 5 percent of rodent mortality in Illinois woodlots where raccoons were common (Tiner, 1954). More recently, larva migrants due to *Baylisascaris* was found to be surprisingly common in white-footed mice collected in woodlots in agricultural north-central Indiana, where 28–29 percent of mice were infected (Page and others, 2001c; Beasley and others, 2013). Similarly, 33 percent of mice in urban forest preserves in Chicago, Illinois were infected with *B. procyonis* (Kellner and others, 2012). Based on the pathogenicity of *B. procyonis* larvae in mice, levels of clinical disease similar to or greater than those seen by Tiner (1954) could easily be expected. Landscape type as well as land-use are important attributes affecting prevalence of *B. procyonis*, as they affect host density, the behaviors and interactions of raccoons and paratenic hosts, the availability of food resources, contact

rates and interactions of paratenic hosts with latrine sites, and other factors (Page, 2013). In Indiana, raccoons in agriculture-dominated landscapes had a higher prevalence of *B. procyonis* infection than those in forest-dominated landscapes (Page and others, 2001c). Similar results were seen in Wisconsin, where infected raccoons had more agricultural and fewer forested areas in their home ranges than did uninfected raccoons (Samson and others, 2012). This type of habitat correlates with a greater abundance of food resources, including paratenic hosts such as white-footed mice (Nupp and Swihart, 2000; Page and others, 2010c), and favors transmission to paratenic hosts in these areas. Despite their sometimes lower prevalence of *B. procyonis* infection, urban raccoons remain important contributors to environmental contamination and thus transmission of the parasite because of their high numbers (Page and others, 2008; Kellner and others, 2012; Page, 2013).

It is estimated that hundreds, if not thousands, of clinical cases presently occur each year in animals in North America, especially cases affecting granivorous rodents and birds. The vast majority of clinically affected wild animals would escape human notice because of their small size, isolated location, and the fact that they would be more readily taken by predators and **scavengers**. Numerous wildlife species ranging from songbirds to large mammals forage at raccoon latrines and are thus in a direct line to become infected with this parasite (Page and others, 1999, 2001a,b). NLM due to *B. procyonis* was a common finding in wild animals in southern California (Evans, 2002), where the prevalence of the parasite in raccoons was also high (Evans, 2001).

The potential impact of *Baylisascaris* infection on natural populations of wildlife, including threatened and endangered species, is well demonstrated by the plight of the Allegheny **woodrat** in the northeastern United States. The demise of the woodrat in this region serves as an excellent example of the potential effects of *B. procyonis* on animal populations, following the introduction and (or) increase in raccoons in an area (Kazacos, 2001; Page, 2013). It is also a glaring example of the consequences for humans and domestic animals of living in close association with infected raccoons. People in such areas need to be made aware of parasites such as *B. procyonis*, so that they can take appropriate precautions concerning wildlife, the outside environment, and especially raccoon latrines, and follow basic preventive measures to protect themselves, their families, and their animals from infection.

Disease Prevention and Control

Prevention of *B. procyonis* infection in humans and animals depends on preventing ingestion of infective eggs from environmental sources contaminated by raccoons. This, in turn, requires preventing or limiting raccoon fecal contamination and dealing with it effectively once it has occurred. Because of the seriousness of *Baylisascaris* infection in humans and animals, and the present lack of effective

treatment for NLM (see “Treatment,” below), prevention of infection with *Baylisascaris* is of utmost importance (Kazacos, 2001). Three key elements for preventing and controlling *Baylisascaris* infections in humans and animals include (1) reducing environmental contamination with infective eggs; (2) preventing contact with contaminated areas or articles; and (3) educating people about *Baylisascaris* as a cause of human and animal disease so that they can take appropriate precautions (Kazacos, 1991, 2000, 2001; Kazacos and Boyce, 1989). These approaches should be carried out together as part of an overall prevention and control program and should apply not only to raccoons, but as well to other procyonids, dogs, skunks, and other definitive hosts of *Baylisascaris* spp.

Reducing Environmental Contamination

Environmental contamination with *Baylisascaris* eggs in an area is reduced by treating, removing, and (or) relocating infected raccoons and skunks (LoGiudice, 1995; Kazacos, 2001; Page and others, 2011). Keeping raccoons and skunks as pets should be strongly discouraged, particularly in households with young children (Kazacos, 2000, 2001). Precautions are also important when keeping kinkajous, coatis, ringtails, other procyonids, or bears as exotic pets. Dogs infected with *B. procyonis* can also contaminate peridomestic areas. Anthelmintic treatment of raccoons, other procyonids, skunks, bears, and dogs kept as pets or for other reasons is easily accomplished, but it must be done adequately in order to prevent contamination with eggs (Kazacos, 2001).

Depopulation and Removal

Wild raccoons are involved in most *Baylisascaris* infections (Kazacos, 2001). The most straightforward method of dealing with infected raccoons in an area is through depopulation and removal (Kazacos, 2001). This immediately reduces new environmental contamination in an area and is best combined with latrine cleanup and decontamination. Depending on a particular state's regulations as to how these animals are dealt with, trapped animals may be relocated to distant sites or euthanized. It is not uncommon for suburban zoos to have ongoing wildlife control programs in an effort to reduce and control nuisance wildlife and the diseases they carry. Trapping and removal may be applied on a localized basis, directed against particular nuisance animals, or on a broader scale.

Typically, these efforts must be sustained or periodically applied, because removal of animals creates niche and population voids, which will be filled by new raccoons moving into the area. Consider the situation in the late 1990s, on the Monterey Peninsula in northern California, where the adjacent cities of Pacific Grove and Carmel had ongoing nuisance raccoon problems, with frequent complaints from citizens (Roussere and others, 2003). A case of severe NLM in a child in Pacific Grove in August 1998 (Park and others, 2000) prompted a program of trapping and euthanasia of nuisance raccoons, as

Plight of the Allegheny Woodrat

The Allegheny woodrat (*A*) is threatened or endangered through much of its Northeastern and Midwestern range. It has become extirpated from New York, Connecticut, and much of New Jersey and continues to decline in other areas (Balcom and Yahner, 1996; LoGiudice, 2006). Although a number of factors may be involved, declines in woodrats in the Hudson Highlands region of New York were convincingly linked to neural larva migrants (NLM) caused by *B. procyonis*, related to increases in the raccoon population in the area over time (Kazacos, 2001; LoGiudice, 2003). Similar associations were also made with raccoon fecal contamination in woodrat habitat in southern Indiana (Page and others, 2012).



A. Allegheny woodrat in a cave in southern Indiana along the Ohio River. (Photo by Kevin Kazacos)

Based on long-term naturalist's records at the Mohonk Preserve in New Paltz, N.Y., raccoons were considered a rarity there in 1923–32, but they were abundant by the end of 1949 and subsequently (Smiley, 1977a). Declines in the woodrat population had also been noted, and it was thought that this might have been related somehow to the increase in raccoon numbers (Smiley, 1977b). In 1986, abnormal behavior was documented in various animals in the preserve, including gray squirrels and deer mice found circling or unable to climb trees (Smiley and Huth, 1986). *B. procyonis* NLM was suggested as the probable cause of this abnormal behavior, in addition to its possible role in the extirpation of woodrats from the preserve between 1959 and 1977 (W.B. Stone, written commun., 1998; Kazacos, 2001). Woodrats became extirpated from the state in 1987, and subsequent woodrat release studies undertaken by the New York Department of Environmental Conservation at Mohonk in 1991 indicated that *B. procyonis* was the likely cause of the loss of woodrats from the region, in combination with other factors (McGowan, 1993).

The problem stemmed from both habitat type and the inherent behavior of woodrats. Allegheny woodrats prefer steep rock and boulder talus slopes, escarpments, cliff ledges and caves, with deep secluded areas for nesting (*B*, *C*). In eastern New York State, these areas are also very attractive to raccoons, which used them as den and latrine sites (*D*) (Kazacos, 2001). As the raccoon population increased, so

did raccoon latrines, with increased chances of woodrats contacting those latrines and *B. procyonis* eggs. Uninfected woodrats from West Virginia released into these areas, as well as their offspring, died of *Baylisascaris* NLM, evidence of which was documented in all 11 woodrats recovered and examined; 4 of these animals had exhibited abnormal behavior when they were live-trapped (McGowan, 1993). *Baylisascaris* NLM was also identified in Allegheny woodrats in southern Indiana (*E*) (K.R. Kazacos and S.A. Johnson, unpub. data, 1996) and south-central Pennsylvania (J. Wright and others, unpub. data, 1998), and in woodrats released in New Jersey (LoGiudice, 2003) and southern Indiana (Smyser, Johnson, and others, 2013). Studies of raccoon latrine associations in woodrat habitat in southern Indiana found a correlation between positive latrines containing infective eggs and lower woodrat numbers (Page and others, 2012).

Woodrats, a type of packrat, are well known for their caching behavior, and in New York, New Jersey, and Indiana, the extensive caching of raccoon feces by woodrats was documented, indicating a direct behavioral link to raccoon latrines and *B. procyonis* infection. Caching behavior was examined further and revealed that whereas a white-footed mouse tends to pick apart feces and take out seeds immediately upon finding fresh raccoon feces, a woodrat prefers older dried feces (mean, 21 days old) and would carry the



B. Talus boulder slope habitat of Allegheny woodrat in eastern New York State. (Photo by Kevin Kazacos)



C. Cliff ledge habitat of Allegheny woodrat in southern Indiana. (Photo by Kevin Kazacos)



D. Raccoon latrine in talus boulder habitat in eastern New York State. (Photo by Kevin Kazacos)

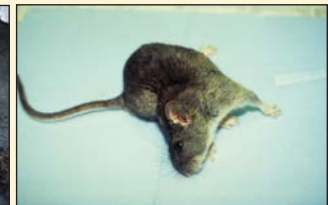

E. Allegheny woodrat from southern Indiana with *Baylisascaris* NLM, showing severe head and body tilt, extension of the forelimbs, and falling over. (Photo by Scott A. Johnson)

entire piece of feces back to its den and **cache** it in its **mid-den** (F) (LoGiudice, 2001). Carrying raccoon feces in their mouths, as well as later consumption of seeds present in older fecal material, puts woodrats at great risk of infection with *B. procyonis* eggs, which would have reached infectivity by then.

Experimental studies on the susceptibility of woodrats to *B. procyonis* found them to be highly susceptible to NLM (G) (K.R. Kazacos, unpub. data, 1997). Because one larva in the brain of a susceptible small rodent is usually fatal (Tiner, 1953a,b; Sheppard and Kazacos, 1997), and a rodent may die following infection with a surprisingly low number of eggs (Dubey, 1982), woodrats are at particular risk when they are repeatedly exposed to even low numbers of eggs. Thus, they would be at risk of NLM even in areas of low *B. procyonis* prevalence in local raccoons and latrine sites (Page and others, 2012). Studies of woodrats released in New Jersey showed that those in less contaminated sites were at risk of NLM, but that the hazard of death increased 2.67 times for those in highly contaminated sites (LoGiudice, 2003). Every additional raccoon latrine found per 1 hour of search time increased the death hazard to woodrats by 10 percent (LoGiudice, 2003).

The unique plight of the Allegheny woodrat demonstrates that *Baylisascaris* can have a significant impact on certain indigenous wildlife, especially species that are already compromised due to low population numbers and (or) habitat loss. At particular risk are grain-eating species that may forage at raccoon latrines (Page and others, 1999, 2001a), especially those like the woodrat that normally cache materials.

Therefore, it becomes very important to consider the consequences of raccoon translocation into new areas, as well as their natural dispersal and population increases, because all could affect *B. procyonis* prevalence and its effect on other species (Page, 2013). If other species are threatened or endangered like the Allegheny woodrat, the consequences may be dire (Kazacos, 2001; LoGiudice, 2003; Page, 2013). Prevention or limitation of raccoon translocations as well as thorough deworming of translocated raccoons would be important in reducing the spread of *B. procyonis* to new areas and its consequences for other species. Other interventions being studied to prevent the impact of *B. procyonis* on woodrat populations (as well

Plight of the Allegheny Woodrat



F. Portion of raccoon feces cached by a woodrat in its midden in southern Indiana. (Photo by Kevin Kazacos and Sam Royer)

as other species, including humans) include the use of anthelmintic-laced baits to deworm local raccoon populations (Kazacos, 2001; Page, 2013). Limited experiments in New Jersey indicated that this might work, because following the use of deworming medications in baits, *B. procyonis* worms and tracking dye were found in raccoon feces at latrines (LoGiudice, 1995). A study in Indiana showed that bait deworming decreased the prevalence of *B. procyonis* eggs in raccoon latrines as well as larval infections in white-footed mice in areas where the raccoons were treated (Page and others, 2011). Another study found that the use of anthelmintic-containing baits increased the success of Allegheny woodrat translocations into previously occupied sites (Smyser, Johnson, and others, 2013). One problem not usually considered with this approach, however, is that the eggs in worms passed by treated raccoons will still develop to infectivity and be present in latrines, available for reinfection of raccoons as well as infection of other animals, including woodrats. However, bait deworming is a step in the right direction, and regular treatment combined with regular latrine cleanup and decontamination in an area may have a measurable impact on decreasing the extent of this problem, particularly in smaller targeted areas including in and around known woodrat habitats.



G. Allegheny woodrat with NLM following experimental infection with *B. procyonis*. Photos show arching of the head and neck, extension and rigidity of the forelimbs, and paddling movements while lying down. (Photos by Kevin Kazacos and Sam Royer)

well as educational efforts aimed at discouraging people from feeding or providing shelter for these animals. These efforts, which were instituted in Pacific Grove but not in Carmel, prompted lawsuits from animal rights groups, cease-and-desist orders, and finally legal resumption of trapping when, for public health reasons, opposition was denied in local courts (W.J. Murray, pers. commun., 2001). Subsequent studies found a marked difference in latrine densities in the two cities, with 8.7 latrines per hectare in Pacific Grove versus 21.7 per hectare in Carmel, apparently related to their different respective efforts to control local raccoons (Rousiere and others, 2003).

Anthelmintic Baiting

Other than trapping and removal, *B. procyonis* prevalence in an area may be reduced by using baits containing anthelmintics to deworm wild raccoons, similar to the bait treatment of *Echinococcus* in foxes in Europe or the use of baits for rabies vaccination of wildlife (Kazacos, 2001). Although the frequency, timing, and logistics of such treatments related to their overall effectiveness are not well known, encouraging results were seen in studies done in woodrat habitat in central New Jersey (LoGiudice, 1995), in agricultural areas of north-central Indiana (Page and others, 2011), and in woodrat habitat in southern Indiana (Smyser, Johnson, and others, 2013; Smyser, Page, and others, 2013). In New Jersey, raccoons were baited with piperazine at two sites. The number of scats containing eggs was significantly reduced overall at the treatment sites compared to the control sites, but it was impossible to identify the contributions of individual animals to feces at latrines. However, successful treatment was indicated by finding adult *Baylisascaris* in two of three scats that also contained a fluorescent marker indicating bait consumption. Nothing could be concluded as to the effects of anthelmintic baiting on overall prevalence of the parasite, because too few raccoons were trapped and examined for eggs.

These results of anthelmintic treatment of raccoons in woodrat habitats were strongly supported by the studies in Indiana (Page and others, 2011; Smyser, Johnson, and others, 2013; Smyser, Page, and others, 2013). In the first study, raccoons were baited monthly with pyrantel pamoate, a deworming agent used to treat roundworm infections, after first removing and torch-sterilizing latrines in eight forest treatment patches. The prevalence of *B. procyonis* eggs in latrines in treatment patches declined by over threefold in all sampling periods after baiting, and during one year, there was a significant decline in the prevalence of *B. procyonis* larvae in white-footed mice in treatment areas compared with control patches. This was the first study to show a direct effect on larva migrants in paratenic hosts in an area following the bait deworming of raccoons, and served as a baseline for later studies assessing the efficacy of baiting for sustained control of *Baylisascaris* in wild raccoons.

In the other studies, monthly baiting with pyrantel pamoate was conducted in nine sites in woodrat habitat

(limestone and sandstone cliffs) in southern Indiana that included all five known extant woodrat populations in the state. Anthelmintic baiting for 24 months led to reductions in prevalence of *B. procyonis* eggs in latrines from prevalences of 9–11 percent before treatment to near 0 percent after treatment (Smyser, Page, and others, 2013). Six sites were used to assess experimental translocation or reintroduction of woodrats from other states. It was found that anthelmintic baiting facilitated woodrat reintroduction and recovery in treated sites as compared to untreated sites (Smyser, Johnson, and others, 2013). Recently, an automated dispenser was developed for the delivery of anthelmintics or vaccines to raccoons in the wild (Smyser and others, 2015) and an anthelmintic fishmeal polymer bait was evaluated for the control of *B. procyonis* in wild raccoons (Smyser, Johnson, and others, 2015).

As promising as these results have been, because wild raccoons have high population densities in suburban areas and are likely to become reinfected after treatment, controlling *Baylisascaris* in raccoons in such areas by bait deworming may be challenging or ineffective, as well as expensive, if it is attempted on too large a scale. However, it may be advantageous to continually deworm a stable, localized resident population of raccoons on a regular basis as part of overall control efforts, combined with latrine cleanup and decontamination. It would also be very important to discourage people from intentionally feeding wild raccoons and to control other human-generated food sources (garbage, pet food) that serve to maintain large populations of raccoons (Rousiere and others, 2003; Prange and others, 2003, 2004). This approach, combined with other population control methods (for example, contraception, neuter and release) could help stabilize and (or) limit local raccoon populations as well as reduce the establishment of new latrine sites. It could also reduce levels of raccoon fecal contamination and *B. procyonis* eggs in targeted areas, such as domestic or zoo environments, as well as habitats of threatened or endangered species, such as Allegheny woodrats.

Preventing Contact with Contaminated Areas or Articles

Captive raccoons, skunks, and other definitive hosts should be housed away from other species, in clean dedicated cages or enclosures that can be easily decontaminated. Regular feces removal, preferably daily but at least weekly, should be part of routine husbandry practices. These animals should not be housed in egg-contaminated enclosures or fed raw meat from wild animals (for example, rodents, rabbits, birds), as either could result in patent *Baylisascaris* infection and subsequent egg shedding (Kazacos and Boyce, 1989).

Once in the environment, *Baylisascaris* eggs can survive for years, so dealing with contaminated areas is problematic (Kazacos, 2001). Contaminated locations can be dealt with by using straightforward methods, but these must match the serious challenge put forth by the eggs. It is important to

prevent contact with known or suspected contaminated areas or articles until they can be properly assessed and effectively decontaminated, removed, and (or) destroyed (Kazacos, 1983c, 2001). This would include cages or enclosures that had housed raccoons, skunks or other potential definitive hosts, raccoon latrine sites in and around the domestic or zoo environment, and other contaminated materials. It is important to prevent access by raccoons to buildings, animal facilities, and zoo exhibits and to prevent raccoon fecal contamination of hay, straw, and feed used for other animals. Fallen timber, large tree limbs, and rocks obtained from the wild and destined for use in animal enclosures or exhibits should first be carefully inspected, washed, and heat treated before use. It may be prudent to first strip the bark from dead trees that are collected for use in animal exhibits.

Education

Baylisascaris infection (NLM, OLM) can have devastating effects at many levels, affecting individuals, families, populations, facilities, and whole organizations. *Baylisascaris* is not well known among the general public or the medical profession, but the situation has improved considerably in the last several decades. Despite this, a body of misinformation and misunderstanding exists concerning *B. procyonis* and its health effects and, justifiably so, the parasite continues to generate considerable fear in those who feel they may have been exposed or infected. Therefore, education of individuals and groups about the dangers associated with raccoons and *Baylisascaris* continues to be the most important aspect of prevention and control (Kazacos, 1991, 2000, 2001).

Educational programs about these parasites could be beneficial to a wide spectrum of people, including wildlife biologists, natural resources personnel, animal care directors and staff, wildlife rehabilitators, animal damage control officers, pet dealers and suppliers, public health personnel, veterinarians, physicians, and the general public. Questionnaire surveys in China (Xie and others, 2014; Y. Xie, written commun., 2014) and the United States (Parkanzky, 2015) found a lack of awareness about *B. procyonis*, including its health effects, transmission, and relationship to animals, among people keeping raccoons and nonraccoon procyonids, including some zoo personnel. For parents and families, the main focus should be on infant children, because they are at the greatest risk of heavy infection and, therefore, demand close parental supervision to avoid becoming infected. Better availability of information about the real dangers posed to children by raccoons and *Baylisascaris* would be especially helpful for parents and pediatricians. It is critical that infectious disease specialists, **neurologists** (especially pediatric), and ophthalmologists are made aware of this common parasite and its potentially devastating consequences, and that this information is disseminated to the general medical community. Public awareness is also very important, so that parents can take appropriate precautions to protect their young children from infection. Parents

who witness potential exposure of infant children at raccoon latrines must quickly seek correct information and prophylactic treatment from medical professionals, who should at least understand the seriousness of the situation or be able to obtain information quickly. Those seeking medical assistance because of neurologic disease and (or) problems with vision may need to communicate with their health professionals about this infection and its treatment, in addition to providing information about potential exposure to raccoons, skunks, or other animals and their feces.

Residential properties, including homes and yards, contiguous wooded areas, childcare facilities, farm buildings, etc., should be monitored for raccoon activity as well as latrine sites, and raccoons should be deterred from contaminating peridomestic areas and other facilities where children may have contact. Raccoon latrine sites should be identified and children and animals kept away from these areas until they can be decontaminated. Children should be taught at an early age not to play with animal feces, to identify and avoid raccoon latrines they may encounter in their environment, and to wash their hands after playing outside or with animals. Infection and clinical disease caused by *Baylisascaris* are both preventable through simple, straightforward means. These preventative measures may be most likely undertaken when people have greater awareness, understanding, and appreciation of the problem.

Treatment

Intestinal Worms

Fecal samples from potential hosts kept in captivity, which could include raccoons, skunks, and even dogs, should be examined regularly by fecal flotation, and potentially infected animals should be strategically dewormed for *Baylisascaris* to prevent or decrease environmental contamination with eggs and possible transmission to humans and other animals (Kazacos and Boyce, 1989; Kazacos, 2001; Kazacos and others, 2013). Newly acquired raccoons and other hosts should be quarantined and dewormed immediately, with at least two additional anthelmintic treatments at 14-day intervals to ensure elimination of all developing worms (Kazacos and Boyce, 1989; Kazacos, 2001). Young raccoons, skunks and other definitive hosts, including dogs, pose a greater threat than adults, because they have a higher prevalence of infection and are often acquired during the **prepatent period**, when they will be harboring young developing worms but will be false negative for eggs (Kazacos, 1983b; Kazacos and Boyce, 1989). These animals can be fecal negative for as long as 9–10 weeks, then suddenly begin shedding large numbers of eggs when the worms mature, resulting in extensive contamination. Because the eggs are microscopic, shedding will not be noted by the owners, and when the eggs reach infectivity, the situation will become dangerous. Therefore, strategic deworming of young animals should be started early, at about 5–6 weeks of age (and earlier for puppies, at 2 weeks of age,

due to transplacental transmission) and repeated regularly, for example, every 2 weeks for five or six treatments, then continued monthly (Kazacos and Boyce, 1989; Bauer and Gey, 1995; Kazacos, 1991, 2001). The minimum known prepatent period of *Baylisascaris* in raccoons and skunks is about 1 month postinfection (32 days for *B. procyonis*, via larvae), so once infections are eliminated, regular monthly deworming should prevent any future environmental contamination with eggs (Kazacos and Boyce, 1989; Bauer and Gey, 1995; Kazacos, 2001). Drugs effective against intestinal *Baylisascaris* include pyrantel pamoate, piperazine, fenbendazole, milbemycin oxime, moxidectin, and several others, all of which can be administered mixed in moist cat food, which is highly palatable to raccoons and skunks (Kazacos, 1986, 2001; Bauer and Gey, 1995; Bowman and others, 2005).

Migrating Larvae

As opposed to the treatment of intestinal worms, which is relatively easy, treatment of migrating *Baylisascaris* larvae is difficult and, with or without treatment, NLM due to *Baylisascaris* carries a guarded prognosis. The clinical efficacy of anthelmintic treatment of NLM depends on several factors, including drug **pharmacokinetics**, activity against larvae in the CNS, the level and duration of CNS infection, and the extent of CNS damage at the time of treatment (Kazacos, 2001). Treatment of low-level or early CNS infection appears possible by using **larvicidal** drugs, such as albendazole, which effectively cross the blood-brain barrier and steroids to control inflammation (Murray and Kazacos, 2004; Gavin and others, 2005; Kazacos and others, 2013). With early and aggressive therapy, cases of clinical NLM in humans and animals have been stabilized, and in some cases the patients have improved (Kazacos, 2001; Pai and others, 2007; Hajek and others, 2009; Jimenez Martinez and others, 2015; Langelier and others, written commun., 2015); however, in most reported cases treatment did not affect the progression of CNS disease.

It is very important that any treatments for *Baylisascaris* NLM be started as early as possible, in an effort to kill larvae in the CNS and thus limit further damage and to kill larvae migrating in other tissues before they can reach the CNS. The anthelmintic of choice for treatment of *Baylisascaris* NLM is albendazole, although diethylcarbamazine also had good efficacy. Ivermectin is not a good choice for clinical cases, because it does not readily cross the blood-brain barrier

(Kazacos, 2001). Mice infected with fatal doses of *B. procyonis* eggs and treated daily with albendazole (25–50 mg/kg) for 10 days starting 1–3 days postinfection were protected 95–100 percent from developing CNS disease (Miyashita, 1993; Garrison, 1996). In cases of known or probable exposure, such as when a child is seen or suspected of ingesting material from a raccoon latrine, immediate treatment with albendazole daily for 10 days is recommended to prevent the development of NLM and CNS disease.

Preventive Treatment

In addition to treatment of early infection or clinical NLM, several anthelmintics show great promise as preventives for this infection in animals and possibly humans (Kazacos, 2001). These include the pyrantel salts, pyrantel tartrate and pyrantel pamoate, which prevent initial infection in the intestine following egg ingestion, and thus subsequent larval migration and development of NLM. These drugs must be given daily or continuously to have a preventive effect against larvae hatching in the gut and are ineffective against larvae already in migration. Mice experimentally infected with *B. procyonis* eggs and given pyrantel tartrate at 0.25 percent or 0.5 percent, or pyrantel pamoate at 0.2 percent concentration in their feed were fully protected against *B. procyonis* infection and NLM, which proved 100 percent fatal to untreated mice (Lindquist, 1978). In cases of known or suspected exposure of animals to *Baylisascaris* eggs, pyrantel tartrate feed additive for swine (such as Banminth®48) or the pelleted formulation for horses (such as Strongid®C) can be mixed directly into the feed for large flightless birds, nonhuman primates, or other animals, or used as a top dressing on the animals' usual food (Suedmeyer and others, 1996; Kazacos, 2001). Because of their high efficacy, acceptance, safety, and ease of use, these drugs are recommended for the prevention of *Baylisascaris* larval infection in mammals and birds (Kazacos, 2001). They are particularly useful on premises with ongoing problems, where the source of infection either has not been identified or effectively decontaminated. They would most likely be highly effective for preventing *Baylisascaris* infection in children, when given as a daily dose, but this has not been studied. Although pyrantel pamoate is a safe and approved human drug for general deworming, it is not labeled for prevention of *Baylisascaris*, even though it still could be used for this purpose.

Decontamination Procedures for *Baylisascaris* Eggs

Baylisascaris eggs are exceptionally resistant to physical and chemical factors, but they can be effectively killed by using various forms of heat. In addition, they, along with raccoon feces, can be physically removed, making it possible to decontaminate contaminated areas and articles (Kazacos and Boyce, 1989; Kazacos, 2001). Guidelines for cleaning up raccoon latrines are on the Web sites of several governmental agencies. *Baylisascaris* eggs are resistant to all common disinfectants, including bleach, although certain solvent mixtures will kill them (Kazacos and Boyce, 1989; Kazacos, 2001). Treatment of an area with a solution of 20 percent bleach (1 percent sodium hypochlorite) removes the outer protein coat of the eggs, making them unable to adhere to surfaces and able to be washed away, but this will not kill them. *B. procyonis* eggs exposed to undiluted household bleach for 90 minutes were still viable (Shafir and others, 2011). Chemical treatments that will kill the eggs are generally not practical for use in the environment, and indeed may be illegal to use (Kazacos and Boyce, 1989; Kazacos, 1991, 2001).

Similar to other ascarid eggs, the thermal death point of *B. procyonis* eggs is about 144 degrees Fahrenheit (°F; 62 degrees Celsius [°C]) (Shafir and others, 2007, 2011), making them susceptible to killing at temperatures lower than most people realize, and because heat comes in many forms, the eggs can be killed by various means, depending on the situation and location of contamination. Boiling or scalding water (150 °F to more than 160 °F), a steam cleaner, propane flame gun, autoclave, burning straw, or other means can be used to effectively decontaminate small or large areas of contaminated soil or concrete, metal cages, enclosures, holding pens, and contaminated tools and utensils (Kazacos and Boyce, 1989; Kazacos, 1991, 2001).

Direct flame from a propane gun is very effective for destroying eggs and is easily used to decontaminate live traps, cages, and enclosures that have held *Baylisascaris*-infected raccoons as well as shovels and other metal tools (A, B). This method is also used to decontaminate concrete-floored animal rooms, kennel runs, and raccoon latrine sites in zoos and around homes (Pegg, 1977; Abdelrasoul and Fowler, 1979; Kazacos and Boyce, 1989; Kazacos, 1991, 2001). Surface soil can be flamed, broken up, and turned over several times with a shovel or rake, and reflamed each time to ensure decontamination. Large tractor-mounted units are also available for use on soil areas. Obviously, appropriate precautions should be taken when using this method, particularly in or around buildings and other flammable materials, or another less dangerous heat method such as steam cleaning should be used instead. A wide variety of steam cleaners, both large and hand-held, are available and could be effectively used, depending on the situation.



A. Propane flame gun (VT 3-30 Red Dragon Vapor Torch) with 20-pound gas tank. (Photo by Kevin Kazacos and Sam Royer)



B. Use of propane flame gun to decontaminate a raccoon trap for *B. procyonis* eggs. (Photo by Sam Royer)

Government Web sites with guidelines for cleaning raccoon latrines.

Agency	Website
Centers for Disease Control	http://www.cdc.gov/parasites/baylisascaris/resources/raccoonlatrines.pdf
Santa Barbara County Animal Services	http://www.dshs.state.tx.us/idcu/health/zoonosis/outdoor/raccoonLatrine.pdf
Seattle and King County Public Health	http://www.kingcounty.gov/healthservices/health/ehs/RaccoonLatrine.aspx

Raccoons defecating on patios, porches, and decks can be dealt with by trapping and removing them and (or) regularly cleaning up their feces and using heat decontamination. Eggs in fresh feces are not yet dangerous and such material can be picked up weekly, bagged and disposed of in the trash, and the area treated with boiling or scalding water (for example, from a large pan or teapot) to kill any residual eggs that may be present (C). Heavily contaminated areas may also be dealt with by removing and discarding the top several inches of soil or substrate and replacing it; this may be combined with heat treatment of the area (D, E).

Decontamination Procedures for *Baylisascaris* Eggs

Dried raccoon feces and other contaminated material (hay, straw, leaves) in attics, barn lofts, garages, etc., should be carefully removed, double-bagged, and disposed of in a landfill or destroyed by incineration. Lightly wetting the material first with water from a pump sprayer will allow removal without stirring up much dust. Residual material in buildings can then be removed by wiping the area with hot soapy water and (or) by using a powerful canister-type vacuum cleaner containing a fine (less than 15 micrometers) disposable filter bag. The surfaces can be further treated with steam or scalding water. Residential and commercial steam vacuums could also be used. Some commercial remediation companies have powerful truck-mounted vacuum systems that are very effective for removing and trapping fine particles including these eggs. Because *Baylisascaris* eggs die from desiccation in hot, dry attics and barn lofts, once raccoons have been prevented from regaining access to such areas, feces can be allowed to sit for an extended period,



C. Boiling water decontamination of a raccoon latrine area on a deck. (Photo by Kevin Kazacos)

especially during the hot summer, prior to cleanup. Recent studies found that it takes 7 months for *B. procyonis* eggs to die from desiccation (Shafir and others, 2011). The material can then be safely removed with few precautions because viable eggs will not be present. It is also theoretically possible to kill the eggs on surfaces using cryogenic freezing, similar to methods used for bed bugs and other pests, but this has not been examined.

Homeowners and professionals alike cleaning contaminated areas should wear personal protective equipment including disposable coveralls or old clothes, strong rubber gloves (for example, disposable nitrile), washable rubber boots, and a particulate face mask (for example, N-95) or better respiratory protection to prevent ingesting any eggs or inhaling fecal bacteria and fungi stirred up in dust (Kazacos and Boyce, 1989; Kazacos, 2001). When finished, disposable items should be bagged and discarded, incinerated, or otherwise properly disposed of.

The presence of eggs in soil or environmental debris, as well as the effectiveness of their destruction or removal, can be evaluated using routine centrifugal sedimentation-flotation methods (Kazacos, 1983c). It is very important that this be done by a trained parasitologist or microbiologist with the necessary experience and expertise for proper identification of *Baylisascaris* eggs. When present in environmental samples, the eggs must be separated from myriad **pseudo-parasites** and other materials (pollen, other plant material, fungal spores, free-living **invertebrates**, other parasite eggs, etc.) that will also be recovered. For example, certain plant pollen bears a striking resemblance to *Baylisascaris* eggs and could easily be misidentified as such.



D. Substrate removal during remediation of daycare facility in southern California following infection of children with *B. procyonis* from rooftop latrine. (Photo by William J. Murray)



E. Daycare facility after remediation that included complete substrate removal. (Photo by William J. Murray)

Coping with *Baylisascaris* Neural Larva Migrans—From Individual People, to Wildlife Populations, to Organizations

The consequences of *Baylisascaris* infection must be dealt with at many levels, ranging from individual patients and their families to populations, facilities, and organizations.

Individuals and Families

For the individual patient, severe neural larva migrans (NLM) is life-changing as it can result in considerable brain damage from trauma and inflammation. Because there is a lag time in the development of clinical signs, by the time they are manifest and the diagnosis and treatment are considered, significant brain damage may already have occurred (Kazacos, 2000, 2001; Murray and Kazacos, 2004; Gavin and others, 2005; Kazacos and others, 2013; Singaravelu and others, 2016). This damage is often irreversible. The extent of the damage will vary depending on the infecting dose; however, there may be little hope for much improvement despite aggressive therapy. Thus, prevention of infection is vitally important with this parasite. When clinical signs indicate that a patient may have become infected, diagnosis and treatment must be initiated as early as possible. Once inflammation is brought under control and larvae are either killed or have become walled off, a patient may be stabilized albeit with varying neurologic deficits. In some cases of lower level infection in children, a patient's condition may gradually improve as the brain continues to develop and neural pathways are developed and (or) "rewired" (Sanders, 2015). However, patients may continue to degenerate further as the brain undergoes postinflammatory atrophy and a significant loss of substance. Patients with severe NLM may end up in a vegetative state or with severe neurologic impairments: wheelchair-bound, incontinent, with loss of most normal functions, requiring nursing care for the rest of their lives. Because of severe neurologic disease, they may develop other disabilities, such as muscle atrophy in the extremities, severe tendon contractures that may require surgery, breathing difficulties and (or) aspiration pneumonia.

Families are changed forever as a once ebullient child undergoes a major change and downward spiral, being lost to the devastating effects of larva migrans encephalitis (Sanders, 2015). Parents and siblings must then adapt to an altered lifestyle that includes the demanding needs of the affected child (Huff and others, 1984; Park and others, 2000; Rowley and others, 2000; Moertel and others, 2001; Reilly, 2008; Sanders, 2015). These challenges may be

met with love and acceptance or may tear the family apart (Cheney, 2005; Reilly, 2008; Sanders, 2015). A parent may suffer from a level of guilt or blame over a lack of prior knowledge of the parasite or associated risks, as well as possible prevention of the infection in the affected loved one. The real tragedy is that baylisascariasis is a preventable condition based on education, greater awareness, and simple precautions (Kazacos, 2000; Murray and Kazacos, 2004; Gavin and others, 2005).

Baylisascaris encephalitis has also occurred in numerous pets (Appendix 2). It is also important to note that the loss of pet animals, often considered valued members of the family, can have similarly devastating effects on the well-being of that family, and many pets have been lost to this disease. Owners are often guilt ridden, thinking they could have avoided the death of the pet somehow. In one particularly touching case, a single man in Indiana lost what was his entire family, namely ten parrots and conures, to severe neurologic disease in a short period of time. The birds had as many as 150 larvae in the brain alone. The owner was absolutely devastated by this and blamed himself for the loss of his birds, although it was purely an accident. Raccoons had accessed a seed mixture he had stored in his garage, and began defecating in the food container. Once the *B. procyonis* eggs became infective, he was essentially feeding highly contaminated feed to the birds, which all died in a short period of time (A.M. Lennox and others, unpub. data, 1996; Lennox and others, 2015).

Wildlife Populations

Early research by Tiner (1954) estimated that *B. procyonis* was responsible for 5 percent of natural rodent mortality in Illinois woodlots where raccoons were common. Even higher levels of infection and potential mortality were noted more recently in Indiana (Page, 1998; Page and others, 2001b,c). This is a significant population mortality level due to a single parasitic agent, and we now know that this very nonspecific parasite is affecting many more species than were ever considered earlier. Most cases of NLM in wildlife go undetected by humans due to their cryptic occurrence, isolated location, the small size of affected animals, and the fact that affected individuals are removed by predators and scavengers (Kazacos, 2001). For example, thousands of wild rodents and rabbits with neurologic disease are submitted to diagnostic laboratories or public health laboratories every year in the United States and

Coping with *Baylisascaris* Neural Larva Migrants—From Individual People, to Wildlife Populations, to Organizations

Canada with the primary concern being rabies; 99 percent of these animals are rabies negative (Fitzpatrick and others, 2014) and, when examined, *Baylisascaris* encephalitis turns out to be a common cause of CNS disease in these and other animals (Richter and Kradel, 1964; Fleming and Caslick, 1978; Kazacos, Appel, and Thacker, 1981; Roth and others, 1982; Kazacos, 2001).

The real-time devastating effects of *B. procyonis* on particular animal populations are shown by the plight of the Allegheny woodrat, believed to have been extirpated from a large portion of its northeastern range by *B. procyonis*, and continuing to be adversely affected in other geographic areas (Kazacos, 2001; LoGiudice, 2003; Page and others, 2012) (see “The Plight of the Allegheny Woodrat”). In such cases, the interaction of raccoon populations with the local environment and other animal species becomes very important and is compounded by particular behaviors that place certain animal species at a greater risk of infection than others. Of particular importance is the potential effect of the parasite on threatened or endangered species that are already struggling due to human-generated effects on their environment or other factors. Even at low prevalence in raccoons and latrines, *B. procyonis* could still have important negative consequences, because a very small number of ingested eggs can result in fatal NLM in susceptible species (Page and others, 2012). One could easily extrapolate these findings (Tiner, 1954; Page and others, 2001b,c, 2012), combined with the widespread occurrence of NLM in mammals and birds, to indicate that *B. procyonis* is having a low-grade mortality effect on various animal populations within its range.

Facilities and Organizations

Baylisascaris NLM has had direct effects on agricultural operations, research animal facilities, zoos and wildlife parks, wildlife rehabilitation facilities, and human childcare facilities, based on significant outbreaks of neurologic disease in animals and humans. Numerous cases exist of either insidious or major devastating losses in animal operations (Appendix 3). In some cases, mortality was 100 percent or involved hundreds of animals.

Many zoos have ongoing problems with *B. procyonis*, because they are commonly overrun with raccoons at night, leading to widespread contamination of the facilities. Fatal or severe NLM has been seen in numerous zoo species. Serologic evidence of infection was found by ELISA in 76 of 259 (29 percent) nonhuman primates at 6 major

zoos (Zimmerman and others, 2010), indicating just how commonly zoo animals are exposed to this parasite. In addition to raccoons, zoos may have problems with other nuisance wildlife species, including coyotes and skunks. An excellent example of this problem, which exists in many suburban zoos, occurred in the Los Angeles Zoo:

“The Los Angeles Zoo sits in the middle of Griffith Park, which is a large wild area. Previous nonmanagement of pests had allowed the zoo to become overrun with these animals, and problems had reached epidemic proportions in 1995. Coyotes living in the zoo were hunting genenuk and flamingos, skunks were everywhere, and raccoons had free-roam of the zoo. In the past 3 years at the Los Angeles Zoo, we have seen numerous cases of central nervous system disease secondary to *Baylisascaris*” (Stringfield and Sedgwick, 1997).

These problems were met by an immediate and aggressive, multifaceted response following a change in zoo management. Response measures entailed trapping and removing the resident raccoon, skunk, and coyote populations from zoo property, repairing gaps in the perimeter fencing to prevent future influx, trimming trees and overhanging foliage, installing wire mesh barriers along the bottoms of exhibits to prevent animal access, repairing garbage bins, cleaning and rehabilitating contaminated exhibits, and instituting ongoing surveillance and control measures, coupled with educating staff. The scope of the task was daunting; however, with thoughtful planning and implementation the program was successful, and nuisance wildlife and *Baylisascaris* transmission to zoo animals were both brought under control.

Although most human cases have involved individual children, several have involved facilities where additional children or adults were exposed to infection. In one case in southern California, an 11-month-old boy at a well-run university childcare facility developed marked eosinophilic meningoencephalitis with blindness due to *B. procyonis* (Schultz, 2002; Murray and Kazacos, 2004; K.R. Kazacos, unpub. data, 2002–4; Sanders, 2015). He was in a facility where over 80 other children in his class group, as well as others, were potentially exposed. Several other children also were seropositive, indicating infection, but without obvious clinical signs. Infection was linked to the presence of raccoon latrines on the sloped metal roof of the building, with feces and eggs washing down into the infant and toddler play area below (A–C). Following this outbreak, the facility was closed under public health quarantine and

Coping with *Baylisascaris* Neural Larva Migrants—From Individual People, to Wildlife Populations, to Organizations

extensively remediated before being allowed to reopen and accept children again. The victim's family moved to the northeastern United States, was able to secure a major monetary settlement for his care, and the child continues to improve following aggressive therapy at the time of infection and subsequent major physical and learning rehabilitation (K.R. Kazacos, unpub. data, 2004–15; Sanders, 2015) (D).

Cases also have involved adults in group homes or state facilities for developmentally disabled individuals. One case in southern California involved a 17-year-old boy admitted to a hospital emergency room in a coma, suffering from severe *Baylisascaris* encephalitis from which he later died (Kazacos, Gavin, and others, 2002). This patient lived in a well-run group home for developmentally disabled adolescents, where he displayed abnormal behavior including eating sand from the sandbox play area. This sandbox was the site of a raccoon latrine and had extensive contamination with *B. procyonis* eggs, and the property had to be decontaminated and remediated to prevent other cases. A similar

case occurred in Oregon, where a 21-year-old man in a state facility became infected due to geophagia (Cunningham and others, 1994) and subsequently suffered a long course of worsening central nervous system problems and therapies, including partial cranial lobotomy. These cases indicate that individuals in group facilities may be at a particular risk of infection due to their developmentally delayed status and altered behavior, their young age, or both.

Besides the devastating health effects on individuals, these incidents raise important questions concerning previously unconsidered legal liability issues involving *B. procyonis* infection in such facilities and, as previously mentioned, at least one case resulted in a major monetary settlement following legal redress. It is definitely in their own best interest, as well as that of their clients and end-users, that such organizations address potential issues with this parasite at their facilities, through education, heightened awareness and preventive measures, increased animal control and exclusion, fecal cleanup, sanitation, surveillance, and other routine precautions.



A. (left) Raccoon latrine on the rooftop of a childcare facility in southern California associated with *B. procyonis* infection in children. (Photo by William J. Murray)

B. (above) Closeup of raccoon latrine on rooftop of childcare facility in California. (Photo by William J. Murray)



C. Infant and toddler play area in contaminated childcare facility in California. (Photo by William J. Murray)



D. Child infected with *B. procyonis* in childcare facility in California, several years later following treatment and extensive physical and learning rehabilitation. (Photos by Anthony R. and Kevin Kazacos)

References Cited

- Abdelrasoul, K., and Fowler, M., 1979, Epidemiology of ascarid infection in captive carnivores: Proceedings of the American Association of Zoo Veterinarians, p. 105–106a.
- Agnew, D.W., Kazacos, K.R., Watson, G.L., Yamini, B., Barbiere, R., and Garrison, R.D., 1994, Neural larva migrans due to *Baylisascaris procyonis* in red kangaroos: Proceedings of the American Association of Veterinary Parasitologists, v. 39, p. 68.
- Akao, N., Hayashi, E., Sato, H., Fujita, K., and Furuoka, H., 2003, Diffuse retinochoroiditis due to *Baylisascaris procyonis* in Mongolian gerbils: Journal of Parasitology, v. 89, p. 174–175.
- Akao, N., and Ohta, N., 2007, Toxocariasis in Japan: Parasitology International, v. 56, p. 87–93.
- Aliev, F.F., and Sanderson, G.C., 1966, Distribution and status of the raccoon in the Soviet Union: Journal of Wildlife Management, v. 30, p. 497–502.
- Al-Lebban, H.M., and Lindquist, W.D., 1979, Comparison between migratory behavior of *Toxocara canis* and *Baylisascaris procyonis* larvae in orally and parenterally infected mice: Proceedings of the Conference of Research Workers in Animal Disease, Abstract 130.
- Amaro, M.H., 2000, Reports of diffuse unilateral subacute neuroretinitis: Archives of Ophthalmology, v. 118, p. 1593.
- American Ornithologists' Union, 2012, Check-list of North American birds: <http://checklist.aou.org/taxa/>.
- Amundson, T., and Marquenski, S., 1986, *Baylisascaris procyonis* in Wisconsin raccoons: Madison, Wisconsin Department of Natural Resources, p. 1–7.
- Anderson, B.C., 1999, Congenital *Baylisascaris* sp. larval migrans in a newborn lamb: Journal of Parasitology, v. 85, p. 128–129.
- Anderson, D.C., Greenwood, R., Fishman, M., and Kagan, I.G., 1975, Acute infantile hemiplegia with cerebrospinal fluid eosinophilic pleocytosis: An unusual case of visceral larva migrans: Journal of Pediatrics, v. 86, p. 247–249.
- Anderson, S.B., and Mills, J., 1991, Occurrence of the raccoon roundworm (*Baylisascaris procyonis*) in raccoons in Nova Scotia: Kentville, Nova Scotia Department of Lands and Forests, Technical Note No. 67, 2 p.
- Armstrong, D.L., Montali, R.J., Kazacos, K.R., and Doster, A.R., 1987, Cerebrospinal nematodiasis in blue and gold macaws and scarlet macaws associated with *Baylisascaris procyonis*: Proceedings of the First International Conference on Zoological and Avian Medicine, p. 489–490.
- Armstrong, D.L., Montali, R.J., Doster, A.R., and Kazacos, K.R., 1989, Cerebrospinal nematodiasis in macaws due to *Baylisascaris procyonis*: Journal of Zoo and Wildlife Medicine, v. 20, p. 354–359.
- Averbeck, G.A., Vanek, J.A., Stromberg, B.E. and Laursen, J.R., 1995, Differentiation of *Baylisascaris* species, *Toxocara canis*, and *Toxascaris leonina* infections in dogs: Compendium on Continuing Education for the Practicing Veterinarian, v. 17, p. 475–478, 511.
- Babero, B.B., and Shepperson, J.R. 1958, Some helminths of raccoons in Georgia: Journal of Parasitology, v. 44, p. 519.
- Bafundo, K.W., Wilhelm, W.E., and Kennedy, M.L., 1980, Geographic variation in helminth parasites from the digestive tract of Tennessee raccoons, *Procyon lotor*: Journal of Parasitology, v. 66, p. 134–139.
- Balcom, B.J., and Yahner, R.H., 1996, Microhabitat and landscape characteristics associated with the threatened Allegheny woodrat: Conservation Biology, v. 10, p. 515–525.
- Ball, R.L., Dryden, M., Wilson, S., and Veatch, J., 1998, Cerebrospinal nematodiasis in a white-handed gibbon (*Hylobates lar*) due to *Baylisascaris* sp: Journal of Zoo and Wildlife Medicine, v. 29, p. 221–224.
- Barnstable, R.W., and Dyer, W.G., 1974, Gastrointestinal helminths of the raccoon, *Procyon lotor*, in southern Illinois: Transactions of the Illinois State Academy of Science, v. 67, p. 451–460.
- Bartoszewicz, M., 2011, NOBANIS—Invasive Alien Species Fact Sheet—*Procyon lotor*: Online database of the European Network on Invasive Alien Species—NOBANIS, S accessed May 25, 2104, at http://www.nobanis.org/files/factsheets/Procyon_lotor.pdf.
- Bartoszewicz, M., Okarma, H., Zalewski, A., and Szczęśna, J., 2008, Ecology of the raccoon (*Procyon lotor*) from western Poland: Annales Zoologici Fennici, v. 45, p. 291–298.
- Bauer, C., and Gey, A., 1995, Efficacy of six anthelmintics against luminal stages of *Baylisascaris procyonis* in naturally infected raccoons (*Procyon lotor*): Veterinary Parasitology, v. 60, p. 155–159.
- Beasley, J.C., Eagan, T.S., II, Page, L.K., Hennessy, C.A., and Rhodes, O.E., Jr., 2013, *Baylisascaris procyonis* infection in white-footed mice: predicting patterns of infection from landscape habitat attributes: Journal of Parasitology, v. 99, p. 743–747.
- Beaver, P.C., 1969, The nature of visceral larva migrans: Journal of Parasitology, v. 55, p. 3–12.

- Beck, S.E., Kelly, K., Mankowski, J., Nolte, J., and Graham, D., 2010, Case 8: 1 year, 4 month-old female titi monkey (62078): Proceedings of the 2010 Primate Pathology Workshop, ACVP/ASVCP Pre-Meeting Workshop of American College of Veterinary Pathologists, Baltimore, Maryland, October 30, 2010, p. 26–29.
- Beltrán-Beck, B., Garcia, F.J., and Gortazar, C., 2012, Raccoons in Europe: disease hazards due to the establishment of an invasive species: *European Journal of Wildlife Research*, v. 58, no. 1, p. 5–15.
- Berry, J.F., 1985, Phylogenetic relationship between *Baylisascaris* spp. Sprent, 1968 (Nematoda: Ascarididae) from skunks, raccoons and groundhogs in southern Ontario: Guelph, Ontario, University of Guelph, M.S. Thesis, 99 p.
- Birch, G.L., Feldhamer, G.A., and Dyer, W.G., 1994, Helminths of the gastrointestinal tract of raccoons in southern Illinois with management implications of *Baylisascaris procyonis* occurrence: *Transactions of the Illinois State Academy of Science*, v. 87, p. 165–170.
- Blizzard, E.L., Davis, C.D., Henke, S., Long, D.B., Hall, C.A., and Yabsley, M.J., 2010, Distribution, prevalence, and genetic characterization of *Baylisascaris procyonis* in selected areas of Georgia: *Journal of Parasitology*, v. 96, p. 1128–1133.
- Blizzard, E.L., Yabsley, M.J., Beck, M.F., and Harsch, S., 2010, Geographic expansion of *Baylisascaris procyonis* roundworms, Florida, USA: *Emerging Infectious Diseases*, v. 16, p. 1803–1804.
- Bluett, R.D., Hubert, G.F., Jr., and Miller, C.A., 2003, Regulatory oversight and activities of wildlife control operators in Illinois: *Wildlife Society Bulletin*, v. 31, p. 104–116.
- Boddicker, M.L., and Progulske, D.R., 1968, Helminth parasites of raccoon in South Dakota: *Proceedings of the South Dakota Academy of Science*, v. 47, p. 161–166.
- Bogges, E.K., 1994, Raccoons, in Hygnstrom, S.E., Timm, R.M., and Larson, G.E., *Prevention and control of wildlife damage*: University of Nebraska-Lincoln, p. C–101–C–107.
- Boschetti, A., and Kasznica, J., 1995, Visceral larva migrans induced eosinophilic cardiac pseudotumor: A cause of sudden death in a child: *Journal of Forensic Sciences*, v. 40, p. 1097–1099.
- Bowman, D.D., 1987, Diagnostic morphology of four larval ascaridoid nematodes that may cause visceral larva migrans: *Toxascaris leonina*, *Baylisascaris procyonis*, *Lagochilascaris sprengi*, and *Hexameta leidy*: *Journal of Parasitology*, v. 73, p. 1198–1215.
- Bowman, D.D., Ulrich, M.A., Gregory, D.E., Neumann, N.R., Legg, W., and Stansfield, D., 2005, Treatment of *Baylisascaris procyonis* infections in dogs with milbemycin oxime: *Veterinary Parasitology*, v. 129, p. 285–290.
- Boyce, W.M., Branstetter, B.A., and Kazacos, K.R., 1988a, In vitro culture of *Baylisascaris procyonis* and initial analysis of larval excretory-secretory antigens: *Proceedings of the Helminthological Society of Washington*, v. 55, p. 15–18.
- Boyce, W.M., Branstetter, B.A., and Kazacos, K.R., 1988b, Comparative analysis of larval excretory-secretory antigens of *Baylisascaris procyonis*, *Toxocara canis* and *Ascaris suum* by western blotting and enzyme immunoassay: *International Journal for Parasitology*, v. 18, p. 109–113.
- Boyce, W.M., Asai, D.J., Wilder, J.K., and Kazacos, K.R., 1989, Physicochemical characterization and monoclonal and polyclonal antibody recognition of *Baylisascaris procyonis* larval excretory-secretory antigens: *Journal of Parasitology* 75, p. 540–548.
- Brasil, O.F.M., Lewis, H., and Lowder, C.Y., 2006, Migration of *Baylisascaris procyonis* into the vitreous: *British Journal of Ophthalmology*, v. 90, p. 1203–1204.
- Brinch, K.S., 2006, *Baylisascaris procyonis* (vaskebjornens spolorm) hos danske vaskebjorne: *Dansk Veterinærtidsskrift*, v. 89, p. 28–35.
- Brinkman, W.B., Kazacos, K.R., Gavin, P.J., Binns, H.J., Robichaud, J.D., O’Gorman, M., and Shulman, S.T., 2003, Seroprevalence of *Baylisascaris procyonis* (raccoon roundworm) in Chicago area children: *Proceedings of the Annual Meeting of the Pediatric Academic Societies*, Abstract 1872.
- Brown, L.W., and Huff, D., 1983, Human disease due to the raccoon ascarid *Baylisascaris procyonis*: a new cause of eosinophilic meningitis: *Proceedings of the Child Neurology Society*, Abstract 110.
- Campbell, G.A., Hoover, J.P., Russell, W.C., and Breazile, J.E., 1997, Naturally occurring cerebral nematodiasis due to *Baylisascaris* larval migration in two black-and-white ruffed lemurs (*Varecia variegata variegata*) and suspected cases in three emus (*Dromaius novaehollandiae*): *Journal of Zoo and Wildlife Medicine*, v. 28, p. 204–207.
- Carlson, M.S., and Nielsen, S.W., 1984, Jejunal obstruction due to *Baylisascaris procyonis* in a raccoon: *Journal of the American Veterinary Medical Association*, v. 185, p. 1396–1397.
- Casella, A.M.B., Farah, M.E., and Belfort, R., Jr., 1998, Anthelmintic drugs in diffuse unilateral subacute neuroretinitis: *American Journal of Ophthalmology*, v. 125, p. 109–111.

- Centers for Disease Control and Prevention, 2015, Bringing an animal into the United States: accessed September 10, 2015, at <http://www.cdc.gov/importation/bringing-an-animal-into-the-United-States/index.html>.
- Chandler, A.C., 1942, The helminths of raccoons in east Texas: *Journal of Parasitology*, v. 28, p. 255–268.
- Chavez, D.J., LeVan, I.K., Miller, M.W., and Ballweber, L.R., 2012, *Baylisascaris procyonis* in raccoons (*Procyon lotor*) from eastern Colorado, an area of undefined prevalence: *Veterinary Parasitology*, v. 185, p. 330–334.
- Cheney, P., 2005, The danger that lurks in the backyard dirt: *The Globe and Mail*, Globe Toronto, Saturday, October 8, 2005, M1.
- Ching, H.L., Leighton, B.J., and Stephen, C., 2000, Intestinal parasites of raccoons (*Procyon lotor*) from southwest British Columbia: *Canadian Journal of Veterinary Research*, v. 64, p. 107–111.
- Chris, A., 2005, *Baylisascaris*—Canada (Ontario): ProMED-mail 2005; 6 September: 20050907.2660 (<http://www.promedmail.org>).
- Chun, C.S., Kazacos, K.R., Glaser, C., Bardo, D., Dangoudoubiyam, S., and Nash, R., 2009, Global neurological deficits with *Baylisascaris* encephalitis in a previously healthy teenager: *Pediatric Infectious Disease Journal*, v. 28, p. 925–927.
- Church, E.M., Wyand, D.S., and Lein, D.H., 1975, Experimentally induced cerebrospinal nematodiasis in rabbits (*Oryctolagus cuniculus*): *American Journal of Veterinary Research*, v. 36, p. 331–335.
- Cialdini, A.P., de Souza, E.C., and Avila, M.P., 1999, The first South American case of diffuse unilateral subacute neuroretinitis caused by a large nematode: *Archives of Ophthalmology*, v. 117, p. 1431–1432.
- Ciarlini, P., Gutierrez, Y., Gambetti, P., and Cohen, M., 2011, Necrotizing eosinophilic meningoencephalitis: Case 2011–06, 52nd Annual Diagnostic Slide Session, 87th Annual Meeting of the American Association of Neuropathologists, Seattle, Washington, June 23–26, 2011, accessed July 30, 2014, at <http://neuro.pathology.pitt.edu/DSSFiles/DSSCases2011.htm>.
- Clark, G.M., Philip, C.B., and Fadness, L., 1969, Observations on the effect in mice of concurrent infections with migratory *Ascaris columnaris* larvae and certain neurotropic arboviruses: *Folia Parasitologica*, v. 16, p. 67–73.
- Coates, J.W., Siegert, J., Bowes, V.A., and Steer, D.G., 1995, Encephalitic nematodiasis in a Douglas squirrel and a rock dove ascribed to *Baylisascaris procyonis*: *Canadian Veterinary Journal*, v. 36, p. 566–569.
- Cole, R.A., and Shoop, W.L., 1987, Helminths of the raccoon (*Procyon lotor*) in western Kentucky: *Journal of Parasitology*, v. 73, p. 762–768.
- Conboy, G., 1996, Diagnostic parasitology: *Canadian Veterinary Journal*, v. 37, p. 181–182.
- Conboy, G., Stewart, T.A., and Taylor, A., 2010, *Baylisascaris procyonis* infection in raccoons and dogs on Prince Edward Island, Canada: *Proceedings of the American Association of Veterinary Parasitologists*, v. 55, p. 56.
- Conraths, F.J., Bauer, C., Cseke, J., and Laube, H., 1996, Arbeitsplatzbedingte Infektionen des Menschen mit dem Waschbärspulwurm *Baylisascaris procyonis*: *Arbeitsmedizin Sozialmedizin Umweltmedizin*, v. 31, p. 13–17. [In German with English summary.]
- Cooney, T.A., 1989, Environmental contamination with *Baylisascaris procyonis* in an urban park: West Lafayette, Indiana, Purdue University, M.S. Thesis, 125 p.
- Cortez, R., Denny, J.P., Muci-Mendoza, R., Ramirez, G., Fuenmayor, D., and Jaffe, G.J., 2005, Diffuse unilateral subacute neuroretinitis in Venezuela: *Ophthalmology*, v. 112, p. 2110–2114.
- Cottrell, W.O., Heagy, R.L., Johnson, J.B., Marcantuno, R., and Nolan, T.J., 2014, Geographic and temporal prevalence of *Baylisascaris procyonis* in raccoons (*Procyon lotor*) in Pennsylvania, USA: *Journal of Wildlife Diseases*, v. 50, p. 923–927.
- Craig, S.J., Conboy, G.A., and Hanna, P.E., 1995, *Baylisascaris* sp. infection in a guinea pig: *Laboratory Animal Science*, v. 45, p. 312–314.
- Cranfield, M.R., Barker, I.K., Mehren, K.G., and Rapley, W.A., 1984, Canine distemper in wild raccoons (*Procyon lotor*) at the metropolitan Toronto zoo: *Canadian Veterinary Journal*, v. 25, p. 63–66.
- Crosley, C.J., and Kazacos, K.R., 2005, *Baylisascaris* meningo-encephalitis in three infants: Abstract P76, Proceedings of the 34th Annual Meeting of the Child Neurology Society, Los Angeles, California, Sept 28–Oct 1, 2005, *Annals of Neurology*, v. 58 (suppl. 9), p. S114.
- Cunningham, C.K., Kazacos, K.R., McMillan, J.A., Lucas, J.A., McAuley, J.B., Wozniak, E.J., and Weiner, L.B., 1994, Diagnosis and management of *Baylisascaris procyonis* infection in an infant with nonfatal meningoencephalitis: *Clinical Infectious Diseases*, v. 18, p. 868–872.
- Dade, A.W., Williams, J.F., Whitenack, D.L., and Williams, C.S.F., 1975, An epizootic of cerebral nematodiasis in rabbits due to *Ascaris columnaris*: *Laboratory Animal Science*, v. 25, p. 65–69.

- Dade, A.W., Williams, J.F., Trapp, A.L., and Ball, W.H., Jr., 1977, Cerebral nematodiasis in captive nutria: Journal of the American Veterinary Medical Association, v. 171, p. 885–886.
- Dangoudoubiyam, S., and Kazacos, K.R., 2009, Differentiation of larva migrans caused by *Baylisascaris procyonis* and *Toxocara* species by Western blotting: Clinical and Vaccine Immunology, v. 16, p. 1563–1568.
- Dangoudoubiyam, S., Vemulapalli, R., and Kazacos, K.R., 2009, PCR assays for detection of *Baylisascaris procyonis* eggs and larvae: Journal of Parasitology, v. 95, p. 571–577.
- Dangoudoubiyam, S., Vemulapalli, R., Hancock, K., and Kazacos, K.R., 2010, Molecular cloning of an immunogenic protein of *Baylisascaris procyonis* and expression in *Escherichia coli* for use in developing improved serodiagnostic assays: Clinical and Vaccine Immunology, v. 17, p. 1933–1939.
- Dangoudoubiyam, S., Vemulapalli, R., Ndao, M., and Kazacos, K.R., 2011, Recombinant antigen-based enzyme-linked immunosorbent assay for diagnosis of *Baylisascaris procyonis* larva migrans: Clinical and Vaccine Immunology, v. 18, p. 1650–1655.
- Davidson, R.K., Øines, Ø., Hamnes, I.S., and Schulze, J.E., 2013, Illegal wildlife imports more than just animals—*Baylisascaris procyonis* in raccoons (*Procyon lotor*) in Norway: Journal of Wildlife Diseases, v. 49, p. 986–990.
- de Almeida, M.H., 1987, Nuisance furbearer damage control in urban and suburban areas, in Novak, M., Baker, J.A., Obbard, M.E., and Malloch, B., eds., Wild furbearer management and conservation in North America: North Bay, Canada, Ontario Trappers Association, p. 996–1006.
- Deeb, B.J., and DiGiacomo, R.F., 1994, Cerebral larva migrans caused by *Baylisascaris* sp in pet rabbits: Journal of the American Veterinary Medical Association, v. 205, p. 1744–1747.
- Diab, S.S., Uzal, F.A., Giannitti, F., and Shivaprasad, H.L., 2012, Cerebrospinal nematodiasis outbreak in an urban outdoor aviary of cockatiels (*Nymphicus hollandicus*) in southern California: Journal of Veterinary Diagnostic Investigation, v. 24, p. 994–999.
- Dixon, D., Reinhard, G.R., Kazacos, K.R., and Arriaga, C., 1988, Cerebrospinal nematodiasis in prairie dogs from a research facility: Journal of the American Veterinary Medical Association, v. 193, p. 251–253.
- Done, L.B., and Tamura, Y., 2014, A presumptive case of *Baylisascaris procyonis* in a feral green-cheeked Amazon parrot (*Amazona viridigenalis*): Journal of Zoo and Wildlife Medicine, v. 45, p. 157–160.
- Donnelly, J.J., Sakla, A.A., Khatami, M., and Rockey, J.H., 1989, *Baylisascaris procyonis* (Stefanski and Zarnowski, 1951) Ascarididae: Nematoda. II. Third stage larvae, morphogenesis and migratory behaviour: Assiut Veterinary Medical Journal, v. 21, p. 77–85.
- Dubey, J.P., 1982, *Baylisascaris procyonis* and eimerian infections in raccoons: Journal of the American Veterinary Medical Association, v. 181, p. 1292–1294.
- Dubey, J.P., Hamir, A.N., Hanlon, C.A., and Rupprecht, C.E., 1992, Prevalence of *Toxoplasma gondii* infection in raccoons: Journal of the American Veterinary Medical Association, v. 200, p. 534–536.
- Eberhard, M.L., Nace, E.K., Won, K.Y., Punkosdy, G.A., Bishop, H.S., and Johnston, S.P., 2003, *Baylisascaris procyonis* in the metropolitan Atlanta area: Emerging Infectious Diseases, v. 9, p. 1636–1637.
- Ermer, E.M., and Fodge, J.A., 1986, Occurrence of the raccoon roundworm in raccoons in western New York: New York Fish and Game Journal, v. 33, p. 58–61.
- Evans, R.H., 2001, *Baylisascaris procyonis* (Nematoda: Ascaridae) in raccoons (*Procyon lotor*) in Orange County, California: Vector Borne Zoonotic Diseases, v. 1, p. 239–242.
- Evans, R.H., 2002, *Baylisascaris procyonis* (Nematoda: Ascaridae) larva migrans in free-ranging wildlife in Orange County, California: Journal of Parasitology, v. 88, p. 299–301.
- Evans, R.H., and Tangredi, B., 1985, Cerebrospinal nematodiasis in free-ranging birds: Journal of the American Veterinary Medical Association, v. 187, p. 1213–1214.
- Fan, C.K., Holland, C.V., Loxton, K., and Barghouth, U., 2015, Cerebral toxocariasis: Silent progression to neurodegenerative disorders?: Clinical Microbiology Reviews, v. 28, p. 663–686.
- Feigley, H.P., 1992, The ecology of the raccoon in suburban Long Island, N.Y. and its relation to soil contamination with *Baylisascaris procyonis* ova: Syracuse, New York, State University of New York College of Environmental Science and Forestry, Ph.D. Thesis, 139 p.
- Ferris, D.H., Lord, R.D., Jr., Beamer, P.D., and Fritz, T.E., 1960, A new disease in Illinois cottontails: Journal of Wildlife Management, v. 24, p. 179–184.
- Fitzgerald, S.D., White, M.R., and Kazacos, K.R., 1991, Encephalitis in two porcupines due to *Baylisascaris* larval migration: Journal of Veterinary Diagnostic Investigation, v. 3, p. 359–362.

- Fitzpatrick, J.L., Dyer, J.L., Blanton, J.D., Kuzmin, I.V., and Rupprecht, C.E., 2014, Rabies in rodents and lagomorphs in the United States, 1995–2010: Journal of the American Veterinary Medical Association, v. 245, p. 333–337.
- Fleming, W.J., and Caslick, J.W., 1978, Rabies and cerebrospinal nematodiasis in woodchucks (*Marmota monax*) from New York: Cornell Veterinarian, v. 68, p. 391–395.
- Fleming, W.J., Georgi, J.R., and Caslick, J.W., 1979, Parasites of the woodchuck (*Marmota monax*) in central New York: Proceedings of the Helminthological Society of Washington, v. 46, p. 115–127.
- Forrester, D.J., 1992, Parasites and diseases of wild mammals in Florida: Gainesville, University Press of Florida, 480 p.
- Fox, A.S., Kazacos, K.R., Gould, N.S., Heydemann, P.T., Thomas, C., and Boyer, K.M., 1985, Fatal eosinophilic meningoencephalitis and visceral larva migrans caused by the raccoon ascarid *Baylisascaris procyonis*: New England Journal of Medicine, v. 312, p. 1619–1623.
- Franssen, F., Xie, K., Sprong, H., and van der Giessen, J., 2013, Molecular analysis of *Baylisascaris columnaris* revealed mitochondrial and nuclear polymorphisms: Parasites and Vectors, v. 6, p. 124–133.
- Fritz, T.E., Smith, D.E., and Flynn, R.J., 1968, A central nervous system disorder in ground squirrels (*Citellus tridecemlineatus*) associated with visceral larva migrans: Journal of the American Veterinary Medical Association, v. 153, p. 841–844.
- Furuoka, H., Sato, H., Kubo, M., Owaki, S., Kobayashi, Y., Matsui, T., and Kamiya, H., 2003, Neuropathological observation of rabbits (*Oryctolagus cuniculus*) affected with raccoon roundworm (*Baylisascaris procyonis*) larva migrans in Japan: Journal of Veterinary Medical Science, v. 65, p. 695–699.
- García, J.T., García, F.J., Alda, F., González, J.L., Aramburu, M.J., Cortés, Y., Prieto, B., Pliego, B., Pérez, M., Herrera, J., and García-Román, L., 2012, Recent invasion and status of the raccoon (*Procyon lotor*) in Spain: Biological Invasions, v. 14, p. 1305–1310.
- Garlick, D.S., Marcus, L.C., Pokras, M., and Schelling, S.H., 1996, *Baylisascaris* larva migrans in a spider monkey (*Ateles* sp.): Journal of Medical Primatology, v. 25, p. 133–136.
- Garrison, R.D., 1996, Evaluation of anthelmintic and corticosteroid treatment in protecting mice (*Mus musculus*) from neural larva migrans due to *Baylisascaris procyonis*: West Lafayette, Indiana, Purdue University, M.S. Thesis, 102 p.
- Garrison, R.D., and Kazacos, K.R., 1994, Effects of freezing on the development and infectivity of *Baylisascaris procyonis* eggs: Proceedings of the American Association of Veterinary Parasitologists, v. 39, p. 68.
- Gass, J.D.M., 1997, Inflammatory diseases of the retina and choroid, in Stereoscopic atlas of macular diseases: diagnosis and treatment, 4th ed.: St. Louis, Missouri, Mosby-Year Book Inc., p. 622–628.
- Gass, J.D.M., and Braunstein, R.A., 1983, Further observations concerning the diffuse unilateral subacute neuroretinitis syndrome: Archives of Ophthalmology, v. 101, p. 1689–1697.
- Gass, J.D.M., Gilbert, W.R., Jr., Guerry, R.K., and Scelfo, R., 1978, Diffuse unilateral subacute neuroretinitis: Ophthalmology, v. 85, p. 521–545.
- Gass, J.D.M., Callanan, D.G., and Bowman, C.B., 1992, Oral therapy in diffuse unilateral subacute neuroretinitis: Archives of Ophthalmology, v. 110, p. 675–680.
- Gatcombe, R.R., Narayanan, J., Dangoudoubiyam, S., Kazacos, K.R., and Hill, V., 2010, Evaluation of a molecular beacon real-time PCR assay for detection of *Baylisascaris procyonis* in different soil types and water samples: Parasitology Research, v. 106, p. 499–504.
- Gavin, P.J., Kazacos, K.R., and Shulman, S.T., 2005, Baylisascariasis: Clinical Microbiology Reviews, v. 18, p. 703–718.
- Gavin, P.J., Kazacos, K.R., Tan, T.Q., Brinkman, W.B., Byrd, S.E., Davis, A.T., Mets, M.B., and Shulman, S.T., 2002, Neural larva migrans caused by the raccoon roundworm *Baylisascaris procyonis*: Pediatric Infectious Disease Journal, v. 21, p. 971–975.
- Gehrt, S.D., 2003, Raccoons (*Procyon lotor*) and allies, in Feldhamer, G.A., Thompson, B.C., and Chapman, J.A., eds., Wild mammals of North America: Biology, management, and conservation, 2nd ed: Baltimore, Maryland, Johns Hopkins University Press, p. 611–634.
- Geptner, V.G., and Naumov, N.P., 1967, Mammals of USSR, Vol. 2: Moscow, Visaja skola. [In Russian.]
- Gey, A.B., 1998, Synopsis der Parasitenfauna des Waschbären (*Procyon lotor*) unter Berücksichtigung von Befunden aus Hessen: Giesen, Germany, Justus Liebig Universität, Dissertation, Fachbereich Veterinärmedizin, 203 p. [In German.]
- Goldberg, M.A., Kazacos, K.R., Boyce, W.M., Ai, E., and Katz, B., 1993, Diffuse unilateral subacute neuroretinitis. Morphometric, serologic, and epidemiologic support for *Baylisascaris* as a causative agent: Ophthalmology, v. 100, p. 1695–1701.

- Goldberg, N., and Bhatnagar, P., 2012, Letter to the Editor, Diffuse unilateral subacute neuroretinitis (DUSN): Ocular Immunology & Inflammation, v. 20, p. 139–142.
- Goldman, E.A., 1950, Raccoons of North and Middle America: U.S. Fish and Wildlife Service, North American Fauna, v. 60, 158 p.
- Gozalo, A.S., Cheng, L.I., Maximova, O., St. Claire, M., Montali, R.J., Ward, J.M., Elkins, W.R., and Kazacos, K.R., 2008, Visceral and neural larva migrans in Rhesus macaques: Journal of the American Association for Laboratory Animal Science, v. 47, p. 64–67.
- Greve, J.H., 1985, Raccoon ascarids pose public health threat: Iowa State University Veterinarian, v. 47, p. 13–14.
- Greve, J.H., and O'Brien, S.E., 1989, Adult *Baylisascaris* infections in two dogs: Companion Animal Practice, v. 19, p. 41–43.
- Habermann, R.T., Herman, C.M., and Williams, F.P., Jr., 1958, Distemper in raccoons and foxes suspected of having rabies: Journal of the American Veterinary Medical Association, v. 132, p. 31–35.
- Haider, S., Khairnar, K., Martin, D.S., Yang, J., Ralevski, F., Kazacos, K.R., and Pillai, D.R., 2012, Possible pet-associated baylisascariasis in child, Canada: Emerging Infectious Diseases, v. 18, p. 347–349.
- Hajek, J., Yau, Y., Kertes, P., Soman, T., Laughlin, S., Kanani, R., Kazacos, K., Dangoudoubiyam, S., and Opavsky, M.A., 2009, A child with raccoon roundworm meningoencephalitis: A pathogen emerging in your own backyard?: Canadian Journal of Infectious Diseases and Medical Microbiology, v. 20, p. e177–e180.
- Hamann, K.J., Kephart, G.M., Kazacos, K.R., and Gleich, G.J., 1989, Immunofluorescent localization of eosinophil granule major basic protein in fatal human cases of *Baylisascaris procyonis* infection: American Journal of Tropical Medicine and Hygiene, v. 40, p. 291–297.
- Hancock, K., Zajac, A.M., Elvinger, F., and Lindsay, D.S., 2002, Survey of raccoons (*Procyon lotor*) in northern Virginia for zoonotic parasites: Proceedings of the American Association of Veterinary Parasitologists, v. 47, p. 45.
- Hanley, C.S., Simmons, H.A., Wallace, R.S., and Clyde, V.L., 2006, Visceral and presumptive neural baylisascariasis in an orangutan (*Pongo pygmaeus*): Journal of Zoo and Wildlife Medicine, v. 37, p. 553–557.
- Harkema, R., and Miller, G.C., 1962, Helminths of *Procyon lotor solutus* from Cape Island, South Carolina: Journal of Parasitology, v. 48, p. 333–335.
- Harkema, R., and Miller, G.C., 1964, Helminth parasites of the raccoon, *Procyon lotor*, in the southeastern United States: Journal of Parasitology, v. 50, p. 60–66.
- Helfer, D.H., and Dickinson, E.O., 1976, Parasitic encephalitis in pigeons: Avian Diseases, v. 20, p. 209–210.
- Herman, C.M., 1939, Parasites obtained from animals in the collection of the New York Zoological Park during 1938: Zoologica (New York), v. 24, p. 481–485.
- Hernandez, S.M., Galbreath, B., Riddle, D.F., Moore, A.P., Palamar, M.B., Levy, M.G., DePerno, C.S., Correa, M.T., and Yabsley, M.J., 2013, *Baylisascaris procyonis* in raccoons (*Procyon lotor*) from North Carolina and current status of the parasite in the USA: Parasitology Research, v. 112, no. 2, p. 693–698.
- Hill, R.E., Jr., Zimmerman, J.J., Greve, J.H., and Beran, G.W., 1991, Use of ivermectin against several nematodes in naturally infected raccoons (*Procyon lotor*): Journal of Zoo and Wildlife Medicine, v. 22, p. 417–420.
- Hirsch, B.T., Prange, S., Hauver, S.A., and Gehrt, S.D., 2014, Patterns of latrine use by raccoons (*Procyon lotor*) and implications for *Baylisascaris procyonis* transmission: Journal of Wildlife Diseases, v. 50, p. 243–249.
- Hoberg, E.P., and McGee, S.G., 1982, Helminth parasitism in raccoons, *Procyon lotor hirtus* Nelson and Goldman, in Saskatchewan: Canadian Journal of Zoology, v. 60, p. 53–57.
- Hoffman, C.O., and Gottschang, J.L., 1977, Numbers, distribution, and movements of a raccoon population in a suburban residential community: Journal of Mammalogy, v. 58, p. 623–636.
- Hoffmann, U., Voight, S., and Andreas, U., 2002, Raccoons take the offensive. A current assessment, in Kowarik, I., and Starfinger, U., eds., Biologische Invasionen. Herausforderung zum Handeln?: Neobiota, v. 1, p. 191–192.
- Hoffmeister, B., Glaeser, S., Flick, H., Pornschlegel, S., Suttrop, N., and Bergmann, F., 2007, Cerebral toxocarosis after consumption of raw duck liver: American Journal of Tropical Medicine and Hygiene, v. 76, p. 600–602.
- Huff, D.S., Neafie, R.C., Binder, M.J., De León, G.A., Brown, L.W., and Kazacos, K.R., 1984, Case 4. The first fatal *Baylisascaris* infection in humans: An infant with eosinophilic meningoencephalitis: Pediatric Pathology, v. 2, p. 345–352.
- Hung, T., Neafie, R.C., and Mackenzie, I.R.A., 2012, *Baylisascaris procyonis* infection in elderly person, British Columbia, Canada: Emerging Infectious Diseases, v. 18, p. 341–342.
- Huntress, S.L., and Spraker, T., 1985, *Baylisascaris* infection in the marmoset: Proceedings of the American Association of Zoo Veterinarians, p. 78.

- Ikedo, T., Asano, M., Matoba, Y., and Abe, G., 2004, Present status of invasive alien raccoon and its impact in Japan: Global Environmental Research, v. 8, p. 125–131.
- Ingle, M.E., Dunbar, S.G., Gathany, M.A., Vasser, M.M., Bartsch, J.L., Guffey, K.R., Knox, C.J., Nolan, A.N., Rowlands, C.E., and Trigg, E.C., 2014, Predicting *Baylisascaris procyonis* roundworm prevalence, presence and abundance in raccoons (*Procyon lotor*) of southwestern Ohio using landscape features: International Journal for Parasitology: Parasites and Wildlife, v. 3, p. 113–117.
- Jacobson, H.A., Scanlon, P.F., Nettles, V.F., and Davidson, W.R., 1976, Epizootiology of an outbreak of cerebrospinal nematodiasis in cottontail rabbits and woodchucks: Journal of Wildlife Diseases, v. 12, p. 357–360.
- Jacobson, J.E., Kazacos, K.R., and Montague, F.H., Jr., 1982, Prevalence of eggs of *Baylisascaris procyonis* (Nematoda:Ascaroidea) in raccoon scats from an urban and a rural community: Journal of Wildlife Diseases, v. 18, p. 461–464.
- Jardine, C.M., Pearl, D.L., Puskas, K., Campbell, D.G., Shirose, L., and Peregrine, A.S., 2014, The impact of land use, season, age, and sex on the prevalence and intensity of *Baylisascaris procyonis* infections in raccoons (*Procyon lotor*) from Ontario, Canada: Journal of Wildlife Diseases, v. 50, p. 784–791.
- Jimenez Martinez, M.A., Cano, E.V., and Rois, J.L., 2015, *Baylisascaris procyonis* larva migrants in two white-headed lemurs (*Eulemur albifrons*) in Spain and response to treatment derived from a human pediatric protocol: Veterinary Parasitology, v. 210, p. 246–249.
- Johnson, S.A., 1970, Biology of the raccoon (*Procyon lotor varius*), Nelson and Goldman in Alabama: Auburn, Alabama, Auburn University Agricultural Experiment Station Bulletin 402, 148 p.
- Jones, E.J., and McGinnes, B.S., 1983, Distribution of adult *Baylisascaris procyonis* in raccoons from Virginia: Journal of Parasitology, v. 69, p. 653.
- Jordan, H.E., and Hayes, F.A., 1959, Gastrointestinal helminths of raccoons (*Procyon lotor*) from Ossabaw Island, Georgia: Journal of Parasitology, v. 45, p. 249–252.
- Kahn, L.H., 2006, Confronting zoonoses, linking human and veterinary medicine: Emerging Infectious Diseases, v. 12, p. 556–561.
- Kahn, L.H., Kaplan, B., and Steele, J.H., 2007, Confronting zoonoses through closer collaboration between medicine and veterinary medicine (as ‘one medicine’): Veterinaria Italiana, v. 43, p. 5–19.
- Kawanaka, M., Sakamoto, K., and Sugiyama, H., 2001, Raccoon and raccoon roundworm (*Baylisascaris procyonis*) surveillance in Japan: Clinical Parasitology, v. 12, p. 121–125. [In Japanese.]
- Kawanaka, M., Sakamoto, K., Sugiyama, H., and Morishima, Y., 2002, Detection and elimination of *Baylisascaris procyonis* eggs at zoological gardens exhibiting raccoons in Japan, 2000: Infectious Agents Surveillance Report, v. 23, p. 202–203. [In Japanese.]
- Kazacos, E.A., and Kazacos, K.R., 1988, Pathogenesis and pathology of experimental baylisascariasis in ferrets: Proceedings of the American Society of Parasitologists, v. 63, p. 60.
- Kazacos, K.R., 1981, Animal and public health implications of the nematode genus *Baylisascaris*: Proceedings of the American Association of Veterinary Parasitologists, v. 26, p. 21.
- Kazacos, K.R., 1982, Contaminative ability of *Baylisascaris procyonis* infected raccoons in an outbreak of cerebrospinal nematodiasis: Proceedings of the Helminthological Society of Washington, v. 49, p. 155–157.
- Kazacos, K.R., 1983a, Raccoon roundworms (*Baylisascaris procyonis*). A cause of animal and human disease: West Lafayette, In., Purdue University Agricultural Experiment Station Bulletin 422, 25 p.
- Kazacos, K.R., 1983b, Life cycle studies on *Baylisascaris procyonis* in raccoons: Proceedings of the Conference of Research Workers in Animal Diseases, v. 64, p. 24.
- Kazacos, K.R., 1983c, Improved method for recovering ascarid and other helminth eggs from soil associated with epizootics and during survey studies: American Journal of Veterinary Research, v. 44, p. 896–900.
- Kazacos, K.R., 1984, *Baylisascaris* infection of human beings: West Lafayette, Indiana, Letter to state and territorial public health laboratory directors, October 10, 1984.
- Kazacos, K.R., 1986, Raccoon ascarids as a cause of larva migrants: Parasitology Today, v. 2, p. 253–255.
- Kazacos, K.R., 1991, Visceral and ocular larva migrants: Seminars in Veterinary Medicine and Surgery (Small Animal), v. 6, p. 227–235.
- Kazacos, K.R., 1995, Baylisascariasis, in Farris, R., Mahlow, J., Newman, E., Nix, B., eds., Health Hazards in Veterinary Practice, 3rd ed.: Austin, Texas Department of Health, p. 13–14.

- Kazacos, K.R., 1996a, *Baylisascaris procyonis* and other helminth larvae as causes of ocular larva migrans and DUSN: Proceedings of the International Society of Ophthalmic Pathology and the American Association of Ophthalmic Pathology, Chicago, p. 20.
- Kazacos, K.R., 1996b, Baylisascariasis, in Rudolph, A.M., Hoffman, J.I.E., and Rudolph, C.D., eds., Rudolph's pediatrics, 20th ed.: Stamford, Connecticut, Appleton & Lange, p. 716–717.
- Kazacos, K.R., 1997, Visceral, ocular, and neural larva migrans, in Connor, D.H., Chandler, F.W., Schwartz, D.A., Manz, H.J., and Lack, E.E., eds., Pathology of infectious diseases, vol. II: Stamford, Connecticut, Appleton & Lange, p. 1459–1473.
- Kazacos, K.R., 2000, Protecting children from helminthic zoonoses: Contemporary Pediatrics, v. 17 (suppl.), p. 1–24.
- Kazacos, K.R., 2001, *Baylisascaris* and related species, in Samuel, W.M., Pybus, M.J., and Kocan, A.A., eds., Parasitic diseases of wild mammals, 2nd ed.: Ames, Iowa State University Press, p. 301–341.
- Kazacos, K.R., 2006, Unusual fecal parasite in a dog: NAVC Clinician's Brief, v. 4, p. 37–39.
- Kazacos, K.R., Appel, G.O., and Thacker, H.L., 1981, Cerebrospinal nematodiasis in a woodchuck suspected of having rabies: Journal of the American Veterinary Medical Association, v. 179, p. 1102–1104.
- Kazacos, K.R., and Boyce, W.M., 1989, *Baylisascaris* larva migrans: Journal of the American Veterinary Medical Association, v. 195, p. 894–903. Addendum, 1995, in Zoonosis updates from the Journal of the American Veterinary Medical Association, 2nd ed.: Schaumburg, Illinois, American Veterinary Medical Association, p. 29–30.
- Kazacos, K.R., Fitzgerald, S.D., and Reed, W.M., 1991, *Baylisascaris procyonis* as a cause of cerebrospinal nematodiasis in ratites: Journal of Zoo and Wildlife Medicine, v. 22, p. 460–465.
- Kazacos, K.R., Gavin, P.J., Shulman, S.T., Tan, T.Q., Gerber, S.I., Kennedy, W.A., Murray, W.J., and Mascola, L., 2002, Raccoon roundworm encephalitis—Chicago, Illinois, and Los Angeles, California: Morbidity and Mortality Weekly Report, v. 50, p. 1153–1155.
- Kazacos, K.R., Jelicks, L.A., and Tanowitz, H.B., 2013, *Baylisascaris* larva migrans, in Garcia, H.H., Tanowitz, H.B., and Del Brutto, O.H., eds., Handbook of clinical neurology, Vol. 114 (3rd series), Neuroparasitology and tropical neurology: Amsterdam, Elsevier B.V., p. 251–262.
- Kazacos, K.R., and Kazacos, E.A., 1984, Experimental infection of domestic swine with *Baylisascaris procyonis* from raccoons: American Journal of Veterinary Research, v. 45, p. 1114–1121.
- Kazacos, K.R., and Kazacos, E.A., 1988, Diagnostic exercise: Neuromuscular condition in rabbits: Laboratory Animal Science, v. 38, p. 187–189.
- Kazacos, K.R., Kazacos, E.A., Render, J.A., and Thacker, H.L., 1982, Cerebrospinal nematodiasis and visceral larva migrans in an Australian (Latham's) brush turkey: Journal of the American Veterinary Medical Association, v. 181, p. 1295–1298.
- Kazacos, K.R., Kazacos, E.A., and Vestre, W.A., 1984, Experimental ocular larva migrans in mice, hamsters, gray squirrels and woodchucks infected with *Baylisascaris procyonis*: Proceedings of the American Association of Veterinary Parasitologists, v. 29, p. 27–28.
- Kazacos, K.R., Kilbane, T.P., Zimmerman, K.D., Chavez-Lindell, T., Parman, B., Lane, T., Carpenter, L.R., Green, A.L., Mann, P.M., Murphy, T.W., Bertucci, B., Gray, A.C., Goldsmith, T.L., Cunningham, M., Stanek, D.R., Blackmore, C., Yabsley, M.J., Montgomery, S.P., and Bosserman, E., 2011, Raccoon roundworms in pet kinkajous—Three states, 1999 and 2010: Morbidity and Mortality Weekly Report, v. 60, p. 302–305.
- Kazacos, K.R., Raymond, L.A., Kazacos, E.A., and Vestre, W.A., 1985, The raccoon ascarid. A probable cause of human ocular larva migrans: Ophthalmology, v. 92, p. 1735–1743.
- Kazacos, K.R., Reed, W.M., Kazacos, E.A., and Thacker, H.L., 1983, Fatal cerebrospinal disease caused by *Baylisascaris procyonis* in domestic rabbits: Journal of the American Veterinary Medical Association, v. 183, p. 967–971.
- Kazacos, K.R., Reed, W.M., and Thacker, H.L., 1986, Cerebrospinal nematodiasis in pheasants: Journal of the American Veterinary Medical Association, v. 189, p. 1353–1354.
- Kazacos, K.R., and Turek, J.J., 1983, Scanning electron microscopy of the eggs of *Baylisascaris procyonis*, *B. transfuga*, and *Parascaris equorum*, and their comparison with *Toxocara canis* and *Ascaris suum*: Proceedings of the Helminthological Society of Washington, v. 50, p. 36–42.
- Kazacos, K.R., Vestre, W.A., and Kazacos, E.A., 1984, Raccoon ascarid larvae (*Baylisascaris procyonis*) as a cause of ocular larva migrans: Investigative Ophthalmology and Visual Science, v. 25, p. 1177–1183.
- Kazacos, K.R., Vestre, W.A., Kazacos, E.A., and Raymond, L.A., 1984, Diffuse unilateral subacute neuroretinitis syndrome: Probable cause: Archives of Ophthalmology, v. 102, p. 967–968.

- Kazacos, K.R., Winterfield, R.W., and Thacker, H.L., 1982, Etiology and epidemiology of verminous encephalitis in an emu: *Avian Diseases*, v. 26, p. 389–391.
- Kazacos, K.R., and Wirtz, W.L., 1983, Experimental cerebrospinal nematodiasis due to *Baylisascaris procyonis* in chickens: *Avian Diseases*, v. 27, p. 55–65.
- Kazacos, K.R., Wirtz, W.L., Burger, P.P., and Christmas, C.S., 1981, Raccoon ascarid larvae as a cause of fatal central nervous system disease in subhuman primates: *Journal of the American Veterinary Medical Association*, v. 179, p. 1089–1094.
- Kellner, K.F., Page, L.K., Downey, M., and McCord, S.E., 2012, Effects of urbanization on prevalence of *Baylisascaris procyonis* in intermediate host populations: *Journal of Wildlife Diseases*, v. 48, p. 1083–1087.
- Kelly, W.R., and Innes, J.R.M., 1966, Cerebrospinal nematodiasis with focal encephalomalacia as a cause of paralysis of beavers (*Castor canadensis*) in the Dublin Zoological Gardens: *British Veterinary Journal*, v. 122, p. 285–287.
- Kelly, T.G., Madhavan, V.L., Peters, J.M., Kazacos, K.R., and Silvera, V.M., 2012, Spinal cord involvement in a child with raccoon roundworm (*Baylisascaris procyonis*) meningoencephalitis: *Pediatric Radiology*, v. 42, p. 369–373.
- Kelly, T.G., Silvera, V.M., Madhavan, V.L., Bastos, M.D., Kazacos, K.R., Husson, R.N., and Dangoudoubiyam, S., 2009, Case report: Spinal cord involvement in an infant with raccoon roundworm (*Baylisascaris procyonis*) encephalitis: *Proceedings of the 47th Annual Meeting of the American Society of Neuroradiology*, Vancouver British Columbia, May 21, 2009, Paper 436.
- Kerr, C.L., Henke, S.E., and Pence, D.B., 1997, Baylisascariasis in raccoons from southern coastal Texas: *Journal of Wildlife Diseases*, v. 33, p. 653–655.
- Kidder, J.D., 1990, Density and distribution of an urban/suburban raccoon population and the prevalence of patent *Baylisascaris procyonis* infection: Ithaca, New York, Cornell University, M.S. Thesis, 81 p.
- Kidder, J.D., Wade, S.E., Richmond, M.E., and Schwager, S.J., 1989, Prevalence of patent *Baylisascaris procyonis* infection in raccoons (*Procyon lotor*) in Ithaca, New York: *Journal of Parasitology*, v. 75, p. 870–874.
- Kimball, V.P., Young, D., Keith, R., Kazacos, K.R., and Sakanari, J., 2003, Occurrence of *Baylisascaris procyonis* in Marin, Sonoma, and Alameda counties in northern California: *California Fish and Game*, v. 89, p. 46–50.
- Koch, F., and Rapp, J., 1981, Zerebrale Nematodiasis bei Sumpfbibern (*Myocastor coypus*)—verursacht durch Larven von *Baylisascaris* (Nematoda): *Berliner und Münchener Tierärztliche Wochenschrift*, v. 94, p. 111–114. [In German.]
- Kresta, A.E., Henke, S.E., and Pence, D.B., 2009, Gastrointestinal helminths in raccoons in Texas: *Journal of Wildlife Diseases*, v. 45, p. 1–13.
- Kresta, A.E., Henke, S.E., and Pence, D.B., 2010, *Baylisascaris procyonis* in raccoons in Texas and its relationship to habitat characteristics: *Journal of Wildlife Diseases*, v. 46, p. 843–853.
- Küchle, M., Knorr, H.L.J., Medenblik-Frysch, S., Weber, A., Bauer, C., and Naumann, G.O.H., 1993, Diffuse unilateral subacute neuroretinitis syndrome in a German most likely caused by the raccoon roundworm, *Baylisascaris procyonis*: *Graefe's Archive for Clinical and Experimental Ophthalmology*, v. 231, p. 48–51.
- Kwiecien, J.M., Smith, D.A., Key, D.W., Swinton, J., and Smith-Maxie, L., 1993, Encephalitis attributed to larval migration of *Baylisascaris* species in emus: *Canadian Veterinary Journal*, v. 34, p. 176–178.
- Larson, D.J., and Greve, J.H., 1983, Encephalitis caused by *Baylisascaris* migration in a silver fox: *Journal of the American Veterinary Medical Association*, v. 183, p. 1274–1275.
- Larson, O.R., and Scharf, W.C., 1975, New helminth records from Minnesota mammals: *Proceedings of the Helminthological Society of Washington*, v. 42, p. 174–175.
- Lee, A.C.Y., Schantz, P.M., Kazacos, K.R., Montgomery, S.P., and Bowman, D.D., 2010, Epidemiologic and zoonotic aspects of ascarid infections in dogs and cats: *Trends in Parasitology*, v. 26, p. 155–161.
- Leigh, W.H., 1940, Preliminary studies on parasites of upland game birds and fur-bearing mammals in Illinois: *Bulletin of the Illinois Natural History Survey*, v. 21, p. 185–194.
- Lennox, A.M., Hanika, C., Popielarczyk, M.M., and Kazacos, K.R., 2015, Fatal *Baylisascaris procyonis* infection in a household psittacine flock: *Proceedings of the Association of Exotic Mammal Veterinarians Annual Conference*, San Antonio, Texas, v. 14, Session #114.
- Lewis, R.A., 1985, Discussion (of The raccoon ascarid. A probable cause of human ocular larva migrans): *Ophthalmology*, v. 92, p. 1743–1744.
- Lindquist, W.D., 1978, *Baylisascaris procyonis* for testing anthelmintics against migratory ascarids: *American Journal of Veterinary Research*, v. 39, p. 1868–1869.

- Liu, G., Fennelly, G., Kazacos, K.R., Grose, C., Dobroszycki, J., Saffra, N., Coyle, C.M., Weiss, L.M., Szlechter, M.M., and Tanowitz, H.B., 2015, Case report: *Baylisascaris procyonis* and *Herpes simplex Virus 2* co-infection presenting as ocular larva migrans with granuloma formation in a child: American Journal of Tropical Medicine and Hygiene, v. 93, p. 612–614.
- LoGiudice, K., 1995, Control of *Baylisascaris procyonis* (Nematoda) in raccoons (*Procyon lotor*) through the use of anthelmintic baits: A potential method for reducing mortality in the Allegheny woodrat (*Neotoma floridana magister*): New Brunswick, New Jersey, Rutgers University, M.S. Thesis, 78 p.
- LoGiudice, K., 2001, Latrine foraging strategies of two small mammals: Implications for the transmission of *Baylisascaris procyonis*: American Midland Naturalist, v. 146, p. 369–378.
- LoGiudice, K., 2003, Trophically transmitted parasites and the conservation of small populations: Raccoon roundworm and the imperiled Allegheny woodrat: Conservation Biology, v. 17, p. 258–266.
- LoGiudice, K., 2006, Toward a synthetic view of extinction: A history lesson from a North American rodent: BioScience, v. 56, p. 687–693.
- Long, D.B., Campbell, T.A., and Henke, S.E., 2006, *Baylisascaris procyonis* (Nematoda: Ascaridoidea) in raccoons (*Procyon lotor*) from Duval County, Texas: Texas Journal of Science, v. 58, p. 281–285.
- Loretti, A.P., Dangoudoubiyam, S., Koobs, J., Gai, J.J., and Kazacos, K.R., 2008, Cases of cerebral nematodiasis in canaries and emus due to *Baylisascaris procyonis* larval migration (neural larva migrans) diagnosed in the State of California, year 2007: Proceedings of the American Association of Veterinary Laboratory Diagnosticians, v. 51, p. 103.
- Lotze, J-H., and Anderson, S., 1979, *Procyon lotor*: Mammalian Species, v. 119, p. 1–8.
- Lutz, W., 1984, Die Verbreitung des Waschbären im mitteleuropäischen Raum: Zeitschrift für Jagdwissenschaft, v. 30, p. 218–228. [In German.]
- Lutz, W., 1996, The introduced raccoon *Procyon lotor* population in Germany: Wildlife Biology, v. 2, p. 228.
- Lux, E., and Priemer, J., 1995, Zur Parasitierung wildlebender Waschbären unter dem Aspekt ihrer nordamerikanischen: Verhandlungsbericht Erkrankungen der Zootiere, v. 37, p. 429–434. [In German.]
- Lyons, E.T., Swerczek, T.W., and Tolliver, S.C., 2001, Central nervous system disorder in a woodchuck (*Marmota monax*) in central Kentucky caused by a nematode in the genus *Baylisascaris*: Journal of the Kentucky Academy of Science, v. 62, p. 142–144.
- Mackay, A., Robitaille, J., Messier, S., and Villeneuve, A., 1995, *Baylisascaris* chez le raton laveur au Québec: possibilité de zoonose: Le Médecin Vétérinaire du Québec, v. 25, p. 102–105. [In French.]
- Matoba, Y., Yamada, D., Asano, M., Oku, Y., Kitaura, K., Yagi, K., Tenora, F., and Asakawa, M., 2006, Parasitic helminths from feral raccoons (*Procyon lotor*) in Japan: Helminthologia, v. 43, p. 139–146.
- Matoff, K., and Komandarev, S., 1965, Comparative studies on the migration of the larvae of *Toxascaris leonina* and *Toxascaris transfuga*: Zeitschrift für Parasitenkunde, v. 25, p. 538–555.
- McCleery, R.A., Foster, G.W., Lopez, R.R., Peterson, M.J., Forrester, D.J., and Silvy, N.J., 2005, Survey of raccoons on Key Largo, Florida, USA, for *Baylisascaris procyonis*: Journal of Wildlife Diseases, v. 41, p. 250–252.
- McClure, G.W., 1933, Nematode parasites of mammals. From specimens collected in the New York Zoological Park, 1931: Zoologica (New York), v. 15, p. 29–47.
- McFadden, K.W., Wade, S.E., Dubovi, E.J., and Gompper, M.E., 2005, A serological and fecal parasitologic survey of the critically endangered pygmy raccoon (*Procyon pygmaeus*): Journal of Wildlife Diseases, v. 41, p. 615–617.
- McGowan, E.M., 1993, Experimental release and fate study of the Allegheny woodrat (*Neotoma magister*): Albany, New York Federal Aid Project W-166-E; E-1, Job No. VIII-7, New York State Department of Environmental Conservation, 15 p.
- McNeil, C.W., and Krogdsale, J.T., 1953, Parasites of raccoons in southwest Washington: Journal of Mammalogy, v. 34, p. 123–124.
- Medway, W., Skand, D.L., and Sarver, C.F., 1989, Neurologic signs in American porcupines (*Erethizon dorsatum*) infected with *Baylisascaris* and *Toxoplasma*: Journal of Zoo and Wildlife Medicine, v. 20, p. 207–211.
- Mehta, P., Boyd, Z., and Cully, B., 2010, Raccoon roundworm encephalitis: Pediatric Radiology, v. 40, p. 1834–1836.
- Mets, M.B., Noble, A.G., Basti, S., Gavin, P., Davis, A.T., Shulman, S.T., and Kazacos, K.R., 2003, Eye findings of diffuse unilateral subacute neuroretinitis and multiple choroidal infiltrates associated with neural larva migrans due to *Baylisascaris procyonis*: American Journal of Ophthalmology, v. 135, p. 888–890.

- Mitchell, M.A., Hungerford, L.L., Nixon, C., Sullivan, J., Esker, T., and Koerkenmeier, R., 1998, Prevalence patterns of patent *Baylisascaris procyonis* infections in raccoons (*Procyon lotor*) in west-central Illinois: Proceedings of the American Association of Zoo Veterinarians and American Association of Wildlife Veterinarians Joint Conference, p. 230–233.
- Miyashita, M., 1993, Prevalence of *Baylisascaris procyonis* in raccoons in Japan and experimental infections of the worm to laboratory animals: Seikatsu Eisei (Journal of Urban Living and Health Association), v. 37, p. 137–151. [In Japanese with English summary.]
- Moertel, C.L., Kazacos, K.R., Butterfield, J.H., Kita, H., Waterson, J., and Gleich, G.J., 2001, Eosinophil-associated inflammation and elaboration of eosinophil-derived proteins in 2 children with raccoon roundworm (*Baylisascaris procyonis*) encephalitis: Pediatrics, v. 108, p. e93–e99, accessed July 30, 2014, at <http://www.pediatrics.org/cgi/content/full/108/5/e93>.
- Moore, B.E., 2009, A case of cerebral baylisascariasis: Neuropathology Blog, September 28, 2009, accessed July 30, 2014, at <http://neuropathologyblog.blogspot.com/2009/09/case-of-cerebral-baylisascariasis.html>.
- Moore, L., Ash, L., Sorvillo, F., and Berlin, O.G.W., 2004, *Baylisascaris procyonis* in California: Emerging Infectious Diseases, v. 10, p. 1693–1694.
- Morgan, B.B., and Waller, E.F., 1940, Severe parasitism in a raccoon, (*Procyon lotor lotor* Linnaeus): Transactions of the American Microscopical Society, v. 59, p. 523–527.
- Müller-Using, D., 1959, Die Ausbreitung des Waschbären in Westdeutschland: Z. Jagdwiss, v. 5, p. 108–109. [In German.]
- Murray, M., Nelson, G., and Smith, M., 2005, Raccoon roundworm (*Baylisascaris procyonis*) survey: Reno, Nevada, Washoe County District Health Department Vector-Borne Diseases and Nevada Department of Agriculture Animal Disease and Food Safety Laboratory, accessed September 10, 2014, at https://www.washoecounty.us/health/programs-and-services/vector-borne-diseases/surveillance_activities/raccoon-roundworm-survey.php
- Murray, W.J., 2004, Raccoon roundworm infection (Baylisascariasis): A zoonosis of pediatric and public health concern, in Scheld, W.M., Murray, B.E., and Hughes, J.M., eds., Emerging Infections 6: Washington, D.C., ASM Press, p. 159–175.
- Murray, W.J., and Kazacos, K.R., 2004, Raccoon roundworm encephalitis: Clinical Infectious Diseases, v. 39, p. 1484–1492.
- Myers, R.K., Monroe, W.E., and Greve, J.H., 1983, Cerebrospinal nematodiasis in a cockatiel: Journal of the American Veterinary Medical Association, v. 183, p. 1089–1090.
- Nadler, S.A., and Hudspeth, D.S.S., 2000, Phylogeny of the Ascaridoidea (Nematoda: Ascaridida) based on three genes and morphology: Hypotheses of structural and sequence evolution: Journal of Parasitology, v. 86, p. 380–393.
- Nadler, S., Bieberich, A., Pagan, C., Naem, S., and Richardson, D., 2010, Evolutionary genetics and geographic variation of *Baylisascaris* species in North America: Proceedings of the American Society of Parasitologists, v. 85, p. 84.
- Nelson, G.S., 1983, Teaching medical parasitology, in Warren, K.S. and Bowers, J.Z., eds., Parasitology—a global perspective: New York, New York, Springer-Verlag, p. 158–168.
- Nettles, V.F., Davidson, W.R., Fisk, S.K., and Jacobson, H.A., 1975, An epizootic of cerebrospinal nematodiasis in cottontail rabbits: Journal of the American Veterinary Medical Association, v. 167, p. 600–602.
- Nichols, R.L., 1956, The etiology of visceral larva migrans. I. Diagnostic morphology of infective second-stage *Toxocara* larvae: Journal of Parasitology, v. 42, p. 349–362.
- Noce, S.M., Ayebo, A., Kazacos, K., Humphreys, J., and Breneman, W.M., 2007, Prevalence and intensity of *Baylisascaris procyonis* (raccoon roundworm) in Indiana county, Pennsylvania: Journal of the Pennsylvania Academy of Science, v. 80, p. 57–60.
- Nupp, T.E., and Swihart, R.K., 2000, Landscape-level correlates of small-mammal assemblages in forest fragments of farmland: Journal of Mammalogy, v. 81, p. 512–526.
- Ochiai, K., Ishii, M., and Furukawa, T., 2002, Invasion and distribution of the raccoon, *Procyon lotor*, in Chiba Prefecture, central Japan: Journal of the Natural History Museum and Institute, Chiba, v. 7, p. 21–27. [In Japanese.]
- Olsen, O.W., and Fenstermacher, R., 1938, The raccoon, a new host of *Ascaris columnaris* Leidy, 1856 (Nematoda: Ascaridae): Proceedings of the Helminthological Society of Washington, v. 5, p. 20.
- Overstreet, R.M., 1970, *Baylisascaris procyonis* (Stefanski and Zarnowski, 1951) from the kinkajou, *Potos flavus*, in Colombia: Proceedings of the Helminthological Society of Washington, v. 37, p. 192–195.
- Owen, S.F., Edwards, J.W., Ford, W.M., Crum, J.M., and Wood, P.B., 2004, Raccoon roundworm in raccoons in central West Virginia: Northeastern Naturalist, v. 11, p. 137–142.
- Page, L.K., 1998, Ecology and transmission dynamics of *Baylisascaris procyonis*: West Lafayette, Indiana, Purdue University, Ph.D. Thesis, 138 p.

- Page, L.K., 2013, Parasites and the conservation of small populations: The case of *Baylisascaris procyonis*: International Journal for Parasitology: Parasites and Wildlife, v. 2, p. 203–210.
- Page, L.K., Anchor, C., Luy, E., Kron, S., Larson, G., Madsen, L., Kellner, K., and Smyser, T.J., 2009, Backyard raccoon latrines and risk for *Baylisascaris procyonis* transmission to humans: Emerging Infectious Diseases, v. 15, p. 1530–1531.
- Page, L.K., Beasley, J.C., Olson, Z.H., Smyser, T.J., Downey, M., Kellner, K.F., McCord, S.E., Egan, T.S., II, and Rhodes, O.E., Jr., 2011, Reducing *Baylisascaris procyonis* roundworm larvae in raccoon latrines: Emerging Infectious Diseases, v. 17, p. 90–93.
- Page, L.K., Delzell, D.A.P., Gehrt, S.D., Dunkerton, E., Hiben, M., Walter, E., and Kazacos, K.R., 2016, The structure and seasonality of *Baylisascaris procyonis* populations in raccoons: Journal of Wildlife Diseases, v. 52, at <http://www.jwildlifedis.org/doi/pdf/10.7589/2015-06-153>.
- Page, L.K., Gehrt, S.D., Cascione, A., and Kellner, K.F., 2009, The relationship between *Baylisascaris procyonis* prevalence and raccoon population structure: Journal of Parasitology, v. 95, p. 1314–1320.
- Page, L.K., Gehrt, S.D., and Robinson, N.P., 2008, Land-use effects on prevalence of raccoon roundworm (*Baylisascaris procyonis*): Journal of Wildlife Diseases, v. 44, p. 594–599.
- Page, L.K., Gehrt, S.D., Titcombe, K.K., and Robinson, N.P., 2005, Measuring prevalence of raccoon roundworm (*Baylisascaris procyonis*): A comparison of common techniques: Wildlife Society Bulletin, v. 33, p. 1406–1412.
- Page, L.K., Johnson, S.A., Swihart, R.K., and Kazacos, K.R., 2012, Prevalence of *Baylisascaris procyonis* in habitat associated with Allegheny woodrat (*Neotoma magister*) populations in Indiana: Journal of Wildlife Diseases, v. 48, p. 503–507.
- Page, L.K., Swihart, R.K., and Kazacos, K.R., 1998, Raccoon latrine structure and its potential role in transmission of *Baylisascaris procyonis* to vertebrates: American Midland Naturalist, v. 140, p. 180–185.
- Page, L.K., Swihart, R.K., and Kazacos, K.R., 1999, Implications of raccoon latrines in the epizootiology of baylisascariasis: Journal of Wildlife Diseases, v. 35, p. 474–480.
- Page, L.K., Swihart, R.K., and Kazacos, K.R., 2001a, Seed preferences and foraging by granivores at raccoon latrines in the transmission dynamics of the raccoon roundworm (*Baylisascaris procyonis*): Canadian Journal of Zoology, v. 79, p. 616–622.
- Page, L.K., Swihart, R.K., and Kazacos, K.R., 2001b, Foraging among feces: Food availability affects parasitism of *Peromyscus leucopus* by *Baylisascaris procyonis*: Journal of Mammalogy, v. 82, p. 993–1002.
- Page, L.K., Swihart, R.K., and Kazacos, K.R., 2001c, Changes in transmission of *Baylisascaris procyonis* to intermediate hosts as a function of spatial scale: Oikos, v. 93, p. 213–220.
- Pai, P.J., Blackburn, B.G., Kazacos, K.R., Warrier, R.P. and Bégue, R.E., 2007, Full recovery from *Baylisascaris procyonis* eosinophilic meningitis: Emerging Infectious Diseases, v. 13, p. 928–930.
- Papini, R., and Casarosa, L., 1994, A report on the pathology of *Baylisascaris transfuga* (Ascarididae, Nematoda) for mice: Revue de Médecine Vétérinaire, v. 145, p. 949–952.
- Papini, R., Cavicchio, P., and Casarosa, L., 1993, Experimental infection in chickens with larvae of *Baylisascaris transfuga* (Nematoda: Ascaridoidea): Folia Parasitologica, v. 40, p. 141–143.
- Papini, R., Demi, S., and Della Croce, G., 1996, Observations on the migratory behaviour of *Baylisascaris transfuga* larvae in rabbits: Revue de Médecine Vétérinaire, v. 147, p. 893–896.
- Papini, R., Renzoni, G., Lo Piccolo, S., and Casarosa, L., 1996, Ocular larva migrans and histopathological lesions in mice experimentally infected with *Baylisascaris transfuga* embryonated eggs: Veterinary Parasitology, v. 61, p. 315–320.
- Papini, R., Renzoni, G., Malloggi, M., and Casarosa, L., 1994, Visceral larva migrans in mice experimentally infected with *Baylisascaris transfuga* (Ascarididae: Nematoda): Parasitologia, v. 36, p. 321–329.
- Park, C., Levee, D.J., Gilbreath, S., Parman, R., Frazer, L., Kaufman, R., and Murray, W.J., 1998, A survey of the prevalence of the raccoon ascarid, *Baylisascaris procyonis*, in a geographically defined population of suburban and urban raccoons: Proceedings of the American Society for Microbiology, v. 98, p. 547.
- Park, S.Y., Glaser, C., Murray, W.J., Kazacos, K.R., Rowley, H.A., Fredrick, D.R., and Bass, N., 2000, Raccoon roundworm (*Baylisascaris procyonis*) encephalitis: Case report and field investigation: Pediatrics, v. 106, p. e56–e60, accessed July 30, 2014, at <http://www.pediatrics.org/cgi/content/full/106/4/e56>.
- Parkanzky, M.C., 2015, *Baylisascaris* spp. in non-raccoon procyonid hosts and assessment of potential risk of human exposure: West Lafayette, Indiana, Purdue University, M.S. Thesis, 61 p.

- Parsons, H.E., 1952, Nematode chorioretinitis. Report of a case, with photographs of a viable worm: *Archives of Ophthalmology*, v. 47, p. 799–800.
- Pegg, E.J., 1977, A new approach to the control of *Toxocara canis* and other parasitic ova on concrete-floored kennel runs: *British Veterinary Journal*, v. 133, p. 427–431.
- Perlman, J.E., Kazacos, K.R., Imperato, G.H., Desai, R.U., Schulman, S.K., Edwards, J., Pontrelli, L.R., Machado, F.S., Tanowitz, H.B., and Saffra, N.A., 2010, *Baylisascaris procyonis* neural larva migrans in an infant in New York City: *Journal of Neuroparasitology*, v. 1, 5 p.
- Pessier, A.P., Stringfield, C., Tragle, J., Holshuh, H.J., Nichols, D.K., and Montali, R.J., 1997, Cerebrospinal nematodiasis due to *Baylisascaris* sp. in golden-headed lion tamarins (*Leontopithecus chrysomelas*): implications for management: *Proceedings of the American Association of Zoo Veterinarians*, p. 245–247.
- Peters, J.M., Madhavan, V.L., Kazacos, K.R., Husson, R.N., Dangoudoubiyam, S., and Soul, J.S., 2012, Good outcome with early empiric treatment of neural larva migrans due to *Baylisascaris procyonis*: *Pediatrics*, v. 129, p. e806–e811, accessed July 30, 2014, at <http://www.pediatrics.org/cgi/content/full/129/3/e806>.
- Peterson, R.T., 1980, A field guide to the birds (4th ed.): New York, Houghton Mifflin Co., 384 p.
- Peterson, R.T., 1990, A field guide to western birds (3rd ed.): New York, Houghton Mifflin Co., 432 p.
- Pigage, J.C., Pigage, H.K., and Todd, K.S., Jr., 1983, Intestinal parasites of mammals from Willowbrook Wildlife Haven: A survey with implications for management: *Proceedings of the National Wildlife Rehabilitation Association*, v. 2, p. 174–184.
- Pipas, M.J., Page, L.K., and Kazacos, K.R., 2014, Surveillance for *Baylisascaris procyonis* in raccoons (*Procyon lotor*) from Wyoming, USA: *Journal of Wildlife Diseases*, v. 50, p. 777–783.
- Popiotek, M., Szczesna-Staskiewicz, J., Bartoszewicz, M., Okarma, H., Smalec, B., and Zalewski, A., 2011, Helminth parasites of an introduced invasive carnivore species, the raccoon (*Procyon lotor* L.), from the Warta Mouth National Park (Poland): *Journal of Parasitology*, v. 97, p. 357–360.
- Prange, S., Gehrt, S.D., and Wiggers, E.P., 2003, Demographic factors contributing to high raccoon densities in urban landscapes: *Journal of Wildlife Management*, v. 67, p. 324–333.
- Prange, S., Gehrt, S.D., and Wiggers, E.P., 2004, Influences of anthropogenic resources on raccoon movements and spatial distribution in urbanized systems: *Journal of Mammalogy*, v. 85, p. 483–490.
- Price, R.L., and Harman, D.M., 1983, Helminths from the raccoon, *Procyon lotor litoreus* Nelson and Goldman 1930, on St. Catherines Island, Georgia: *Proceedings of the Helminthological Society of Washington*, v. 50, p. 343–344.
- Rascoe, L.N., Santamaria, C., Handali, S., Dangoudoubiyam, S., Kazacos, K.R., Wilkins, P.P., and Ndao, M., 2013, Interlaboratory optimization and evaluation of a serological assay for diagnosis of human baylisascariasis: *Clinical and Vaccine Immunology*, v. 20, p. 1758–1763.
- Rausch, R., 1946, The raccoon, a new host for *Microphallus* sp., with additional notes on *M. ovatus* from turtles: *Journal of Parasitology*, v. 32, p. 208–209.
- Raymond, L.A., Gutierrez, Y., Strong, L.E., Wander, A.H., Buten, R., and Cordan, D., 1978, Living retinal nematode (filarial-like) destroyed with photocoagulation: *Ophthalmology*, v. 85, p. 944–949.
- Reed, C., Henke, S.E., and Kresta, A.E., 2012, Frequency of deposition and location of *Baylisascaris procyonis* eggs in raccoon feces: *Journal of Wildlife Diseases*, v. 48, p. 190–194.
- Reed, W.M., Kazacos, K.R., Dhillon, A.S., Winterfield, R.W., and Thacker, H.L., 1981, Cerebrospinal nematodiasis in bobwhite quail: *Avian Diseases*, v. 25, p. 1039–1046.
- Reilly, E., 2008, ‘No family deserves this’. Raccoon roundworm robs toddler of sight, mobility: *The Hamilton Spectator*, Saturday, October 4, 2008, A16.
- Reinemeyer, C.R., Berthelin-Baker, C., Alva, R., Erwin, J., Larsen, D., Romano, D., Pettyjohn, M., Ulrich, M.E., Manthei, D., and Kazacos, K.R., 2008, A controlled evaluation of the efficacy of HEARTGARD PLUS® against induced *Baylisascaris procyonis* infection in dogs: *Proceedings of the American Association of Veterinary Parasitologists*, v. 53, p. 36.
- Richardson, D.J., Owen, W.B., and Snyder, D.E., 1992, Helminth parasites of the raccoon (*Procyon lotor*) from north-central Arkansas: *Journal of Parasitology*, v. 78, p. 163–166.
- Richardson, J.A., Kazacos, K.R., Thacker, H.L., Dhillon, A.S., and Winterfield, R.W., 1980, Verminous encephalitis in commercial chickens: *Avian Diseases*, v. 24, p. 498–503.
- Richter, C.B., and Kradel, D.C., 1964, Cerebrospinal nematodosis in Pennsylvania groundhogs (*Marmota monax*): *American Journal of Veterinary Research*, v. 25, p. 1230–1235.
- Riley, S.P.D., Hadidian, J., and Manski, D.A., 1998, Population density, survival, and rabies in raccoons in an urban national park: *Canadian Journal of Zoology*, v. 76, p. 1153–1164.

- Robel, R.J., Barnes, N.A., and Upton, S.J., 1989, Gastrointestinal helminths and protozoa from two raccoon populations in Kansas: *Journal of Parasitology*, v. 75, p. 1000–1003.
- Robinson, V.B., Newberne, J.W., and Brooks, D.M., 1957, Distemper in the American raccoon (*Procyon lotor*): *Journal of the American Veterinary Medical Association*, v. 131, p. 276–278.
- Rosatte, R.C., Powers, M.J., and MacInnes, C.D., 1991, Ecology of urban skunks, raccoons and foxes in metropolitan Toronto, in Adams, L.W., and Leedy, D.L., eds., *Wildlife conservation in metropolitan environments*: Columbia, Maryland, National Institute of Urban Wildlife, p. 31–38.
- Roth, L., Georgi, M.E., King, J.M., and Tennant, B.C., 1982, Parasitic encephalitis due to *Baylisascaris* sp. in wild and captive woodchucks (*Marmota monax*): *Veterinary Pathology*, v. 19, p. 658–662.
- Roussere, G.P., Murray, W.J., Raudenbush, C.B., Kutilek, M.J., Levee, D.J., and Kazacos, K.R., 2003, Raccoon roundworm eggs near homes and risk for larva migrans disease, California communities: *Emerging Infectious Diseases*, v. 9, p. 1516–1522.
- Rowley, H.A., Uht, R.M., Kazacos, K.R., Sakanari, J., Wheaton, W.V., Barkovich, A.J., and Bollen, A.W., 2000, Radiologic-pathologic findings in raccoon roundworm (*Baylisascaris procyonis*) encephalitis: *American Journal of Neuroradiology*, v. 21, p. 415–420.
- Rudmann, D.G., Kazacos, K.R., Storandt, S.T., Harris, D.L., and Janovitz, E.B., 1996, *Baylisascaris procyonis* larva migrans in a puppy: A case report and update for the veterinarian: *Journal of the American Animal Hospital Association*, v. 32, p. 73–76.
- Russell, D.J., 2006, Avian neural larva migrans due to *Baylisascaris procyonis*: Natural and experimental infection in psittacine birds: Guelph, Ontario, University of Guelph, DVSc Thesis, 284 p.
- Russell, D.J., Smith, D.A., Crawshaw, G., Dutton, C.J., Arne-Olberg, R., Bertelsen, M.F., and Rose, K., 2005, Neural larva migrans due to *Baylisascaris procyonis* in captive lovebirds and lorikeets: A case series: *Proceedings of the Association of Zoo Veterinarians*, p. 135.
- Saffra, N.A., Perlman, J.E., Desai, R.U., Kazacos, K.R., Coyle, C.M., Machado, F.S., Kedhar, S.R., Engelbert, M., and Tanowitz, H.B., 2010, *Baylisascaris procyonis* induced diffuse unilateral subacute neuroretinitis in New York City: *Journal of Neuroparasitology*, v. 1, 4 p.
- Sakla, A.A., Donnelly, J.J., Khatami, M., and Rockey, J.H., 1989, *Baylisascaris procyonis* (Stefanski and Zarnowski, 1951) Ascarididae: Nematoda. I. Embryonic development and morphogenesis of second stage larvae: *Assiut Veterinary Medical Journal*, v. 21, p. 68–76.
- Samson, A., Dubay, S.A., Huspeni, T.C., and Cyr, A., 2012, Influence of environmental variables on *Baylisascaris procyonis* infection in raccoons: *Journal of Parasitology*, v. 98, p. 1279–1282.
- Sanders, M.P., 2015, The worm conqueror: *Veterinary Heritage*, v. 38, p. 36–45.
- Sanford, S.E., 1991, Cerebrospinal nematodiasis caused by *Baylisascaris procyonis* in chinchillas: *Journal of Veterinary Diagnostic Investigation*, v. 3, p. 77–79.
- Sass, B., and Gorgacz, E.J., 1978, Cerebral nematodiasis in a chukar partridge: *Journal of the American Veterinary Medical Association*, v. 173, p. 1248–1249.
- Sato, H., Furuoka, H., and Kamiya, H., 2002, First outbreak of *Baylisascaris procyonis* larva migrans in rabbits in Japan: *Parasitology International*, v. 51, p. 105–108.
- Sato, H., Kamiya, H., and Furuoka, H., 2003, Epidemiological aspects of the first outbreak of *Baylisascaris procyonis* larva migrans in rabbits in Japan: *Journal of Veterinary Medical Science*, v. 65, p. 453–457.
- Sato, H., Matsuo, K., Osanai, A., Kamiya, H., Akao, N., Owaki, S., and Furuoka, H., 2004, Larva migrans by *Baylisascaris transfuga*: Fatal neurological diseases in Mongolian jirds, but not mice: *Journal of Parasitology*, v. 90, p. 774–781.
- Sato, H., and Suzuki, K., 2006, Gastrointestinal helminths of feral raccoons (*Procyon lotor*) in Wakayama Prefecture, Japan: *Journal of Veterinary Medical Science*, v. 68, p. 311–318.
- Sato, H., Une, Y., Kawakami, S., Saito, E., Kamiya, H., Akao, N., and Furuoka, H., 2005, Fatal *Baylisascaris* larva migrans in a colony of Japanese macaques kept by a safari-style zoo in Japan: *Journal of Parasitology*, v. 91, p. 716–719.
- Schaffer, G.D., Davidson, W.R., Nettles, V.F., and Rollor, E.A., III, 1981, Helminth parasites of translocated raccoons (*Procyon lotor*) in the southeastern United States: *Journal of Wildlife Diseases*, v. 17, p. 217–227.
- Schrott, E.R., 1961, Parasitäre Netzhauterkrankung durch Askaris: *Verhandlungen der Österreichischen Ophthalmologischen Gesellschaft*, v. 6, p. 160–165. [In German.]

- Schueler, R.L., 1973, Cerebral nematodiasis in a red squirrel: *Journal of Wildlife Diseases*, v. 9, p. 58–60.
- Schultz, A.L., 1962, A survey of parasites of the raccoon (*Procyon lotor*) in southeastern Michigan: Ann Arbor, The University of Michigan, M.S. Thesis, 42 p.
- Schultz, T., 2002, ‘Raccoon roundworm’ infection confirmed: Santa Barbara, CA: Santa Barbara News-Press, May 8, 2002.
- Senger, C.M., and Neiland, K.A., 1955, Helminth parasites of some fur-bearers of Oregon: *Journal of Parasitology*, v. 41, p. 637–638.
- Sexsmith, J.L., Whiting, T.L., Green, C., Orvis, S., Berezanski, D.J., and Thompson, A.B., 2009, Prevalence and distribution of *Baylisascaris procyonis* in urban raccoons (*Procyon lotor*) in Winnipeg, Manitoba: *Canadian Veterinary Journal*, v. 50, p. 846–850.
- Shafir, S.C., Sorvillo, F.J., Sorvillo, T., and Eberhard, M.L., 2011, Viability of *Baylisascaris procyonis* eggs: *Emerging Infectious Diseases*, v. 17, p. 1293–1295.
- Shafir, S.C., Wang, W., Sorvillo, F.J., Wise, M.E., Moore, L., Sorvillo, T., and Eberhard, M.L., 2007, Thermal death point of *Baylisascaris procyonis* eggs: *Emerging Infectious Diseases*, v. 13, p. 172–173.
- Shafir, S.C., Wise, M.E., Sorvillo, F.J., and Ash, L.R., 2006, Central nervous system and eye manifestations of infection with *Baylisascaris procyonis*: *Current Infectious Disease Reports*, v. 8, p. 307–313.
- Sheppard, C.H., 1995, Susceptibility of *Peromyscus leucopus* (white-footed mouse) and *Mus musculus* (albino mouse) to infection with *Baylisascaris procyonis*: West Lafayette, Indiana, Purdue University, M.S. Thesis, 108 p.
- Sheppard, C.H., 1996, Verhalten und Pathogenität der Larven von *Baylisascaris procyonis* Stefanski und Zarnowski 1951 (Ascarididae) in verschiedenen Mäusearten: Hannover, Germany, Tierärztliche Hochschule Hannover, Dissertation, Doctor Medicinae Veterinariae, 100 p. [In German.]
- Sheppard, C.H., and Kazacos, K.R., 1997, Susceptibility of *Peromyscus leucopus* and *Mus musculus* to infection with *Baylisascaris procyonis*: *Journal of Parasitology*, v. 83, p. 1104–1111.
- Shoieb, A., and Radi, Z.A., 2014, Cerebral *Baylisascaris* larva migrants in a cynomolgus macaque (*Macaca fascicularis*): *Experimental and Toxicologic Pathology*, v. 66, p. 263–265.
- Singaravelu, K., Coyle, C.M., Martins, Y.C., Weiss, L.M., Machado, F.S., Tanowitz, H.B., and Kazacos, K.R., 2016, Nematode larva migrants, in Singh, S.K., ed., *Human emerging and re-emerging infections* (1st ed.): Viral & parasitic infections: Hoboken, New Jersey, John Wiley & Sons, v. 1, p. 453–480.
- Sivalingam, A., Goldberg, R.E., Augsburger, J., and Frank, P., 1991, Diffuse unilateral subacute neuroretinitis: *Archives of Ophthalmology*, v. 109, p. 1028.
- Smiley, D., 1977a, Research report—Raccoon: New Paltz, New York, Mohonk Preserve, Daniel Smiley Research Center, 19 p.
- Smiley, D., 1977b, Research report—Cave (Wood) Rat: New Paltz, New York, Mohonk Preserve, Daniel Smiley Research Center, 5 p.
- Smiley, D., and Huth, P.C., 1986, “Crazy” animals: New Paltz, New York, Mohonk Preserve, Daniel Smiley Research Center, Natural Science Note 115, 2 p.
- Smith, D.A., Kwiecien, J.M., and Smith-Maxie, L., 1993, Encephalitis in emus resulting from migration of *Baylisascaris* sp: *Proceedings of the Association of Avian Veterinarians*, p. 301–303.
- Smith, H.T., and Engeman, R.M., 2002, An extraordinary raccoon, *Procyon lotor*, density at an urban park: *Canadian Field-Naturalist*, v. 116, p. 636–639.
- Smith, R.A., Kennedy, M.L., and Wilhelm, W.E., 1985, Helminth parasites of the raccoon (*Procyon lotor*) from Tennessee and Kentucky: *Journal of Parasitology*, v. 71, p. 599–603.
- Smith, S.L., 1992, The presence of the raccoon roundworm, *Baylisascaris procyonis* in *Procyon lotor* in Nova Scotia: Wolfville, Nova Scotia, Acadia University, Senior Honors Thesis, 12 p.
- Smyser, T.J., Johnson, S.A., Page, L.K., Hudson, C.M., and Rhodes, O.E., Jr., 2013, Use of experimental translocations of Allegheny woodrat to decipher causal agents of decline: *Conservation Biology*, v. 27, p. 752–762.
- Smyser, T.J., Johnson, S.R., Stallard, M.D., McGrew, A.K., Page, L.K., Crider, N., Ballweber, L.R., Swihart, R.K., and VerCauteren, K.C., 2015, Evaluation of anthelmintic fishmeal polymer baits for the control of *Baylisascaris procyonis* in free-ranging raccoons (*Procyon lotor*): *Journal of Wildlife Diseases*, v. 51, p. 640–650.

- Smyser, T.J., Page, L.K., Johnson, S.A., Hudson, C.M., Kellner, K.F., Swihart, R.K., and Rhodes, O.E., Jr., 2013, Management of raccoon roundworm in free-ranging raccoon populations via anthelmintic baiting: *Journal of Wildlife Management*, v. 77, p. 1372–1379.
- Smyser, T.J., Page, L.K., and Rhodes, O.E., Jr., 2010, Optimization of raccoon latrine surveys for quantifying exposure to *Baylisascaris procyonis*: *Journal of Wildlife Diseases*, v. 46, p. 929–933.
- Smyser, T.J., Redding, J.V., Jr., Bevis, C.M., Page, L.K., and Swihart, R.K., 2015, Development of an automated dispenser for the delivery of medicinal or vaccine-laden baits to raccoons (*Procyon lotor*): *Journal of Wildlife Diseases*, v. 51, p. 513–518.
- Snyder, D.E., 1983, The prevalence, cross-transmissibility to domestic animals and adult structure of *Baylisascaris procyonis* (Nematoda) from Illinois raccoons (*Procyon lotor*): Urbana, University of Illinois at Urbana-Champaign, Ph.D. Thesis, 233 p.
- Snyder, D.E., and Fitzgerald, P.R., 1985, The relationship of *Baylisascaris procyonis* to Illinois raccoons (*Procyon lotor*): *Journal of Parasitology*, v. 71, p. 596–598.
- Snyder, D.E., and Fitzgerald, P.R., 1987, Contaminative potential, egg prevalence, and intensity of *Baylisascaris procyonis*-infected raccoons (*Procyon lotor*) from Illinois, with a comparison to worm intensity: *Proceedings of the Helminthological Society of Washington*, v. 54, p. 141–145.
- Sorvillo, F., Ash, L.R., Berlin, O.G.W., Yatabe, J., Degiorgio, C., and Morse, S.A., 2002, *Baylisascaris procyonis*: An emerging helminthic zoonosis: *Emerging Infectious Diseases*, v. 8, p. 355–359.
- Souza, M.J., Ramsay, E.C., Patton, S., and New, J.C., 2009, *Baylisascaris procyonis* in raccoons (*Procyon lotor*) in eastern Tennessee: *Journal of Wildlife Diseases*, v. 45, p. 1231–1234.
- Sprent, J.F.A., 1951, On the migratory behavior of the larvae of various *Ascaris* species in mice: *Journal of Parasitology*, v. 37 (suppl.), p. 21.
- Sprent, J.F.A., 1952a, On the migratory behavior of the larvae of various *Ascaris* species in white mice. I. Distribution of larvae in tissues: *Journal of Infectious Diseases*, v. 90, p. 165–176.
- Sprent, J.F.A., 1952b, On an *Ascaris* parasite of the fisher and marten, *Ascaris devosi* sp. nov.: *Proceedings of the Helminthological Society of Washington*, v. 19, p. 27–37.
- Sprent, J.F.A., 1953a, On the migratory behavior of the larvae of various *Ascaris* species in white mice. II. Longevity of encapsulated larvae and their resistance to freezing and putrefaction: *Journal of Infectious Diseases*, v. 92, p. 114–117.
- Sprent, J.F.A., 1953b, On the life history of *Ascaris devosi* and its development in the white mouse and the domestic ferret: *Parasitology*, v. 42, p. 244–258.
- Sprent, J.F.A., 1955, On the invasion of the central nervous system by nematodes. II. Invasion of the nervous system in ascariasis: *Parasitology*, v. 45, p. 41–55.
- Sprent, J.F.A., 1968, Notes on *Ascaris* and *Toxascaris*, with a definition of *Baylisascaris* gen.nov.: *Parasitology*, v. 58, p. 185–198.
- Sprent, J.F.A., 1970, *Baylisascaris tasmaniensis* sp.nov. in marsupial carnivores: heirloom or souvenir?: *Parasitology*, v. 61, p. 75–86.
- Sprent, J.F.A., Lamina, J., and McKeown, A., 1973, Observations on migratory behaviour and development of *Baylisascaris tasmaniensis*: *Parasitology*, v. 67, p. 67–83.
- Stains, H.J., 1956, The raccoon in Kansas: Lawrence, University of Kansas, Miscellaneous Publications of the Museum of Natural History, v. 10, p. 1–76.
- Stefański, W., and Żarnowski, E., 1951, *Ascaris procyonis* n. sp. z jelita szopa (*Procyon lotor* L.) *Ascaris procyonis* n. sp. provenant de l'intestin de *Procyon lotor* L.: *Annales Musei Zoologici Polonici*, v. 14, p. 199–202.
- Stone, W.B., 1983, Intestinal obstruction in raccoons caused by the ascarid *Baylisascaris procyonis*: *New York Fish and Game Journal*, v. 30, p. 117–118.
- Stringfield, C.E., and Sedgwick, C.J., 1997, *Baylisascaris*: A zoo-wide experience: *Proceedings of the American Association of Zoo Veterinarians*, p. 73–77.
- Stubbe, M., 1990, Der Status des Waschbären *Procyon lotor* (L.) in der DDR (1975–1984): *Beiträge zur Jagd- und Wildforschung*, v. 17, p. 180–192. [In German.]
- Stuewer, F.W., 1943, Raccoons: Their habits and management in Michigan: *Ecological Monographs*, v. 13, p. 204–257.
- Suedmeyer, W.K., Bermudez, A., and Kazacos, K.R., 1996, Cerebellar nematodiasis in an emu (*Dromaius novaehollandiae*): *Journal of Zoo and Wildlife Medicine*, v. 27, p. 544–549.
- Swerczek, T.W., and Helmboldt, C.F., 1970, Cerebrospinal nematodiasis in groundhogs (*Marmota monax*): *Journal of the American Veterinary Medical Association*, v. 157, p. 671–674.

- Taira, K., Une, Y., Šnábel, V., and Sugiyama, H., 2013, *Baylisascaris* sp. infection in a pet kinkajou *Potos flavus*: Helminthologia, v. 50, p. 238–243.
- Tarantola, R.M., Elkins, K.A., Kay, C.N., and Folk, J.C., 2011, Photoreceptor recovery following laser photocoagulation and albendazole in diffuse unilateral subacute neuroretinitis: Archives of Ophthalmology, v. 129, p. 669–671.
- Taylor, M.R.H., Keane, C.T., O'Connor, P., Girdwood, R.W.A., and Smith, H., 1987, Clinical features of covert toxocariasis: Scandinavian Journal of Infectious Diseases, v. 19, p. 693–696.
- Tecec, T.G., 1987, Occurrence of *Baylisascaris procyonis* in raccoon populations on military installations in the Washington, D.C. area: Military Medicine, v. 152, p. 83–84.
- Tenora, F., and Stanek, M., 1990, Scanning electron microscopy of *Toxascaris procyonis* Stefanski et Zarnowski, 1951 (Nematoda): Helminthologia, v. 27, p. 73–77.
- Tenora, F., Hönigová, M., and Stanek, M., 1991, Interesting findings of two species of Ascaridata (Nematoda)—parasites of carnivora in Czech and Slovak Federative Republic: Helminthologia, v. 28, p. 131–135.
- Thomas, J.S., 1988, Encephalomyelitis in a dog caused by *Baylisascaris* infection: Veterinary Pathology 25: 94–95.
- Thompson, A.B., Glover, G.J., Postey, R.C., Sexsmith, J.L., Hutchison, T.W.S., and Kazacos, K.R., 2008, *Baylisascaris procyonis* encephalitis in Patagonian conures (*Cyanoliseus patagonus*), crested screamers (*Chauna torquata*), and a western Canadian porcupine (*Erethizon dorsatum epixanthus*) in a Manitoba zoo: Canadian Veterinary Journal, v. 49, p. 885–888.
- Tiner, J.D., 1949, Preliminary observations on the life history of *Ascaris columnaris*: Journal of Parasitology, v. 35 (suppl.), p. 13.
- Tiner, J.D., 1951, Observations on larval carnivore ascarids in rodents: Journal of Parasitology, v. 37 (suppl.), p. 21–22.
- Tiner, J.D., 1952a, A study of the epidemiology of ascarid nematodes in carnivores and rodents: Urbana, University of Illinois, Ph.D. Thesis, 130 p.
- Tiner, J.D., 1952b, Speciation in the genus *Ascaris*: Additional experimental and morphological data: Journal of Parasitology, v. 38 (suppl.), p. 27.
- Tiner, J.D., 1953a, Fatalities in rodents caused by larval *Ascaris* in the central nervous system: Journal of Mammalogy, v. 34, p. 153–167.
- Tiner, J.D., 1953b, The migration, distribution in the brain, and growth of ascarid larvae in rodents: Journal of Infectious Diseases, v. 92, p. 105–113.
- Tiner, J.D., 1954, The fraction of *Peromyscus leucopus* fatalities caused by raccoon ascarid larvae: Journal of Mammalogy, v. 35, p. 589–592.
- Tokiwa, T., Nakamura, S., Taira, K., and Une, Y., 2014, *Baylisascaris potosis* n. sp., a new ascarid nematode isolated from captive kinkajou, *Potos flavus*, from the Cooperative Republic of Guyana: Parasitology International, v. 63, p. 591–596.
- Tokiwa, T., Tsugo, K., Nakamura, S., Taira, K., and Une, Y., 2015, Larva migrans in squirrel monkeys experimentally infected with *Baylisascaris potosis*: Parasitology International, v. 64, p. 284–287.
- Tseng, F.S., 1997, *Baylisascaris* in squirrels: Proceedings of the North American Veterinary Conference, p. 817–818.
- U.S. Department of Agriculture-Animal and Plant Health Inspection Service, 2015, Import live animals: accessed September 10, 2015, at <https://www.aphis.usda.gov/>.
- Van Andel, R.A., Franklin, C.L., Besch-Williford, C., Riley, L.K., Hook, R.R., Jr., and Kazacos, K.R., 1995, Cerebrospinal larva migrans due to *Baylisascaris procyonis* in a guinea pig colony: Laboratory Animal Science, v. 45, p. 27–30.
- Vieira, F.M., Luque, J.L., and Muniz-Pereira, L.C., 2008, Checklist of helminth parasites in wild carnivore mammals from Brazil: Zootaxa, v. 1721, p. 1–23.
- Voge, M., 1956, A list of nematode parasites from California mammals: American Midland Naturalist, v. 56, p. 423–429.
- Waller, E.F., 1940, Infectious gastroenteritis in raccoons (*Procyon lotor*): Journal of the American Veterinary Medical Association, v. 96, p. 266–268.
- Wang, T., He, G., Yang, G., Fei, Y., Zhang, Z., Wang, C., Yang, Z., Lan, J., Luo, L., and Liu, L., 2008, Cloning, expression and evaluation of the efficacy of a recombinant *Baylisascaris schroederi* Bs-Ag3 antigen in mice: Vaccine, v. 26, p. 6919–6924.
- Wilder, H.C., 1950, Nematode endophthalmitis: Transactions of the American Academy of Ophthalmology, v. 55, p. 99–109.
- Williams, C.K., McKown, R.D., Veatch, J.K., and Applegate, R.D., 1997, *Baylisascaris* sp. found in a wild northern bobwhite (*Colinus virginianus*): Journal of Wildlife Diseases, v. 33, p. 158–160.
- Williams, G.A., Aaberg, T.M., and Dudley, S.S., 1988, Perimacular photocoagulation of presumed *Baylisascaris procyonis* in diffuse unilateral subacute neuroretinitis, in Gitter, K.A., Schatz, H., Yannuzzi, L.A., and McDonald, H.R., eds., Laser photocoagulation of retinal disease: San Francisco, California, Pacific Medical Press, p. 275–280.

- Wilson, D.E., and Reeder, D.M., eds., 1993, Mammal species of the world: A taxonomic and geographic reference (2nd ed.): Washington, D.C., Smithsonian Institution Press, 1206 p.
- Windsor, R.C., Sturges, B.K., Vernau, K.M., and Vernau, W., 2009, Cerebrospinal fluid eosinophilia in dogs: Journal of Veterinary Internal Medicine, v. 23, p. 275–281.
- Winter, M., 2006, *Procyon lotor*: DAISIE, Delivering Alien Invasive Species Inventories for Europe, 4 p., Accessed May 25, 2014 at <http://www.europe-aliens.org>.
- Winter, M., Stubbe, M., and Heidecke, D., 2005, Zur Ökologie des Waschbären (*Procyon lotor* L., 1758) in Sachsen-Anhalt: Beiträge zur Jagd- und Wildforschung, v. 30, p. 303–322. [In German.]
- Winterfield, R.W., and Thacker, H.L., 1978, Verminous encephalitis in the emu: Avian Diseases, v. 22, p. 336–339.
- Wirtz, W.L., 1981, Host range for cerebrospinal nematodiasis and visceral larva migrans due to *Baylisascaris procyonis*: Proceedings of the Annual Midwestern Conference of Parasitologists, v. 33, p. 7.
- Wirtz, W.L., 1982, Cerebrospinal nematodiasis due to the raccoon ascarid, *Baylisascaris procyonis*: West Lafayette, Indiana, Purdue University, M.S. Thesis, 90 p.
- Wise, M.E., Sorvillo, F.J., Shafir, S.C., Ash, L.R., Berlin, O.G., 2005, Severe and fatal central nervous system disease in humans caused by *Baylisascaris procyonis*, the common roundworm of raccoons: a review of current literature: Microbes and Infection, v. 7, p. 317–323.
- Wolf, K.N., Lock, B., Carpenter, J.W., and Garner, M.M., 2007, *Baylisascaris procyonis* infection in a moluccan cockatoo (*Cacatua moluccensis*): Journal of Avian Medicine and Surgery, v. 21, p. 220–225.
- Won, K.Y., Kruszon-Moran, D., Schantz, P.M., and Jones, J.L., 2008, National seroprevalence and risk factors for zoonotic *Toxocara* spp. infection: American Journal of Tropical Medicine and Hygiene, v. 79, p. 552–557.
- Wu, J., He, G., and Hu, H., 1987, Study on a new species, *Toxascaris ailuri* sp. n. (Nematoda: Ascaridae) from red panda: Sichuan Journal of Zoology, v. 2, p. 1–3.
- Wyand-Ouellette, W.K., Kazacos, K.R., and DeNicola, D.B., 1983, Assessment of pulmonary migration of ascarids (*Baylisascaris*, *Ascaris*) by bronchopulmonary lavage: Proceedings of the American Association of Veterinary Parasitologists, v. 28, p. 24.
- Xie, Y., Zhang, Z., Niu, L., Wang, Q., Wang, C., Lan, J., Deng, J., Fu, Y., Nie, H., Yan, N., Yang, D., Hao, G., Gu, X., Wang, S., Peng, X., and Yang, G., 2011, The mitochondrial genome of *Baylisascaris procyonis*: PLoS One, v. 6, p. e27066 (10 pages).
- Xie, Y., Zhou, X., Li, M., Liu, T., Gu, X., Wang, T., Lai, W., Peng, X., and Yang, G., 2014, Zoonotic *Baylisascaris procyonis* roundworms in raccoons, China [letter]: Emerging Infectious Diseases, v. 20, p. 2170–2172.
- Yabsley, M., 2010, *Baylisascaris* in Florida raccoons: Athens, University of Georgia School of Veterinary Medicine, SCWDS Briefs, v. 26, p. 2–3.
- Yeager, L.E., and Rennels, R.G., 1943, Fur yield and autumn foods of the raccoon in Illinois river bottom lands: Journal of Wildlife Management, v. 7, p. 45–60.
- Yeitz, J.L., Gillin, C.M., Bildfell, R.J., and DeBess, E.E., 2009, Prevalence of *Baylisascaris procyonis* in raccoons (*Procyon lotor*) in Portland, Oregon, USA: Journal of Wildlife Diseases, v. 45, p. 14–18.
- Yoshikawa, M., Nishiofuku, M., Moriya, K., O uji, Y., Ishizaka, S., Kasahara, K., Mikasa, K., Harai, T., Mizuno, Y., Ogawa, S., Nakamura, T., Maruyama, H., and Akao, N., 2008, A familial case of visceral toxocariasis due to consumption of raw bovine liver: Parasitology International, v. 57, p. 525–529.
- Zhang, J.S., Daszak, P., Huang, H.L., Yang, G.Y., Kilpatrick, A.M., and Zhang, S., 2007, Parasite threat to panda conservation: EcoHealth, v. 5, p. 6–9.
- Zimmerman, D., Dangoudoubiyam, S., and Kazacos, K.R., 2010, Human serological testing for *Baylisascaris procyonis* in nonhuman primates: Proceedings of the Joint Conference of the American Association of Zoo Veterinarians and American Association of Wildlife Veterinarians, South Padre Island, Texas, October 2010, p. 124.

Glossary

Terms are defined relative to meanings within this publication.

A

anthelmintic A drug or other agent that kills or expels worm parasites, especially intestinal worms. *See also* parasite.

antibodies Proteins formed in the body of a vertebrate that are used by the immune system to identify and neutralize the effects of foreign invading proteins, called antigens, coming from bacteria, viruses, parasites, and their enzymes or other proteins. *See also* antigens, parasite, vertebrate.

antigens Foreign proteins and other substances that, upon entering the body, stimulate the host's immune system to produce protective antibodies and immune cells as a means of protecting the host from harmful invasion. *See also* antibodies, host.

ascarid Large roundworms in the taxonomic phylum Nematoda that live in the intestines of vertebrates; order Ascaridida, superfamily Ascaridoidea. Includes *Ascaris*, *Baylisascaris*, *Toxocara*, and others. *See also* nematode, taxonomy, vertebrate.

asymptomatic Without symptoms, or producing no symptoms. *See also* symptoms.

ataxia An inability to coordinate muscle activity during voluntary movement; may involve the limbs, head, or trunk.

B

Baermann funnel A funnel apparatus used to isolate parasite larvae from animal tissues or soil, based on the principle of continued activity and penetration through mesh in a warm solution (saline or water). *See also* larva, parasite.

baylisascariasis Infection or disease caused by nematodes in the genus *Baylisascaris*; usually involves larval infection (visceral, ocular, neural larva migrans). *See also* genus, larva, nematode, viscera, neural larva migrans (NLM), ocular larva migrans (OLM).

bear Any of the carnivorous or omnivorous mammals of the family Ursidae, having massive bodies, coarse heavy fur, relatively short limbs, almost rudimentary tails, and walking with the entire sole and heel of the foot on the ground. *See also* carnivorous, mammals, omnivorous, taxonomy.

birds Warm-blooded vertebrates with wings and feathers, belonging to the class Aves. The wings are poorly developed for some species of flightless birds. *See also* vertebrate.

C

cache, caching To hoard, stockpile, store up, collect. Used to refer to the behavior of rodents such as the Allegheny woodrat and other packrats that habitually collect items and store them in their middens. *See also* midden, rodent, woodrat.

cacomistle A carnivorous procyonid mammal, similar in appearance to the ringtail and found from southern Mexico to western Panama. *See also* carnivorous, mammals, procyonid, ringtail.

canids Carnivorous mammals within the family Canidae (for example, wolves, coyotes, foxes, and other doglike animals). *See also* carnivorous, taxonomy.

carnivore, carnivorous A flesh-eating mammal of the order Carnivora, comprising the wolves, bears, raccoons, cats, weasels, etc. Their teeth are adapted for feeding on flesh. *See also* bear, canids, mammals, raccoon.

central nervous system (CNS) The part of the nervous system comprising the brain and spinal cord.

cerebrospinal Relating to the brain and the spinal cord.

cerebrospinal fluid (CSF) The fluid in the ventricles of the brain and surrounding the spinal cord. *See also* cerebrospinal.

cerebrospinal nematodiasis Invasion of the brain and (or) spinal cord by nematode larvae. An older term referring only to nematodes, this has been replaced by the broader classification called neural larva migrans. *See also* cerebrospinal, larva, nematode, neural larva migrans.

clinical Readily observable.

clinical sign Objective evidence of disease or injury that can be perceived by an examiner. *See also* clinical.

coati A tropical American carnivore of the genus *Nasua*, related to the raccoon, having an elongated body, long, ringed tail, and a slender, flexible snout. *See also* carnivore, genus, raccoon, taxonomy.

coma, comatose A state of deep unconsciousness from which a person or animal cannot be aroused. Such individuals cannot react to events in their environment.

communicable disease An illness caused by a specific infectious agent or its toxic products, arising through transmission of that agent or its products from an infected person, animal, or inanimate reservoir directly or indirectly (via intermediate plant or animal host) to a susceptible host. *See also* host, intermediate host.

companion animals Animals maintained by humans as pets (such as dogs, cats, captive wildlife, horses, etc.).

computed tomography (CT) Also known as computerized axial tomography, an imaging process that demonstrates various bodily structures based on their ability to block an x-ray beam, using a computer to manipulate ("window") the volume of data that is generated by the scanner.

conure Any of several small, long-tailed New World parrots, especially of the genus *Aratinga*, certain species of which are often kept as pets. Also referred to as large parakeets. *See also* genus, taxonomy.

cortical Relating to the outer layer of the cerebrum, the part of the brain which coordinates the body's sensory and motor information.

covert Something that is concealed, hidden, secret, or disguised. A covert infection is one that is present but with non-specific clinical signs that cannot be specifically diagnosed. Covert infections may be detected by isolating the agent or its antigens or by detecting specific antibodies in the serum. *See also* antibodies, antigens, clinical sign, serum.

D

definitive host A host in which a parasite reaches the adult stage or undergoes sexual reproduction. *See also* host, parasite.

dementia A pattern of mental decline caused by different diseases or conditions, such as brain injury, infection, degenerative diseases, adverse drug reactions, etc.

developmental delay The developmental condition wherein a child does not demonstrate abilities and skills commonly found in other children in the same age group. Developmental delays may involve physical abilities (gross or fine motor skills), language, or personal or social skills.

diffuse unilateral subacute neuroretinitis (DUSN) A type of ocular larva migrans resulting in inflammatory and degenerative changes to the retina, retinal vessels, and optic nerve head, caused by larvae of *Baylisascaris*, *Toxocara*, *Ancylostoma*, *Alaria*, and probably other parasites. *See also* inflammation, ocular larva migrans, parasite.

DNA Deoxyribonucleic acid, a nucleic acid found mainly in the chromosomes of an organism that contains the hereditary information of that organism.

E

emaciated Abnormally thin, caused by lack of nutrition or by disease.

encephalitis Inflammation of the substance of the brain.

enzootic Occurring commonly within an animal population or a geographical area.

enzyme-linked immunosorbent assay (ELISA) A laboratory test used to detect the presence of either antigen or antibody in a sample using an enzyme reagent that generates a color reaction.

eosinophil A white blood cell involved in combating parasitic and certain other infections and also involved in allergic reactions. *See also* eosinophilia, helminth, parasite.

eosinophilia An abnormally increased number of eosinophils, a type of white blood cell, in the blood. *See also* eosinophil.

eosinophilic meningitis or meningoencephalitis A type of inflammation of the brain and its coverings in which white blood cells called eosinophils are the predominant cell type; eosinophils usually increase in response to specific antigens produced by helminth larvae, fungi, or other agents. *See also* antigen, eosinophil, helminth, inflammation, parasite.

epidemiology The study of the causes, occurrence, and control of disease in populations.

excretory-secretory (ES) antigens Metabolic antigens (proteins) excreted or secreted by living parasites such as helminth larvae during migration or feeding. These antigens include digestive enzymes, nitrogenous and other waste products, proteins shed from the surface, and other substances. Immune responses of the host are often directed against ES antigens produced by migrating larvae. *See also* antigens, helminth, host, larva, parasite.

exotic pet A pet of foreign origin or character; not a native species, but introduced from abroad.

F

fecal examination Examination of samples of feces for infectious and parasitic agents. Usually refers to examination for parasite eggs, larvae, cysts, or other stages. *See also* feces, larvae, parasite.

fecal flotation A method of examining samples of feces in which parasite stages (eggs, larvae, cysts) are isolated from feces by using flotation on high density solutions, usually various salts or sugar. *See also* feces, larvae, parasite.

feces Waste matter discharged from the intestines through the anus; excrement.

G

general practitioner A medical professional, such as a physician or veterinarian, whose practice is not limited to any specific branch of medicine or class of diseases.

genus, genera A taxonomic group of similar species; similar genera are grouped into families. *See also* species, taxonomy.

geophagia Eating earthy matter, especially soil or sand.

granuloma An inflammatory nodule, tumor or growth composed of connective tissue and other cells, often forming around helminth (worm) larvae or other organisms in body tissues. *See also* helminth, larva.

H

helminth A worm or wormlike organism. In a medical context, refers to worm parasites, including nematodes (roundworms), cestodes (tapeworms), trematodes (flukes), and acanthocephalans (thorny-headed worms). *See also* parasite.

hemorrhage A profuse discharge of blood, as from a ruptured blood vessel; bleeding.

histology, histological The study of the microscopic structure of tissues.

histopathology The science dealing with the histological structure of abnormal or diseased tissue; pathological histology. *See also* histology, pathological.

host A living plant or animal that harbors and (or) nourishes microbes, viruses, or parasites. *See also* definitive host, paratenic host, parasite.

I

indirect immunofluorescence A diagnostic method using a fluorescence microscope to detect specific antigens (proteins, etc.) in tissues based on their binding of antibodies carrying fluorescent dyes. *See also* antibodies, antigens.

infectious disease A disease resulting from infection with a pathogenic microbial agent. *See also* pathogenic.

inflammation Redness, swelling, pain, tenderness, heat, and disturbed function of an area of the body, especially as a reaction of tissues to injurious agents.

intermediate host A host in which a parasite undergoes essential development of intermediate or larval stages but not to sexual maturity. *See also* host, parasite.

invertebrates Animals lacking a spinal column, for example, insects and helminth (worm) parasites; vertebrates, in contrast, possess a spinal column. *See also* helminth.

isolate, isolation To separate something of interest from surrounding material in order to facilitate further study and identification.

J

K

kinkajou An arboreal carnivore with a prehensile tail, *Potos flavus*, of Central and South America, related to the raccoon and coati. *See also* carnivore, coati, raccoon.

L

larva, larvae, larval An immature stage of an organism that is fundamentally different from the adult.

larva migrans (LM) The prolonged migration and persistence of helminth larvae in the organs and tissues of humans and animals. *See also* helminth, larva, parasite.

larvicidal Pertaining to an agent, such as an anthelmintic drug, with the ability to kill larvae. *See also* anthelmintic.

lesion An abnormal change in the appearance of tissue or loss of normal function due to pathogens, injury, or other causes. *See also* pathogen.

M

magnetic resonance imaging (MRI) An imaging method that detects various bodily structures in great detail by using powerful magnetic fields to align the magnetization of atomic nuclei in cells in the tissues.

mammals Warm-blooded vertebrate animals that possess hair during some part of their life and suckle their young. *See also* vertebrate.

midden A dunghill, debris, or garbage pile, or a pile of refuse. Rodents such as ground squirrels and woodrats may

use burrows or other areas for food storage, and in the case of woodrats, also known as packrats, various items, including food material, animal bones, fecal material, and disparate shiny or interesting objects, may be cached in these large debris piles. *See also* cache, rodent, woodrat.

N

necropsy Examination and dissection of an animal after death, usually to determine a cause of death; postmortem examination.

nematode Unsegmented, cylindrical parasitic worm of the class Nematoda; roundworm.

neural larva migrans (NLM) Invasion of the brain and (or) spinal cord by helminth larvae, such as nematodes in the genera *Baylisascaris* and *Toxocara*. The raccoon ascarid, *B. procyonis*, is a well-known cause of NLM in humans and animals. *See also* ascarid, genus, helminth, nematode, parasite, raccoon.

neurologic disease A disease affecting the nervous system (brain, spinal cord, etc.).

neurologist A medical professional, such as a physician or a veterinarian, who specializes in diseases and conditions of the nervous system.

neurotropic Having a predilection for the nervous system or nervous tissue.

O

ocular larva migrans (OLM) Invasion of the eye by helminth larvae, such as nematodes in the genera *Baylisascaris* and *Toxocara*. *See also* genus, helminth, larvae, nematode, parasite.

omnivorous Having a diet of both plants and animals.

ophthalmologist A medical professional, such as a physician or a veterinarian, who specializes in diseases of the eye.

P

parasite, parasitic An organism that lives at least part of its life cycle on or within another organism (the host) upon which it is physiologically dependent and to which it causes harm in some way. In a parasitologic or medical context, it usually refers to animal agents, that is, protozoa, helminths, and arthropods. *See also* helminth, host.

paratenic host A host in which a parasite survives without undergoing required or essential development. A paratenic host accumulates and maintains intermediate or larval stages of a parasite which may undergo growth, but is not essential or required in the parasite's life cycle. Also known as a transport host. *See also* host, parasite, parasitosis.

patent Refers to a mature parasitic infection that results in the appearance of parasite eggs or larvae in or from the host. *See also* host, larva, parasitic, prepatent period.

pathogen, pathogenic Any organism capable of producing disease; typically refers to microorganisms (bacteria, viruses,

protozoa), but broadly includes all disease-producing agents, including worm parasites. *See also* parasite.

pathogenicity The ability of an organism to cause disease.

pathology The study of the structural and functional effects of disease.

pathological Pertaining to pathology. *See also* clinical sign, histopathology, pathology, symptoms.

pediatrician A physician who specializes in the diseases of children.

peridomestic Around or in the vicinity of human habitation.

pheasant Long-tailed and often brightly colored Old World gallinaceous birds of the family Phasianidae. *See also* birds.

pharmacokinetics The absorption, movement, and other characteristics of distribution and elimination of drugs from the body.

phylogenetics The study of evolutionary relatedness among groups of organisms (such as species and populations) using molecular sequencing and morphological data, useful in biological systematics and taxonomy.

pica An eating disorder characterized by compulsive craving and eating of nonnutritive substances that may include clay, dirt, sand, chalk, paper, etc.

polymerase chain reaction (PCR) A molecular biologic technique that uses an enzyme (deoxyribonucleic acid [DNA] polymerase) and short specific DNA fragments (primers) to enable selective and repeated amplification of a single or a few copies of a piece of DNA across many orders of magnitude, generating thousands to millions of copies of a particular DNA sequence, which can then be detected using gel electrophoresis. The method has become very important and widespread for the detection and diagnosis of pathogens in bodily tissues, fluids and other samples. *See also* DNA.

population A group of organisms inhabiting a specific area or possessing a specific trait.

poultry A general term for farmed domestic birds, including chickens, turkeys, ducks, and geese. *See also* birds.

predator An animal that captures, kills, and eats other animals for food.

prepatent period The period of time from initial infection with a parasite until one can demonstrate that the host is infected by finding stages of the parasite (eggs, larvae, etc.) in or from the host; also known as the biological incubation period. The patent period is the period of time from first demonstration of a parasitic infection (by finding eggs, larvae, etc.) until one can no longer demonstrate that the host is infected. *See also* host, larvae, parasite, patent.

prevalence The total number of cases of a disease in a population at a given time. Also, the proportion of individuals found to be positive (infected) for a pathogen or parasite

of those individuals tested or examined. *See also* pathogen, parasite, population.

primate Any of various omnivorous mammals of the order Primates, comprising humans, the apes, Old and New World monkeys, lemurs, and tarsiers, that are especially distinguished by the use of hands, varied locomotion, and complex social behavior. *See also* omnivore, taxonomy.

procyonid A mammal within the taxonomic family Procyonidae. They are relatively small, omnivorous New World mammals including raccoons, coatis, kinkajous, olingos, and ringtails. Most procyonids have distinct masklike facial markings and banded tails. *See also* coati, mammals, omnivorous, raccoon, ringtail, taxonomy.

pseudoparasite From a diagnostic standpoint, nonparasite material or artifacts (for example, pollen, spores, plant hairs, etc.) that are mistaken for parasite stages.

Q

quail Various small, short-tailed gallinaceous birds of the family Phasianidae. *See also* birds, taxonomy.

R

rabbit Small, long-eared mammals in the family Leporidae (rabbits and hares) of the order Lagomorpha (rabbits, hares, and pikas). *See also* mammals, taxonomy.

raccoon A nocturnal carnivore, *Procyon lotor*, in the family Procyonidae, having a masklike black stripe across the eyes, a sharp snout, and a bushy, ringed tail, native to North and Central America. *See also* carnivore, procyonid, taxonomy.

raccoon latrine An area of communal defecation by raccoons, where their feces accumulate, sometimes in substantial amounts. Often found on logs, large rocks, at the bases of trees, in barns and other outbuildings, and on rooftops.

raptor A predatory bird such as a hawk, eagle, and owl, with bill and claws adapted for seizing prey. *See also* birds.

ratite A member of a diverse group of large, flightless birds, including ostrich, emu, rhea, cassowary, and kiwi.

recombinant antigen A protein produced using recombinant DNA technology. *See also* antigens, recombinant DNA.

recombinant DNA DNA produced by combining genetic material from two or more sources by means of genetic engineering. Often used to express diagnostic or other proteins encoded by DNA sequences by cloning them into bacteria or yeasts. *See also* DNA.

ringtail A carnivorous procyonid mammal, *Bassariscus astutus*, of Mexico and the southwestern United States, related to the raccoon but smaller, with a sharper snout and longer, bushy ringed tail. *See also* carnivorous, mammals, procyonid.

rodent A diverse group of mammals characterized by incisor teeth that grow throughout life. Species within the order Rodentia include mice, rats, squirrels, chipmunks, voles,

gophers, marmots, beavers, porcupines, and many others. *See also* mammals, mice, species, taxonomy, vole.

S

- scavenger** An animal, such as a vulture, crow, hyena, and jackal, that feeds on carcasses, other carrion, and refuse.
- serology** Laboratory evaluations of the serum portion of the blood for the purpose of detecting and measuring host antibody levels and responses to infectious agents and other antigens. *See also* antibodies, host, serum.
- seropositive** The presence of an antibody specific to an infectious agent or other antigen in the blood as determined by a laboratory test. *See also* antibodies, antigens, serum.
- serum** The pale fluid that remains after blood has clotted. It contains a large amount and variety of proteins including antibodies and other substances. *See also* antibodies, seropositive.
- shrew** A small molelike omnivorous mammal in the order Soricomorpha, family Soricidae, possessing sharp, spikelike teeth, poor eyesight, and excellent senses of hearing and smell. They are very active, with voracious appetites and unusually high metabolic rates. *See also* mammals, omnivorous, taxonomy.
- skunk** Several species of carnivores within the family Mephitidae well-known for their pungent anal glands; specifically, the striped, hooded, spotted, and hog-nosed skunk. *See also* carnivore, species.
- somatic (tissues, migration)** Pertaining to the body wall proper (muscles, connective tissue, etc.) as opposed to the viscera. *See also* viscera.
- species** A population of organisms whose members are able to breed among themselves and produce fertile offspring. More precise determinations of species are based on similarity of deoxyribonucleic acid (DNA). *See also* DNA, population, taxonomy.
- specificity** The restriction of a parasite to one or more species of hosts, that is, the degree to which a parasite is able to develop in more than one host species. *See also* host, parasite, species.
- squirrel** Small to medium-sized arboreal rodents in the family Sciuridae, having long, bushy tails and strong hind legs.
- stage** Any particular form in the life cycle of a parasite that can be distinguished from all of its other forms. *See also* parasite.
- stupor, stuporous** A state of impaired consciousness in which the patient shows a marked diminution in reactivity to environmental stimuli and can be aroused only by continual stimulation.
- subclinical** A condition without overt clinical manifestations, yet sometimes able to be detected using specialized equipment or procedures. *See also* clinical.

symptoms Subjective indications of a disorder or disease, experienced by an individual as a change from normal function, sensation, or appearance.

T

taxonomic, taxonomy The systematic principles and procedures of grouping and arranging organisms into a hierarchical framework (below).

Taxonomic hierarchy, from general to specific
Kingdom
Phylum
Class
Order
Family
Subfamily
Genus
Species

- Toxocara** A genus of large roundworms or ascarids (nematodes) that includes species infecting dogs, cats, foxes, and other carnivores. *See also* ascarid, carnivore, nematode, taxonomy, toxocariasis, toxocaral.
 - toxocaral** Relating to infection or disease caused by *Toxocara* roundworms. *See also* *Toxocara*.
 - translocation** Human capture of wildlife at one geographic area and their transportation and release at a different geographic area.
 - transplacental** Transmitted across the placenta. Some infectious agents and parasites are transmitted from mother to offspring in utero across the placenta. *See also* parasite.
- U
- ungulate** A hoofed, grazing mammal.
- V
- viscera, visceral** The organs in the cavities of the body, especially those in the abdominal cavity; pertaining to those organs.
 - visceral larva migrans (VLM)** Invasion of the viscera (liver, lungs, etc.) by helminth larvae, such as nematodes in the genera *Baylisascaris* and *Toxocara*. *See also* helminth, larvae, nematode, parasite, viscera, *Toxocara*.
 - voles** Small rodents of the genus *Microtus* and related genera that typically have a stout body, rather blunt nose (compared to mice), and small ears. *See also* genus, mice, rodent.
- W
- waterfowl** Birds within the family Anatidae, including species of ducks, geese, and swans. *See also* birds, taxonomy.

Western blotting A laboratory diagnostic format used to detect reactivity to specific proteins in a tissue homogenate, extract, or complex mixture by separating the native proteins by gel electrophoresis, transferring them to a membrane, reacting the separated proteins with serum (that is, antibodies), and detecting resultant antigen-antibody reactions using a secondary antibody linked to a reporter enzyme that drives a colorimetric reaction. *See also* antibody, antigen, serum.

woodrat Medium to large rodents (order Rodentia) in the genus *Neotoma*, also known as packrats. Have a ratlike appearance with long tails, large ears, and large black eyes, and a characteristic behavior of gathering food material, bones, feces, and other objects and caching them in middens in or near their den. *See also* cache, feces, genus, midden, rodent, taxonomy.

X**Y****Z**

zoonosis An infection or disease of animals that can be transmitted to humans.

zoonotic Of or relating to or constituting a zoonosis. *See also* zoonosis.

Appendixes

Appendix 1. Common and scientific names of animals cited.

Appendix 2. Cases of *Baylisascaris* neural larva migrans in pets.

Appendix 3. Cases of *Baylisascaris* neural larval migrans in animal facilities.

Appendix 1. Common and scientific names of animals cited.

Common name	Scientific name
Mammals	
Allegheny woodrat	<i>Neotoma magister</i>
American badger	<i>Taxidea taxus</i>
American beaver	<i>Castor canadensis</i>
American red squirrel	<i>Tamiasciurus hudsonicus</i>
Bennett's wallaby	<i>Macropus rufogriseus rufogriseus</i>
Black-and-white ruffed lemur	<i>Varecia variegata</i>
Black-mantled tamarin	<i>Saguinus nigricollis</i>
Black-tailed prairie dog	<i>Cynomys ludovicianus</i>
Bornean orangutan	<i>Pongo pygmaeus</i>
Botta's pocket gopher	<i>Thomomys bottae</i>
Brazilian porcupine	<i>Coendou prehensilis</i>
Brown rat (or laboratory rat)	<i>Rattus norvegicus</i>
Cacomistle	<i>Bassariscus sumichrasti</i>
California ground squirrel	<i>Otospermophilus beecheyi</i>
California pocket mouse	<i>Chaetodipus californicus</i>
Capybara	<i>Hydrochoerus hydrochaeris</i>
Coati	<i>Nasua narica</i> , <i>N. nasua</i>
Common squirrel monkey	<i>Saimiri sciureus</i>
Coquerel's giant mouse lemur	<i>Mirza coquereli</i>
Cottontop tamarin	<i>Saguinus oedipus</i>
Coyote	<i>Canis latrans</i>
Cozumel raccoon	<i>Procyon pygmaeus</i>
Crab-eating macaque	<i>Macaca fascicularis</i>
Crab-eating raccoon	<i>Procyon cancrivorus</i>
De Brazza's monkey	<i>Cercopithecus neglectus</i>
Deer mouse	<i>Peromyscus maniculatus</i>
Desert cottontail	<i>Sylvilagus audubonii</i>
Diana monkey	<i>Cercopithecus diana</i>
Domestic cat	<i>Felis catus</i>
Domestic cow	<i>Bos taurus</i>
Domestic dog	<i>Canis lupus familiaris</i>

Appendix 1. Common and scientific names of animals cited.—Continued

Common name	Scientific name
Mammals—Continued	
Domestic ferret (domesticated European polecat)	<i>Mustela putorius furo</i>
Domestic pig	<i>Sus scrofa domesticus</i>
Domestic sheep	<i>Ovis aries</i>
Douglas squirrel	<i>Tamiasciurus douglasii</i>
Dusky-footed woodrat	<i>Neotoma fuscipes</i>
Eastern chipmunk	<i>Tamias striatus</i>
Eastern cottontail	<i>Sylvilagus floridanus</i>
Eastern fox squirrel	<i>Sciurus niger</i>
Eastern gray squirrel	<i>Sciurus carolinensis</i>
Emperor tamarin	<i>Saguinus imperator</i>
European rabbit (domesticated)	<i>Oryctolagus cuniculus</i>
Fisher	<i>Martes pennati</i>
Francois' langur	<i>Trachypithecus francoisi</i>
Giant panda	<i>Ailuropoda melanoleuca</i>
Golden hamster	<i>Mesocricetus auratus</i>
Golden-headed lion tamarin	<i>Leontopithecus chrysomelas</i>
Guinea pig (domesticated)	<i>Cavia porcellus</i>
Hamadryas baboon	<i>Papio hamadryas</i>
Hispid cotton rat	<i>Sigmodon hispidus</i>
House mouse (or laboratory mouse)	<i>Mus musculus</i>
Human	<i>Homo sapiens</i>
Japanese macaque	<i>Macaca fuscata fuscata</i>
Kinkajou	<i>Potos flavus</i>
Least weasel	<i>Mustela nivalis</i>
Lion-tailed macaque	<i>Macaca silenus</i>
Long-nosed potoroo	<i>Potorous tridactylus</i>
Long-tailed chinchilla	<i>Chinchilla lanigera</i>
Long-tailed weasel	<i>Mustela frenata</i>
Mantled guereza	<i>Colobus guereza kikuyuensis</i>
Marten	<i>Martes americana</i>
Meadow jumping mouse	<i>Zapus hudsonius</i>
Meadow vole	<i>Microtus pennsylvanicus</i>

Appendix 1. Common and scientific names of animals cited.—Continued

Common name	Scientific name
Mammals—Continued	
Mohol bushbaby	<i>Galago moholi</i>
Mongolian gerbil	<i>Meriones unguiculatus</i>
Mountain beaver	<i>Aplodontia rufa</i>
Muskrat	<i>Ondatra zibethicus</i>
North American porcupine	<i>Erethizon dorsatum</i>
Northern olingo	<i>Bassaricyon gabbii</i>
Northern short-tailed shrew	<i>Blarina brevicauda</i>
Northern white-cheeked gibbon	<i>Nomascus leucogenys</i>
Nutria	<i>Myocastor coypus</i>
Olive baboon	<i>Papio anubis</i>
Patagonian mara	<i>Dolichotis patagonum</i>
Prairie vole	<i>Microtus ochrogaster</i>
Prevost's squirrel	<i>Callosciurus prevostii</i>
Quoll	<i>Dasyurus</i> spp.
Raccoon	<i>Procyon lotor</i>
Red fox	<i>Vulpes vulpes</i>
Red kangaroo	<i>Macropus rufus</i>
Red ruffed lemur	<i>Varecia rubra</i>
Red-handed or Midas tamarin	<i>Saguinus midas</i>
Red-tailed squirrel	<i>Sciurus granatensis</i>
Rhesus macaque	<i>Macaca mulatta</i>
Ringtail	<i>Bassariscus astutus</i>
Ring-tailed lemur	<i>Lemur catta</i>
Rodrigues flying fox	<i>Pteropus rodricensis</i>
Siamang	<i>Symphalangus syndactylus</i>
Southern flying squirrel	<i>Glaucomys volans</i>
Southern sea otter	<i>Enhydra lutris nereis</i>
Spider monkey	<i>Ateles</i> spp.
Striped skunk	<i>Mephitis mephitis</i>
Sumatran orangutan	<i>Pongo abelii</i>
Tasmanian devil	<i>Sarcophilus harrisii</i>
Thirteen-lined ground squirrel	<i>Ictidomys tridecemlineatus</i>

Appendix 1. Common and scientific names of animals cited.—Continued

Common name	Scientific name
Mammals—Continued	
Tiger quoll	<i>Dasyurus maculatus</i>
Townsend's mole	<i>Scapanus townsendii</i>
Virginia opossum	<i>Didelphis virginiana</i>
Western gray squirrel	<i>Sciurus griseus</i>
Western harvest mouse	<i>Reithrodontomys megalotis</i>
Western lowland gorilla	<i>Gorilla gorilla gorilla</i>
Western pocket gopher	<i>Thomomys mazama</i>
White-eared titi monkey	<i>Callicebus donacophilus</i>
White-footed mouse	<i>Peromyscus leucopus</i>
White-handed gibbon	<i>Hylobates lar</i>
White-headed lemur	<i>Eulemur albifrons</i>
White-headed or Geoffroy's marmoset	<i>Callithrix geoffroyi</i>
White-tailed deer	<i>Odocoileus virginianus</i>
Wolf	<i>Canis lupus</i>
Woodchuck	<i>Marmota monax</i>
Woylie (brush-tailed bettong)	<i>Bettongia penicillata</i>
Yellow-footed rock wallaby	<i>Petrogale xanthopus</i>
Birds	
African grey parrot	<i>Psittacus erithacus</i>
American crow	<i>Corvus brachyrhynchos</i>
American robin	<i>Turdus migratorius</i>
Australian brushturkey	<i>Alectura lathamii</i>
Barn owl	<i>Tyto alba</i>
Black-capped chickadee	<i>Parus atricapillus</i>
Black-crowned night heron	<i>Nycticorax nycticorax</i>
Blue jay	<i>Cyanocitta cristata</i>
Blue-and-yellow or blue-and-gold macaw	<i>Ara ararauna</i>
Blue-crowned parakeet or conure	<i>Aratinga acuticaudata</i>
Blue-fronted Amazon	<i>Amazona aestiva</i>
Blue-naped mousebird	<i>Urocolius macrourus</i>
Brown thrasher	<i>Toxostoma rufum</i>
Budgerigar	<i>Melopsittacus undulatus</i>

Appendix 1. Common and scientific names of animals cited.—Continued

Common name	Scientific name
Birds—Continued	
Burrowing parrot	<i>Cyanoliseus patagonus</i>
Bushtit	<i>Psaltiriparus minimus</i>
California quail	<i>Callipepla californica</i>
California thrasher	<i>Toxostoma redivivum</i>
Carolina wren	<i>Thryothorus ludovicianus</i>
Chukar	<i>Alectoris chukar</i>
Cockatiel	<i>Nymphicus hollandicus</i>
Common canary	<i>Serinus canaria</i>
Common pheasant	<i>Phasianus colchicus</i>
Cuban Amazon	<i>Amazona leucocephala</i>
Dark-eyed junco	<i>Junco hyemalis</i>
Diamond dove	<i>Geopelia cuneata</i>
Domestic canary	<i>Serinus canaria domestica</i>
Domestic chicken	<i>Gallus gallus domesticus</i>
Domestic duck	<i>Anas platyrhynchos domesticus</i>
Downy woodpecker	<i>Picoides pubescens</i>
Eastern rosella	<i>Platycercus eximius</i>
Eastern screech owl	<i>Otus asio</i>
Emu	<i>Dromaius novaehollandiae</i>
European starling	<i>Sturnus vulgaris</i>
Galah	<i>Eolophus roseicapilla</i>
Greater rhea	<i>Rhea americana</i>
Greater roadrunner	<i>Geococcyx californianus</i>
Green-naped lorikeet	<i>Trichoglossus haematodus haematodus</i>
Helmeted guineafowl	<i>Numida meleagris</i>
Hermit thrush	<i>Catharus guttatus</i>
House finch	<i>Carpodacus mexicanus</i>
House sparrow	<i>Passer domesticus</i>
House wren	<i>Troglodytes aedon</i>
Hybrid blue-and-yellow X Scarlet macaw ("Catalina" macaw)	<i>Ara ararauna</i> X <i>A. macao</i>
Inca tern	<i>Larosterna inca</i>
Indian peafowl	<i>Pavo cristatus</i>

Appendix 1. Common and scientific names of animals cited.—Continued

Common name	Scientific name
Birds—Continued	
Loggerhead shrike	<i>Lanius ludovicianus</i>
Lovebirds	<i>Agapornis</i> spp.
Mallard X	<i>Anas platyrhynchos</i> X
Marigold (Edward's) lorikeet	<i>Trichoglossus capistratus</i>
Military macaw	<i>Ara militaris</i>
Mourning dove	<i>Zenaida macroura</i>
Northern bobwhite	<i>Colinus virginianus</i>
Northern cardinal	<i>Cardinalis cardinalis</i>
Northern flicker	<i>Colaptes auratus</i>
Northern mockingbird	<i>Mimus polyglottos</i>
Northern red-billed hornbill	<i>Tockus erythrorhynchus</i>
Orange-fronted parakeet or conure	<i>Aratinga canicularis</i>
Ornate lorikeet	<i>Trichoglossus ornatus</i>
Ostrich	<i>Struthio camelus</i>
Ovenbird	<i>Seiurus aurocapillus</i>
Rainbow lorikeet	<i>Trichoglossus haematodus</i>
Red-and-green macaw	<i>Ara chloropterus</i>
Red-crowned (green-cheeked) Amazon	<i>Amazona viridigenalis</i>
Red-tailed black cockatoo	<i>Calyptorhynchus banksii</i>
Rock partridge	<i>Alectoris graeca</i>
Rock pigeon	<i>Columba livia</i>
Rosy-faced lovebird	<i>Agapornis roseicollis</i>
Ruffed grouse	<i>Bonasa umbellus</i>
Salmon-crested or moluccan cockatoo	<i>Cacatua moluccensis</i>
Sanderling	<i>Calidris alba</i>
Scarlet macaw	<i>Ara macao</i>
Southern screamer	<i>Chauna torquata</i>
Speckled mousebird	<i>Colius striatus</i>
Spotted towhee	<i>Pipilo maculatus</i>
Sun parakeet or conure	<i>Aratinga solstitialis</i>
Swainson's lorikeet	<i>Trichoglossus haematodus moluccanus</i>
Swainson's thrush	<i>Catharus ustulatus</i>

Appendix 1. Common and scientific names of animals cited.—Continued

Common name	Scientific name
Birds—Continued	
Thick-billed parrot	<i>Rhynchopsitta pachyrhyncha</i>
Tufted titmouse	<i>Baeolophus bicolor</i>
Western scrub jay	<i>Aphelocoma californica</i>
White (umbrella) cockatoo	<i>Cacatua alba</i>
White-breasted nuthatch	<i>Sitta carolinensis</i>
Wild turkey	<i>Meleagris gallopavo</i>
Wood thrush	<i>Hylocichla mustelina</i>
Yellow-backed lorikeet	<i>Lorius garrulus flavopalliatu</i>
Yellow-headed Amazon or yellow-headed parrot	<i>Amazona oratrix</i>
Yellow-naped Amazon	<i>Amazona auropalliata</i>
Yellow-rumped warbler	<i>Dendroica coronata</i>
Roundworms (nematodes)	
Dog roundworm	<i>Toxocara canis</i>
Raccoon roundworm	<i>Baylisascaris procyonis</i>
Hookworms (nematodes)	
Dog and cat hookworms	Genus <i>Ancylostoma</i>
Flatworms or flukes (trematodes)	
Intestinal flukes of carnivores	Genus <i>Alaria</i>
Insects	
Bed bugs	Genus <i>Cimex</i>

Appendix 2. Cases of *Baylisascaris* neural larva migrans in pets.

[NR, not reported or details unavailable; >, greater than]

Animal(s)	Location	Deaths or animals affected per total number of animals	Source of infection	Reference
Dog	Michigan	1 of 1	The owner also had a raccoon that shed roundworms in its feces. A puppy was exposed to the raccoon and its environment.	Thomas (1988).
Dog	Indiana	1 of 3	A puppy was housed with two littermates in a building that also housed a raccoon in a wire cage. Puppies had access to an area around the raccoon cage that was littered with feces and food.	Rudmann and others (1996).
Dog	California	1 of 1	A dog had access to a small property known to contain raccoon latrines.	H.R. Galano and others, unpub. data (2005).
Rabbits	Indiana	2 of 2	The owner housed a wild young raccoon for 8 months in the same cage until 3 months prior to using it for the rabbits. Raccoon feces were still present in the cage when it was used for the rabbits.	D.W. Knapp and K.R. Kazacos, unpub. data (1985).
Rabbit	Indiana	1	A pet rabbit was placed in a cage that 2 years previously had housed two juvenile raccoons for rehabilitation. At no time did the raccoons receive any treatments for parasites.	J.A. Engelhardt, unpub. data (1987).
Rabbits	Washington	4 of 4	Rabbits were kept by two owners and had access to an outdoor enclosure and a yard. Raccoons were common in the area and often were seen by the owners.	Deeb and DiGiacomo (1994).
Rabbits	Illinois	2 of 2	House rabbits were let out in the backyard in Chicago where raccoons were common.	K.R. Kazacos, unpub. data (1996).
Golden hamster	Washington	1 of 1	NR	M.M. Garner, written commun. (2010).
North American porcupines	Indiana	2 of 2	Two pet porcupines were housed in a cage previously occupied by raccoons. The porcupines also had access to the ground area around the cage. Soil samples around the cage contained infective <i>B. procyonis</i> eggs.	Fitzgerald and others (1991).
Cockatiels	Iowa	3 of 3	The birds were briefly housed in a cage previously used for two young raccoons.	Myers and others (1983).
Canaries	California	12 of 22	Twenty-two canaries were housed in an outdoor aviary. Raccoons were commonly seen near the aviary.	Loretti and others (2008).
Cockatoo	Kansas	1 of 1	A cockatoo owned by a wildlife rehabilitator was intermittently exposed to a cage previously used to house juvenile raccoons.	Wolf and others (2007).
Spider monkey	Massachusetts	1 of 1	A spider monkey was housed in an area where raccoons had been kept previously.	Garlick and others (1996).
Parrots and parakeets	Indiana	10 of 10	The birds were fed a seed mixture that was stored in a person's garage and became contaminated by wild raccoons that had access to the area.	A.M. Lennox and others, unpub. data (1996); Lennox and others (2015).
Scarlet macaws	Iowa	2 of 2	NR	M.A. Nieves and others, unpub. data (1989).
Pigeons	Nebraska	>15 of 200	The birds were fed a seed mixture containing sorghum that was contaminated with raccoon feces.	E.N. Pendleton and V.W. Rinne, unpub. data (1992).

Appendix 3. Cases of *Baylisascaris* neural larval migrans in animal facilities.

[CNS, central nervous system; NR, not reported; >, greater than]

Animal(s)	Location	Facility type	Number of deaths or animals affected	Source of infection	Reference
Rabbits	Michigan	Commercial rabbitry	80	Although the source was not determined, hay and straw bedding used for the rabbits were stored in a barn loft that was accessible by wild birds and mammals; raccoons or skunks were suspected.	Dade and others (1975).
Rabbits	Indiana	Private rabbitry	20–25	Twenty to 25 rabbits were kept in outdoor hutches, where the bedding consisted of contaminated straw stored in a barn used by raccoons as a den and latrine site.	Kazacos and others (1983).
Rabbits	Indiana	Private rabbitry	20	Raccoons were common on the farm where the rabbits were kept and had access to the rabbit feed. A raccoon had been kept in one of the rabbit cages approximately 2 months prior.	D.D. Harrington, unpub. data (1982).
Chickens	Indiana	Farm	622	A flock of 11,000 chickens was housed on straw litter in a confinement house. The straw litter for the birds came from a barn contaminated by raccoons. <i>B. procyonis</i> eggs were found in fecal samples from the straw.	Richardson and others (1980).
Bobwhites	Indiana	Farm	85	Eighty-five bobwhite quail had access to a dirt run that had previously housed three young raccoons. Huge numbers of infective <i>B. procyonis</i> eggs were found in soil samples from the pen, and feces of the raccoons were positive.	Reed and others (1981); Kazacos and others (1982).
Bobwhites	Illinois	Farm	640	A flock of 712 bobwhite quail were exposed to pens and straw contaminated by wild raccoons.	K.R. Kazacos and others, unpub. data (2002).
Emus	California	Farm	5	Raccoons and latrines were present near the area where 18 emus were fed.	Loretti and others (2008).
Long-tailed chinchillas	Ontario	Ranch	100	One hundred chinchillas from three ranches developed neurological disease. Hay used on the ranches came from a barn where raccoons had dened, and raccoon feces were noted on the hay.	Sanford (1989).
Long-tailed chinchillas	Minnesota	Farm	17	At a farm where 1,400 chinchillas were housed, low-level exposure to <i>B. procyonis</i> eggs through contaminated hay was suspected in the deaths.	A.Wuenschmann and others, unpub. data (2007).
Emus	Ontario	Farm	9 chicks 2 adults	Breeder birds and 35 emu chicks were housed in indoor or outdoor pens with straw bedding from a barn. Raccoons were seen frequently on the farm. It was suspected that this straw bedding had been contaminated by raccoons, which had frequently been seen on the farm.	Kwiecen and others (1993).
Domestic sheep	Idaho	Ranch	1	A 3-day-old lamb had been moribund since birth and had <i>Baylisascaris</i> NLM. The pregnant ewe must have ingested infective eggs, and larvae migrated transplacentally into the developing lamb.	Anderson (1999).

Appendix 3. Cases of *Baylisascaris* neural larval migrans in animal facilities.—Continued

[CNS, central nervous system; NR, not reported; >, greater than]

Animal(s)	Location	Facility type	Number of deaths or animals affected	Source of infection	Reference
Ring-necked pheasants	Wisconsin	Commercial ranch	65	Chronic, insidious losses from neurological disease over 2 years were observed at a ranch where 200–400 pheasants were raised. The problem started when contaminated straw bedding was obtained from a neighbor's barn.	Kazacos and others (1986).
Nutria	Germany	Breeding farm	65	Affected young nutria were temporarily kept in a pen that previously housed raccoons.	Koch and Rapp (1981).
Canaries	California	Private aviary	12	Raccoons were commonly seen around the aviary holding 22 birds.	Loretti and others (2008).
Pigeons	Oregon	Private collection	10	The source of infection in a collection of 60 birds was not identified.	Helfer and Dickinson (1976).
Chukar	Washington, D.C.	Private collection	1	An isolated case involved a collection of 30 birds. The source of infection was not determined, although raccoons and skunks were numerous in the area.	Sass and Gorgacz (1978).
Red (silver) foxes	Iowa	Private collection	4	Four affected foxes were housed in a cage previously used for raccoons; five others housed in a cage previously used for rabbits remained normal.	Larson and Greve (1983).
Ostrich and emus	Indiana	Private zoological collection	3	One ostrich and two emus were housed in a dirt-floored pen. Raccoons were housed in a loft directly overhead; feces from their cage dropped into the ostrich-emu pen below. Infective <i>B. procyonis</i> eggs were found in soil samples from the pen of the birds.	Kazacos and others (1991).
North American porcupines	New Jersey	Rehabilitation facility	3	Three porcupines that died were housed in pens previously used for raccoons. A porcupine housed separately remained healthy.	Medway and others (1989).
Guinea pigs	Missouri	Research facility	30	Thirty of 50 animals in an accredited laboratory animal facility died with NLM. Bedding that was stored in an outdoor bin accessible by raccoons was unwittingly brought into the facility. Raccoon feces were found in the storage site and in bedding.	Van Anel and others (1995).
Guinea pigs	Nova Scotia	Research facility	2	Accidental cross-contamination was suspected from adult raccoons housed on the same premises.	Craig and others (1995).
Rhesus macaques	Southeastern United States	Research facility	13	Twenty-one macaques were from an outdoor breeding facility, where raccoons were common. Infections without clinical signs were discovered as part of another study.	Gozalo and others (2008).
Prairie dogs	New York	Research facility	3	Fifty-two prairie dogs at a medical research facility were obtained from a wildlife farm in Wisconsin where they had been temporarily housed in pens previously used for raccoons.	Dixon and others (1988).
Rabbits	Japan	Wildlife park	36	Rabbits housed in dirt-floored enclosures developed neurological signs after flooding from a typhoon. Raccoon feces and soil from raccoon pens or cages were dispersed by floodwaters distributing <i>B. procyonis</i> eggs into the rabbit enclosures.	Sato and others (2002, 2003).

Appendix 3. Cases of *Baylisascaris* neural larval migrans in animal facilities.—Continued

[CNS, central nervous system; NR, not reported; >, greater than]

Animal(s)	Location	Facility type	Number of deaths or animals affected	Source of infection	Reference
Japanese macaques	Japan	Zoo	9	A colony of about 30 macaques was housed in a safari-style zoo in an open living space shared with black bears that were infected with <i>Baylisascaris transfuga</i> . A raccoon pen was adjacent, and feces drained directly into the macaque pen. <i>B. procyonis</i> infection was suspected based on severe damage to the brain and scarcity of larvae in the viscera of affected macaques.	Sato and others (2005).
Beaver	Dublin, Ireland	Zoo	>3	A zoo was unable to raise beavers to adulthood due to neurologic disease from NLM. The source of ascarid larvae in the animals was undetermined, but morphologically they were <i>Baylisascaris</i> spp.	Kelly and Innes (1966).
Nutria	Michigan	Zoo	20	Thirty-five nutria were fed tree branches as a dietary supplement and bedded on straw. The branches were collected from a wooded area where raccoons and skunks lived, and the onset and cessation of problems followed the initiation and cessation of feeding the tree branches. However, contaminated straw bedding could also have been the source.	Dade and others (1977).
Marmosets and tamarins	Texas	Zoo	5	Skunks were also housed in the marmoset enclosures, and lived on the ground. Ascarid eggs (<i>B. columnaris</i>) were found in the skunk feces.	Huntress and Spraker (1985); K.R. Kazacos and P.L. Wolff, unpub. data (1986).
Blue-and-yellow and scarlet macaws	Nebraska	Zoo	8	Ten macaws were placed in an island exhibit that was accessible to raccoons. <i>Baylisascaris</i> eggs were found in fecal and soil samples from the island, including in the elevated macaw food pans. Trapped raccoons were positive for <i>B. procyonis</i> .	Armstrong and others (1987, 1989).
Red kangaroos	Michigan	Zoo	11	Wild raccoons were common in the zoo. Raccoon feces were found in the pens housing 20 red kangaroos and on overhead boardwalks that traversed through the zoo.	Agnew and others (1994).
Emus	Kansas	Zoo	2	Four emus were housed in an indoor-outdoor pen. Raccoons were common on zoo grounds and had access to the outdoor pen. Also, straw bedding used by the original source of the emus may have been contaminated.	Suedmeyer and others (1996).
Black-and-white ruffed lemurs and emus	Oklahoma	Zoo	5	Two lemurs and three emus were housed in an outdoor wire pen. Contamination of the enclosure by wild raccoons that were frequently seen in the zoo was suspected, and 57 raccoons were trapped near the enclosure.	Campbell and others (1997).

Appendix 3. Cases of *Baylisascaris* neural larval migrans in animal facilities.—Continued

[CNS, central nervous system; NR, not reported; >, greater than]

Animal(s)	Location	Facility type	Number of deaths or animals affected	Source of infection	Reference
Golden-headed lion tamarins	Maryland and California	Zoos	3	At two zoos, tamarins were housed in outdoor pens with overhanging foliage; one zoo housed two tamarins and the other housed three. Raccoons and skunks were persistent problems within the zoos. Both tamarins at one zoo and one at the other died, and the other two remained healthy.	Pessier and others (1997); Stringfield and Sedgwick (1997).
Indian fruit bat, yellow-footed rock wallabies, lion tamarins, red-tailed black cockatoo, thick-billed parrot, galah	California	Zoo	>15	Raccoons and skunks had free-run of the zoo, with widespread contamination. Roundhouse exhibits with wire tops allowed feces to fall into pens. Large wire mesh and overhanging foliage allowed animal access to the zoo and exhibits. A major control effort reduced the problem.	Stringfield and Sedgwick (1997).
White-handed gibbon	Kansas	Zoo	1	A gibbon developed CNS signs after being placed in an island exhibit in which wild raccoons had established latrines. The gibbon spent time under its shelter, where raccoon feces with infective <i>Baylisascaris</i> eggs were found.	Ball and others (1988).
Orangutan	Wisconsin	Zoo	1	A 32.5-year-old orangutan developed worsening CNS disease and was euthanized. It had long-term exposure to an enclosure with raccoon latrines and had exhibited geophagia.	Hanley and others (2006).
Titi monkey	Maryland	Zoo	2	Two titi monkeys developed progressive CNS disease, and one responded to treatment. Raccoon latrines were found near their indoor and outdoor display enclosures.	Beck and others (2010).
Brushturkey	Indiana and Missouri	Zoo	1	Wild raccoons were a common nuisance around the rearing pens, and contamination by hose-washing around the pens was suspected as the source of infection.	Kazacos and others (1982).
Burrowing parrots, crested screamers, porcupine	Manitoba	Zoo	7	The animals were housed in chainlink mesh enclosures; raccoons had access to the tops of the enclosures and were observed on them. One porcupine, two screamers, and four of five parrots died.	Thompson and others (2008).
Amazon and Cuban parrots, rosy-faced lovebirds, rainbow and Swainson's lorikeets	Ontario (Toronto)	Zoo	29	Raccoons and raccoon fecal contamination were both common on zoo grounds, especially around the aviary. Latrines were found on the tops of wire enclosures.	Russell and others (2005); Russell (2006).

Appendix 3. Cases of Baylisascaris neural larval migrans in animal facilities.—Continued

[CNS, central nervous system; NR, not reported; >, greater than]

Animal(s)	Location	Facility type	Number of deaths or animals affected	Source of infection	Reference
De Brazza's monkeys	Indiana	Zoo	2	The monkeys had subtle CNS disease following exposure to a contaminated roundhouse enclosure. Raccoon latrines were found on the top of the enclosure.	C.L. Eng and K.R. Kazacos, unpub. data (1997).
Mouse lemur	California	Zoo	1	Exposure to contaminated tree limbs and branches put into the exhibit was suspected.	K.R. Kazacos and F.H. Dunker, unpub. data (1995).
Patagonian maras and capybara	Illinois	Zoo	5	All animals were exposed to raccoon fecal contamination in their enclosures from wild raccoons on zoo grounds; four maras and one capybara died.	K.R. Kazacos and others, unpub. data (1987 [capybara] and 1989 [maras]).

For more information concerning this report, contact:

Director
U.S. Geological Survey
National Wildlife Health Center
6006 Schroeder Road
Madison, WI 53711-6223
jsleeman@usgs.gov

or visit our Web site at:
<http://www.nwhc.usgs.gov/>

ISSN 1067-048X (print)
ISSN 2330-5703 (online)
<http://dx.doi.org/10.3133/cir1412>

I S B N 978-1-4113-4029-9

